Departamento
de Anatomía y Medicina Legal

FACULTAD DE MEDICINA
UNIVERSIDAD DE CHILE



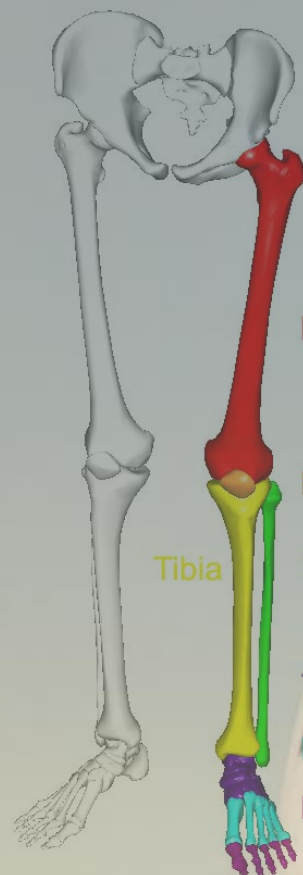

Femur

Patella

Tibia

Fibula

Tarsals (7)

Metatarsals (5)

Phalanges (14)

Osteoartrología del miembro inferior

Prof. Juan Brunstein PhD

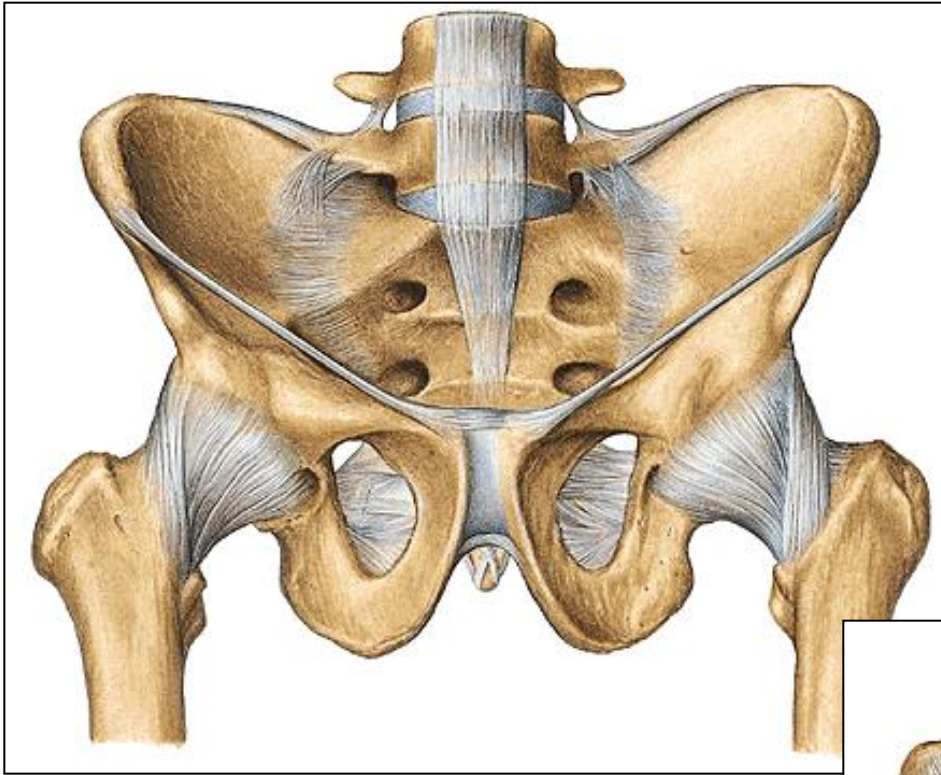

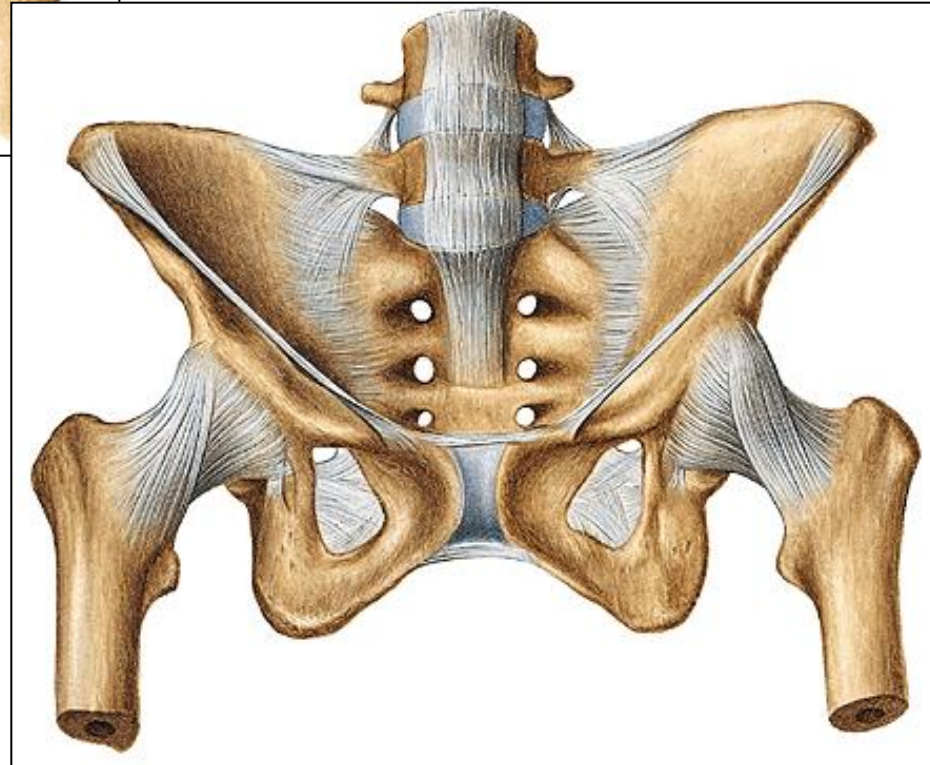

Os Coxae

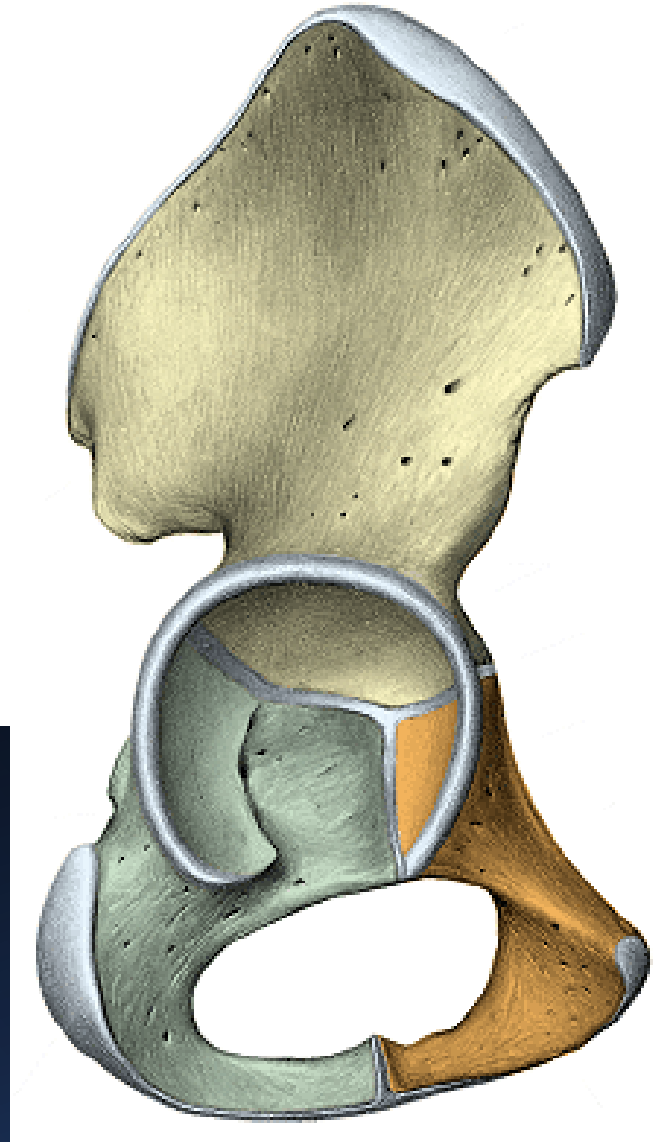

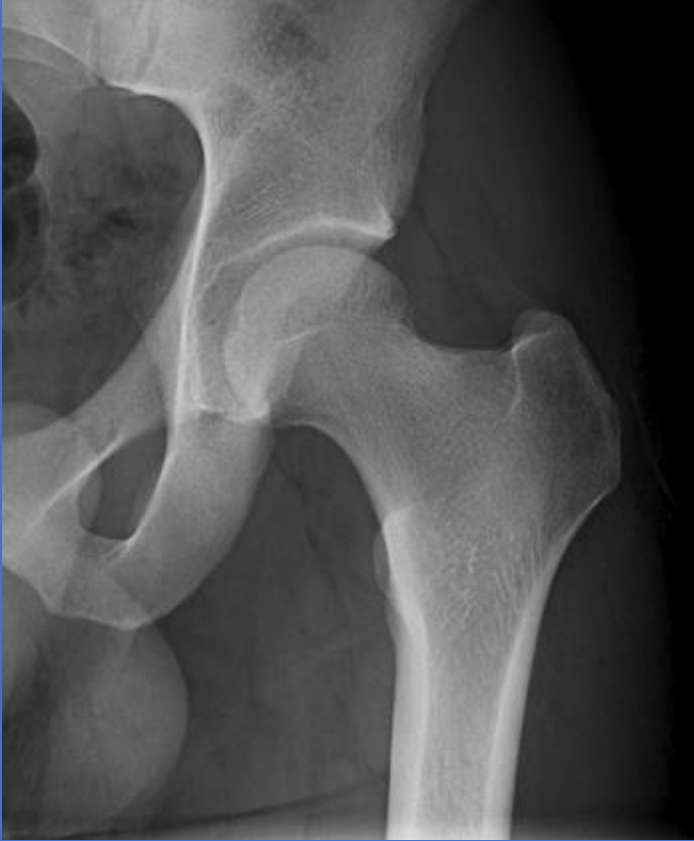

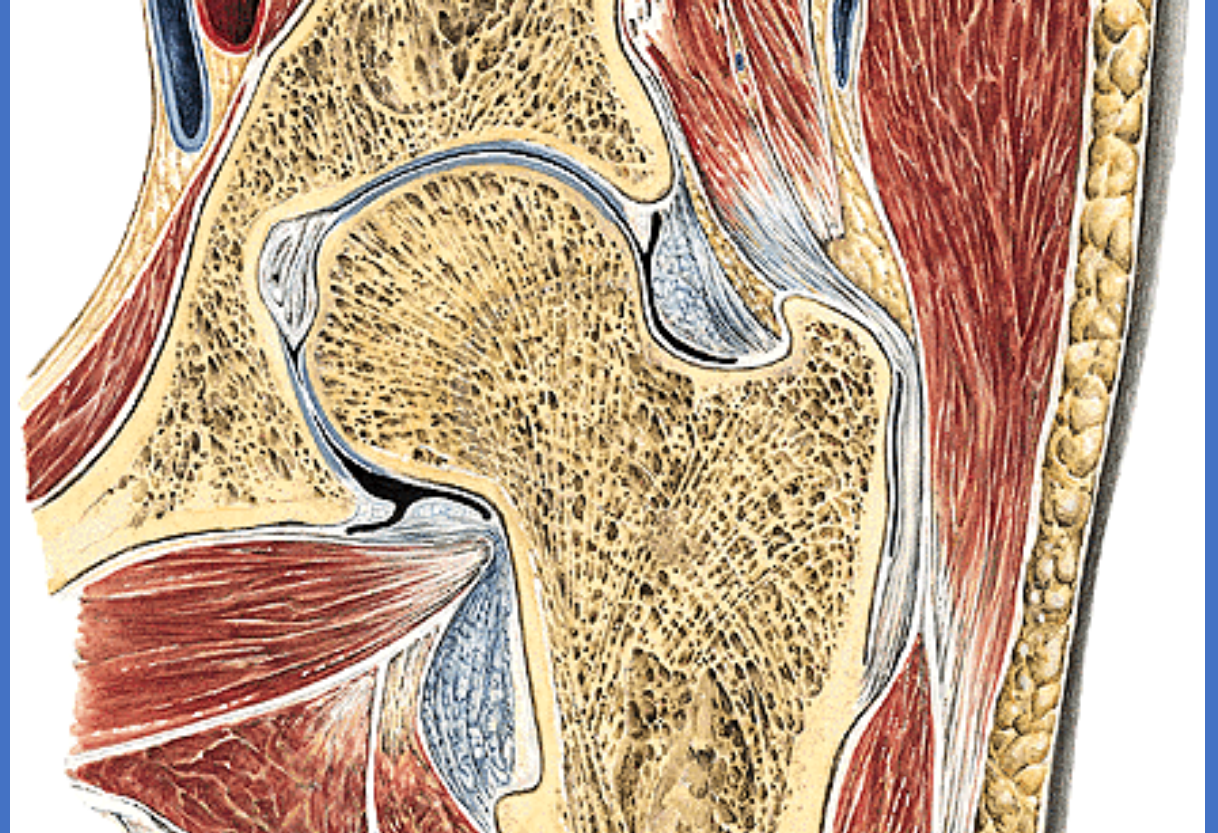

La articulación de la cadera



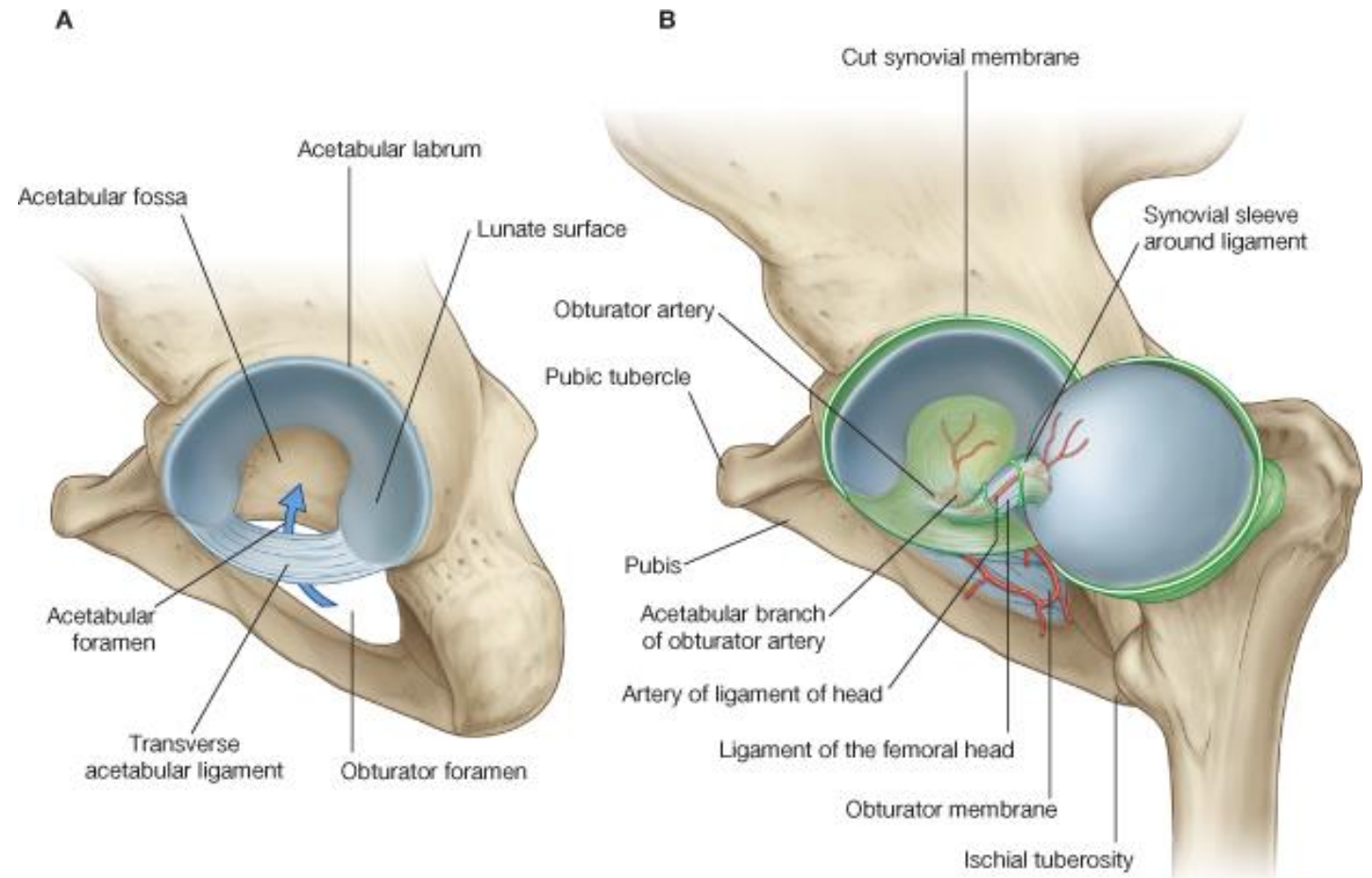

© Elsevier. Drake et al: Gray's Anatomy for Students - www.studentconsult.com





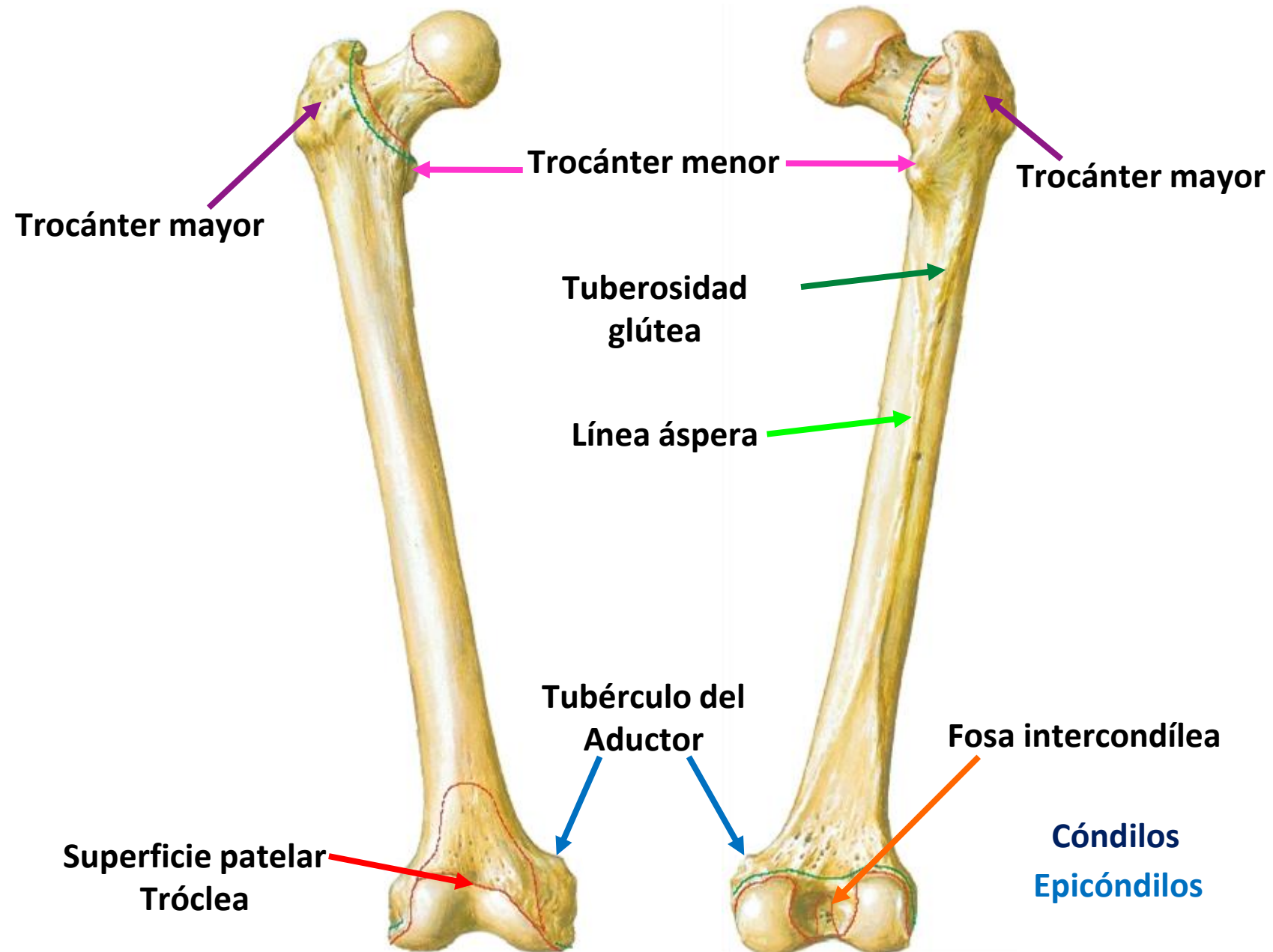

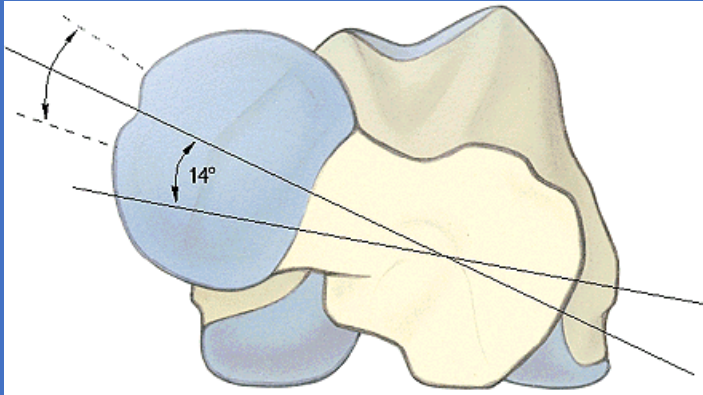

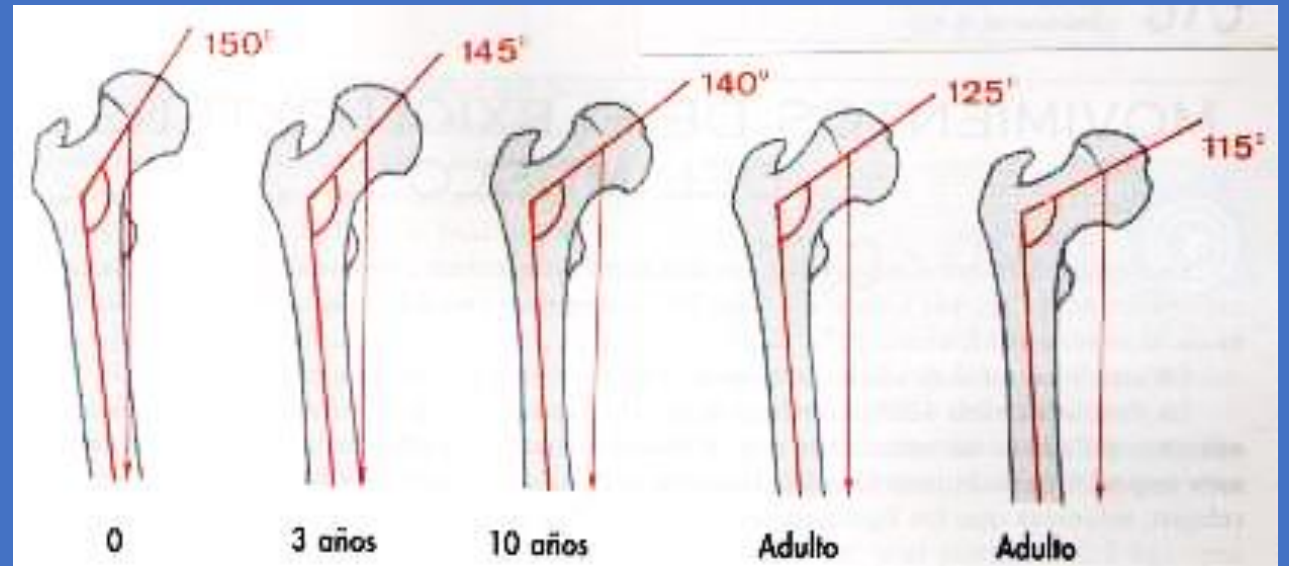

ARTROLOGÍA DE LA RODILLA

- FEMOROTIBIAL
- FEMOROPATELAR
- TIBIOFIBULAR PROXIMAL





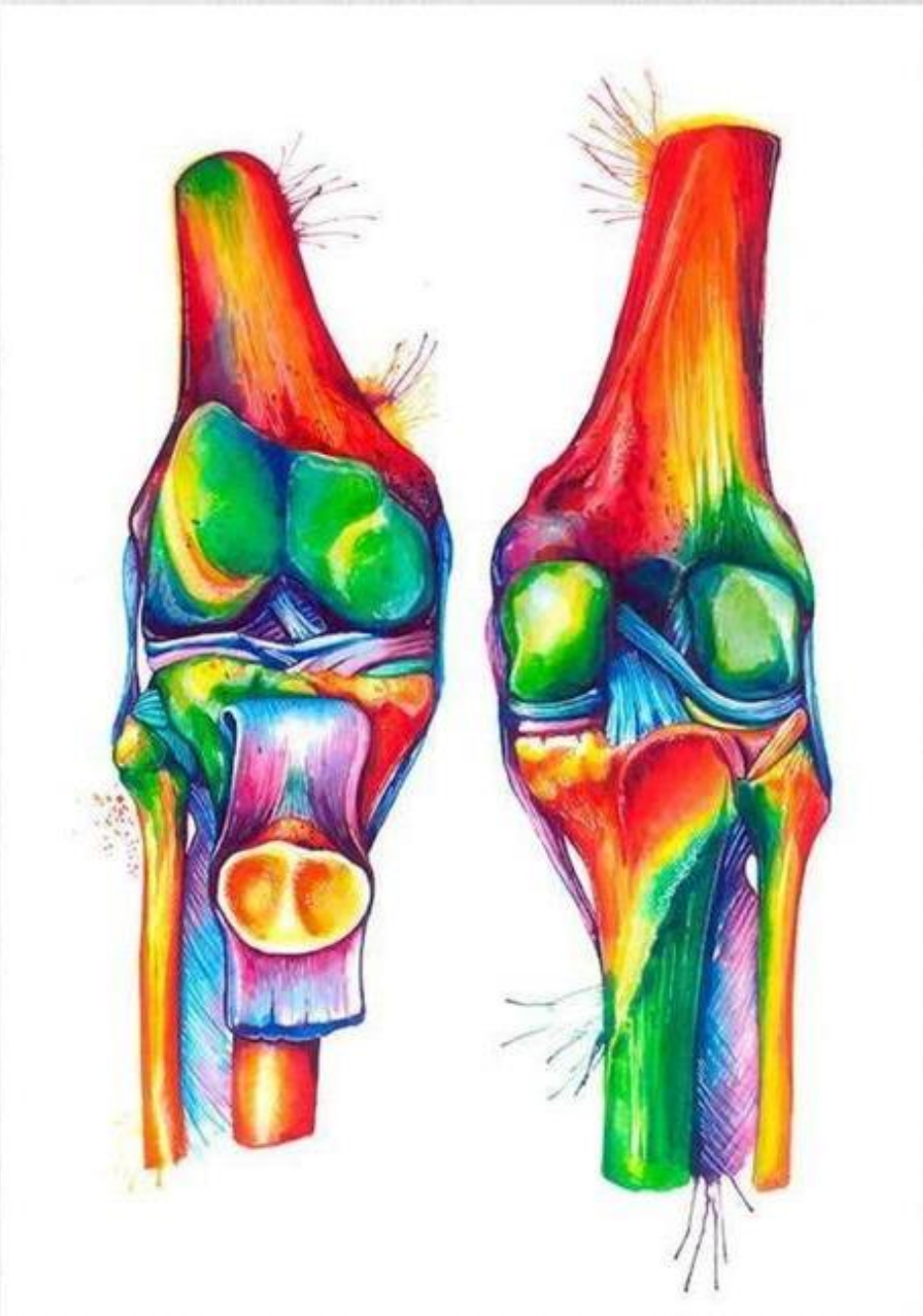

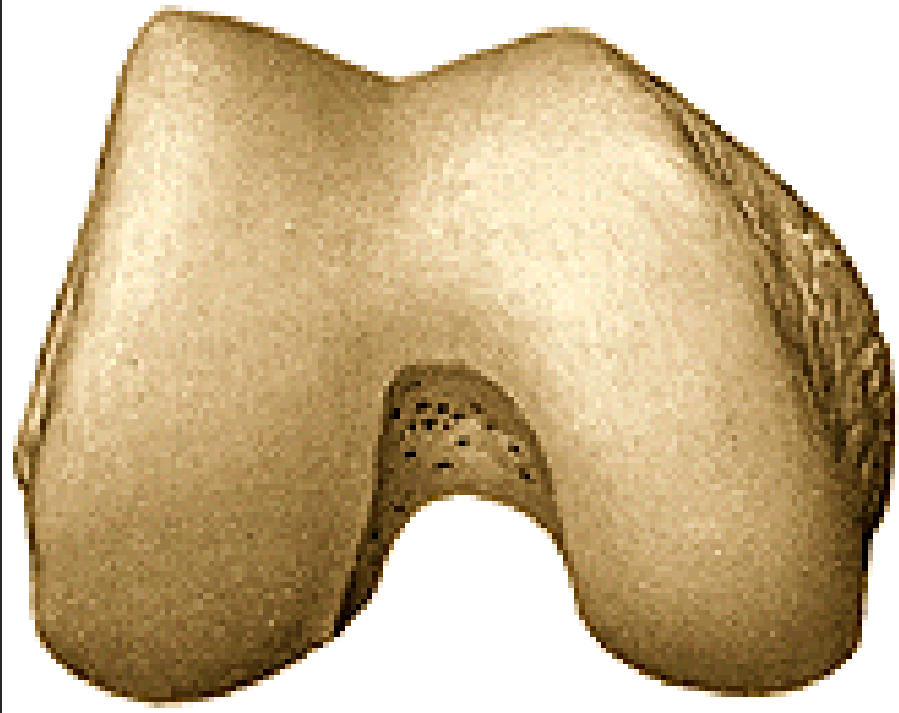

ARTROLOGÍA DE LA RODILLA

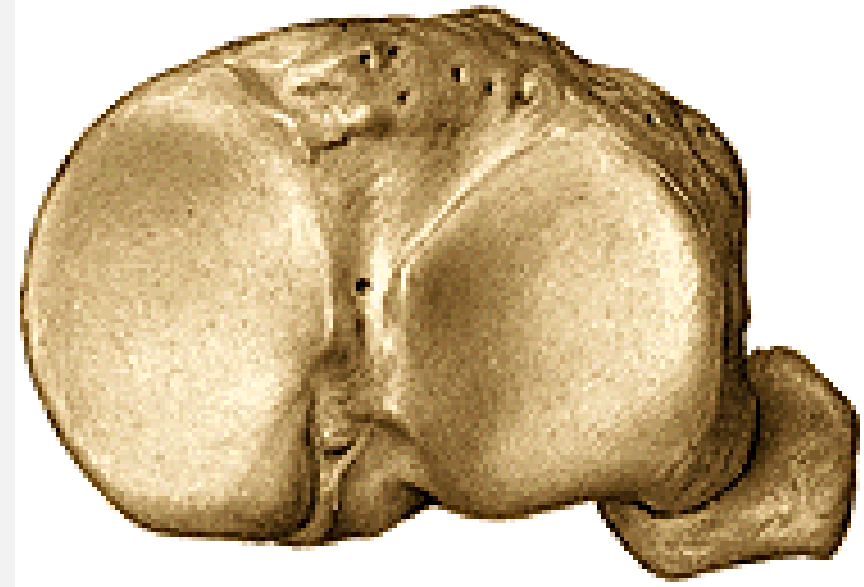

—

FEMOROTIBIAL y FEMOROPATELAR



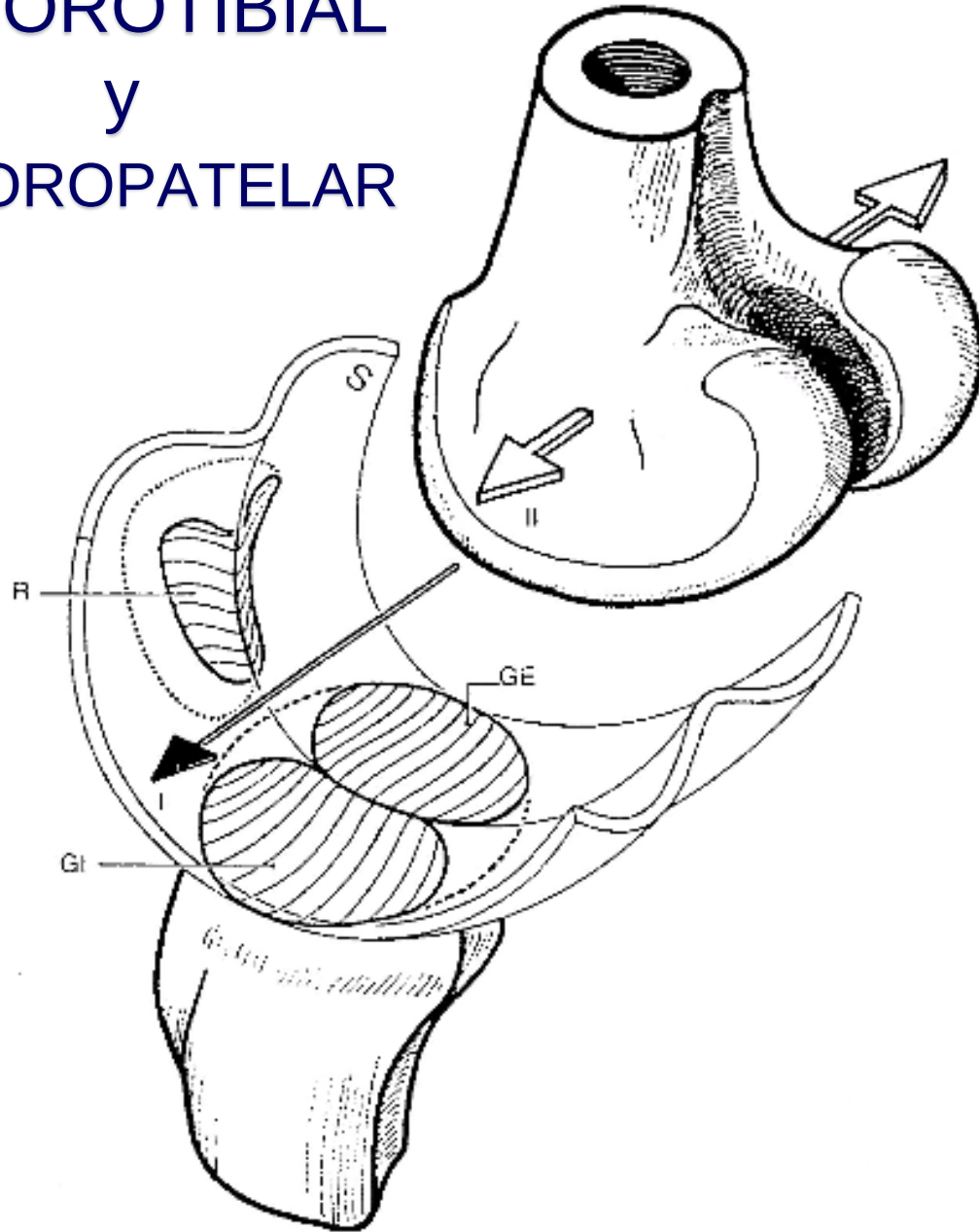

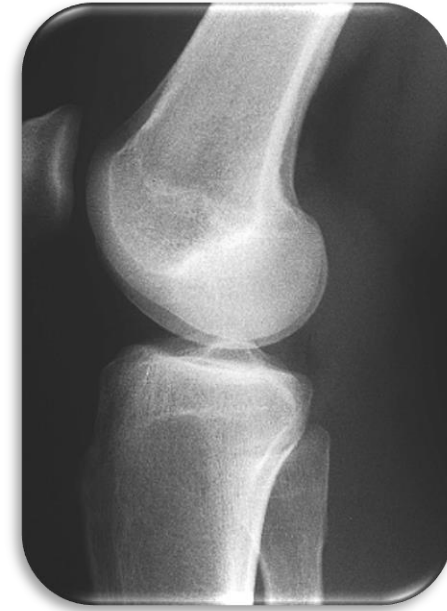

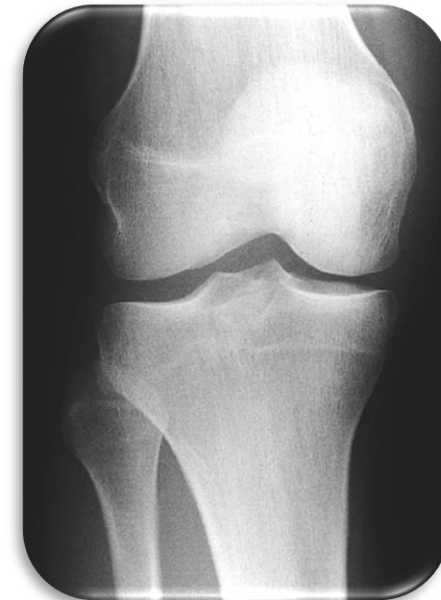

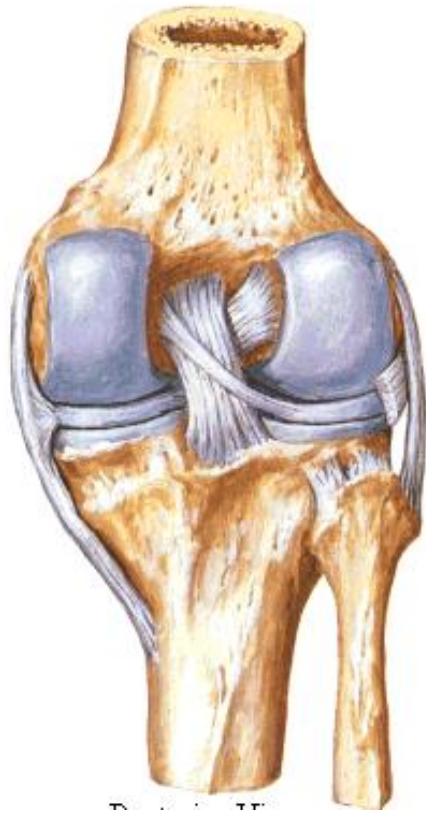

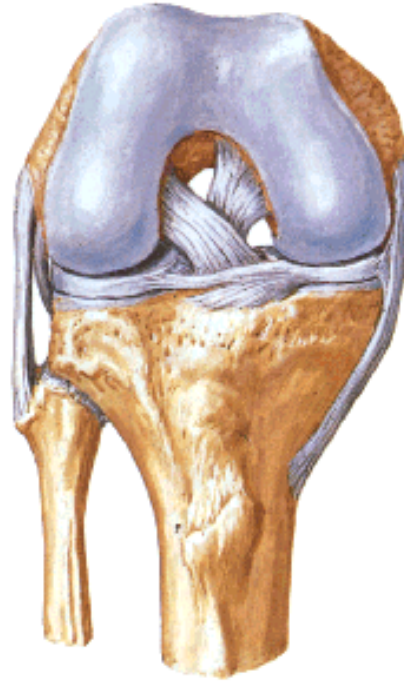

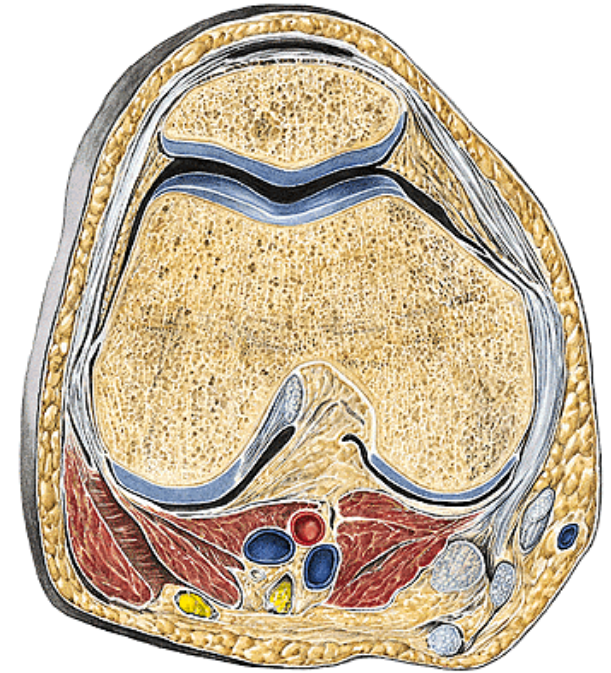

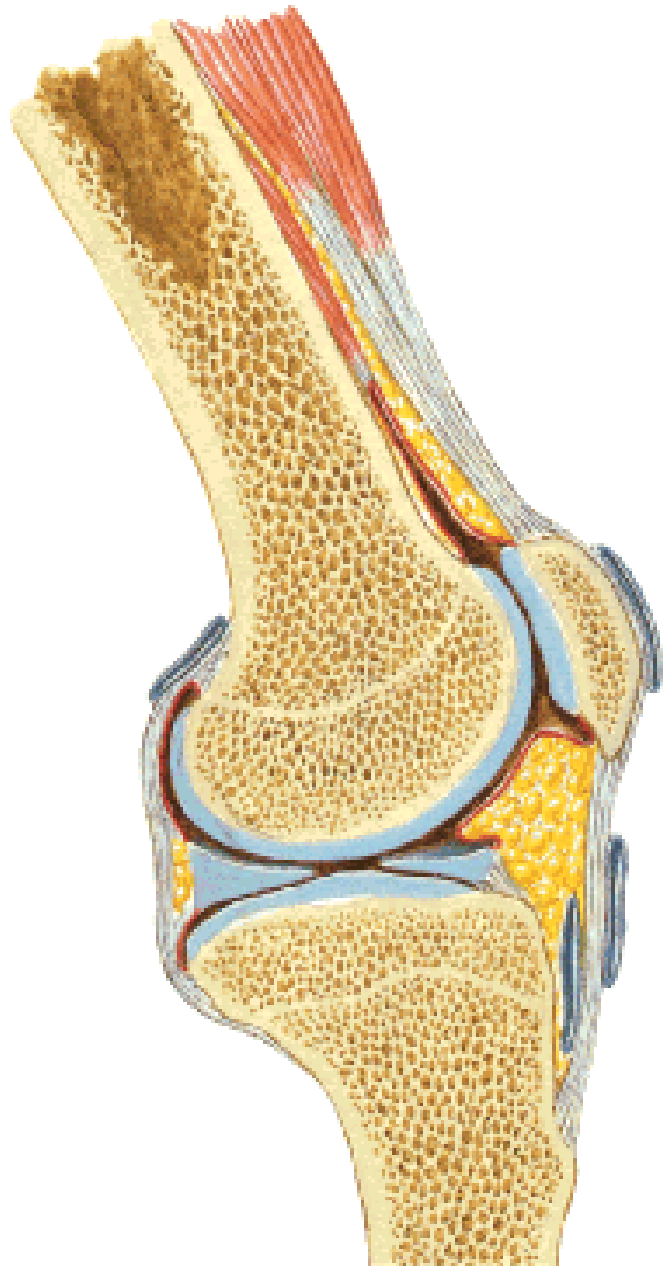

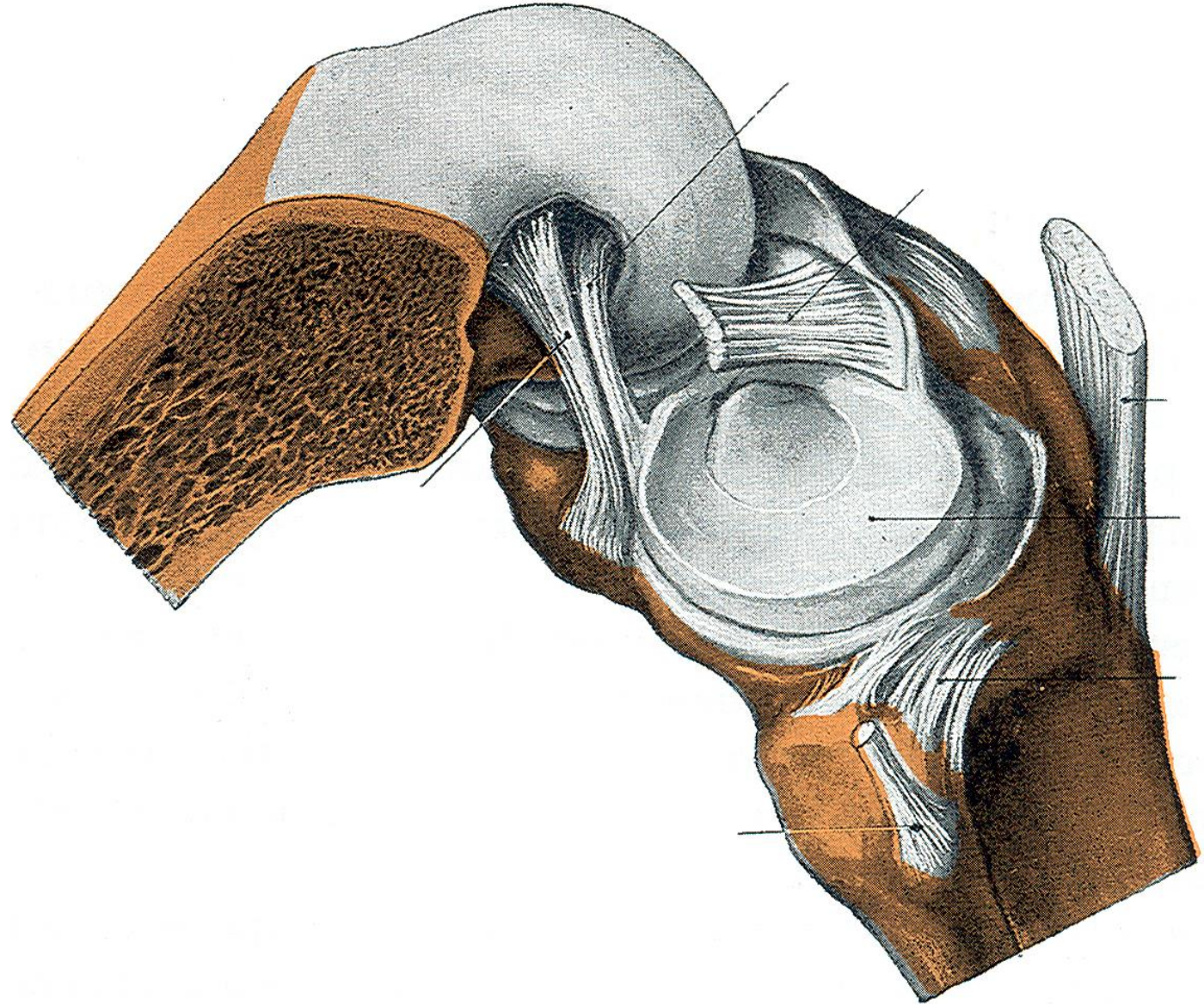

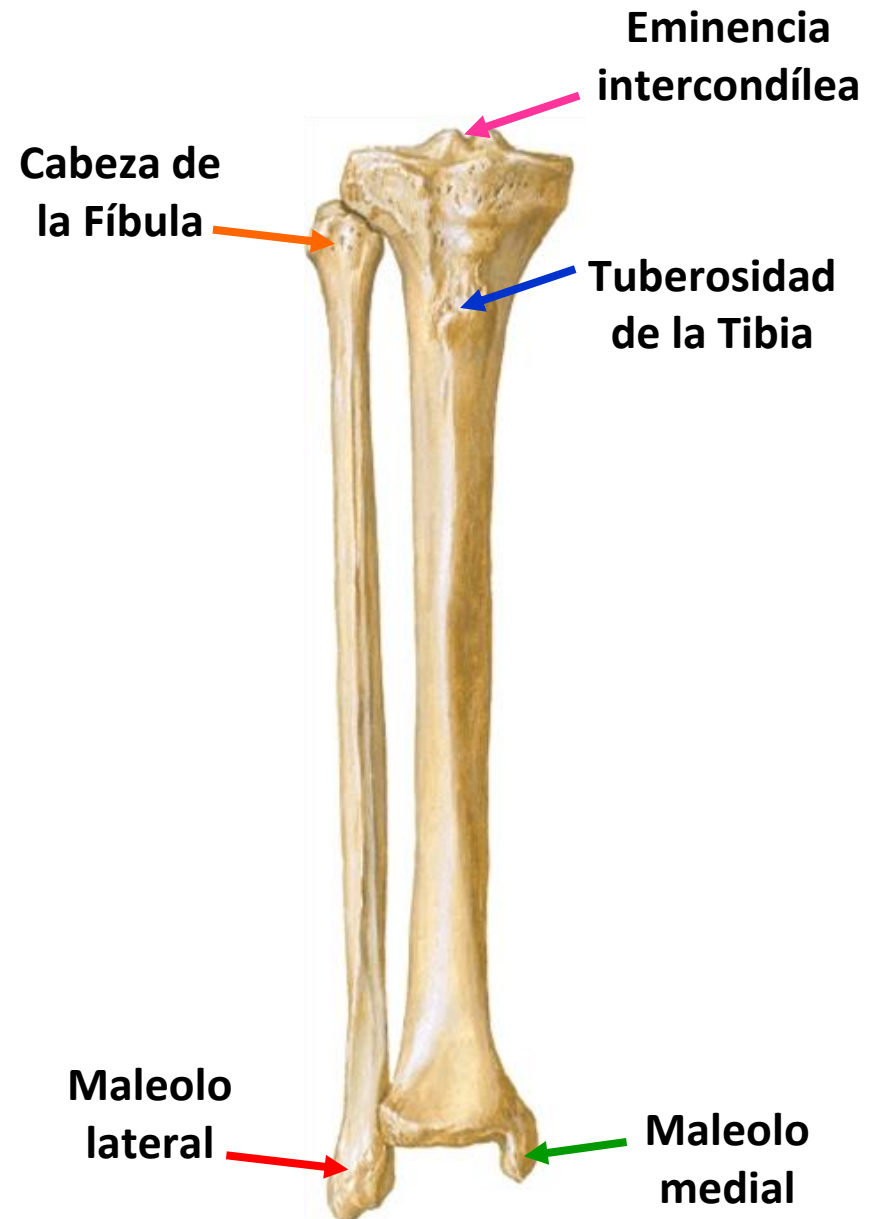

Articulaciones que afectan al movimiento de tobillo

- Tibiofibular (proximal)
- Tibiofibular (distal)
- Talocrural
- Subtalar



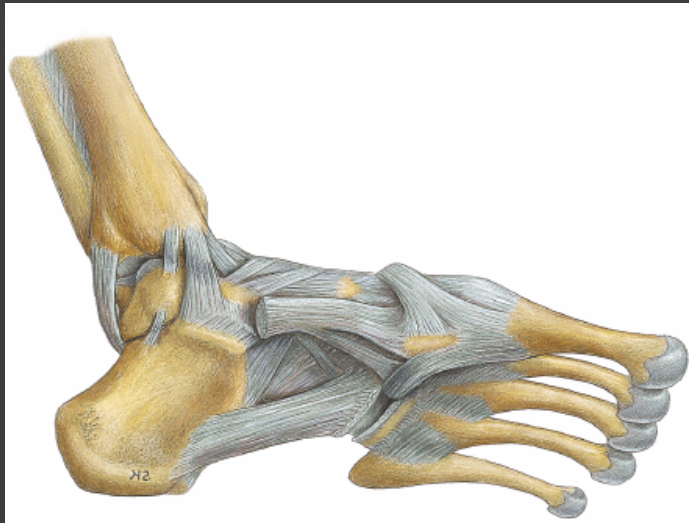

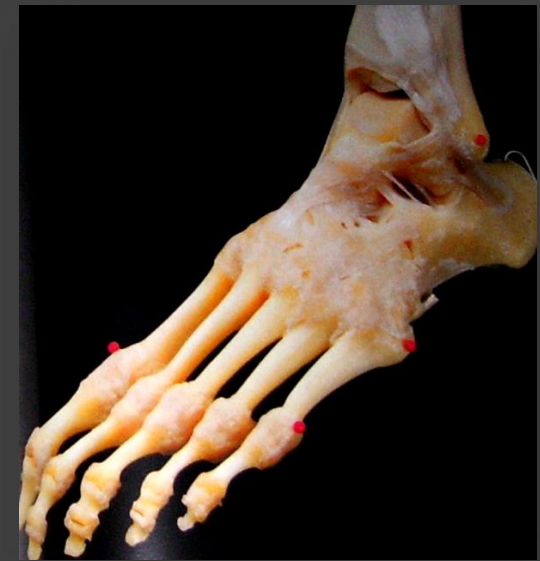

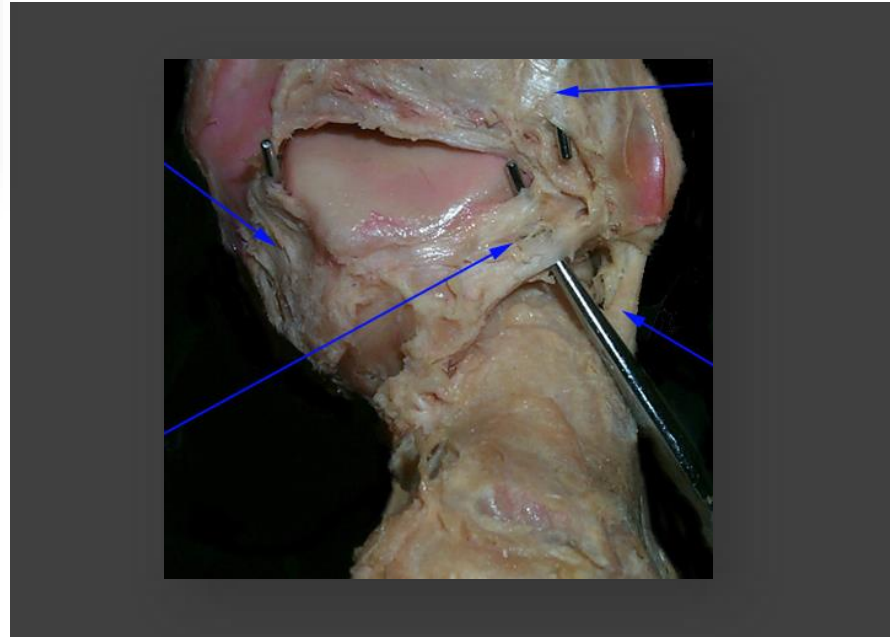

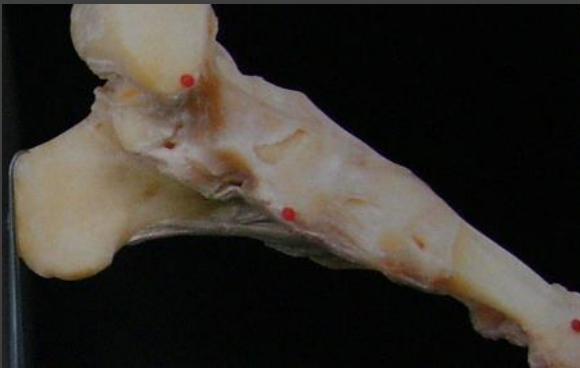

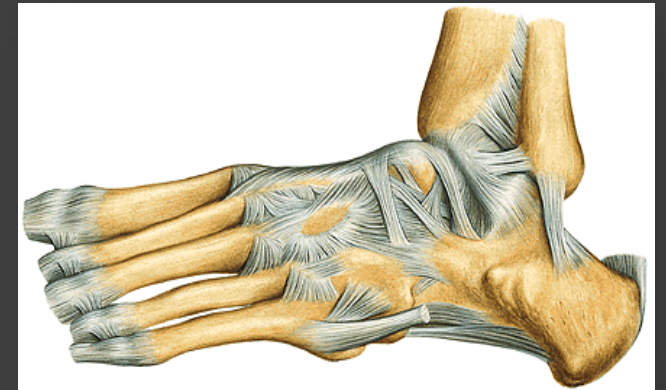

ARTICULACIONES DEL PIE





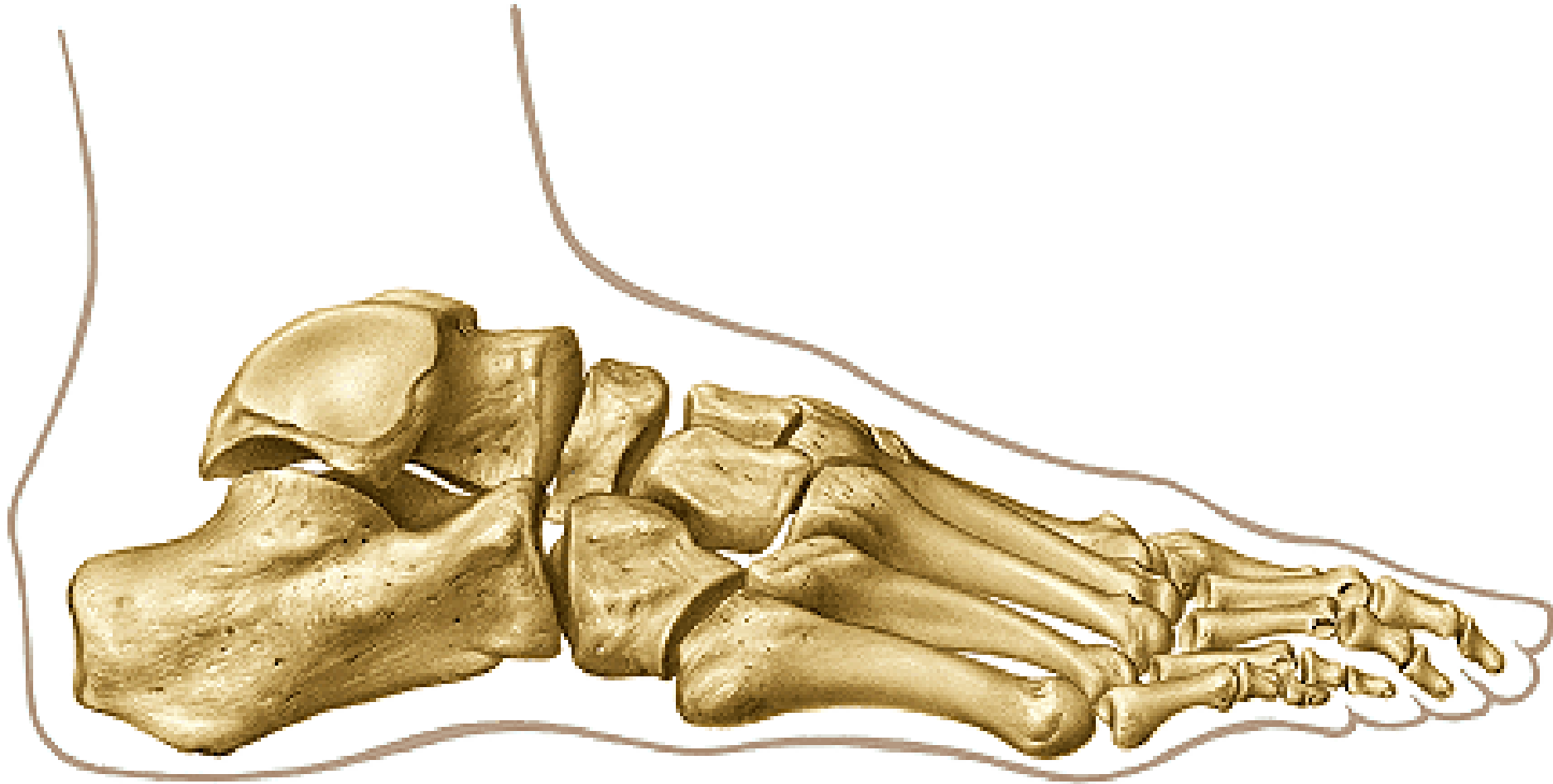

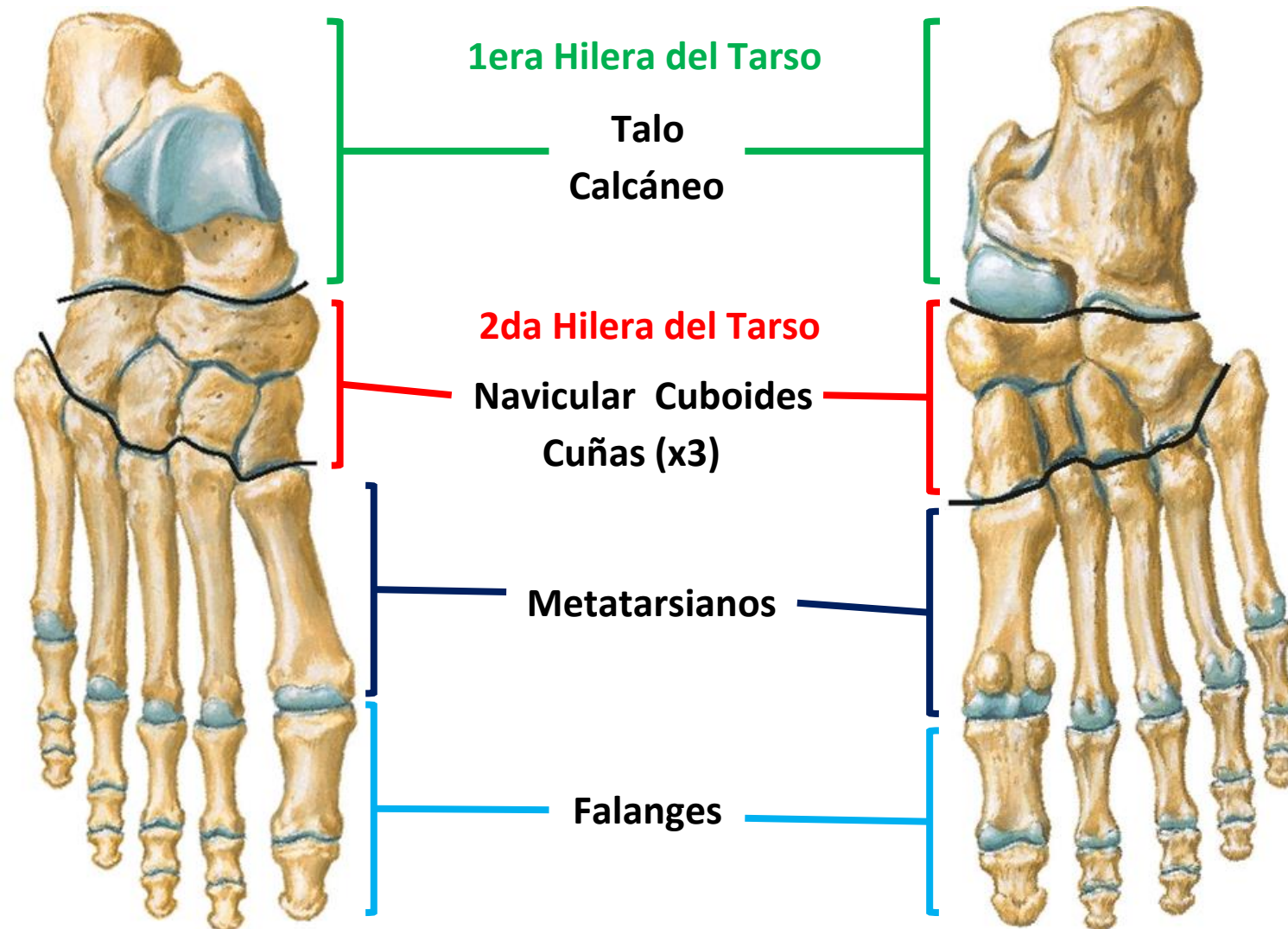

BOVEDA PLANTAR

