Departamento  
de Anatomía y Medicina Legal

**FACULTAD DE MEDICINA**  
UNIVERSIDAD DE CHILE



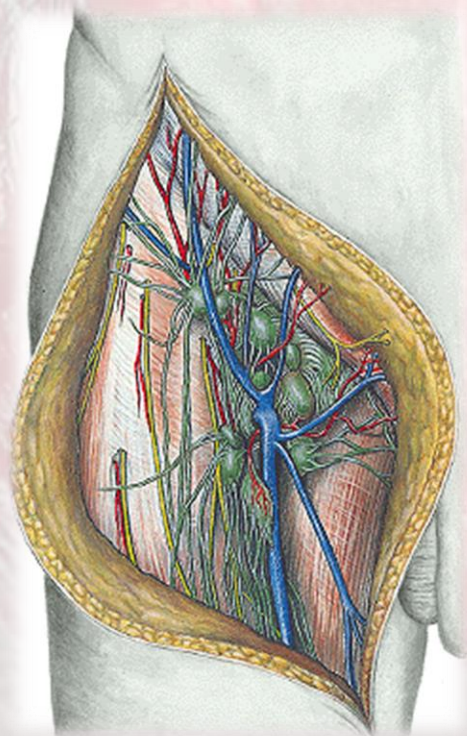

## Vascularización y topografía del miembro inferior

**Prof. Juan Brunstein PhD**

# ARTERIA ILÍACA INTERNA



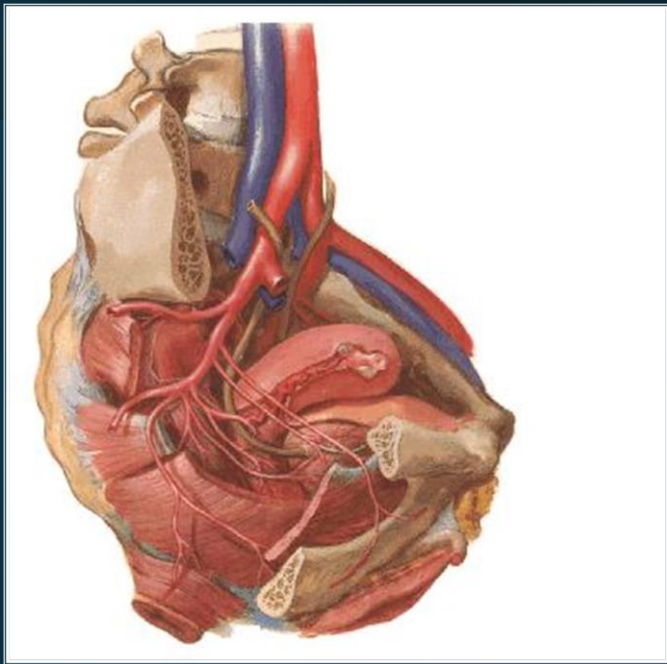

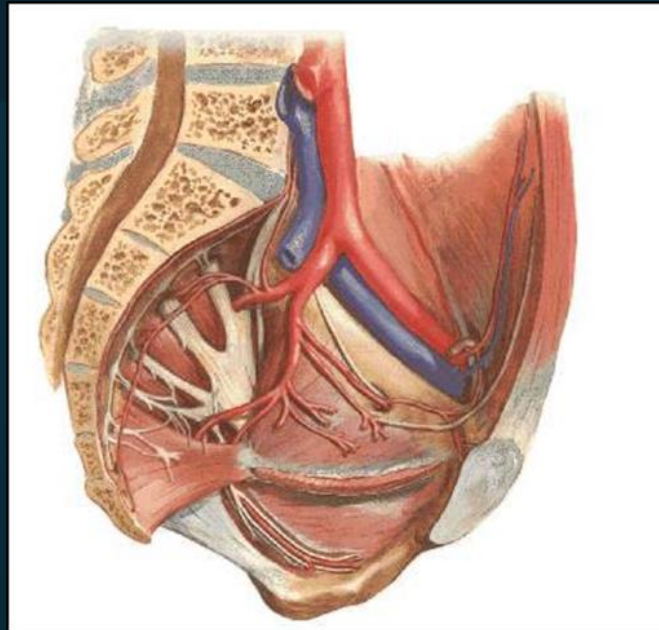

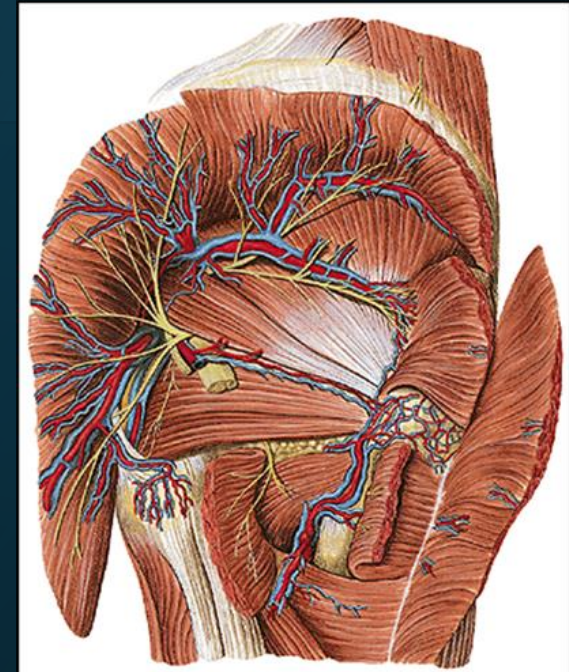

# ARTERIA ILÍACA EXTERNA

Arteria circunfl. ilíaca prof.

A. Epigástrica inferior



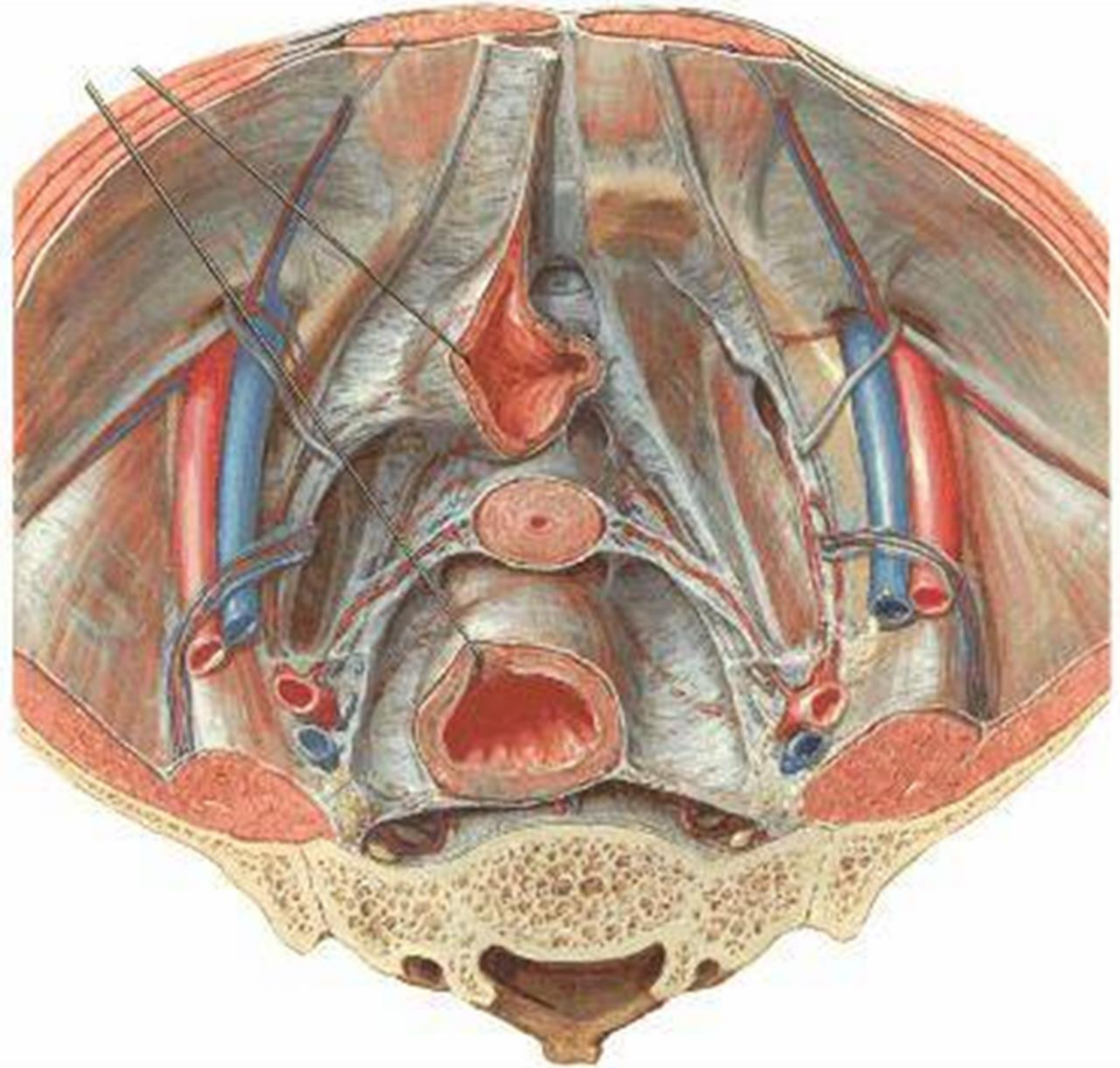

# A. ILÍACA EXTERNA Y FERMORAL



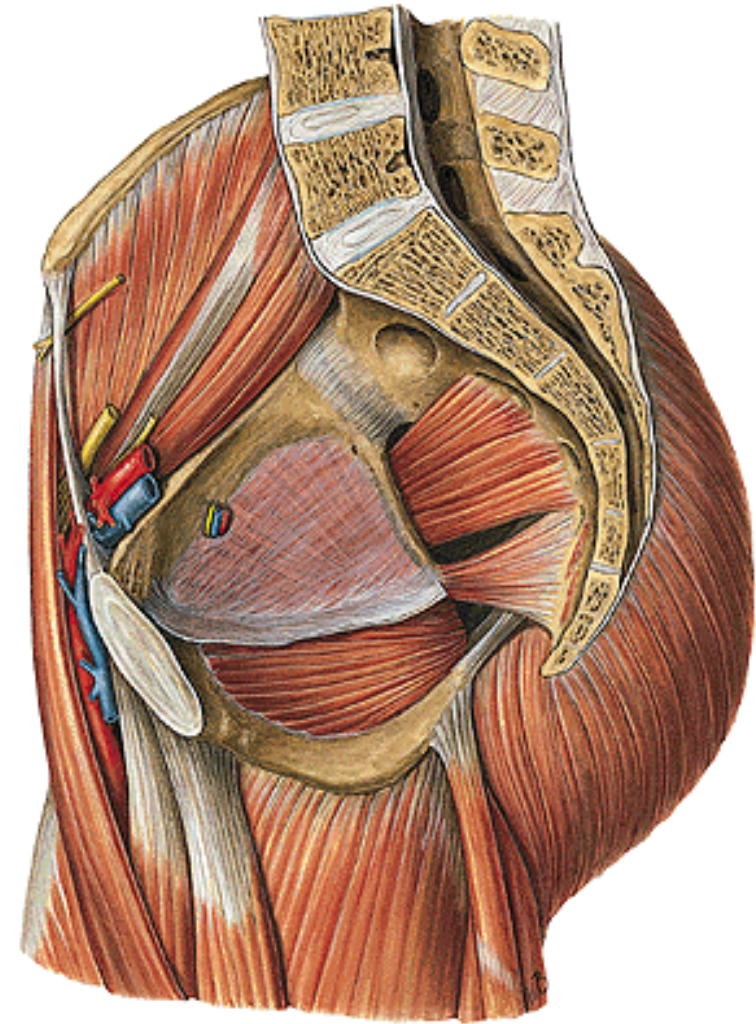

# A. FERMORAL I

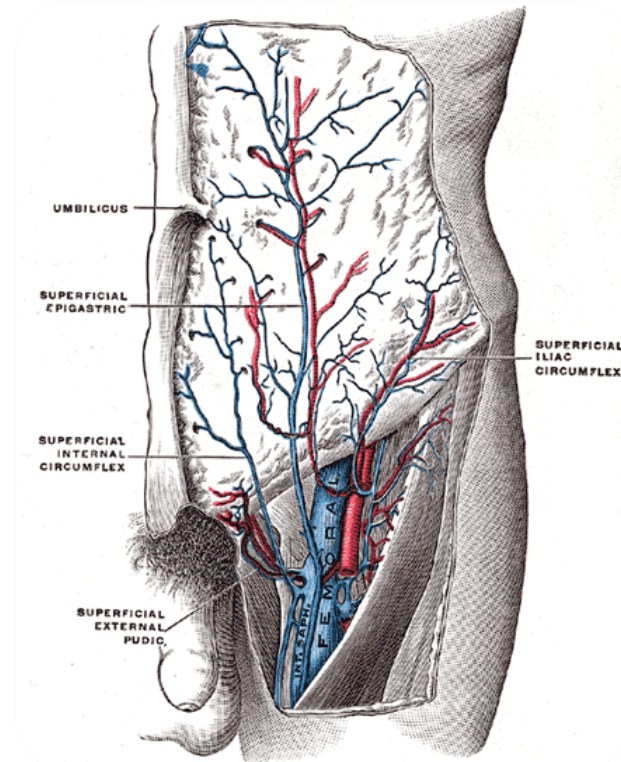

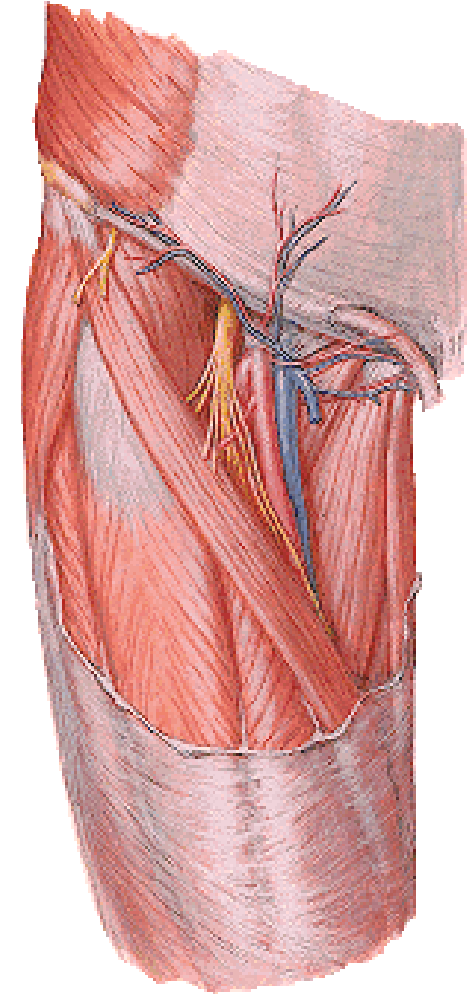

# A. FERMORAL II

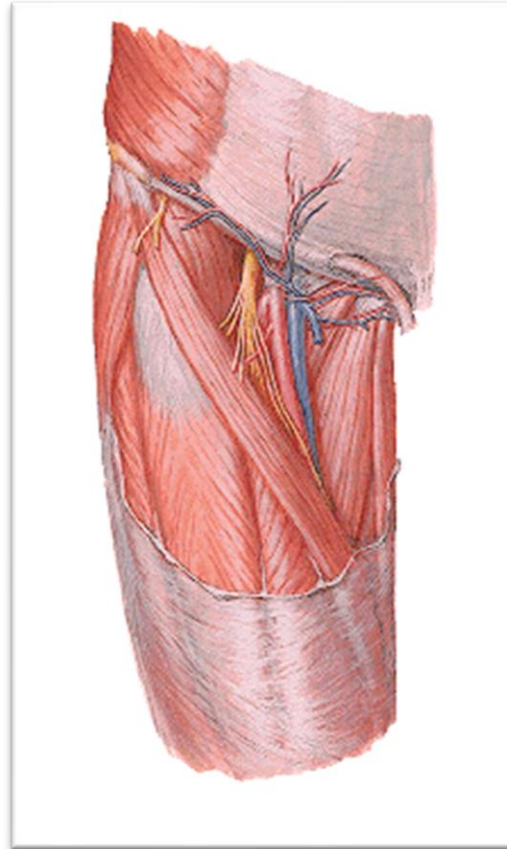

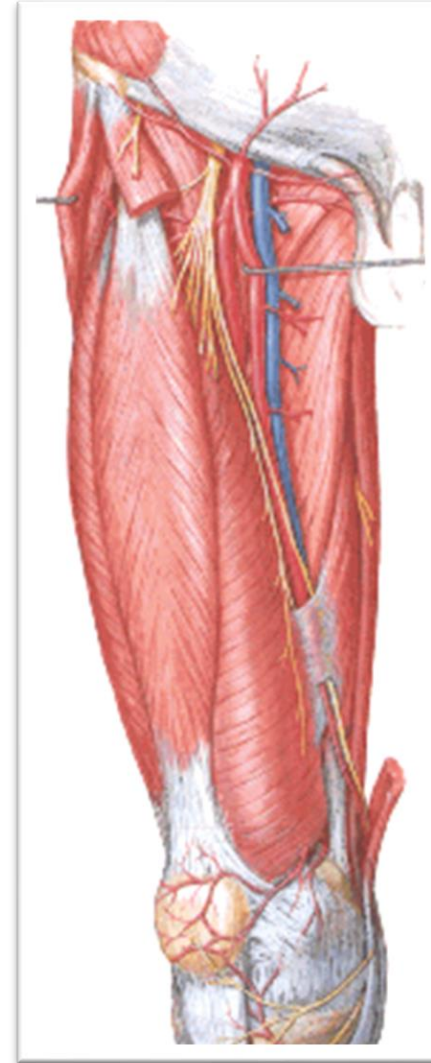

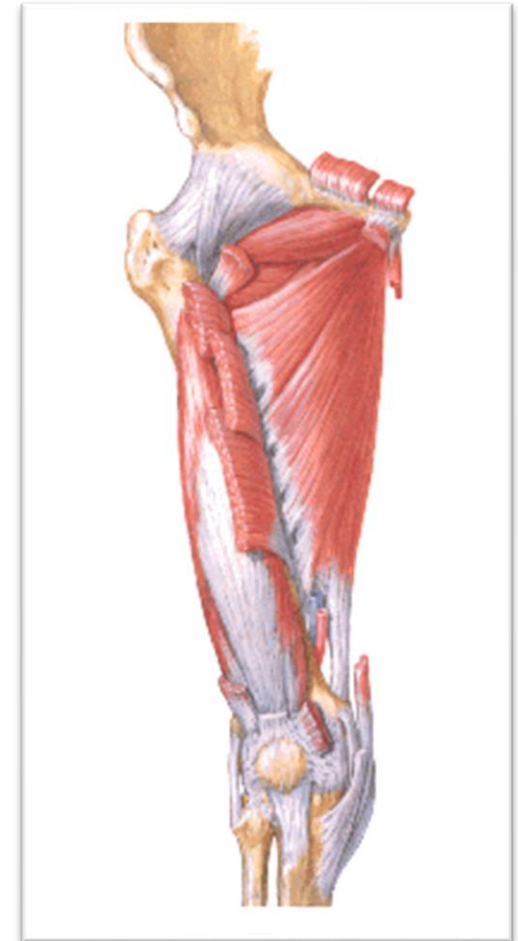

# TRIÁNGULO FERMORAL

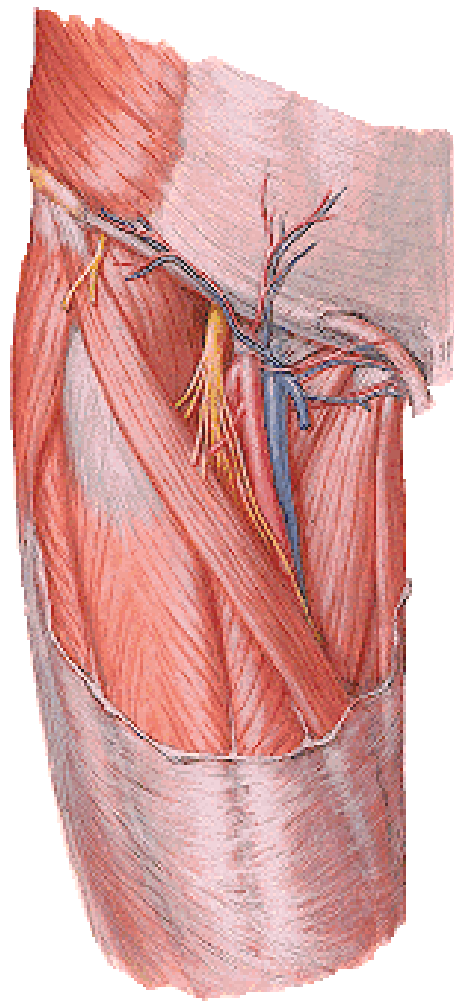

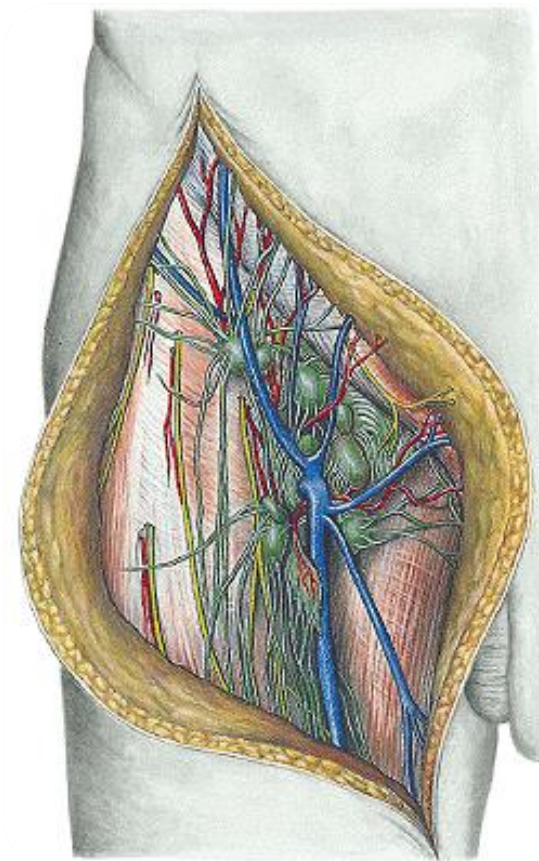

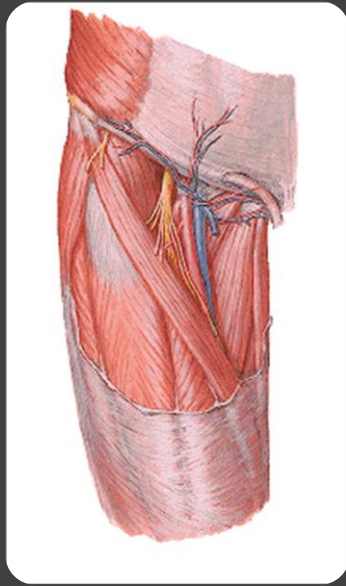

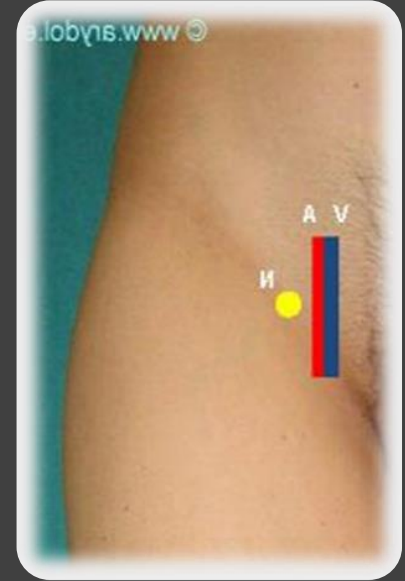

# PULSO 1



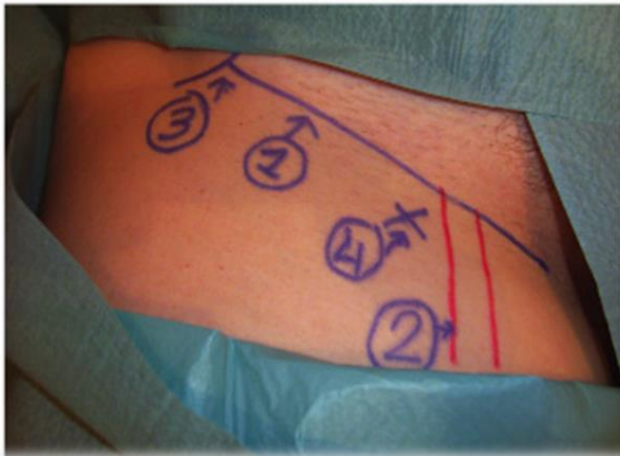

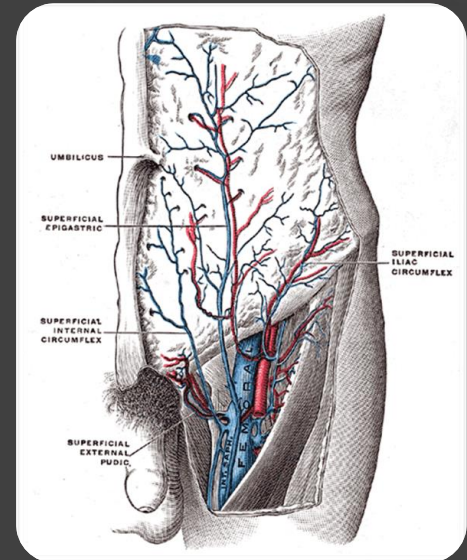

# A. FERMORAL PROFUNDA



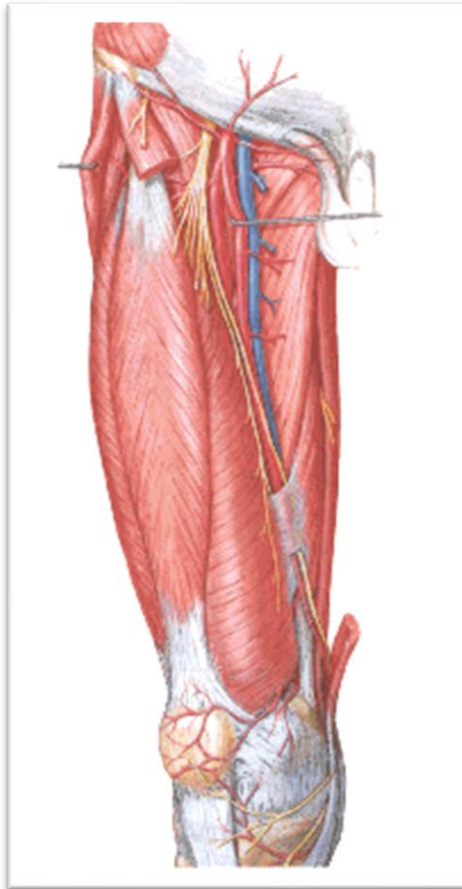

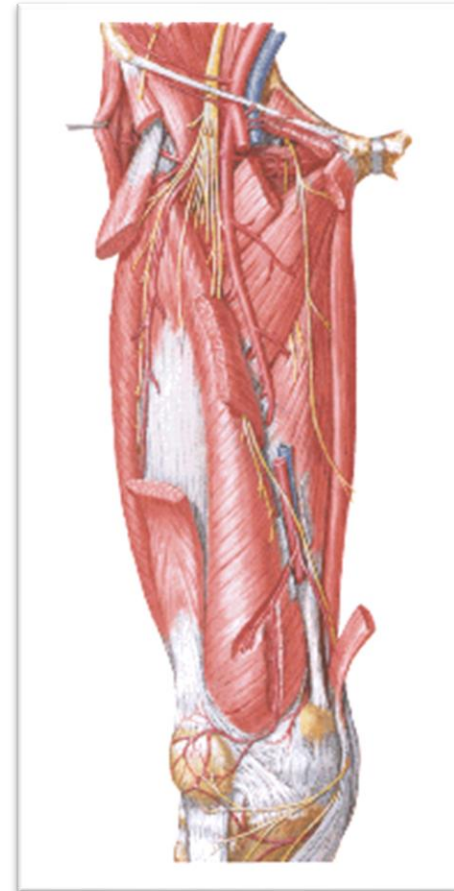

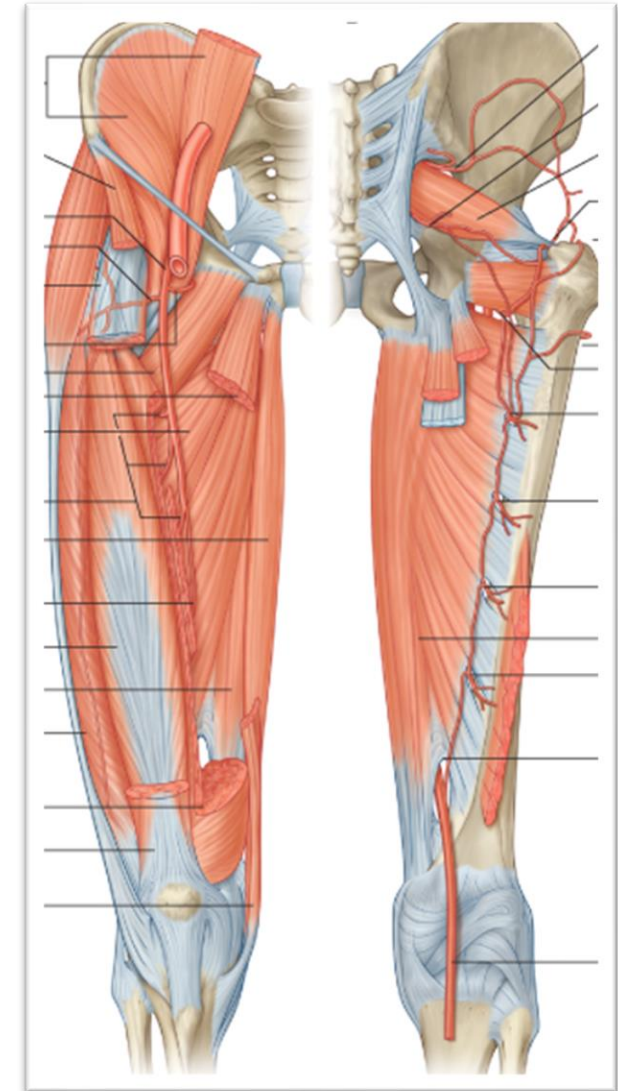

# VASCULARIZACIÓN PERIOTROCANTÉRICA

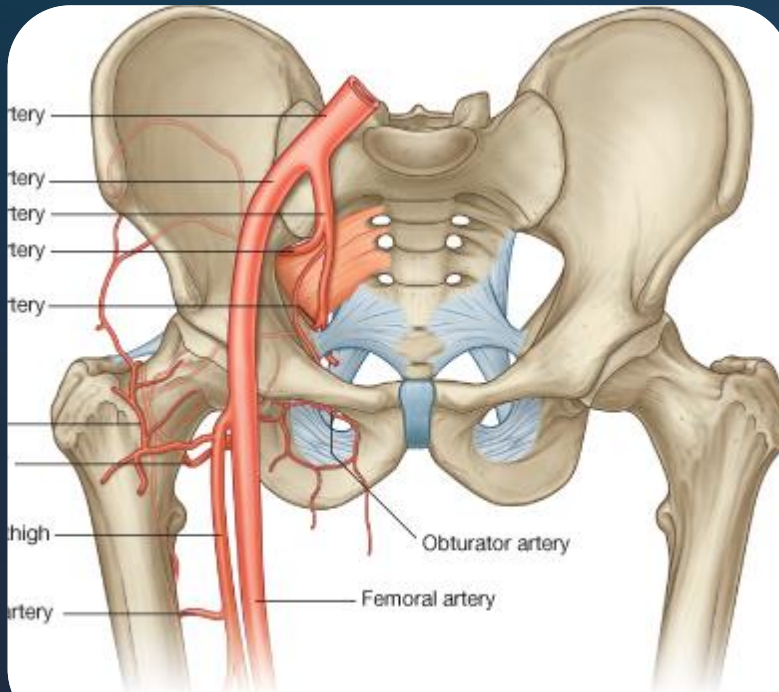

Drake et al: Gray's Anatomy for Students - www.studentconsult.com

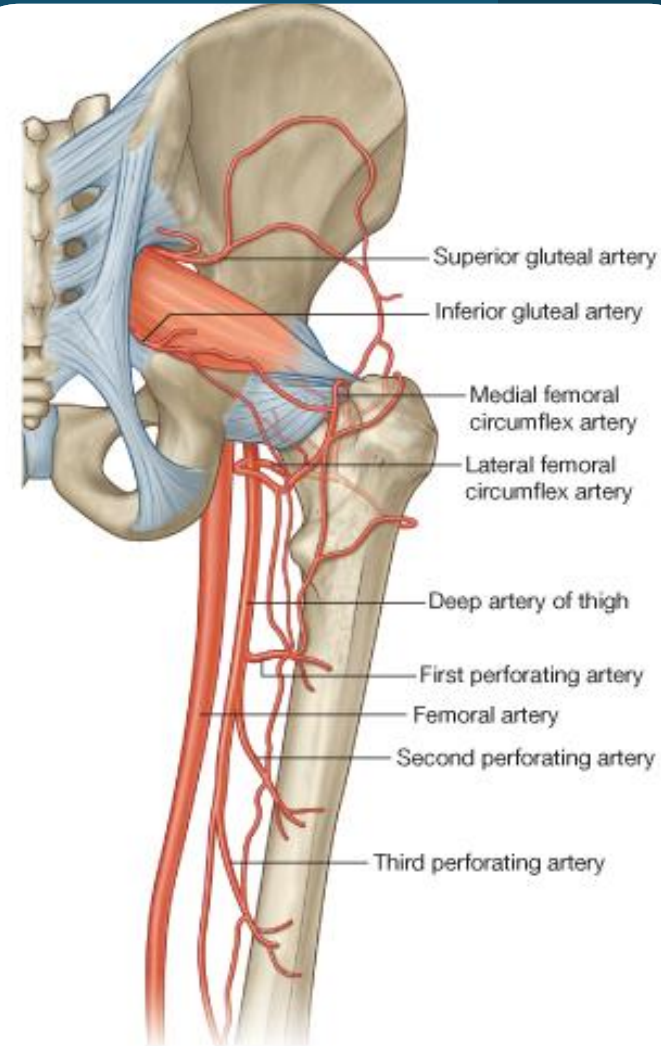

Drake et al: Gray's Anatomy for Students - www.studentconsult.com

# VASCULARIZACIÓN DE LA RODILLA

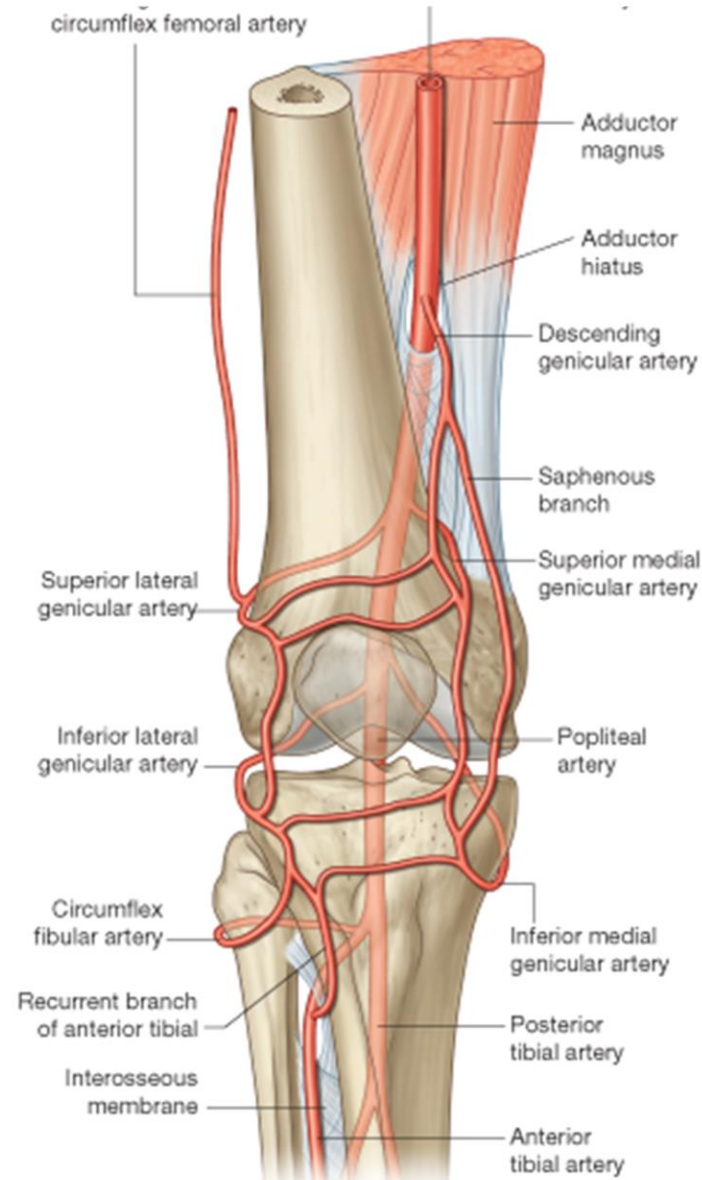

# VASCULARIZACIÓN DE LA ARTICULACIÓN COXOFEMORAL

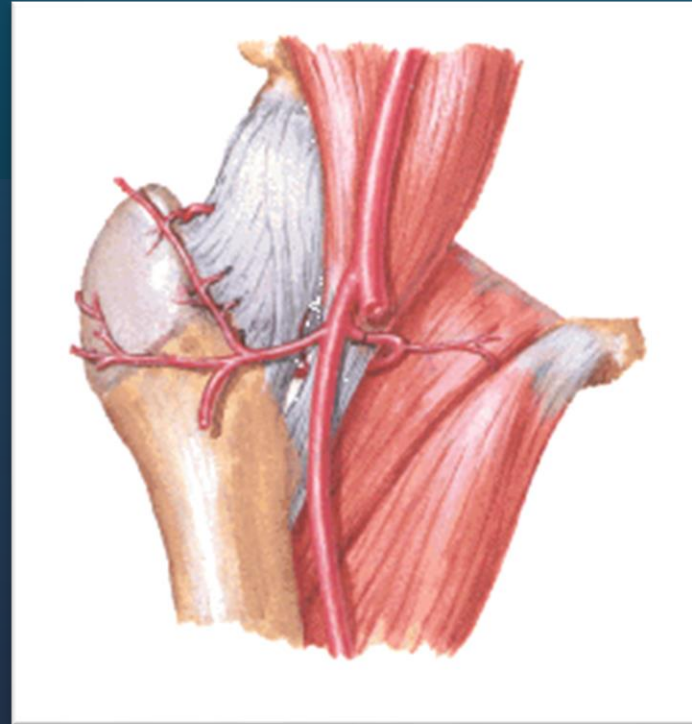

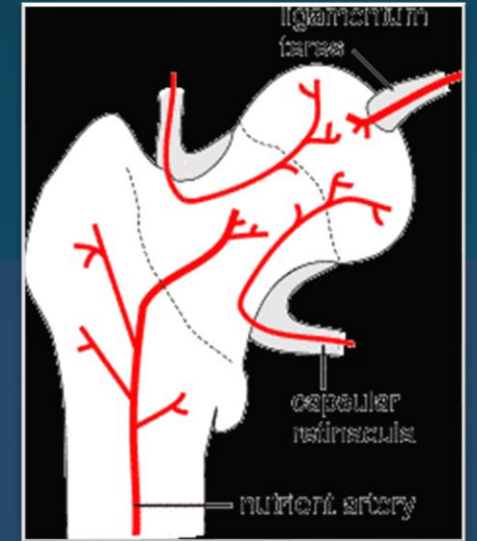

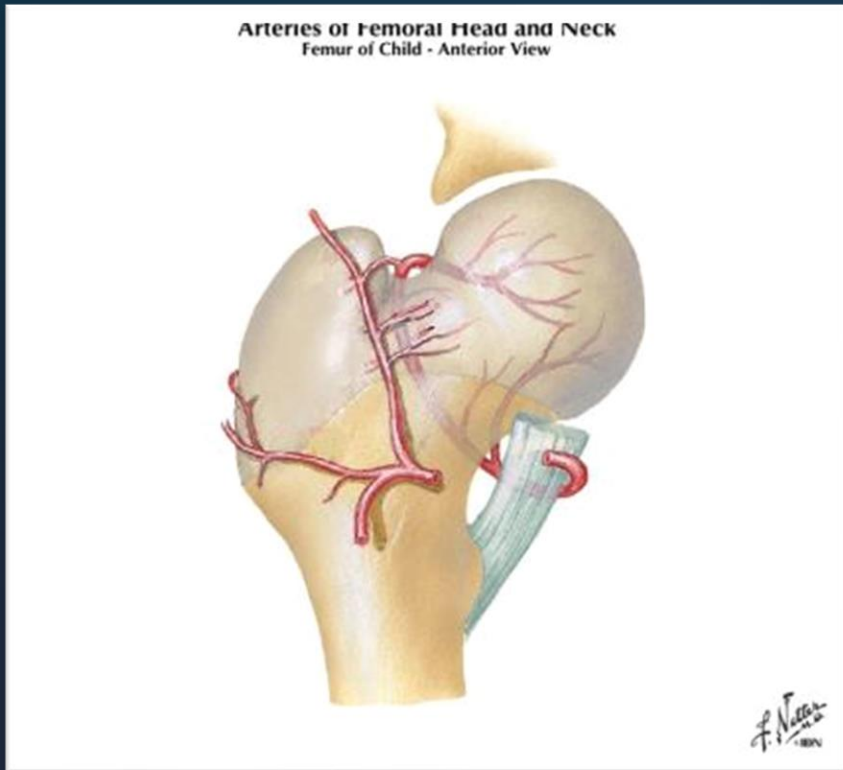

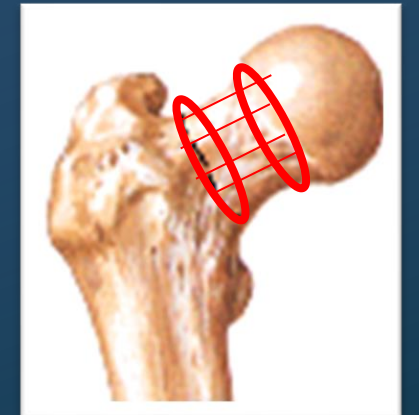

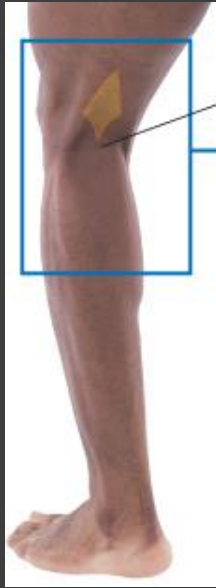

# FOSA POPLÍTEA PULSO 2

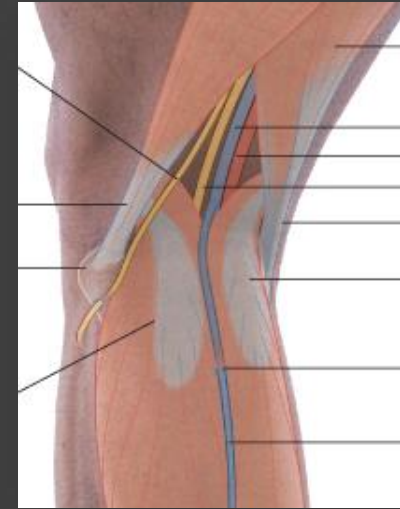

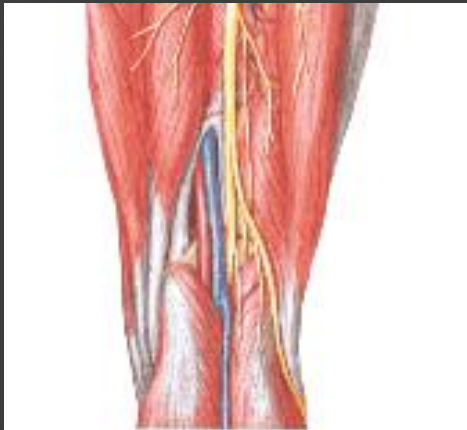

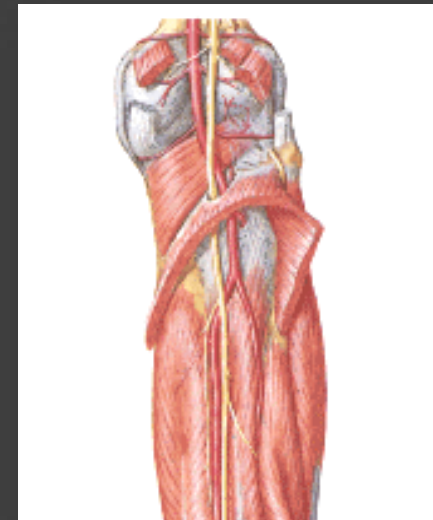

# PAQUETES VASCULONERVIOSOS

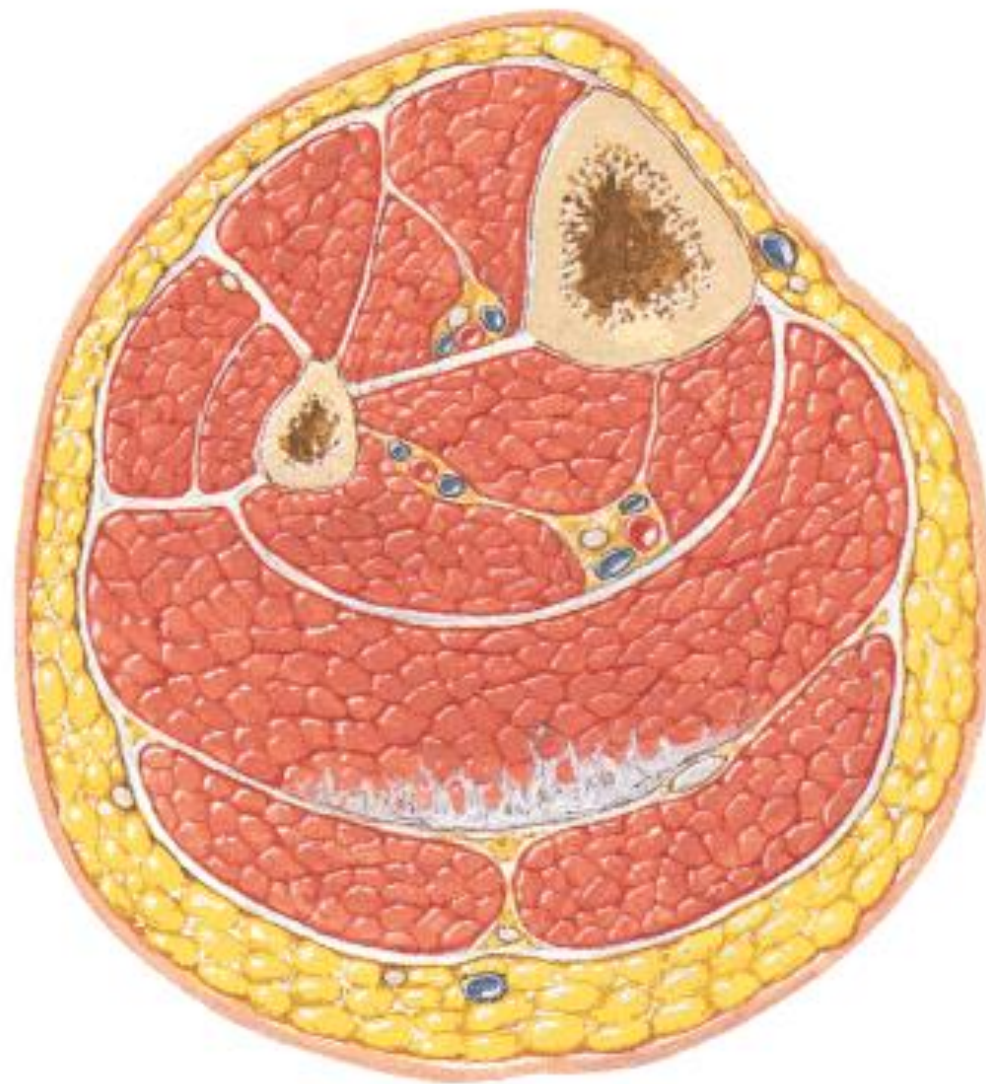

# IRRIGACIÓN DISTAL

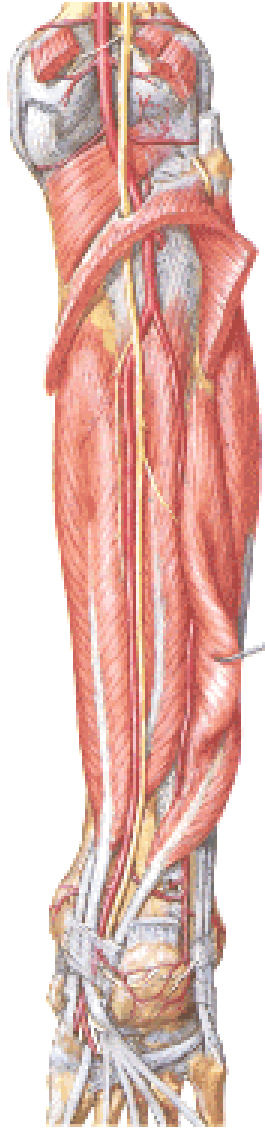

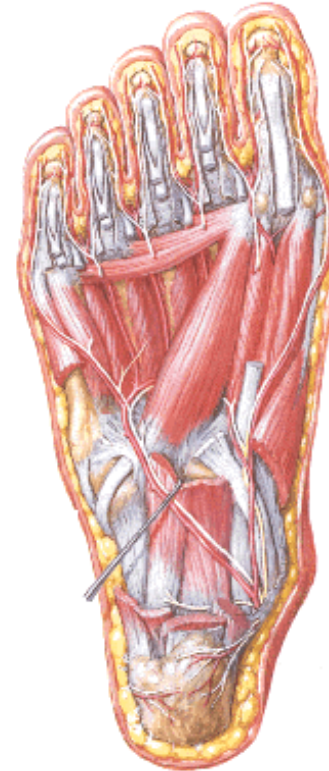

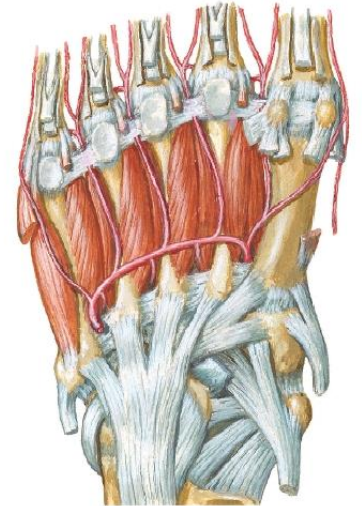

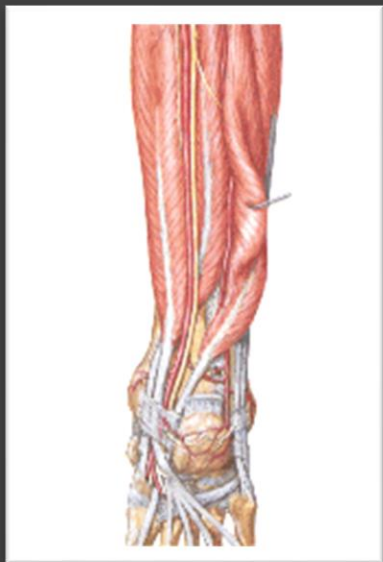

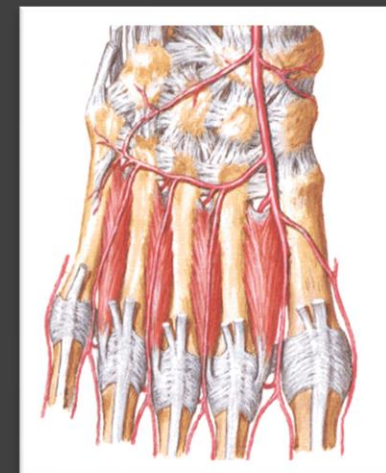

## PULSOS 3: PEDIOS



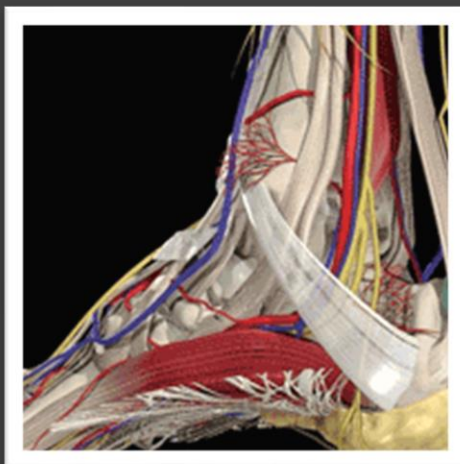

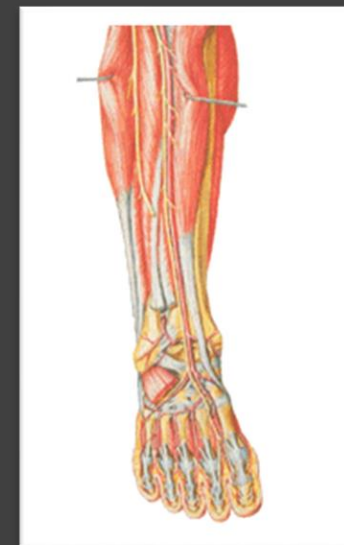

# DRENAJE VENOSO PROFUNDO



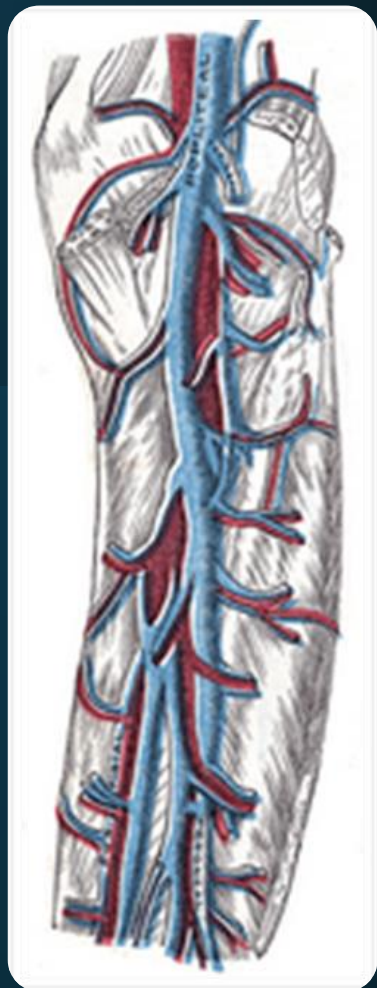

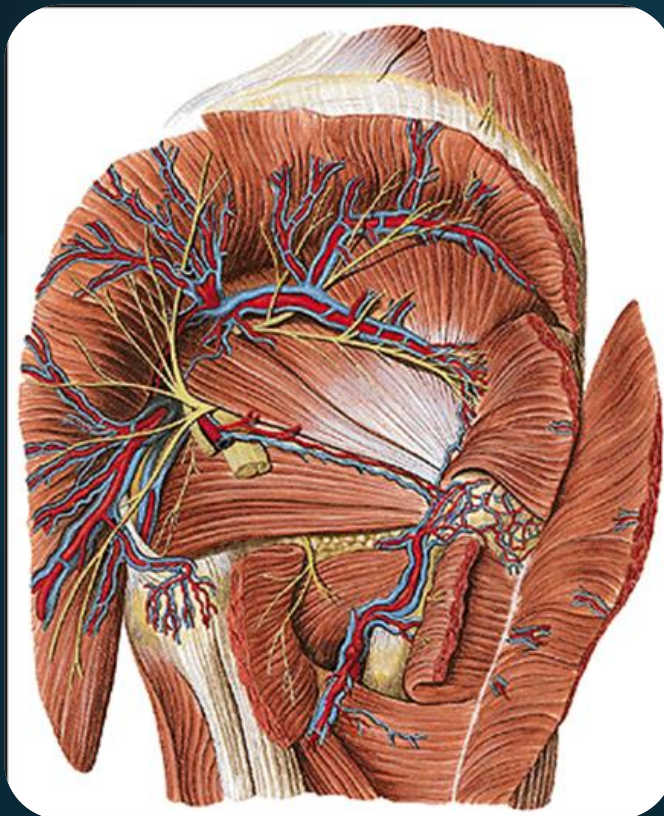

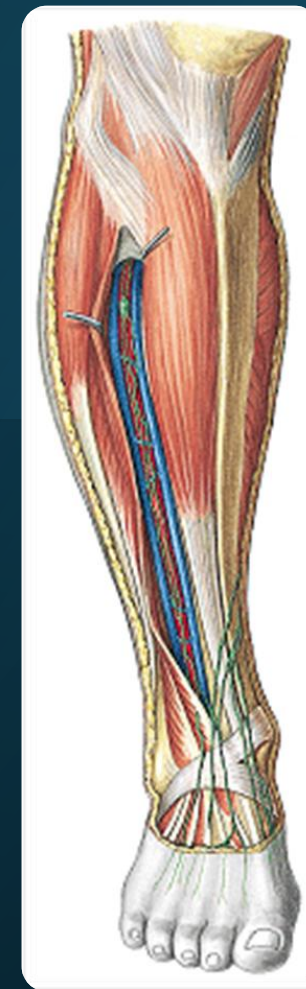

# DRENAJE VENOSO SUPERFICIAL



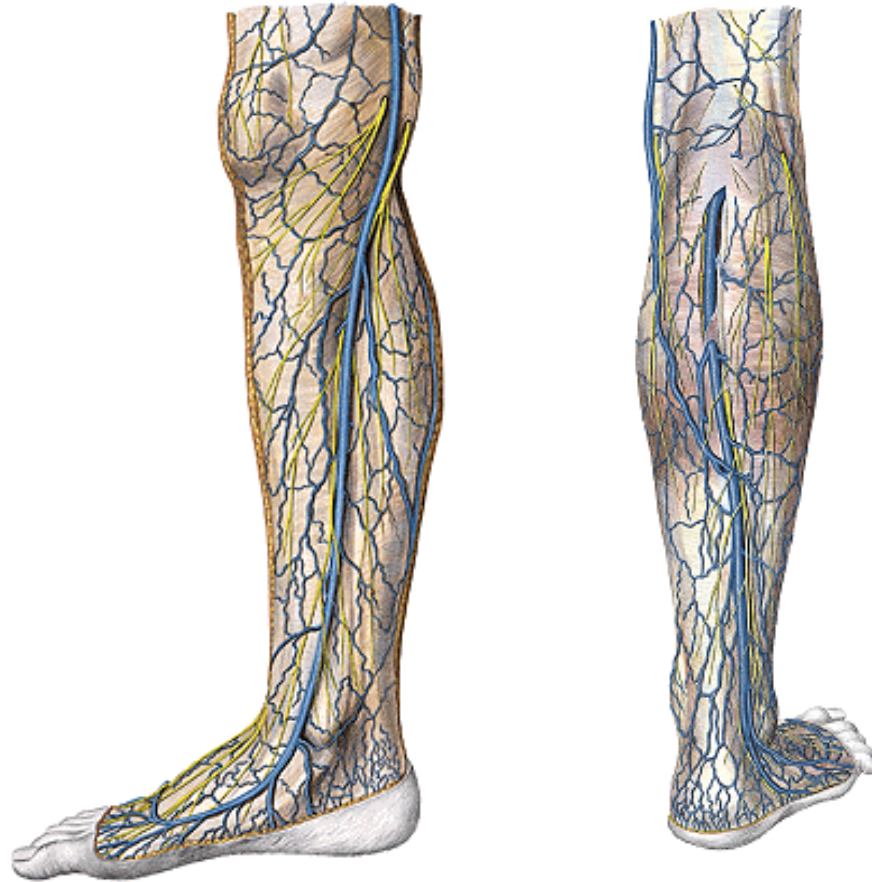

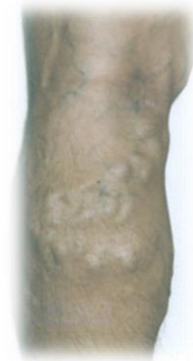

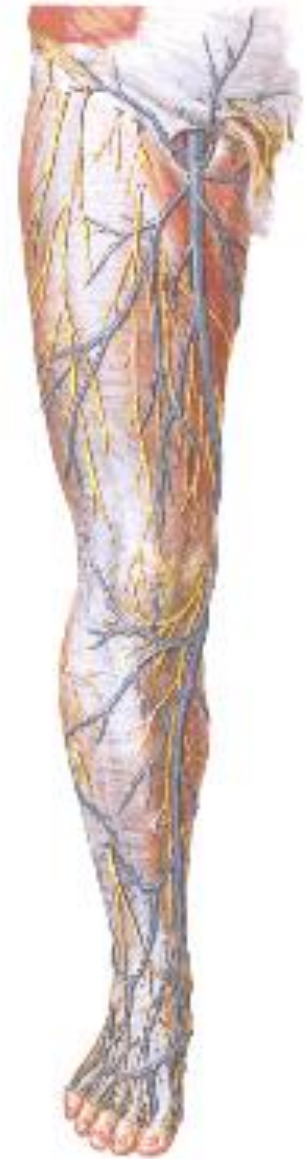

# DRENAJE LINFÁTICO



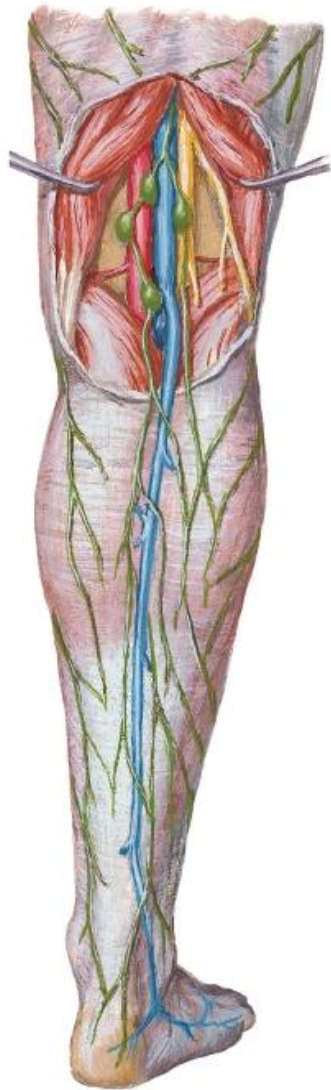

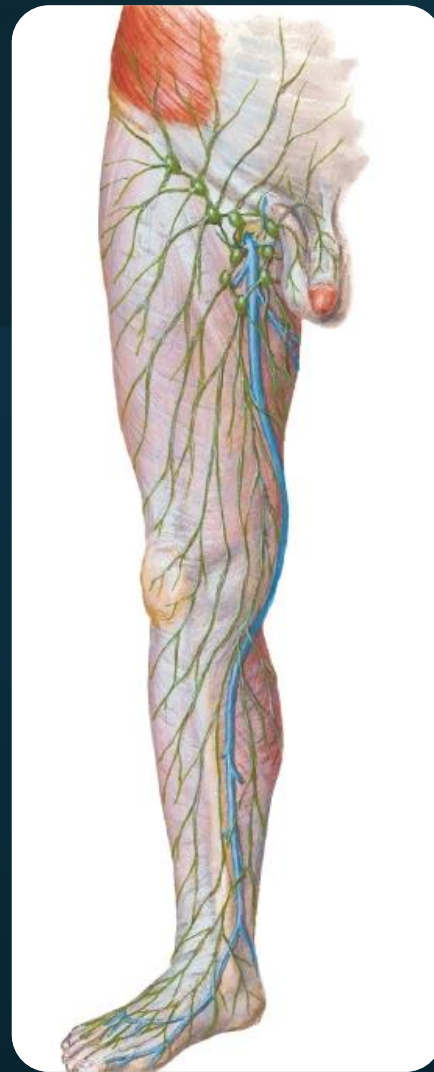

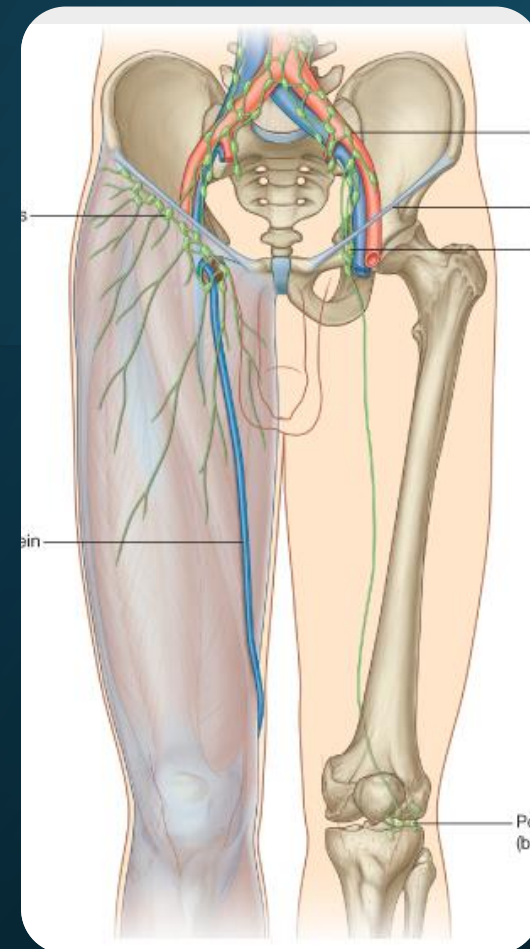

# LINFONDOS FEMORALES (INGUINALES SUPERFICIALES)



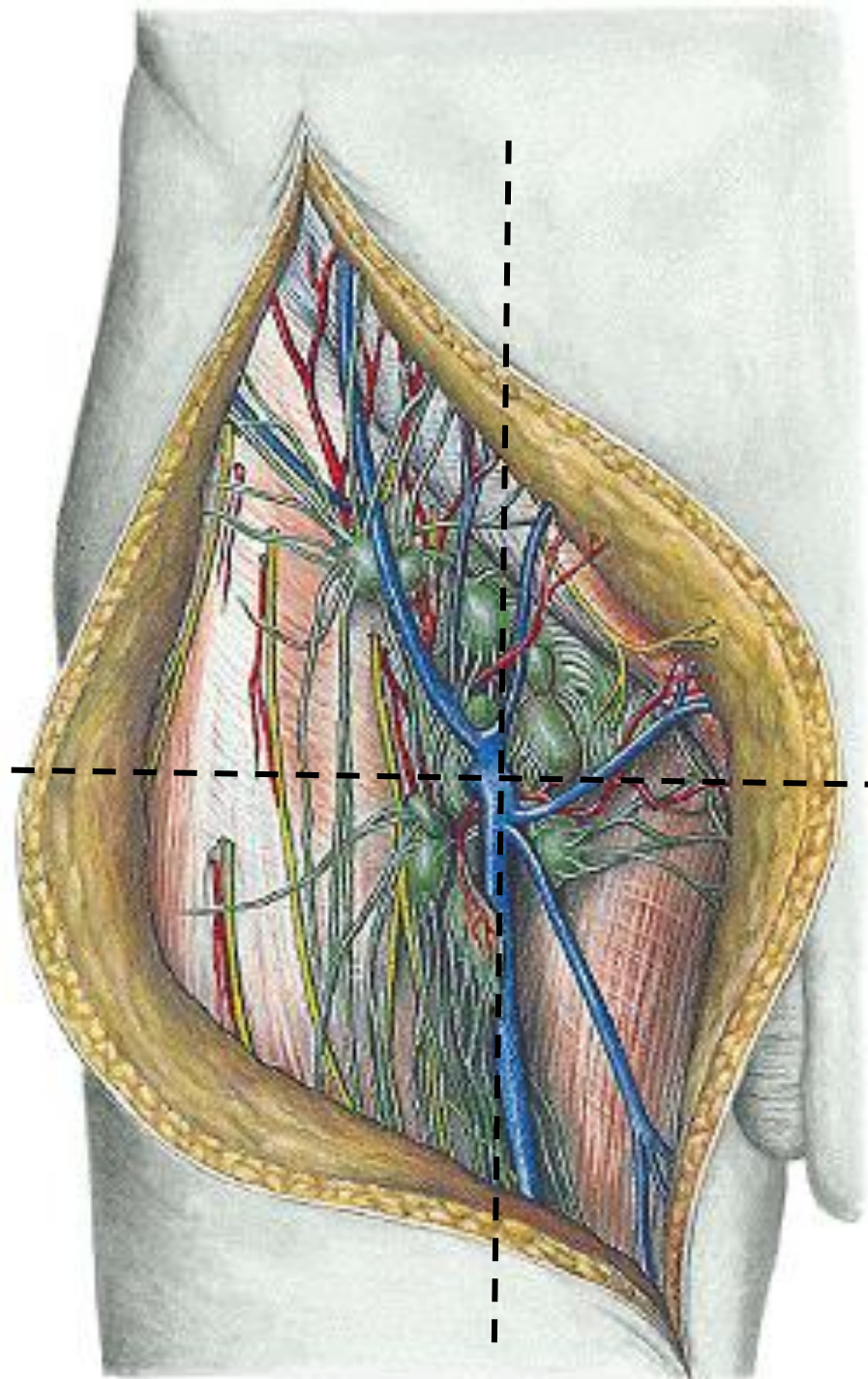

# DRENAJE PROXIMAL



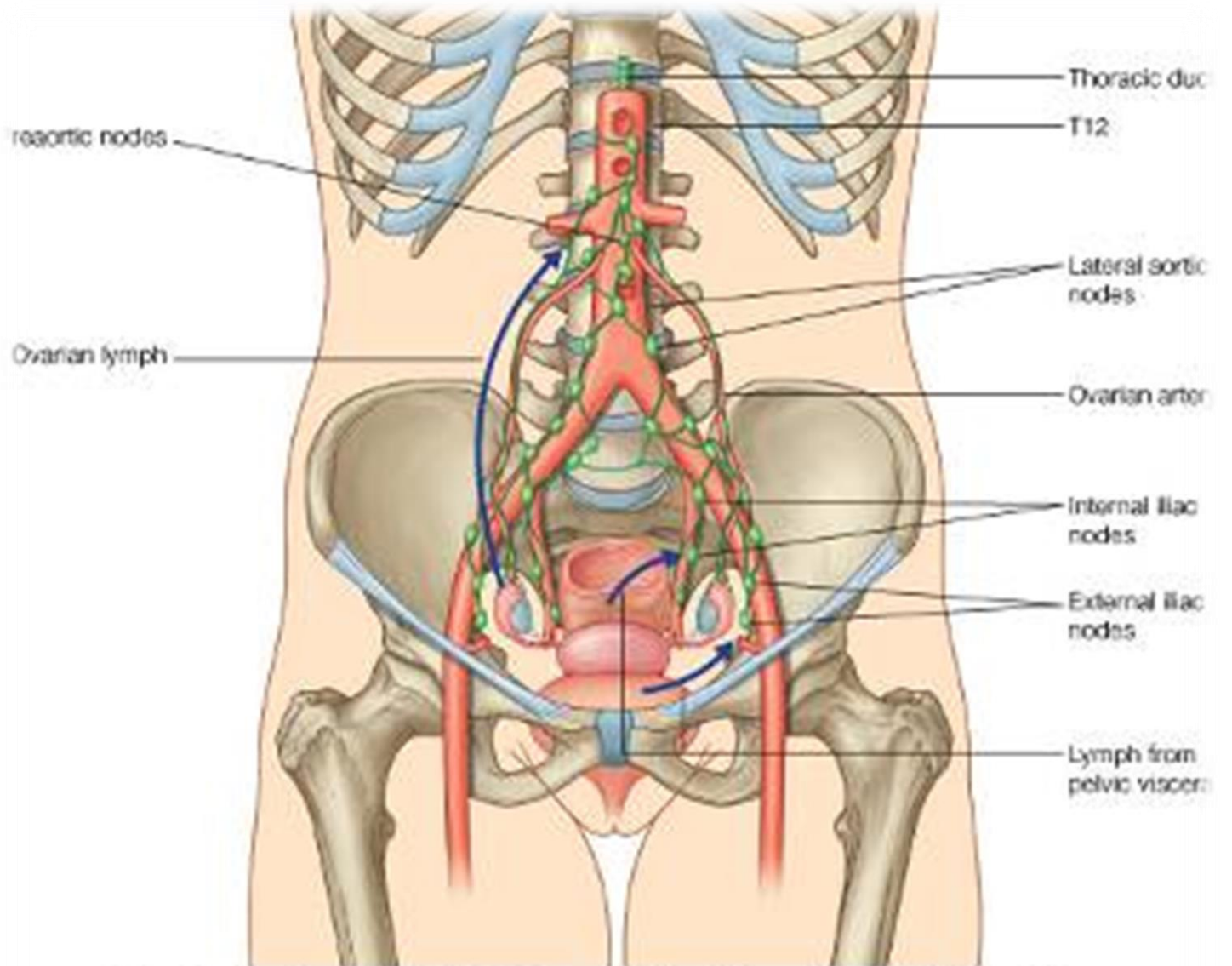

© Elsevier, Drake et al: Gray's Anatomy for Students - [www.studentconsult.com](http://www.studentconsult.com)