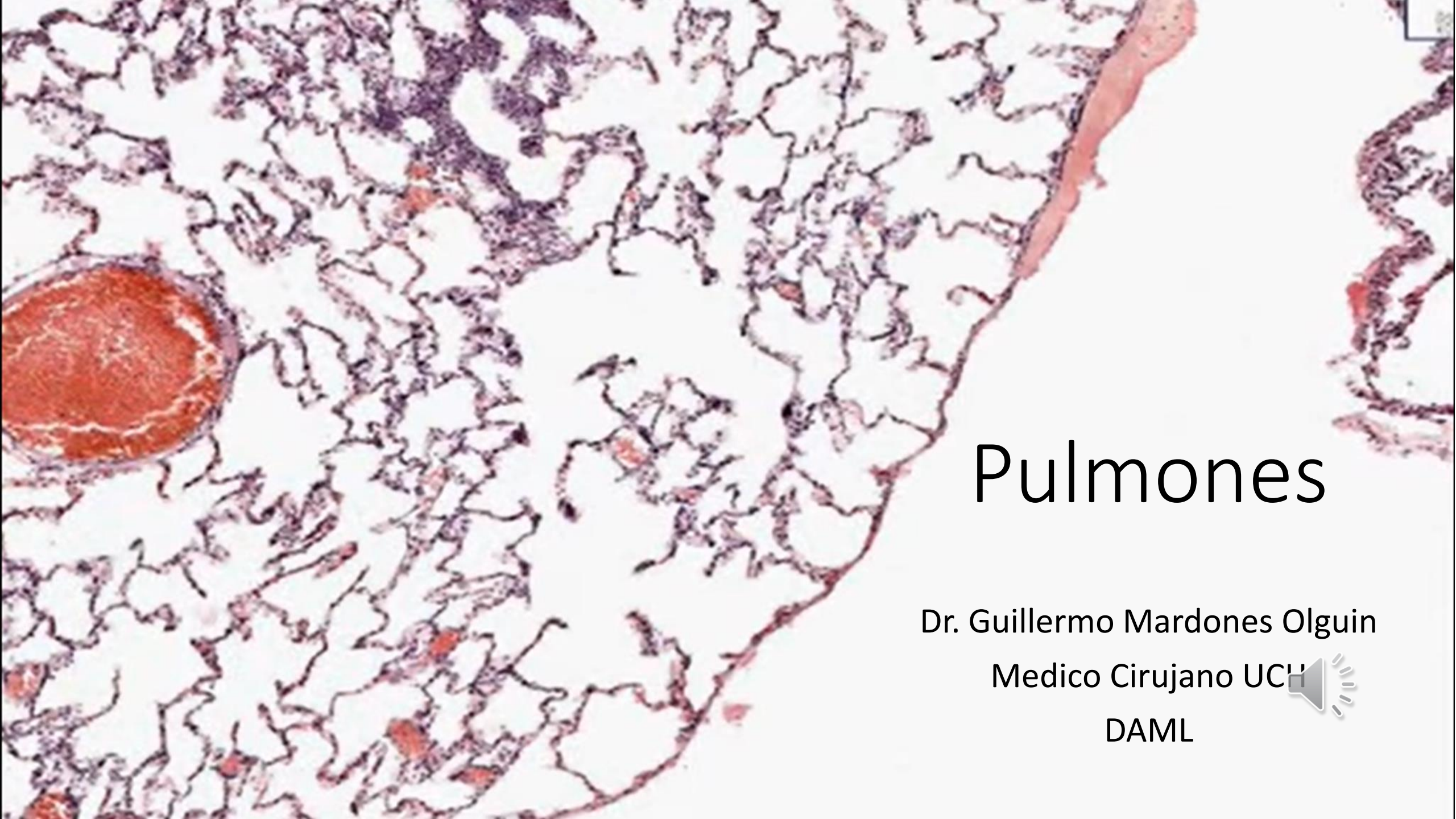




Pulmones

Dr. Guillermo Mardones Olguin

Medico Cirujano UC

DAML

Sistema Respiratorio

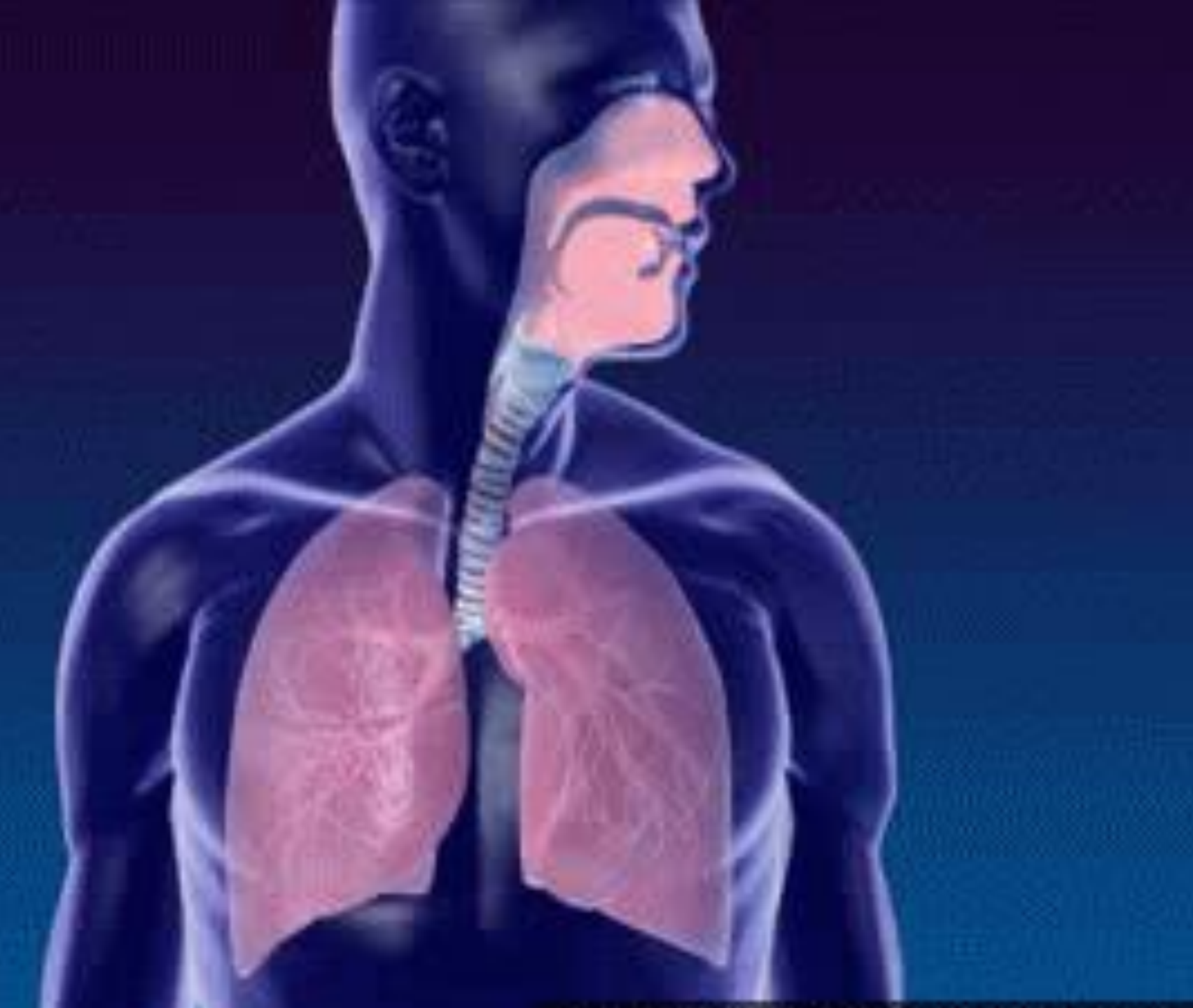

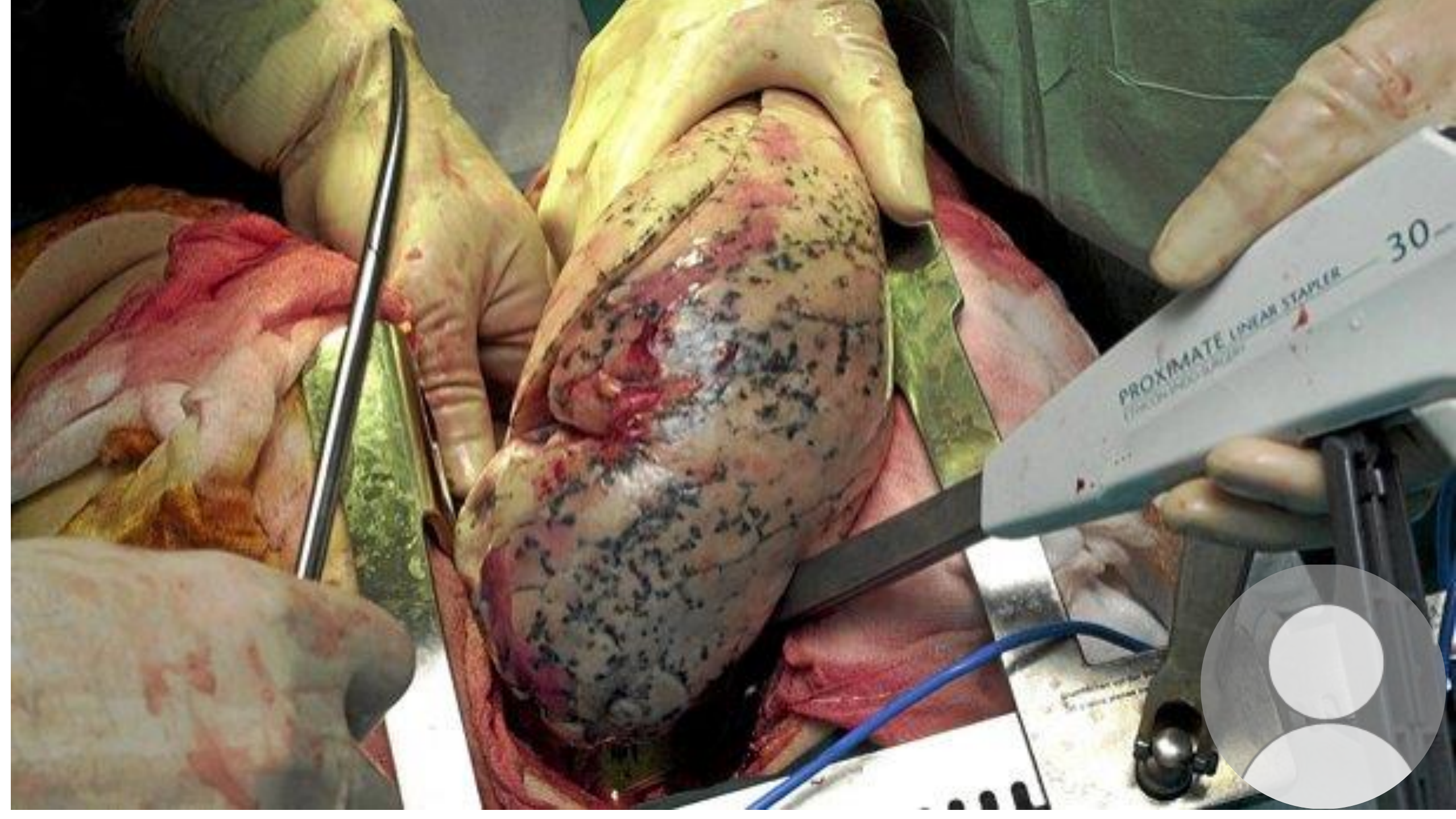

Pulmones

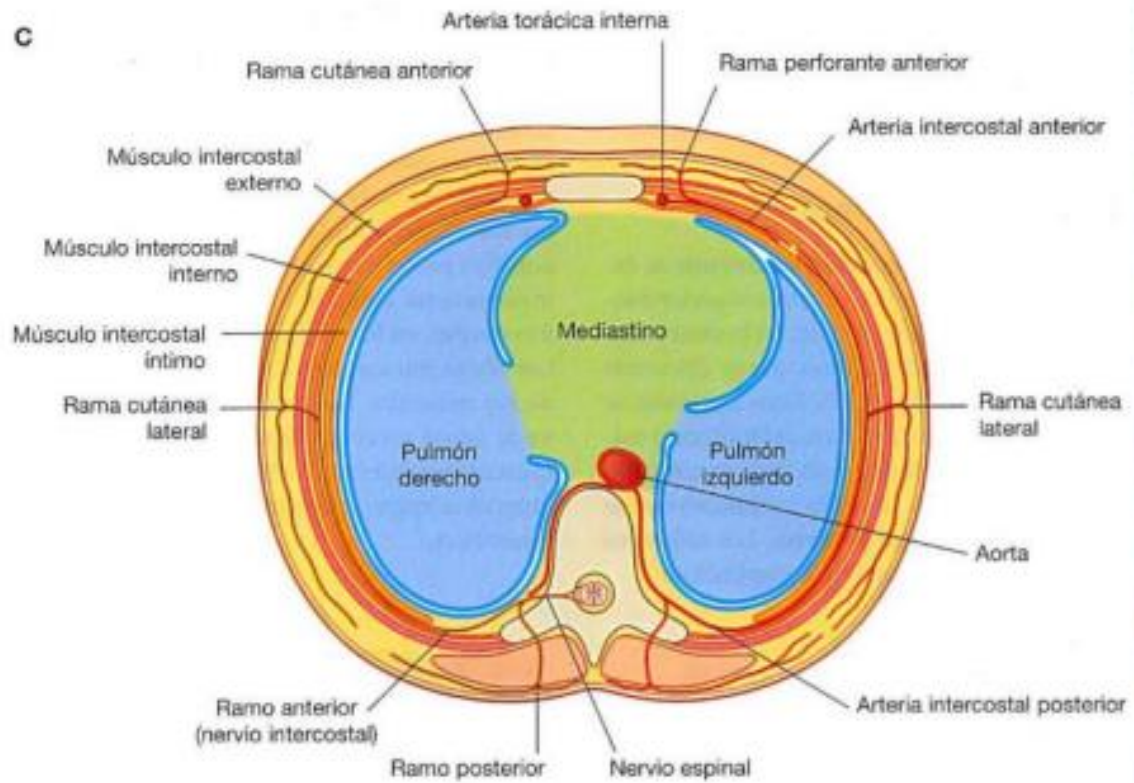

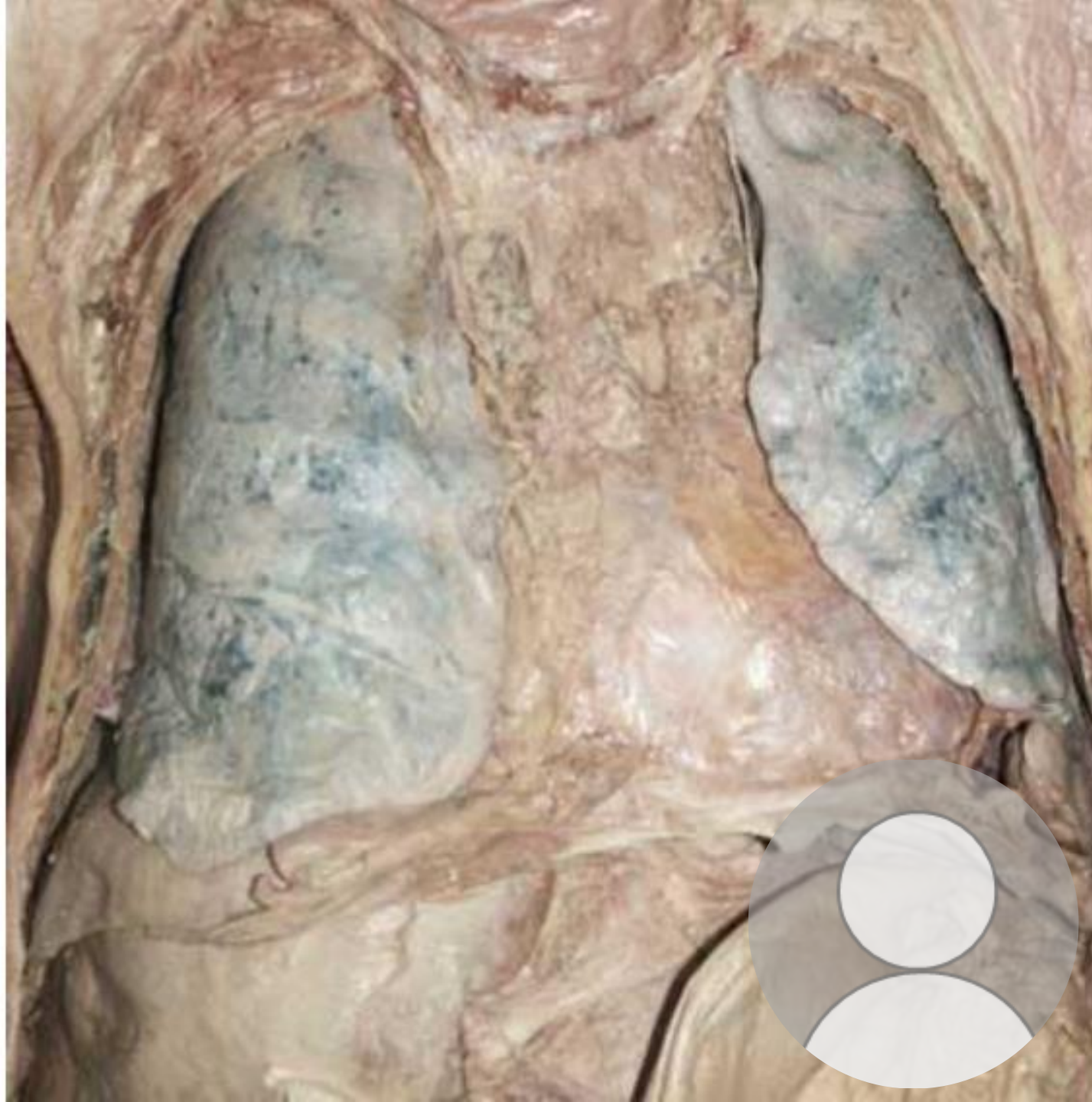

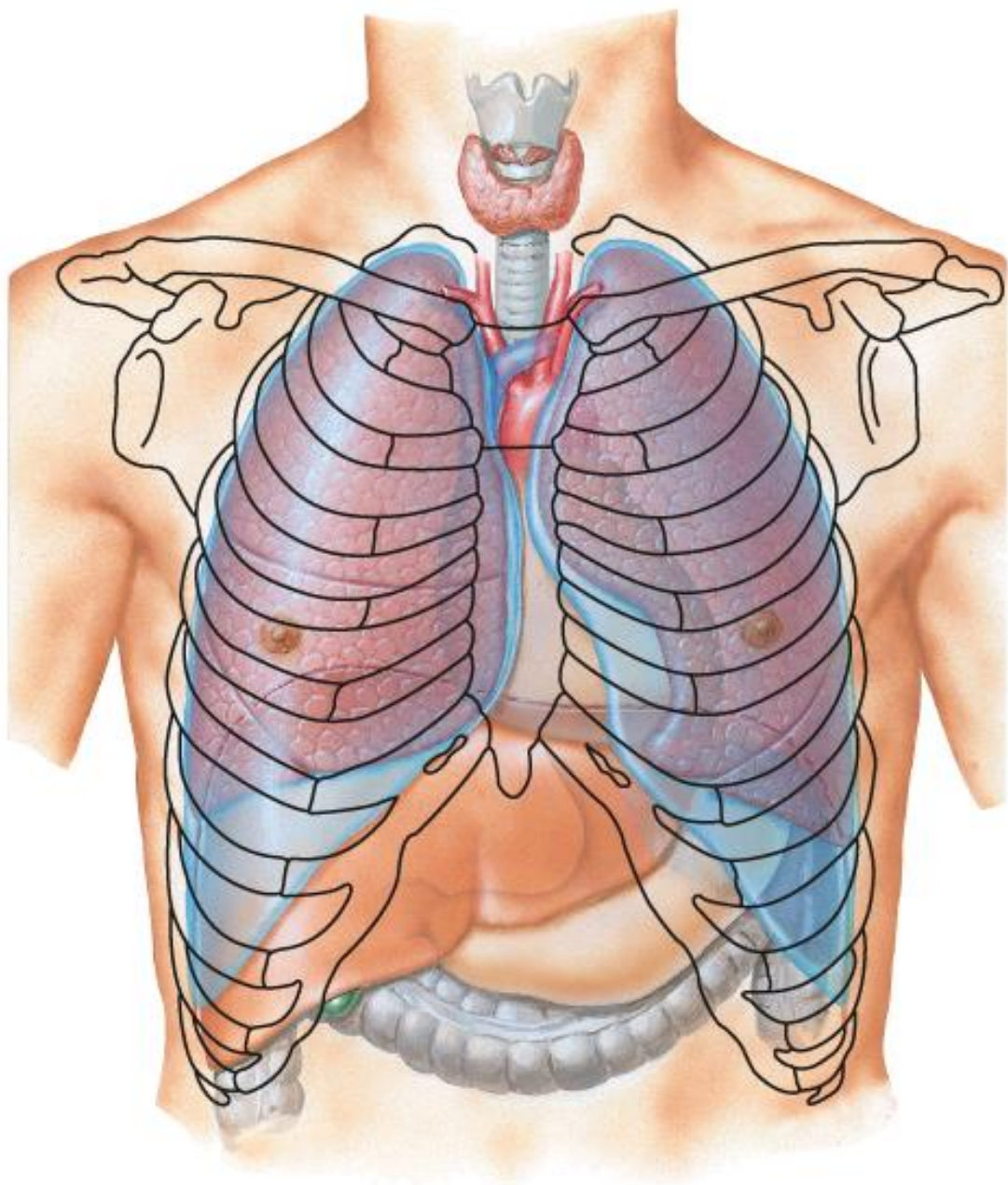

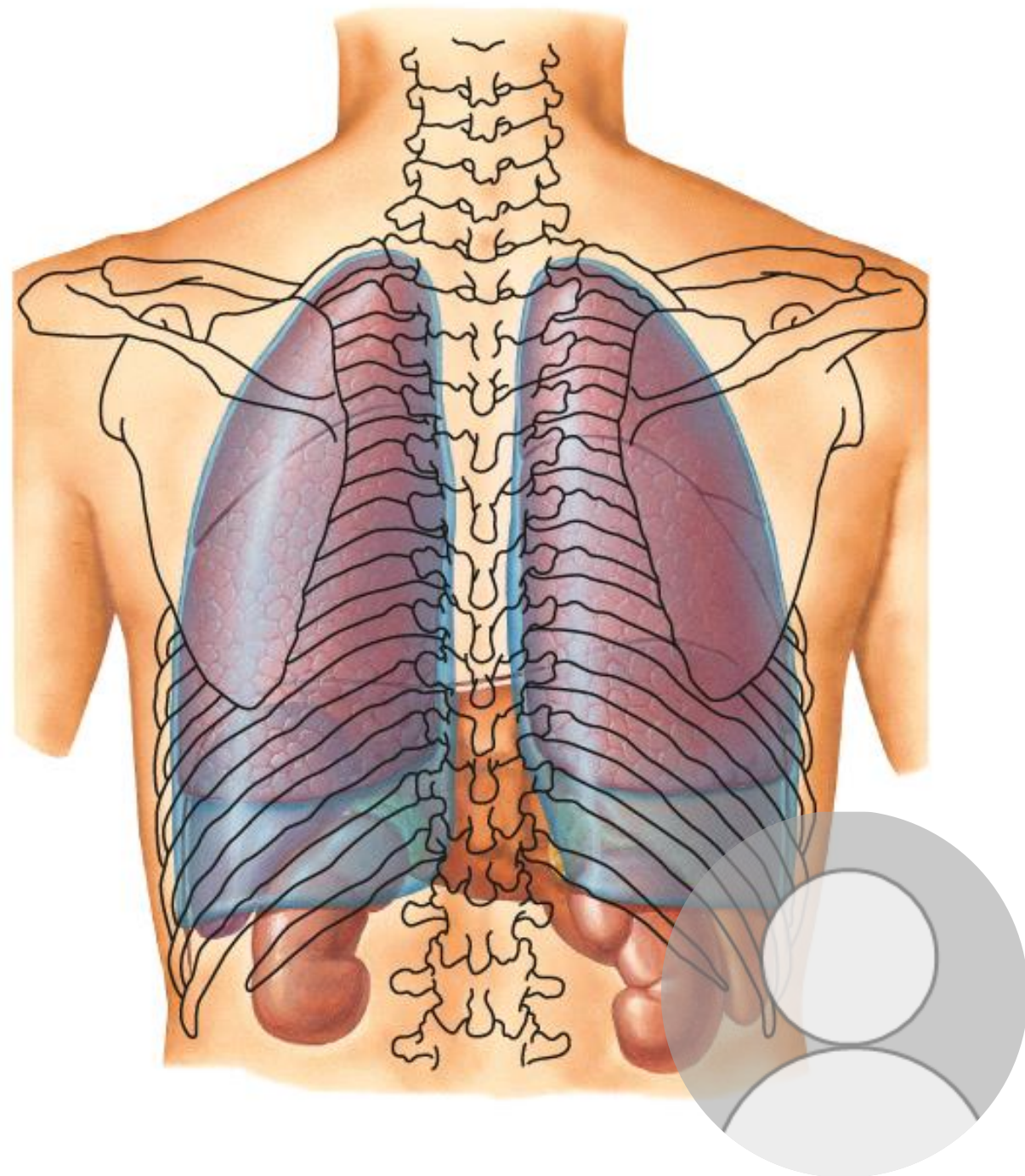

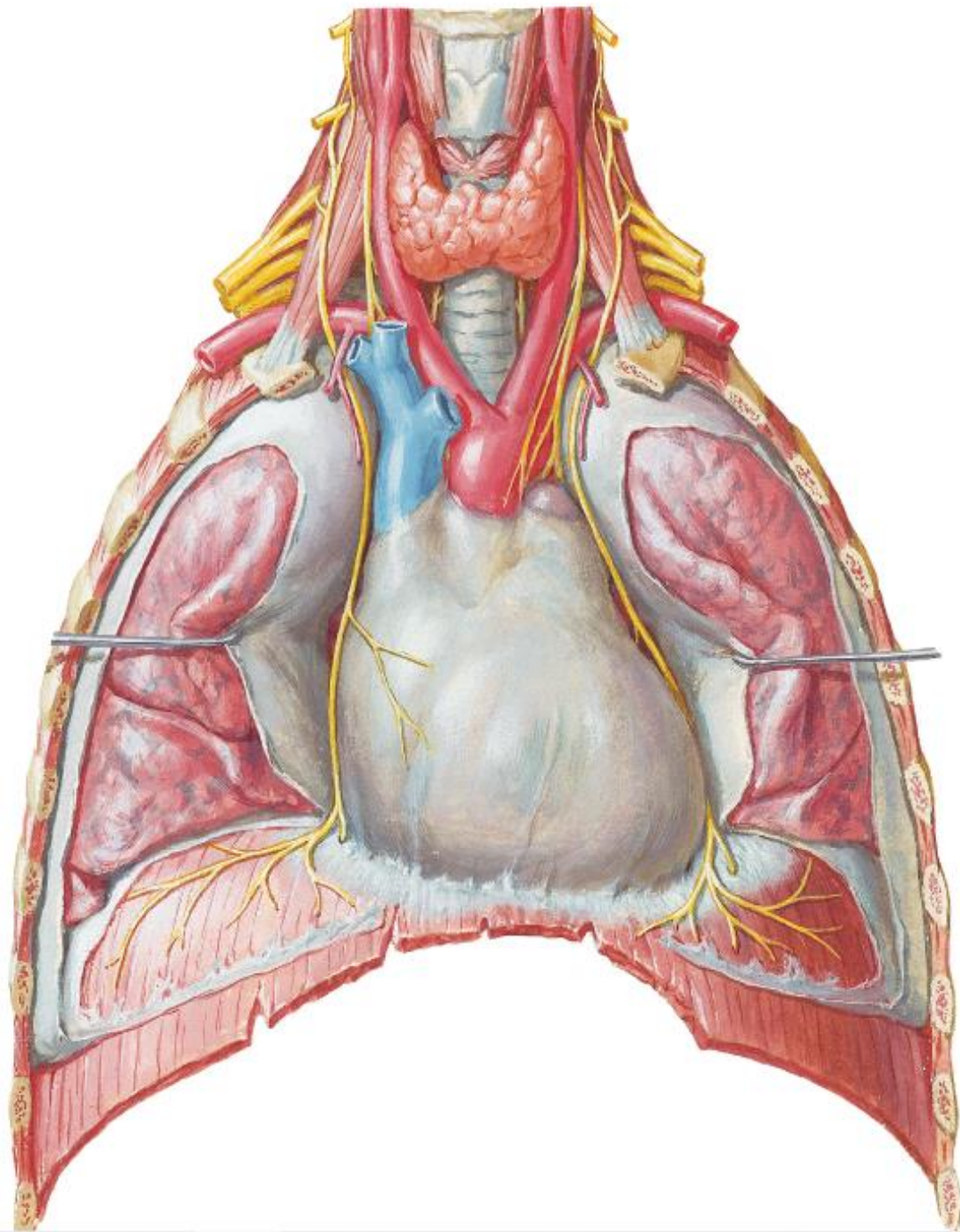

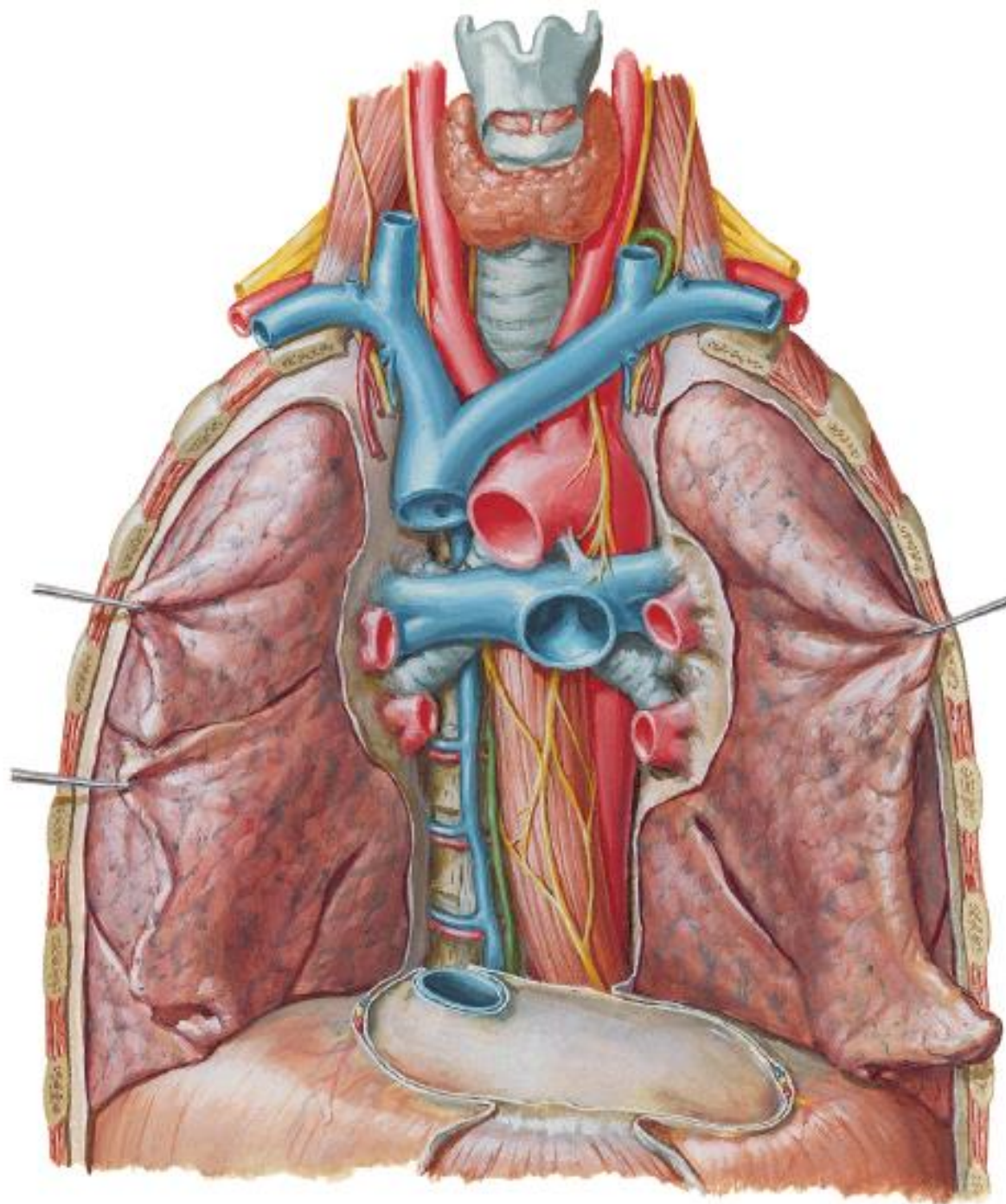

A



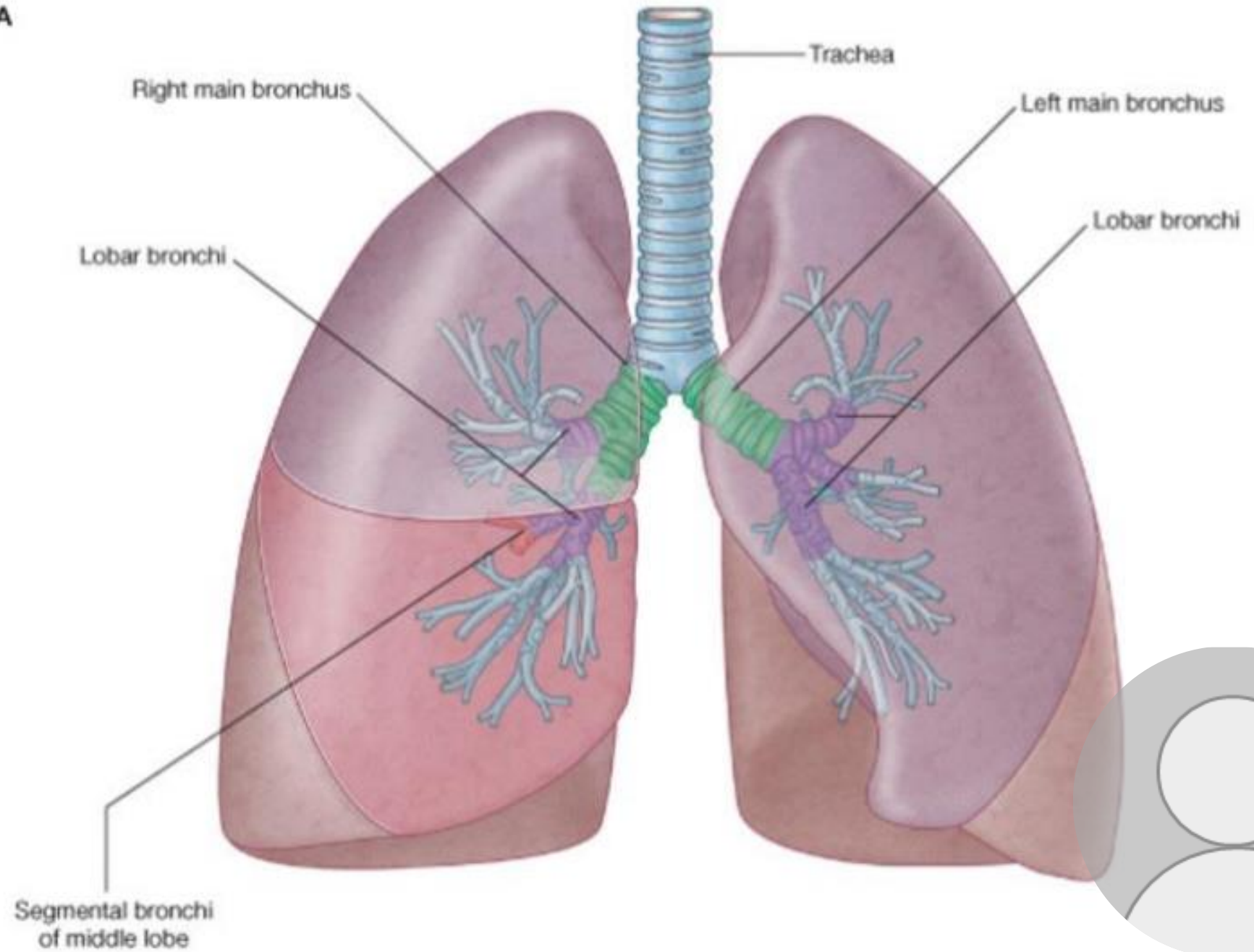

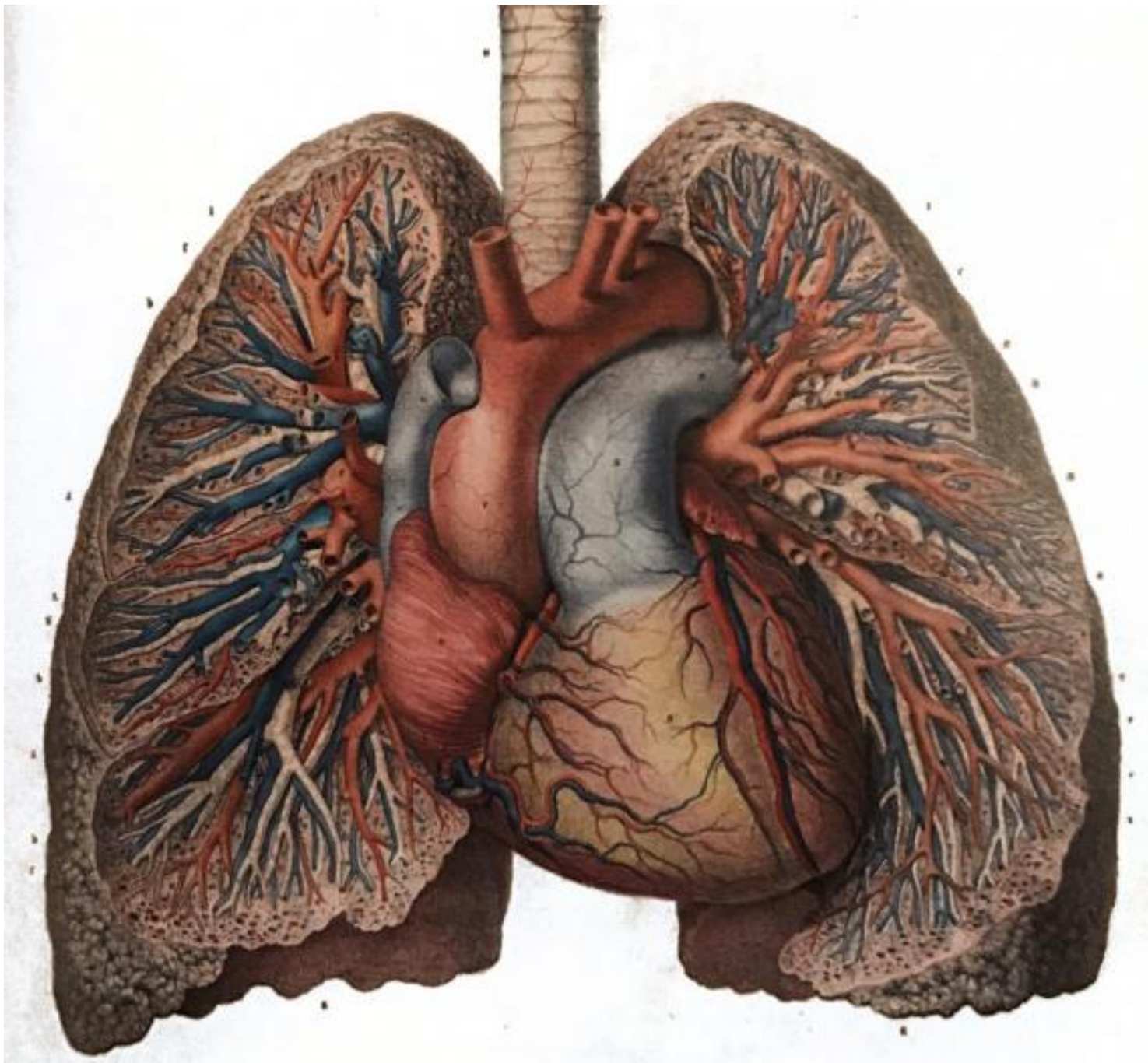

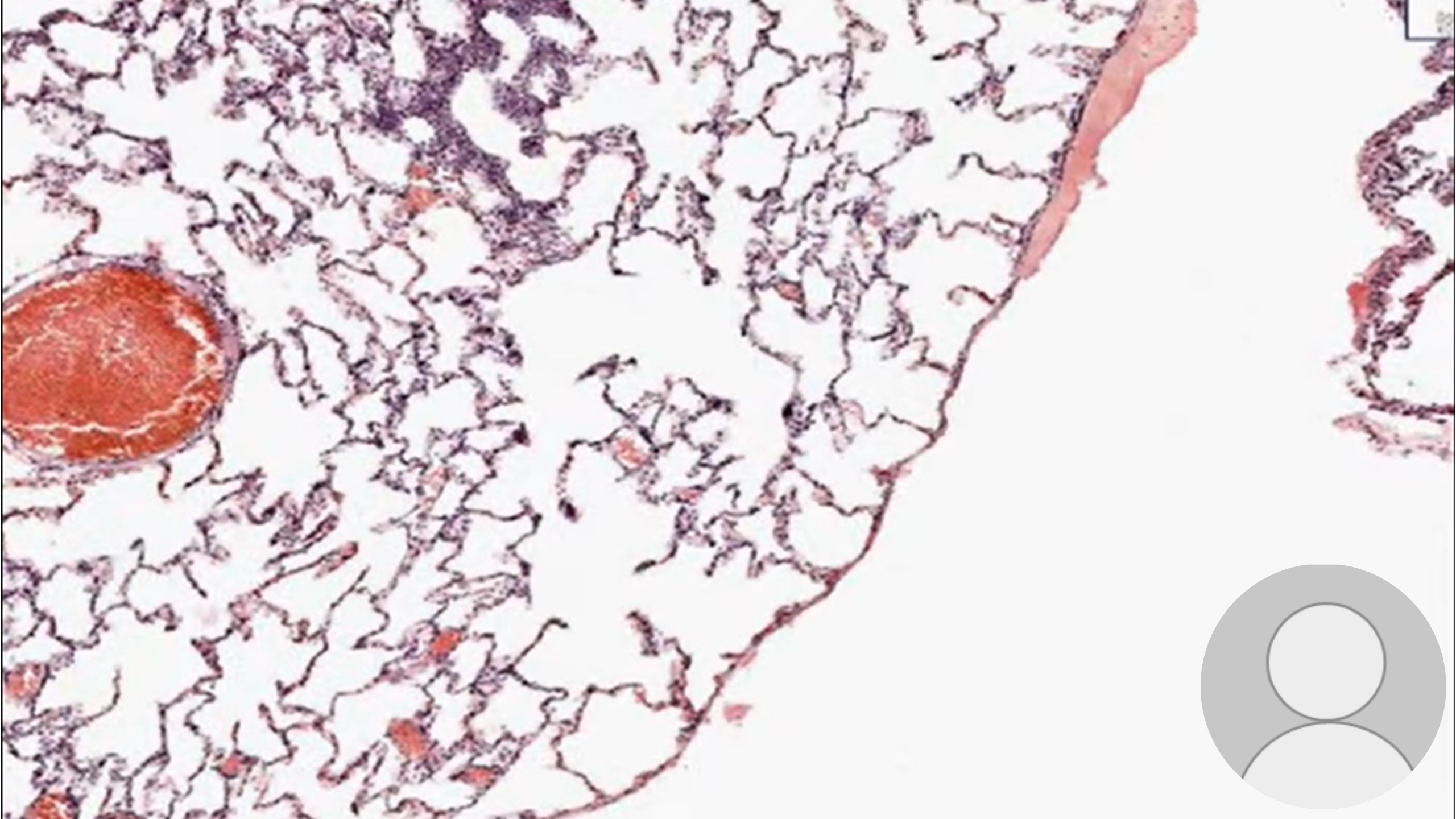

Configuración externa

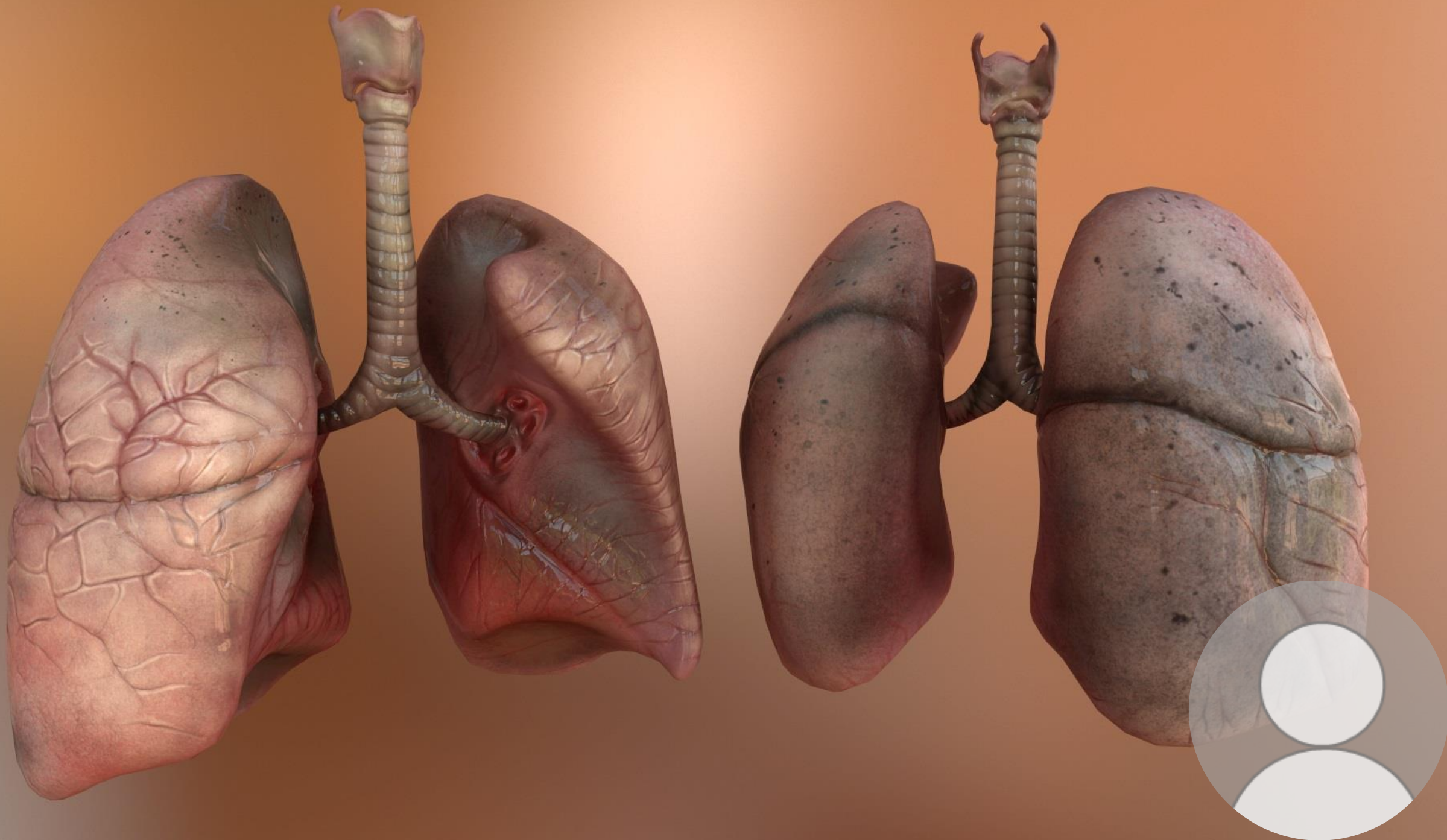

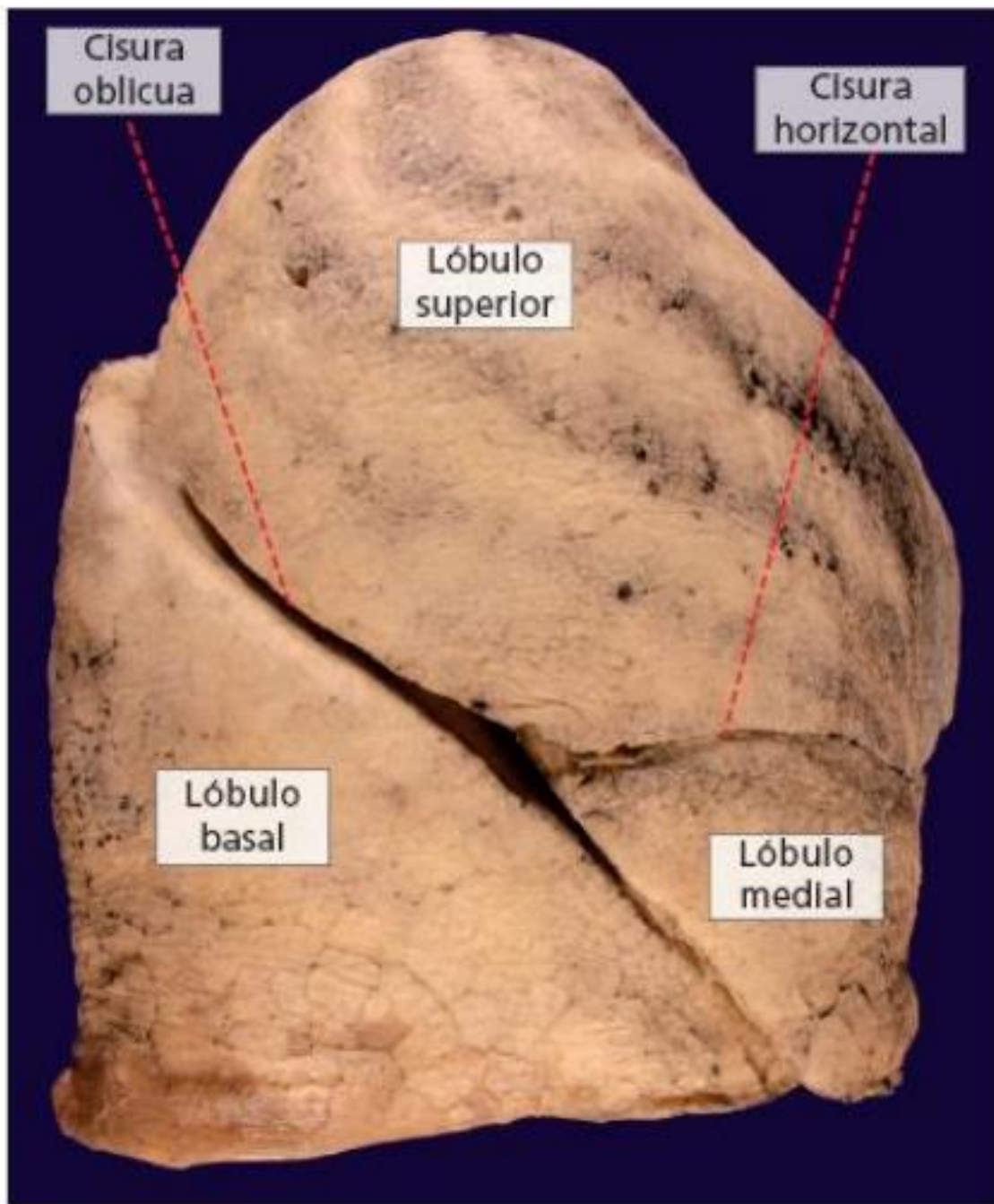

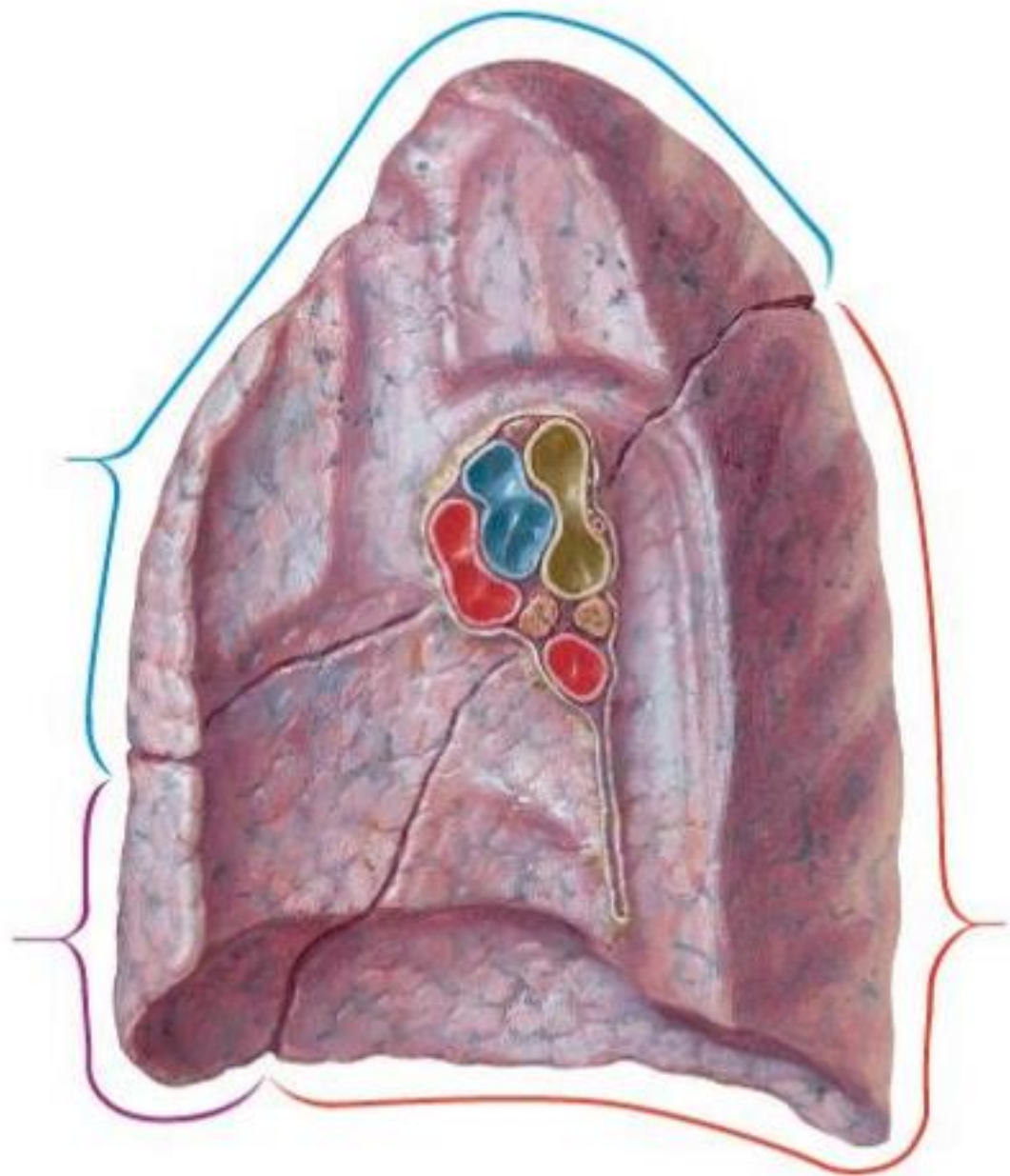

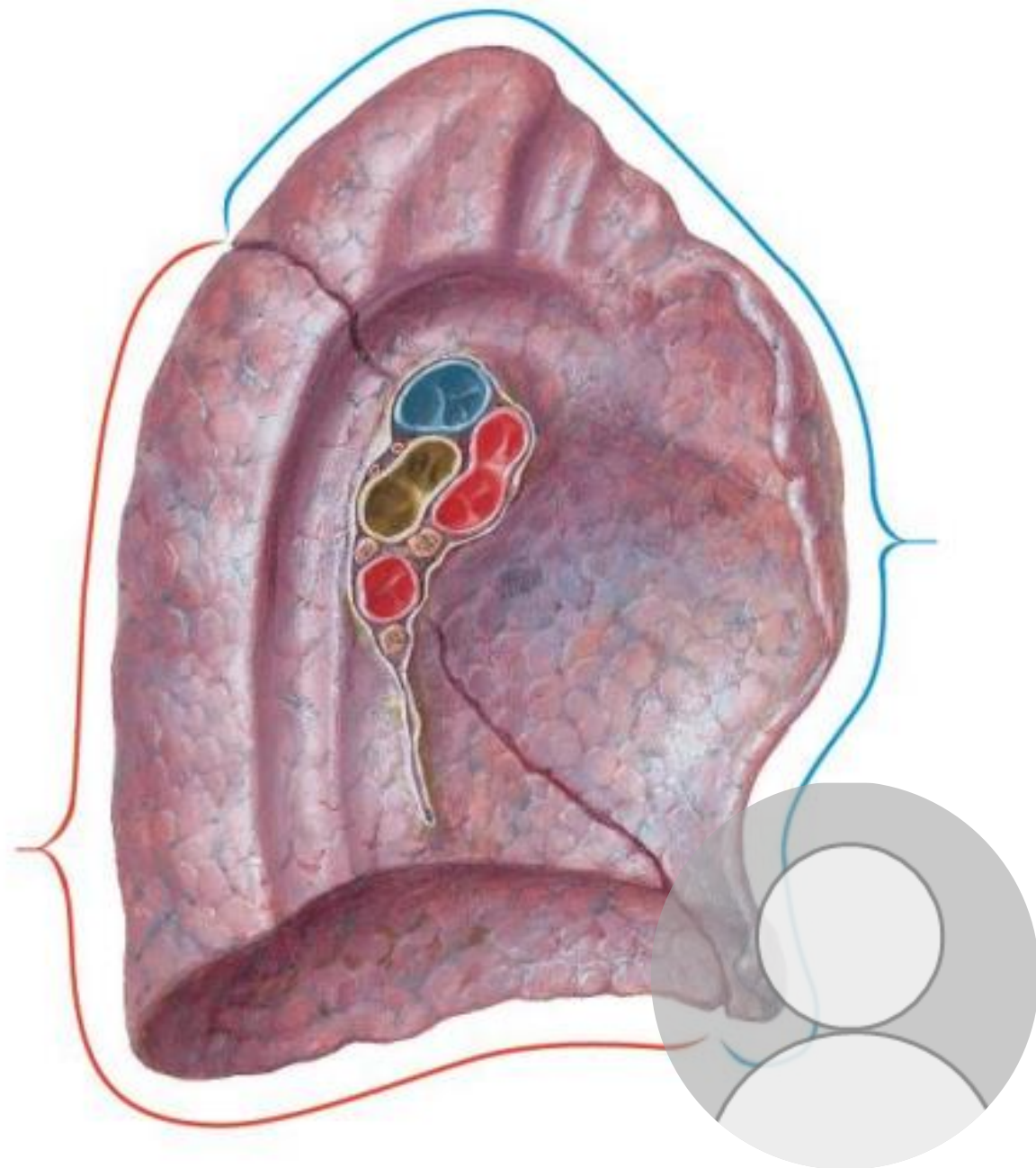

Segmentos



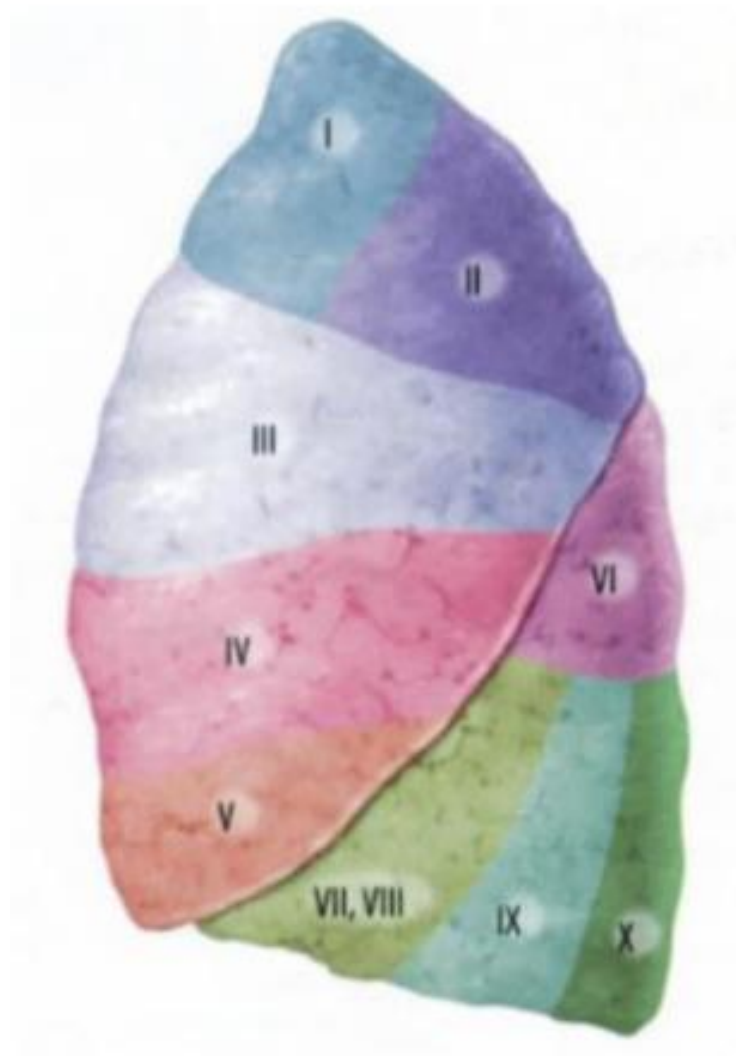

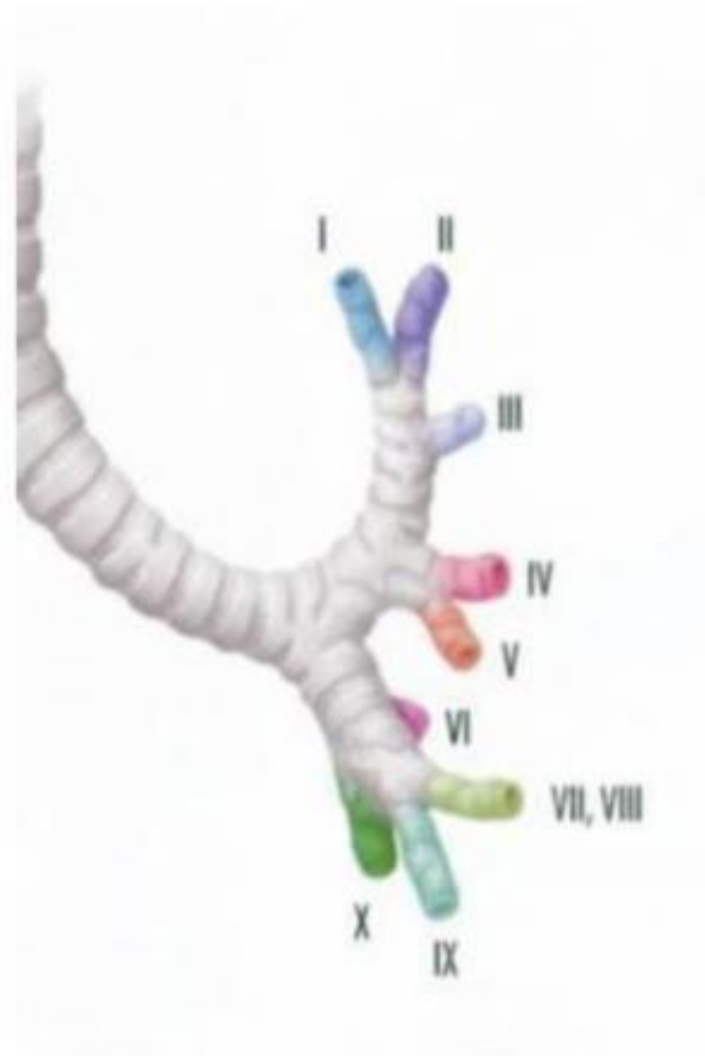

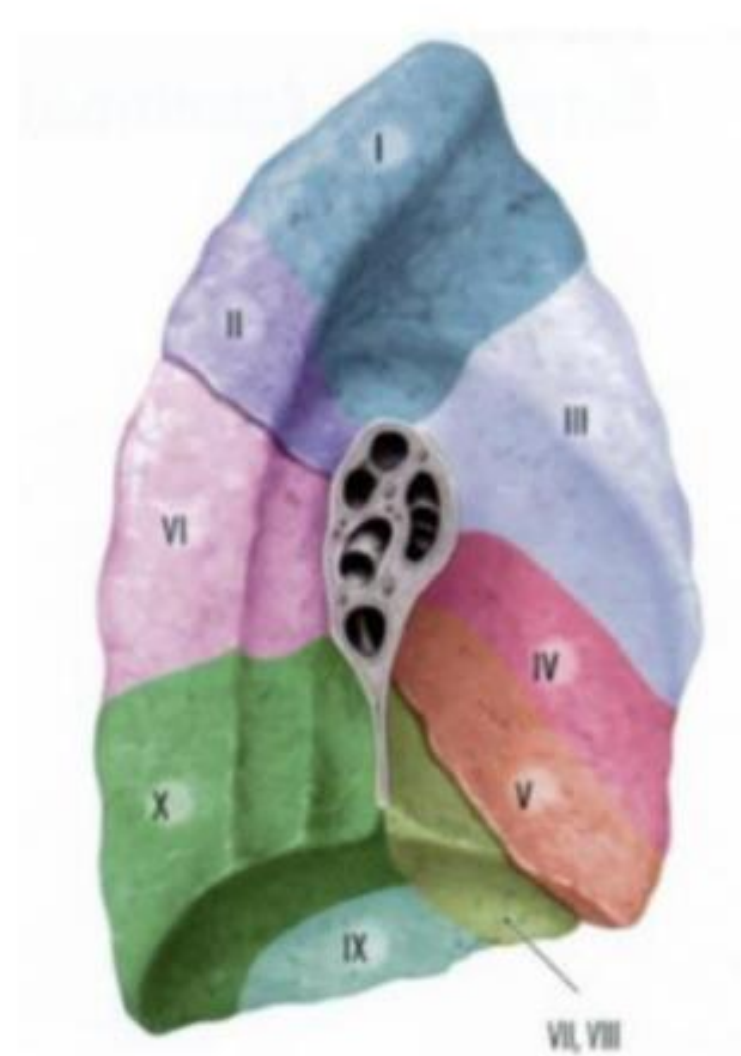

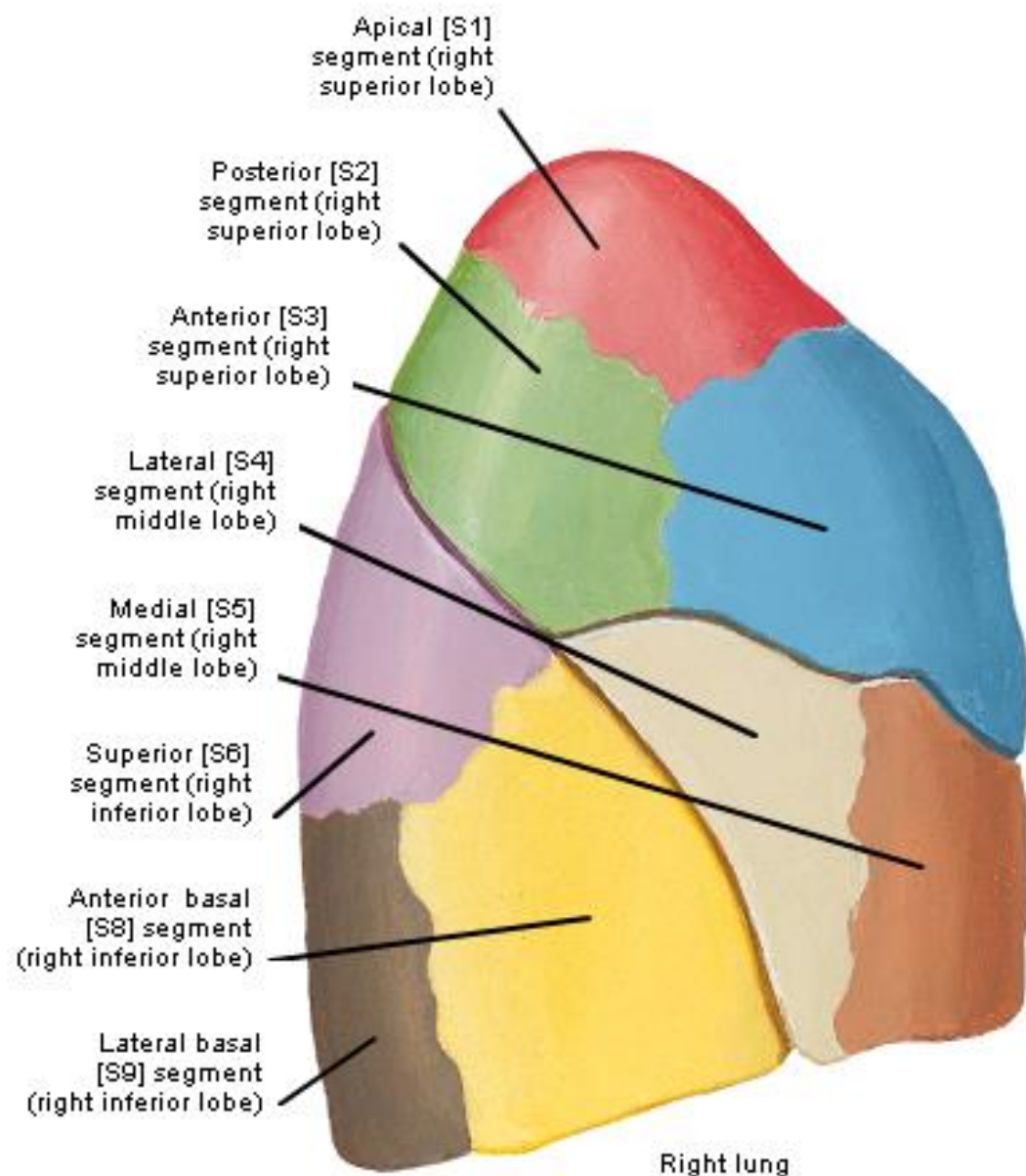

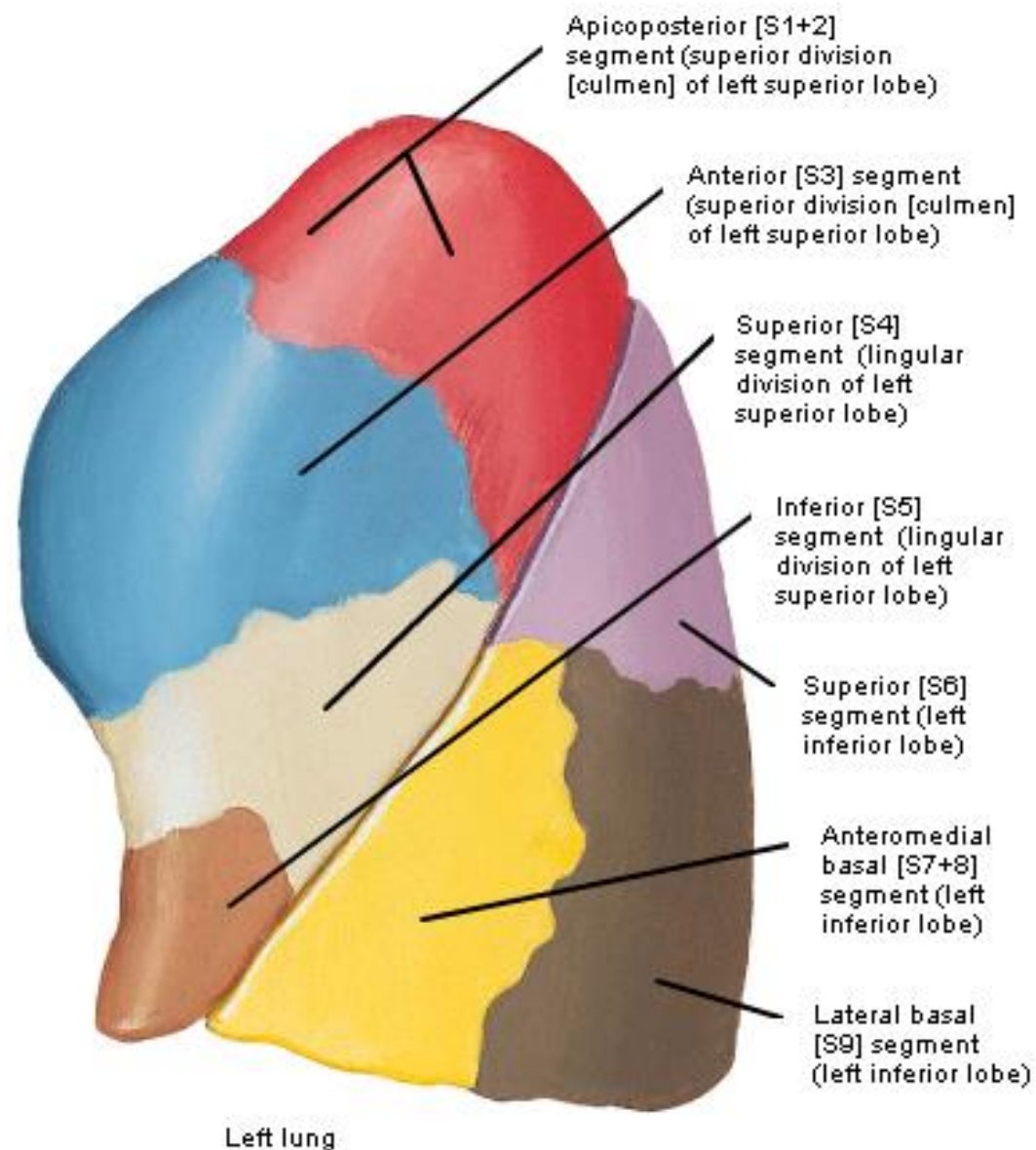

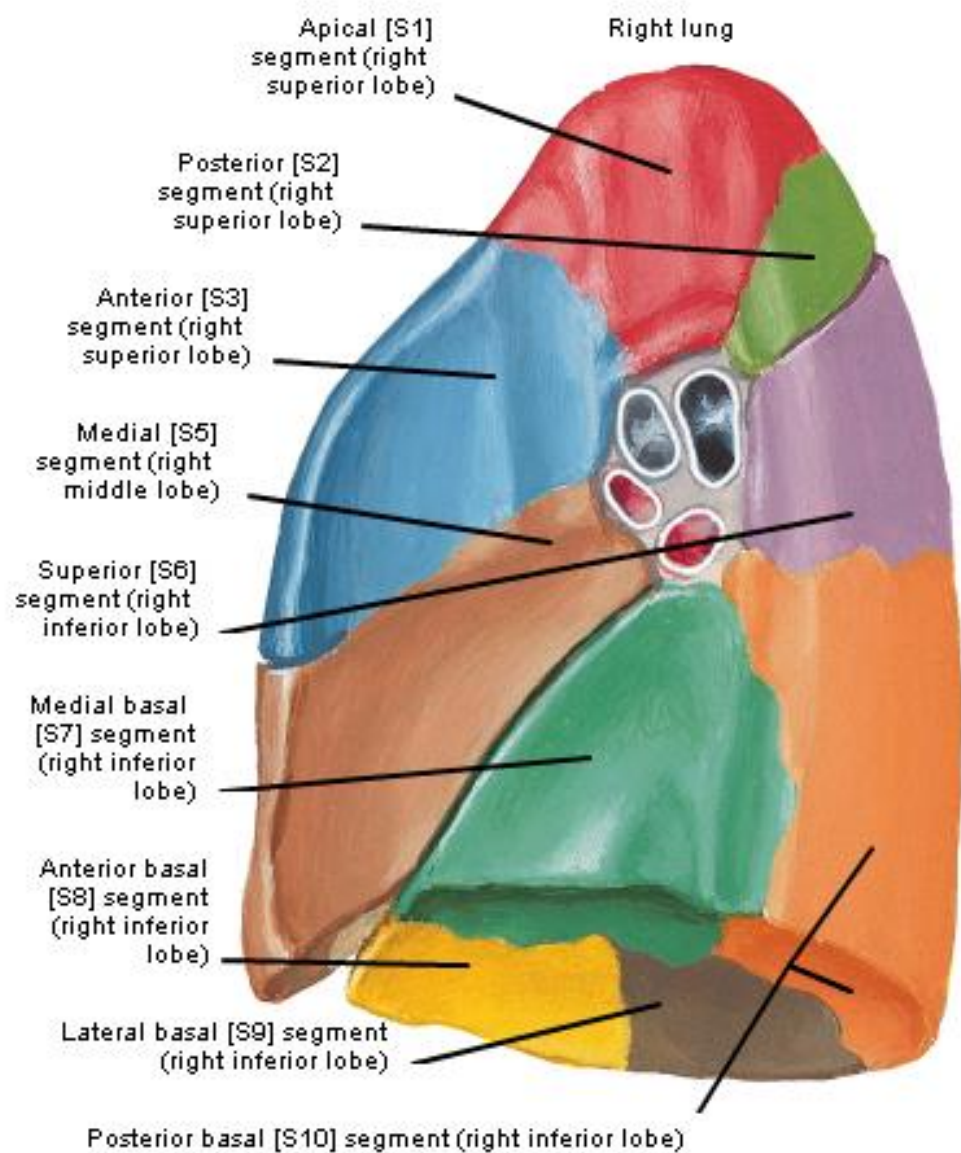

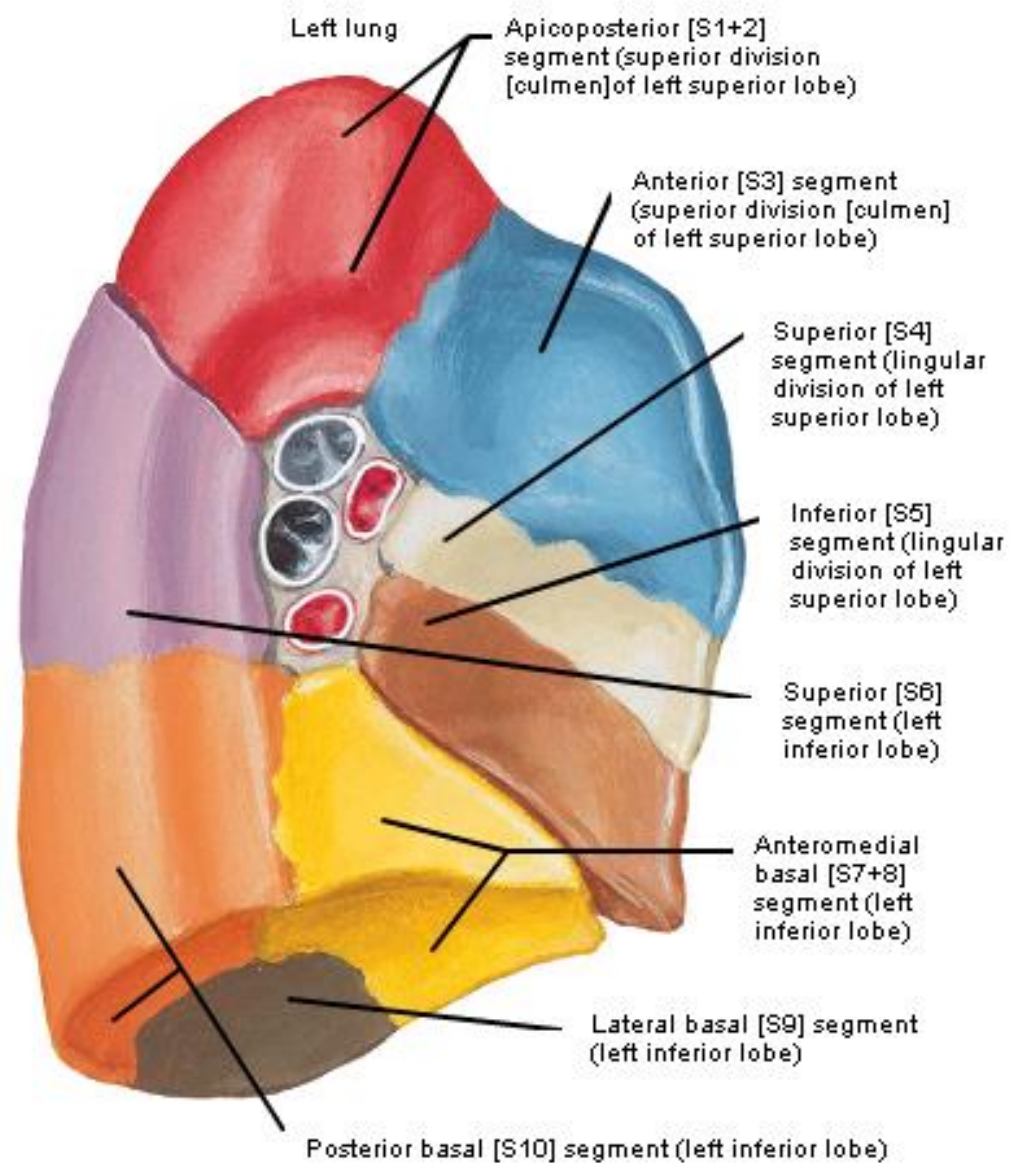

Relaciones



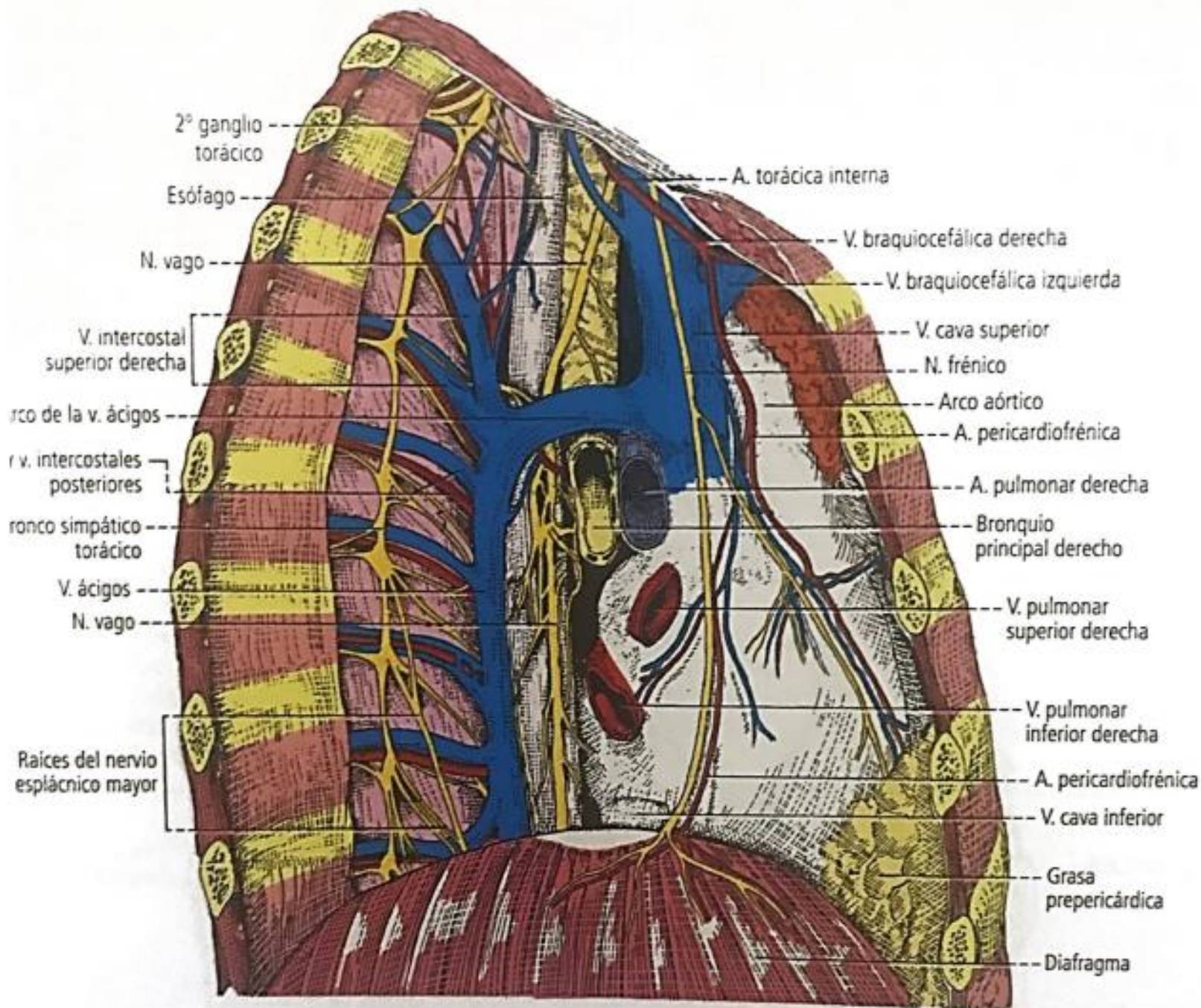

Relaciones mediastínicas derechas



Relaciones mediastínicas Izquierdas



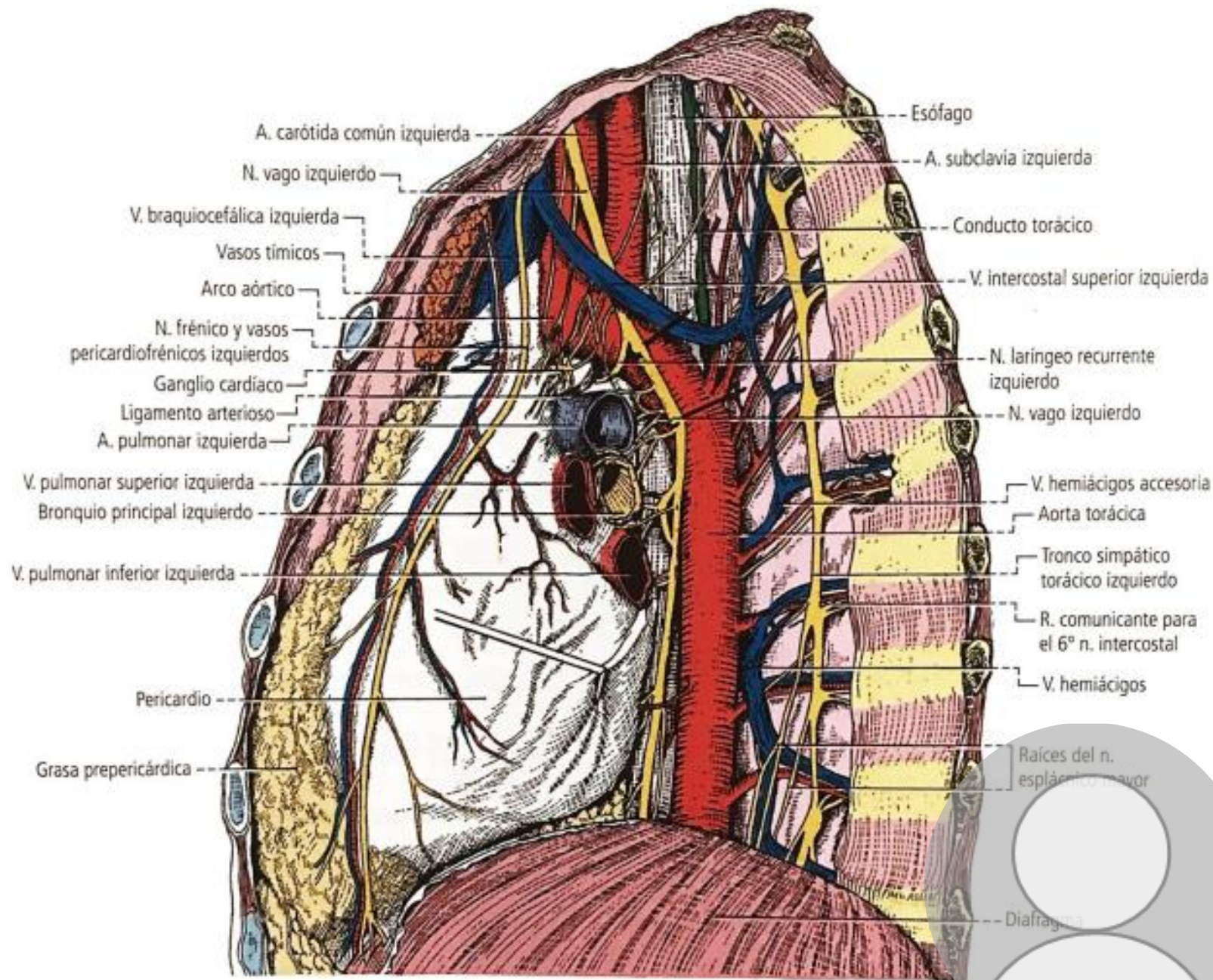

Pared-Pulmón a Derecha



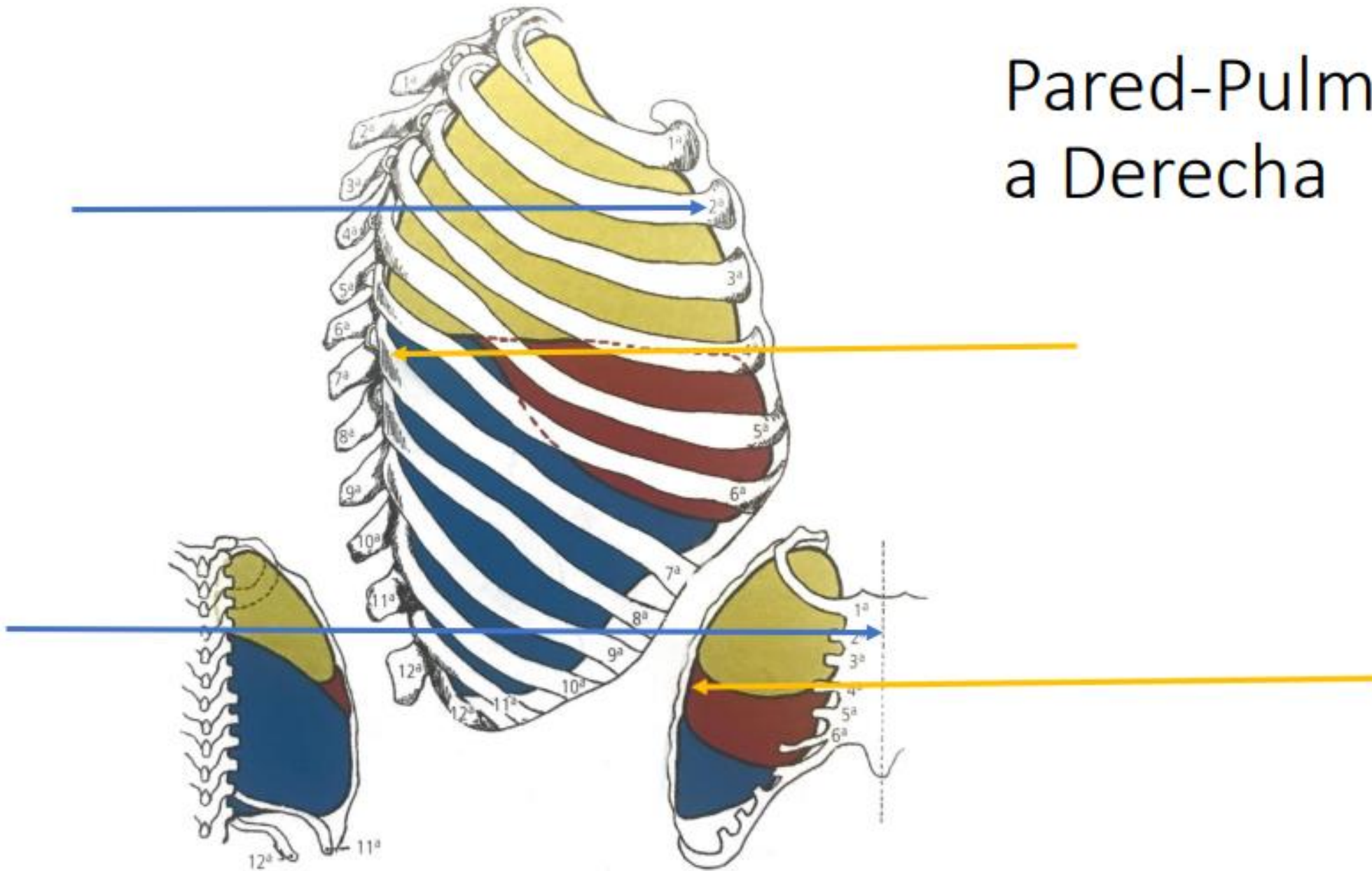

Pared-Pulmón a Izquierda

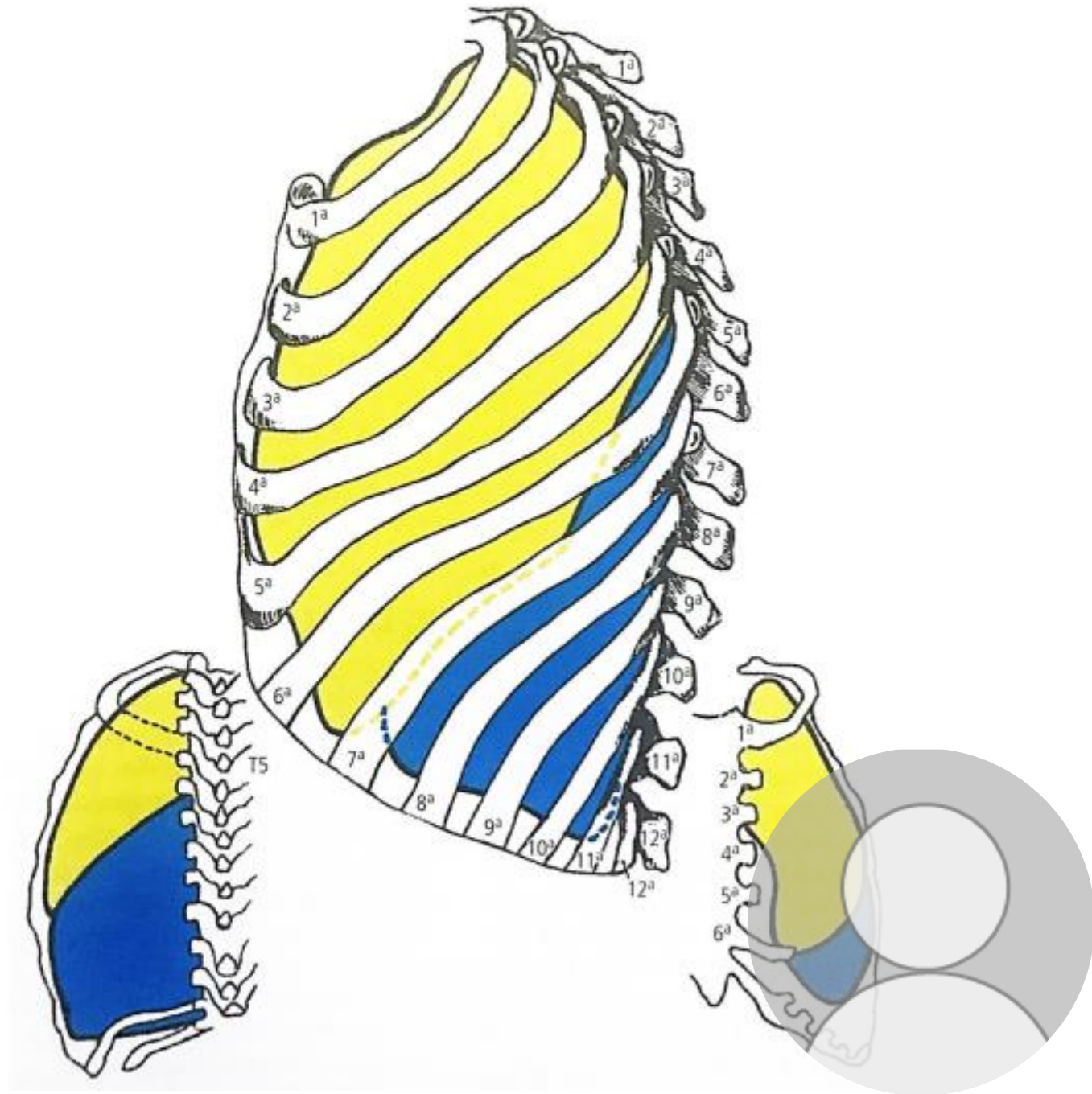

Relaciones Vértice Pulmonar



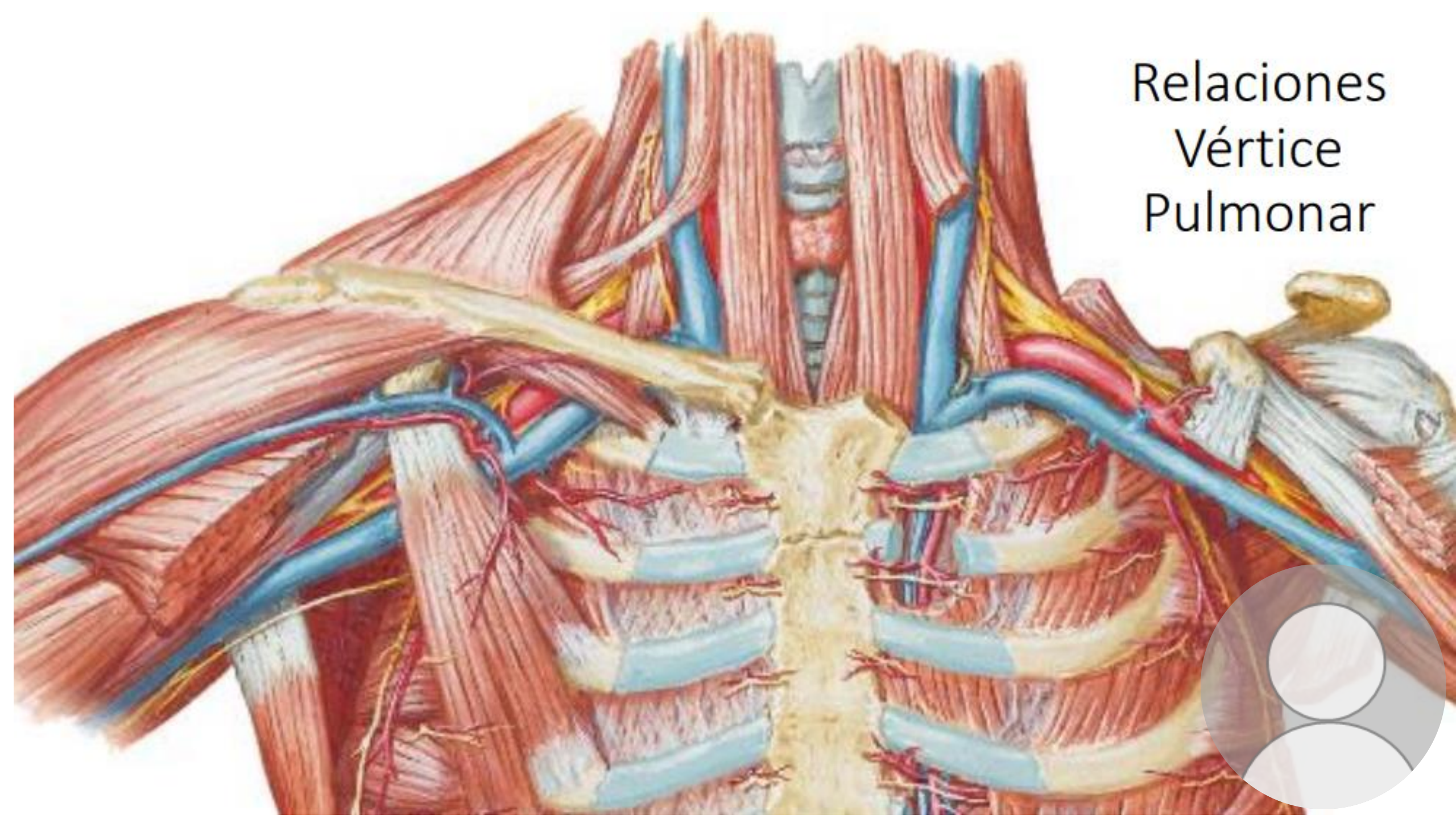

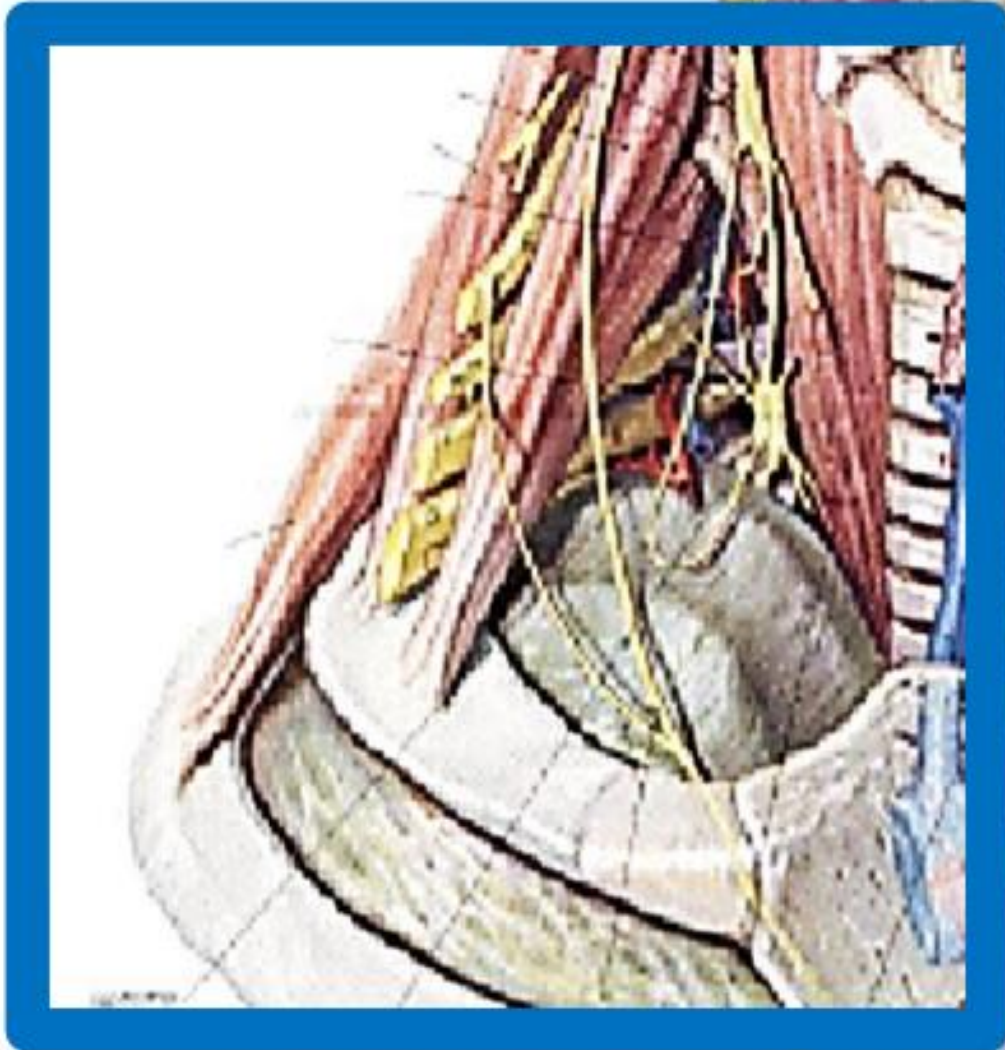

Relaciones diafragmáticas

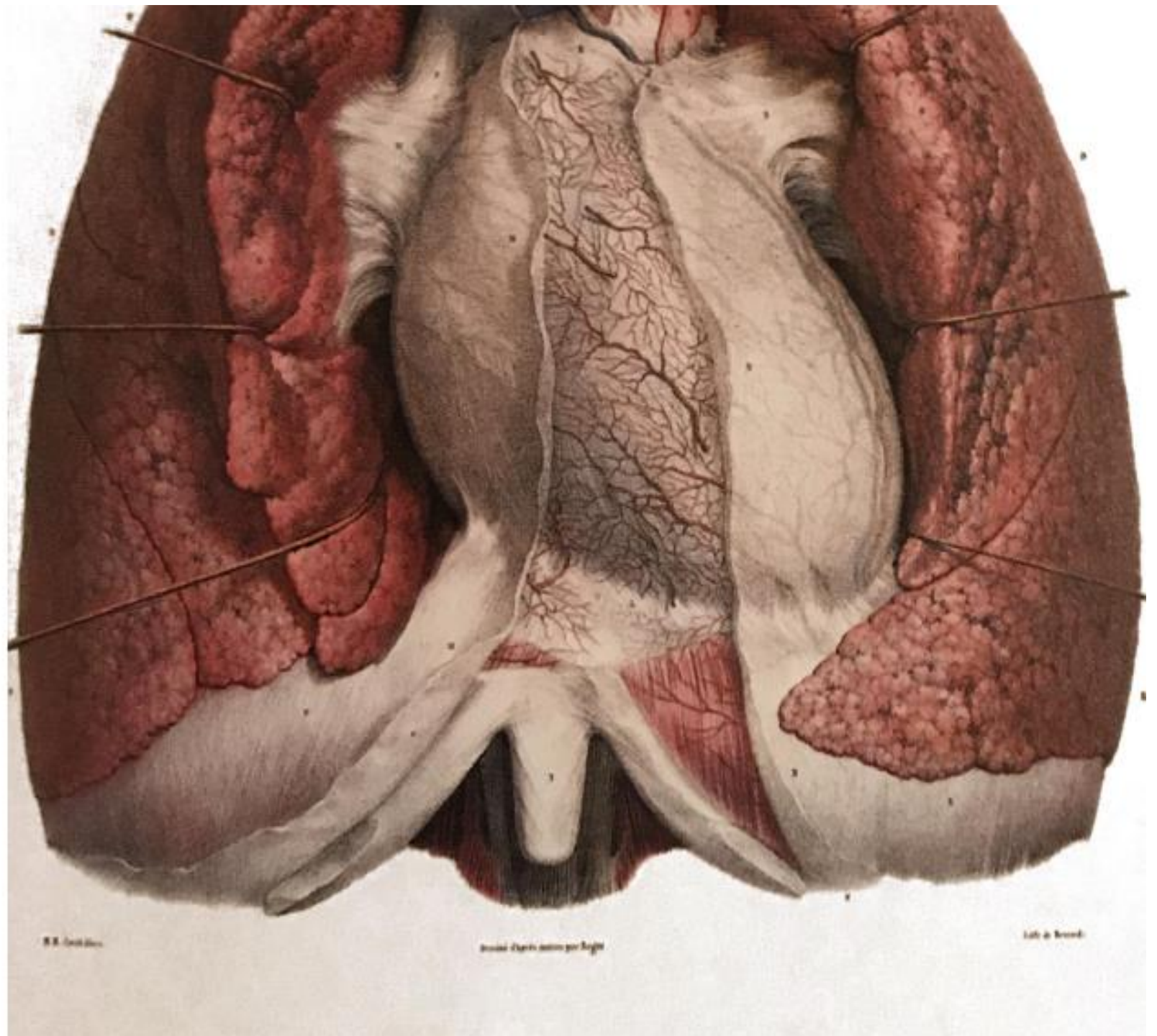

Resumen

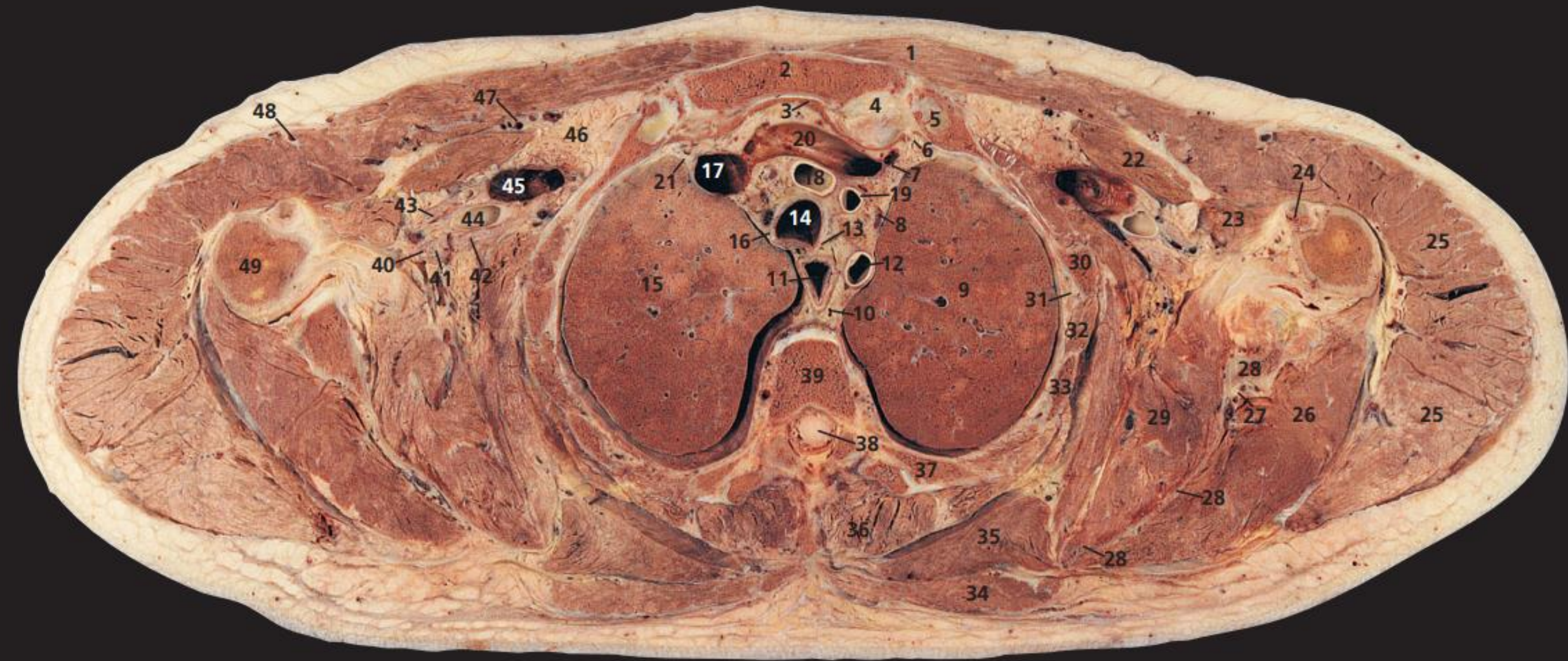

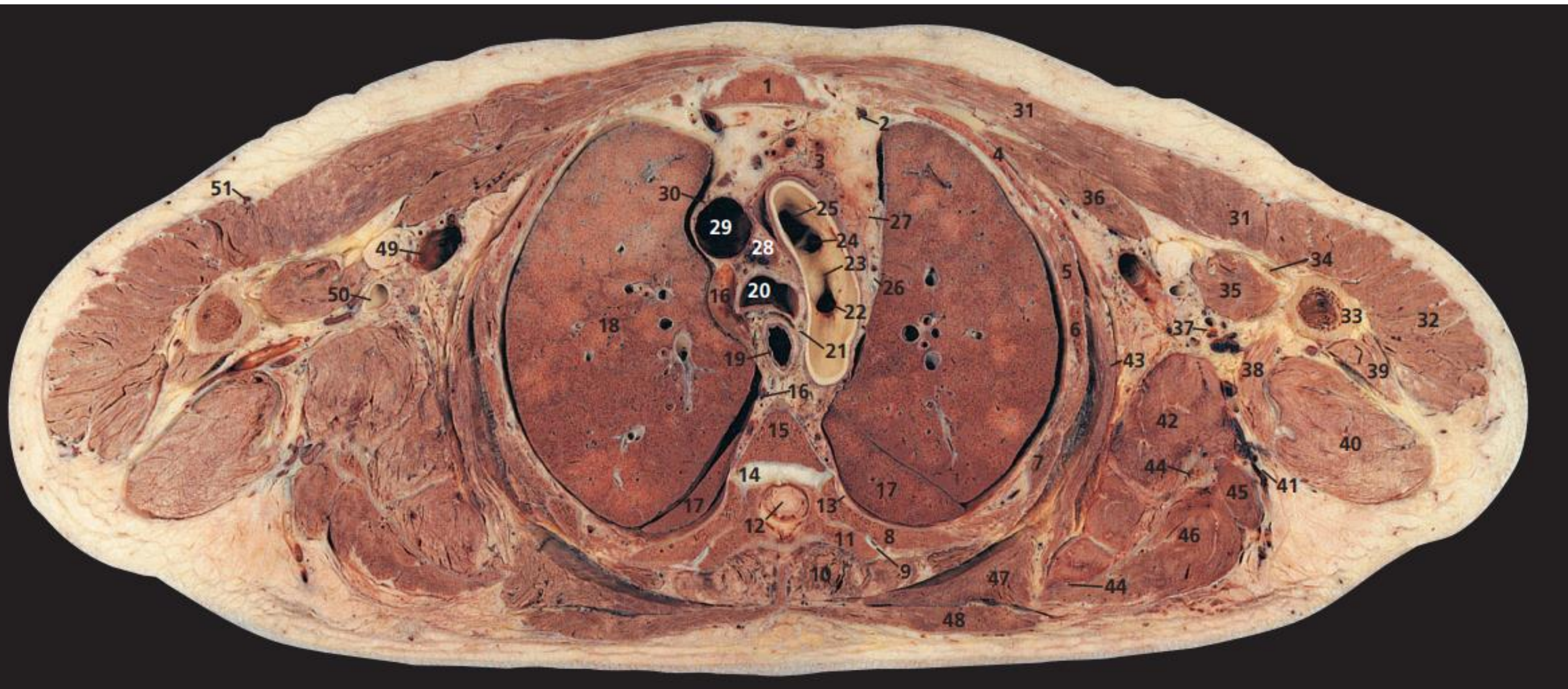

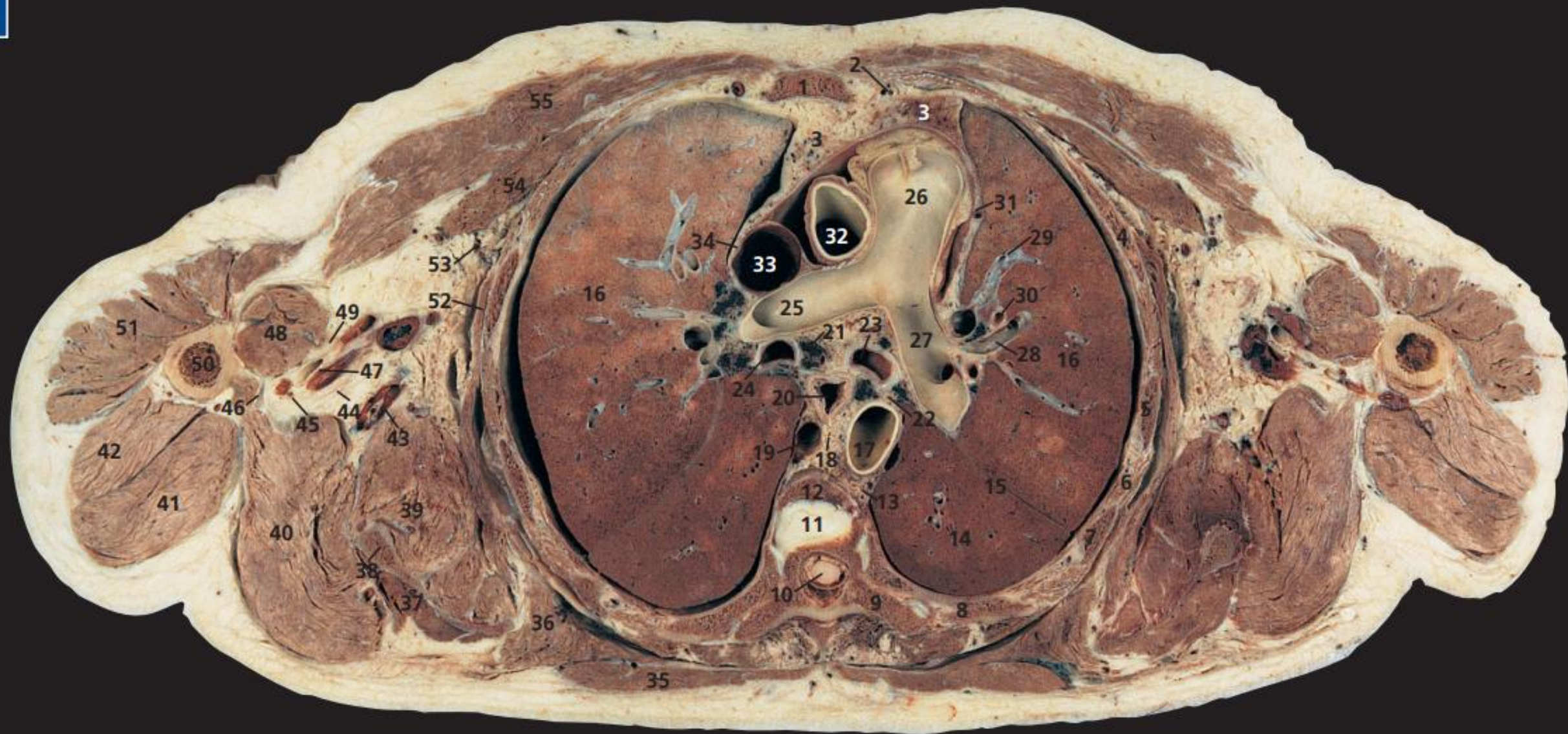

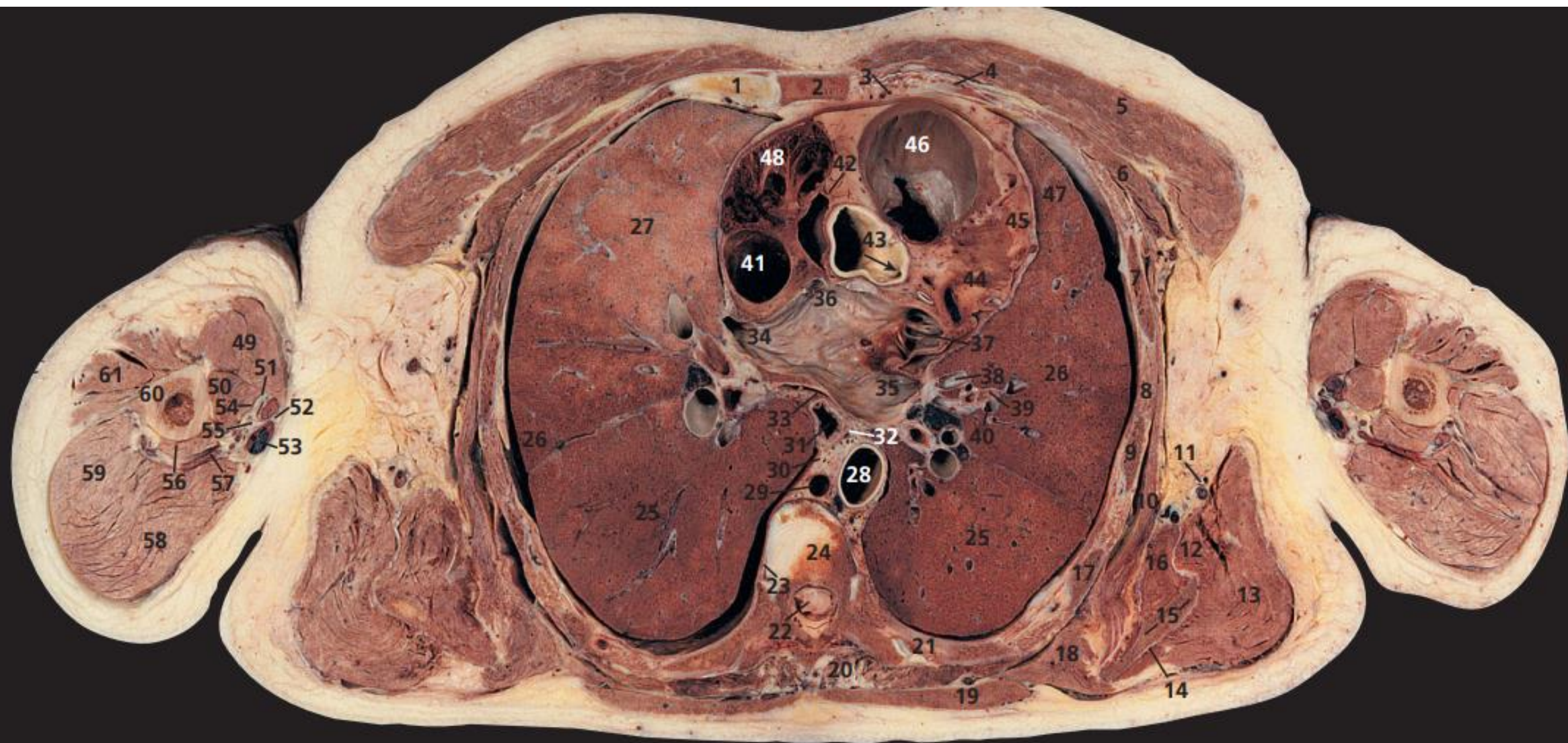

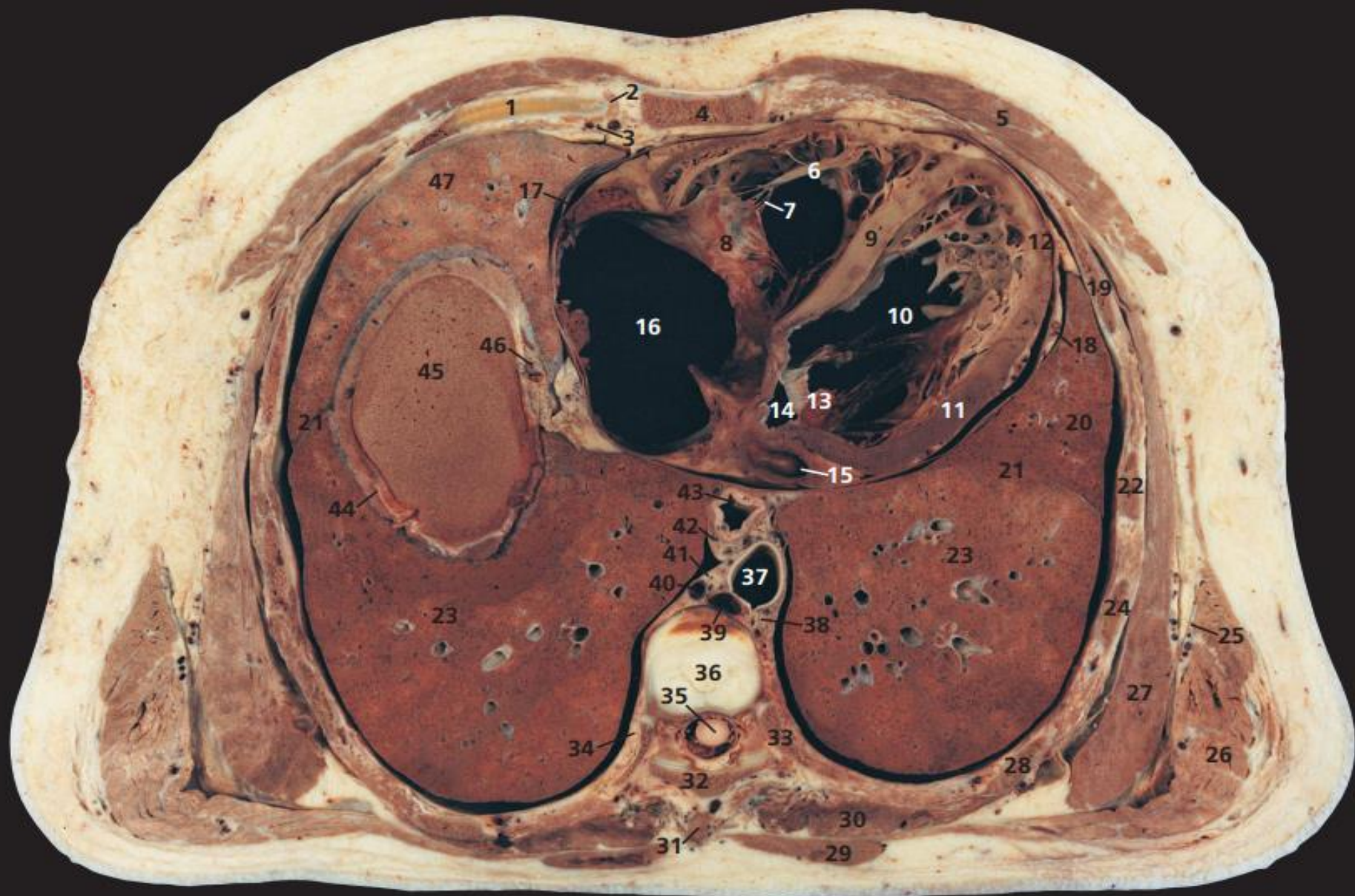

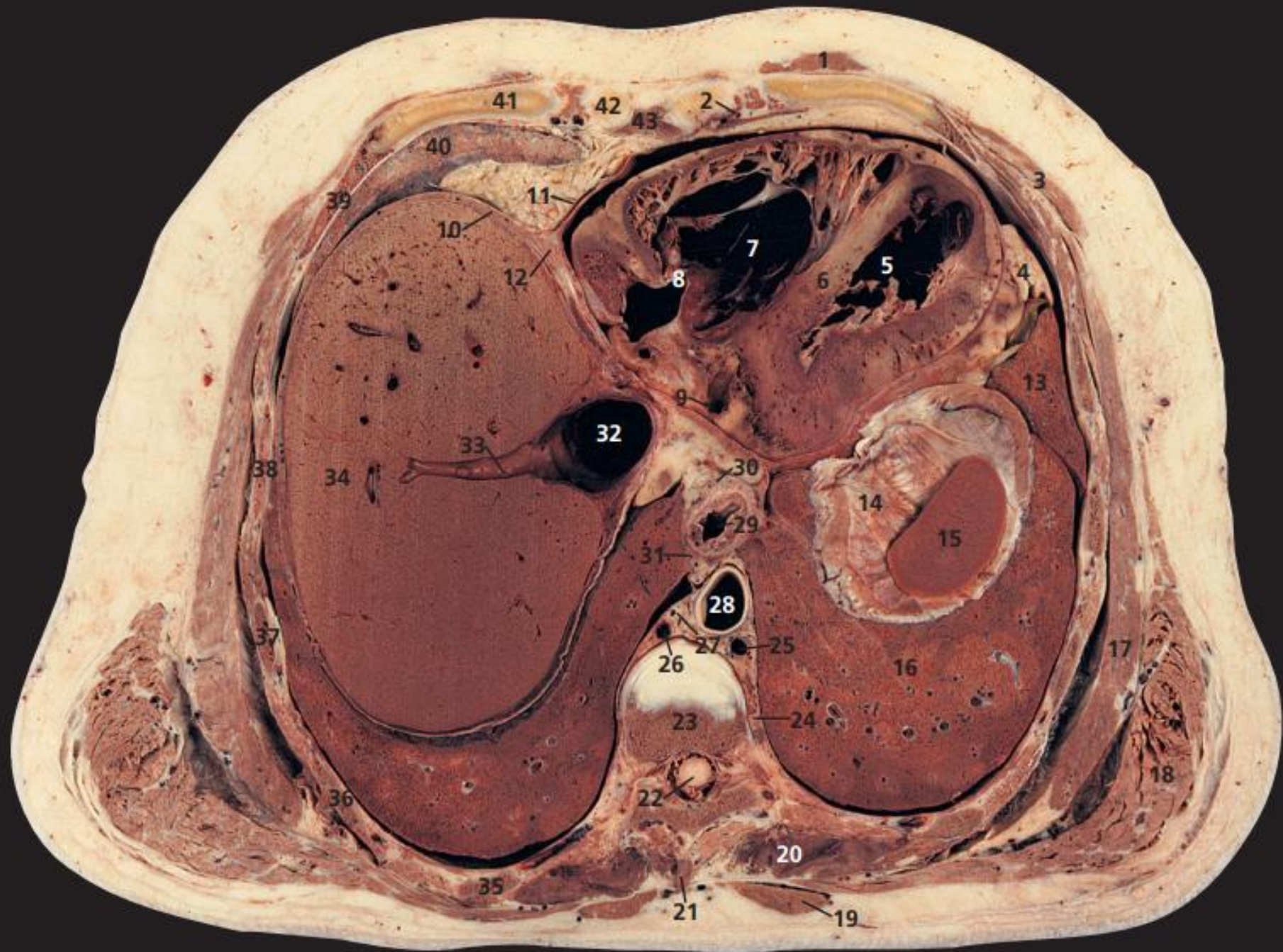

Fin