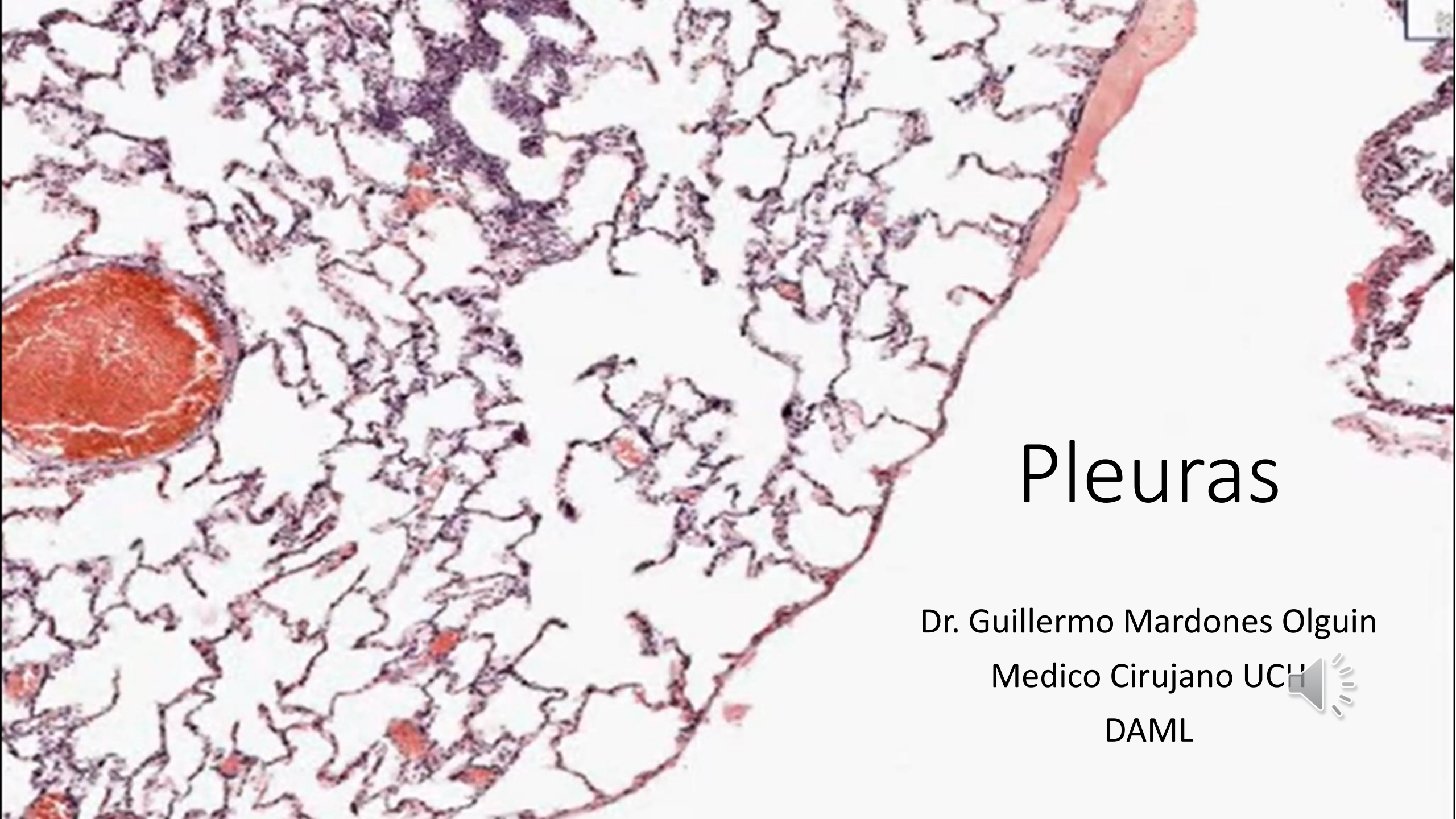




Pleuras

Dr. Guillermo Mardones Olguin

Medico Cirujano UC

DAML

Pleuras

- Membrana serosa (mesotelio: epitelio plano simple)
- Origen mesodérmico, tejido conectivo laxo
- Recubre el parénquima pulmonar, el mediastino, el diafragma y la superficie interna de la pared torácica (aspecto brillante)
- Secreta líquido pleural
- doble hoja:
 - Parietal
 - Visceral

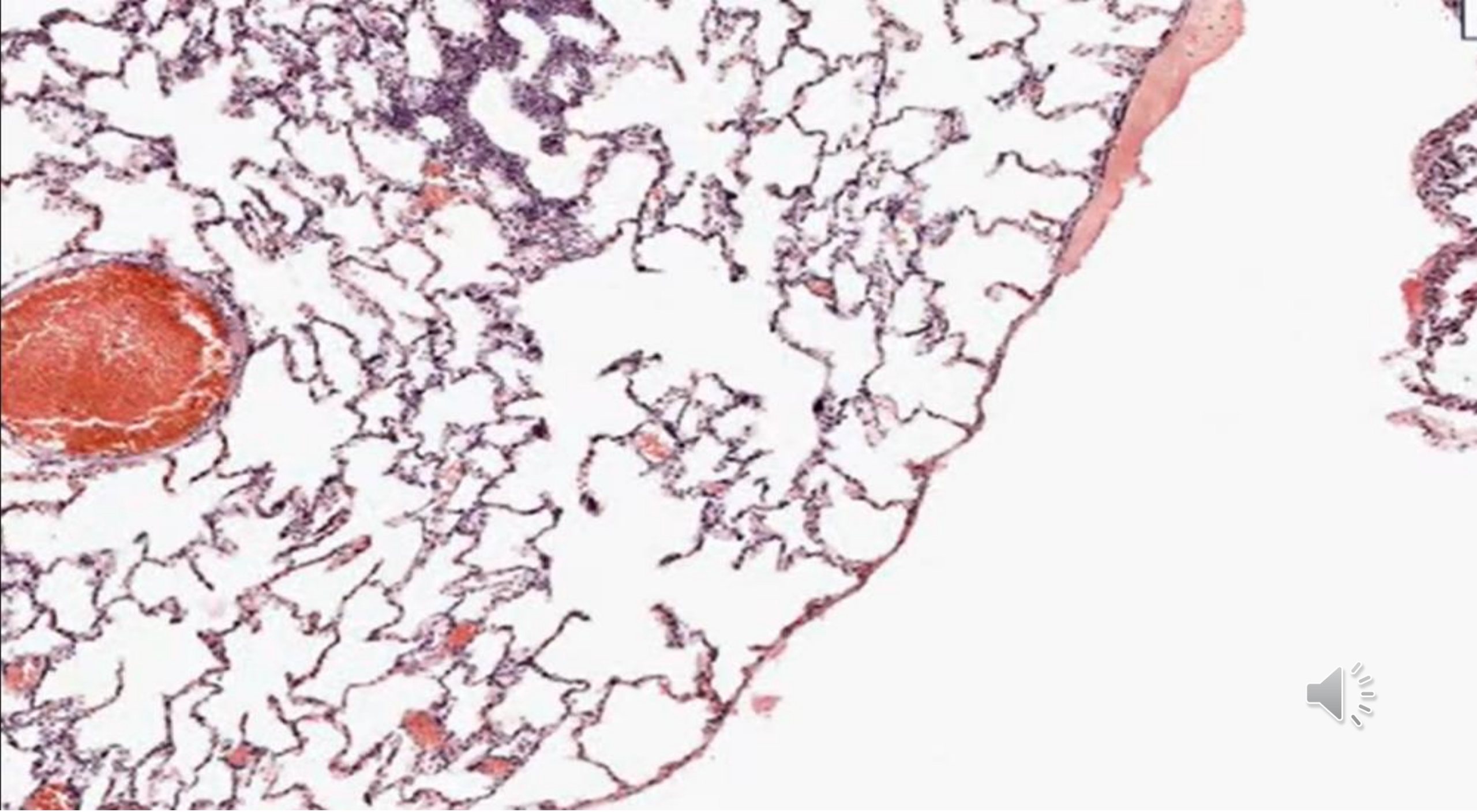

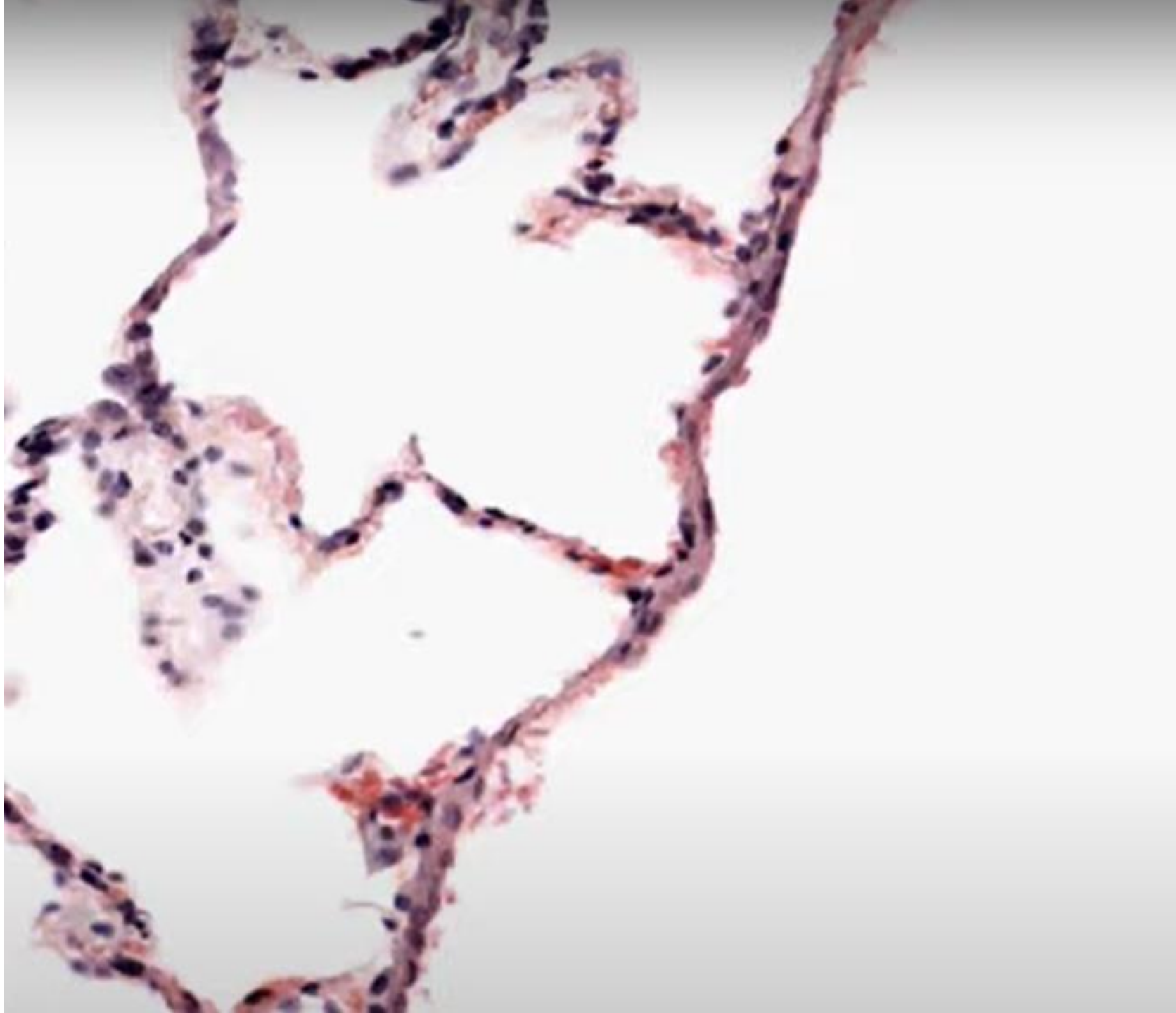

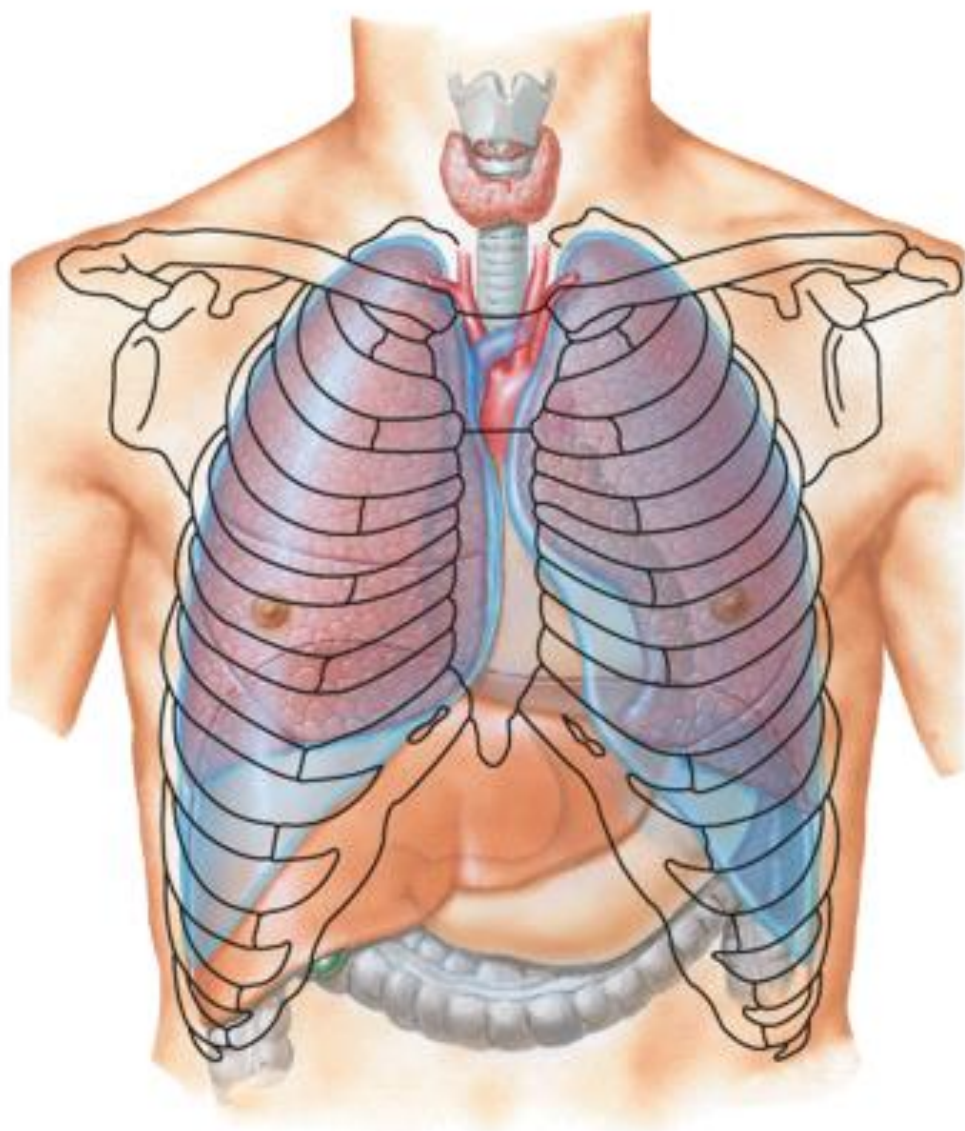

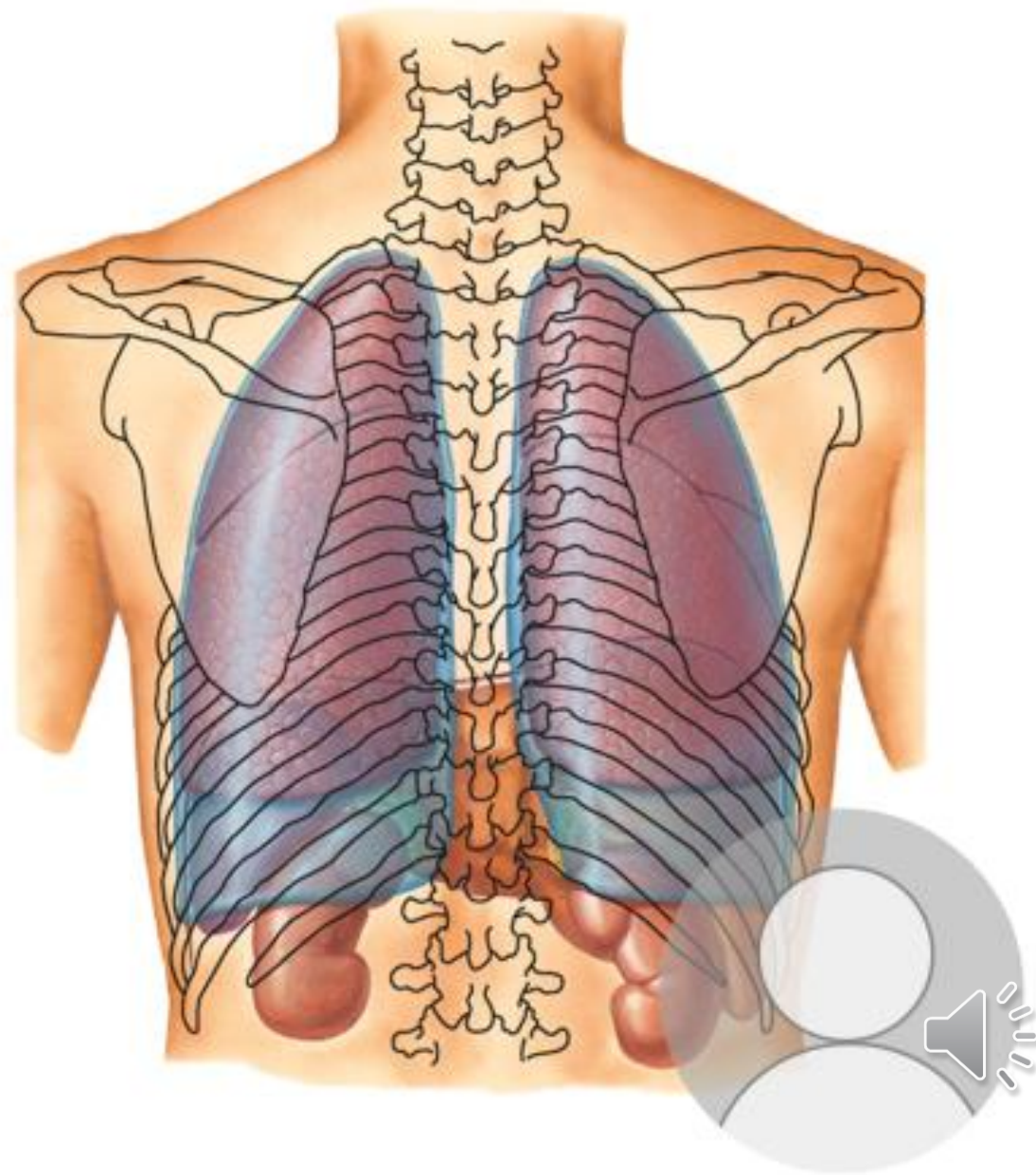

Pleuras

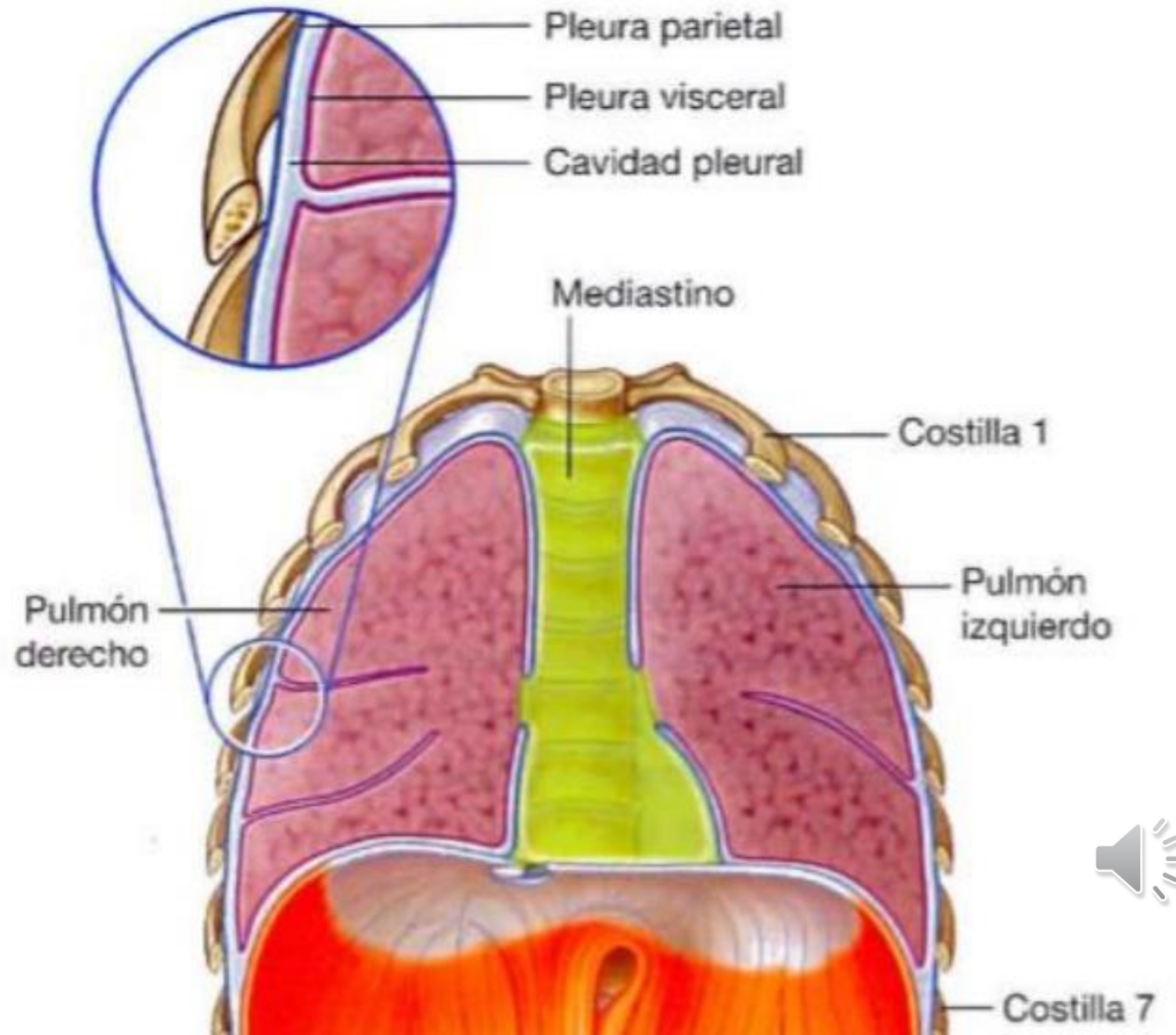

Pleura parietal



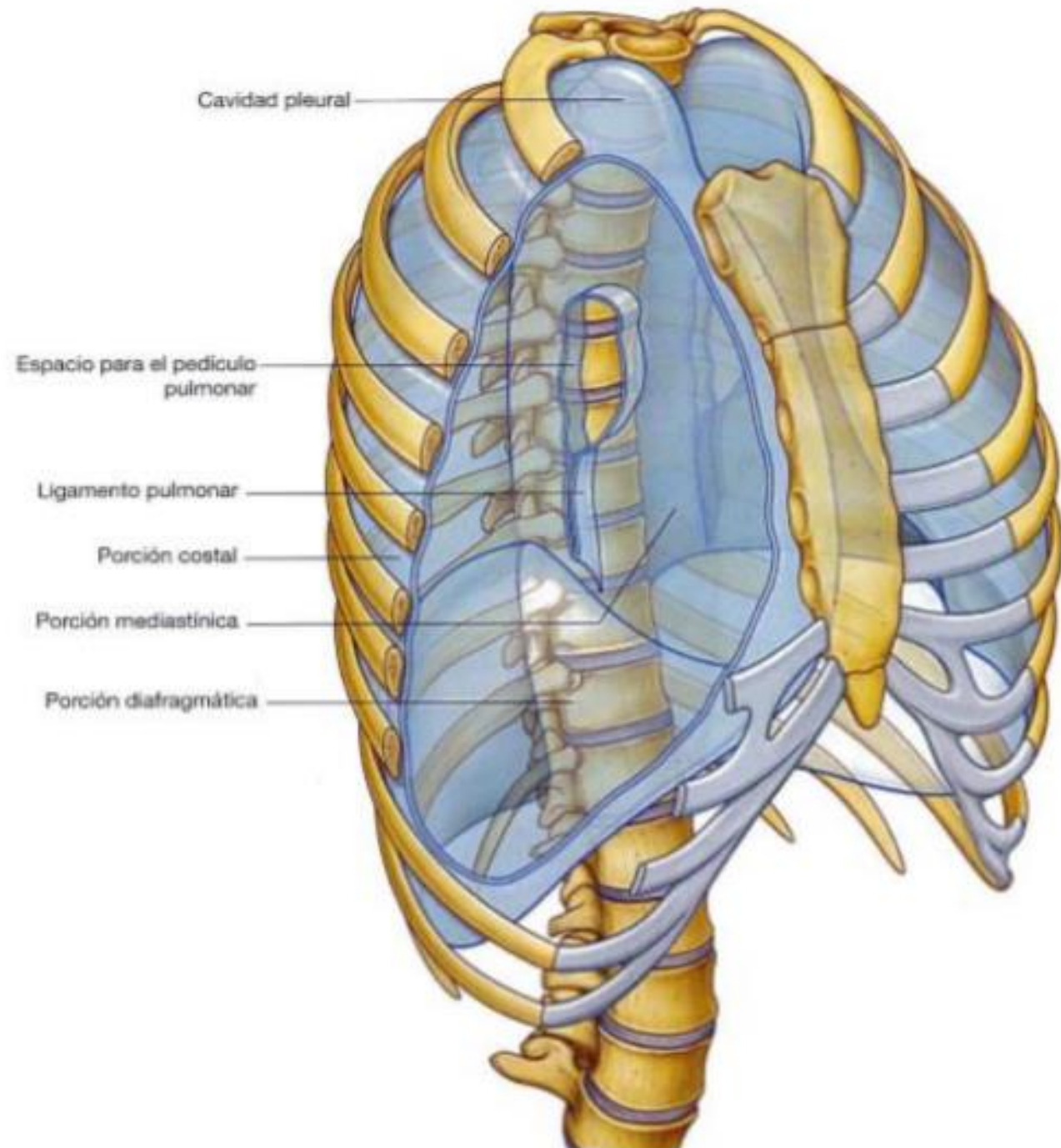

Recesos pleurales



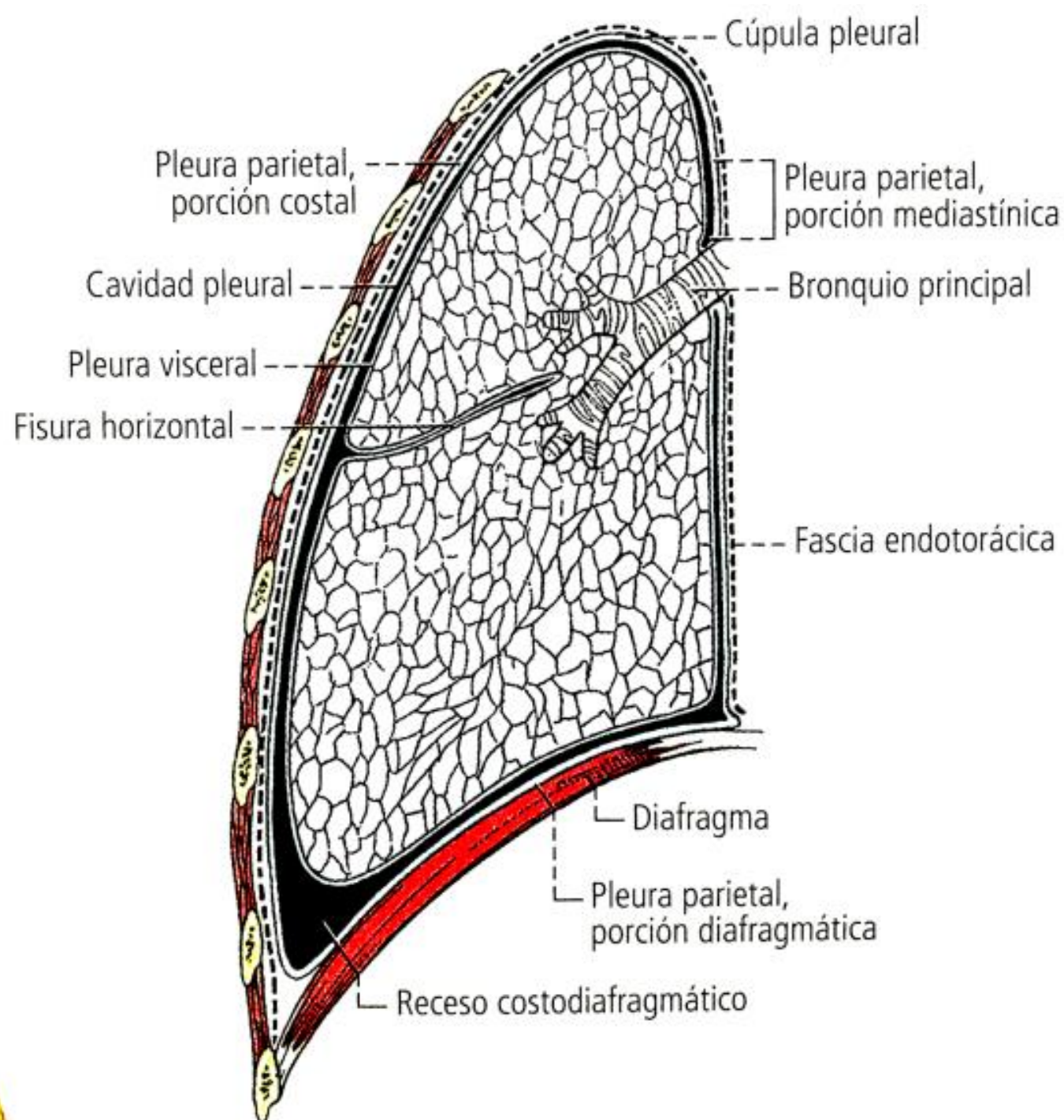

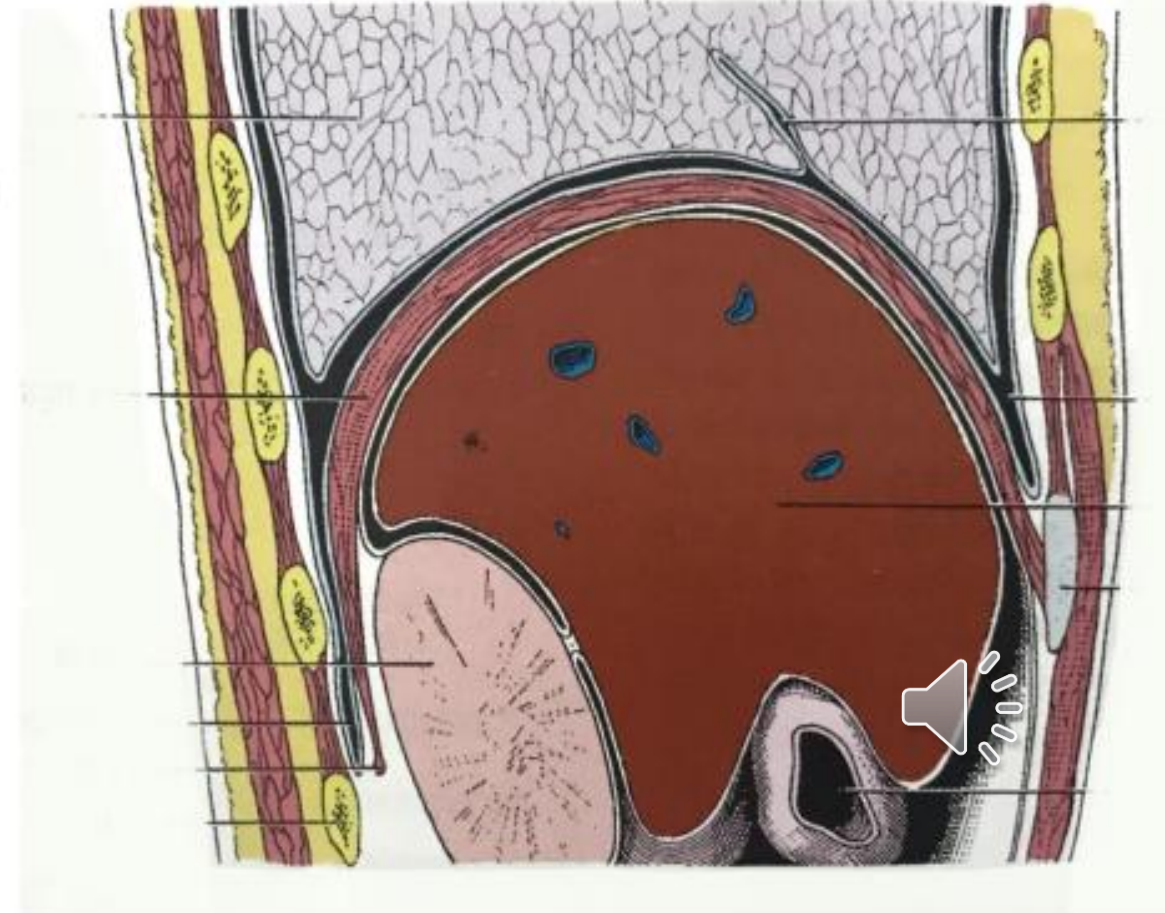

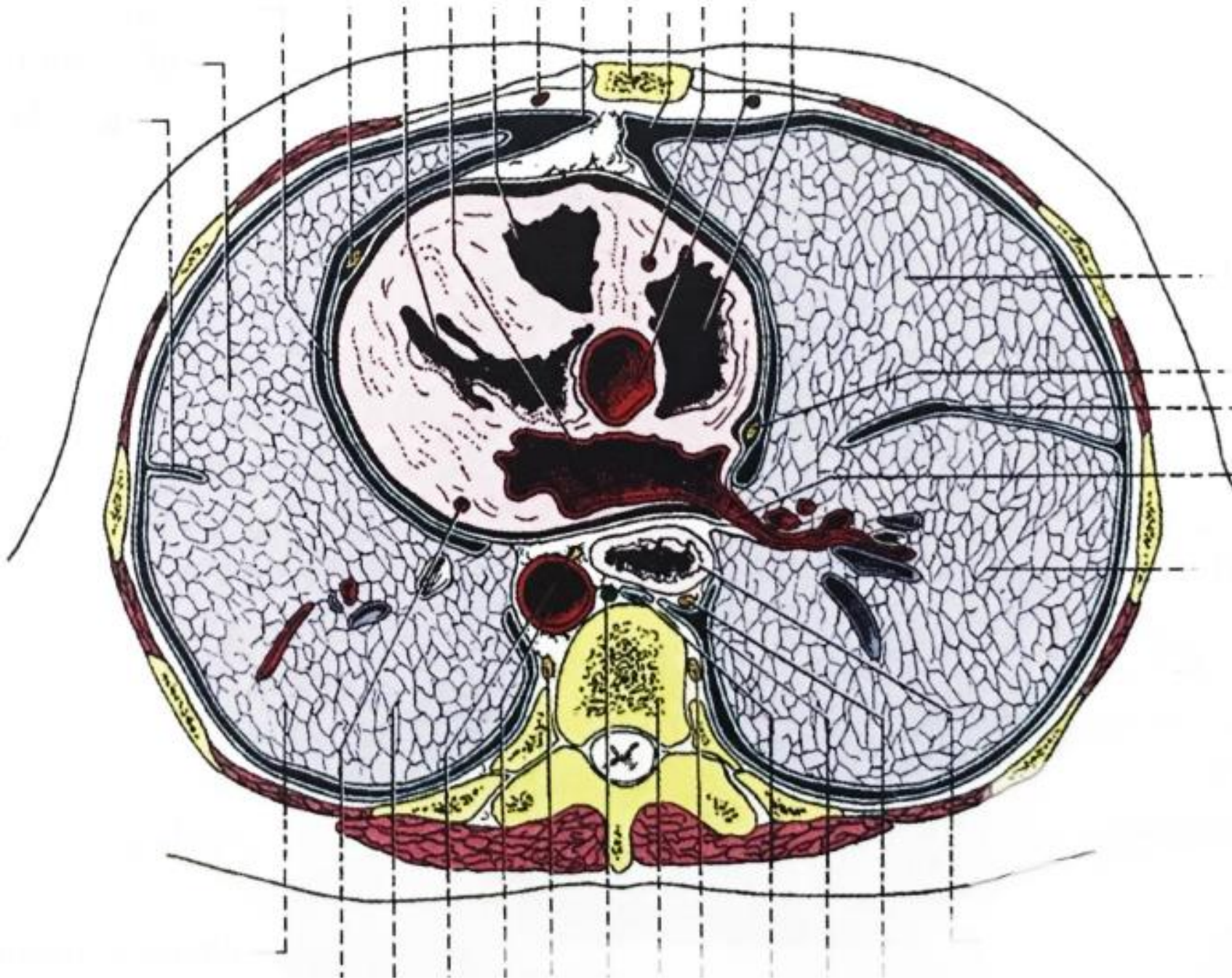

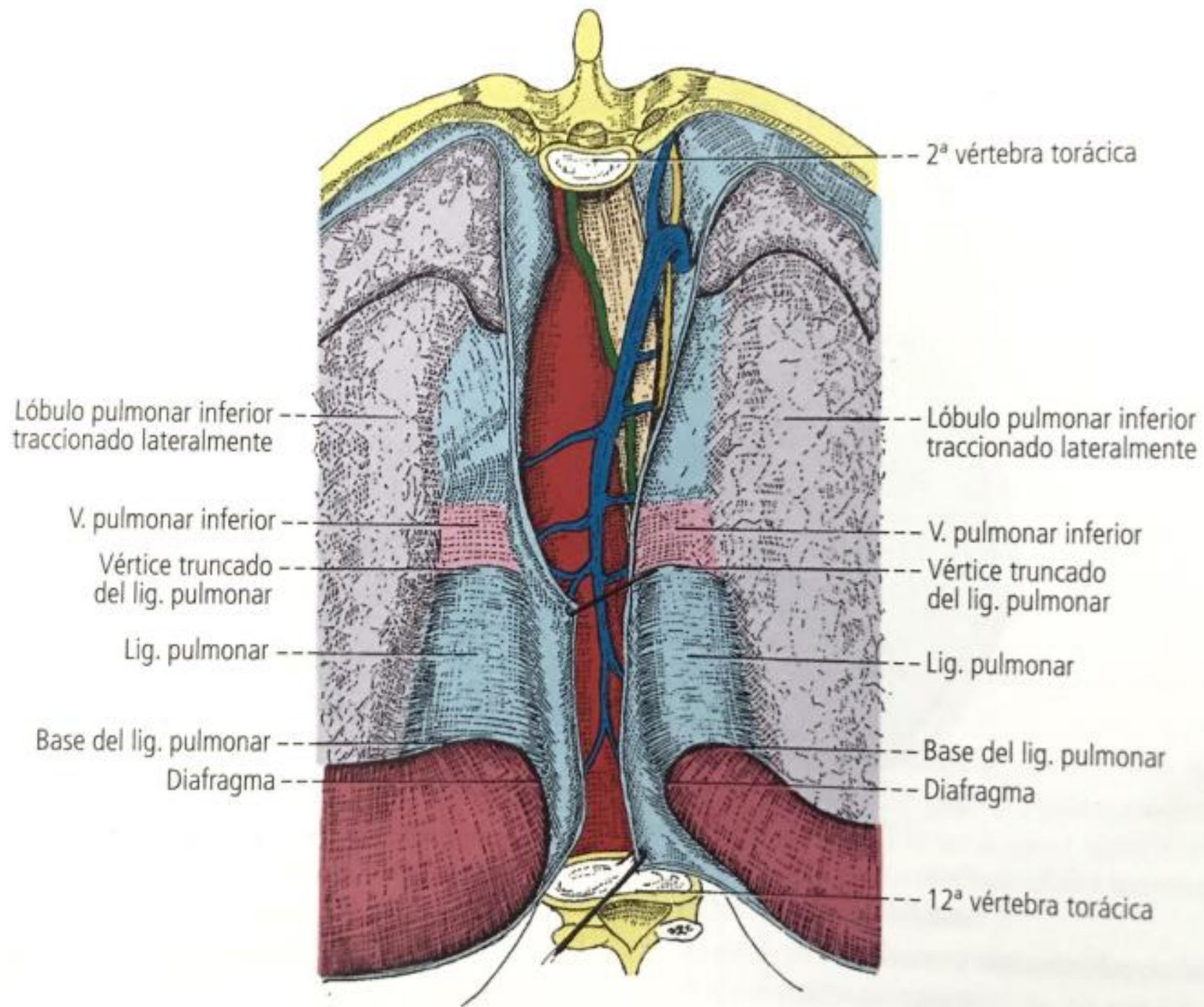

Diafragma cérvico-Torácico /Cúpula Pleural

Membrana suprapleural

Pleura cervical

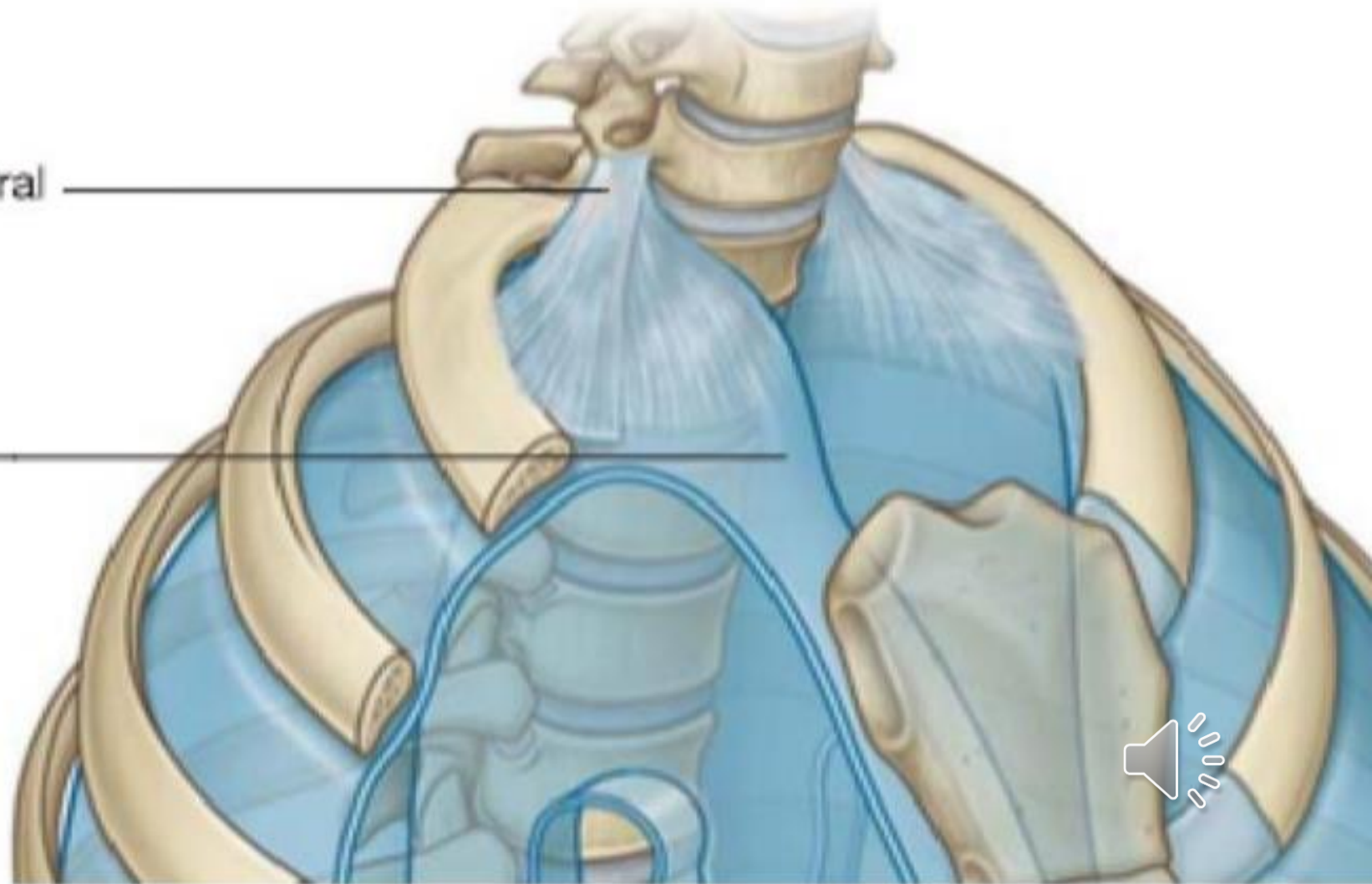

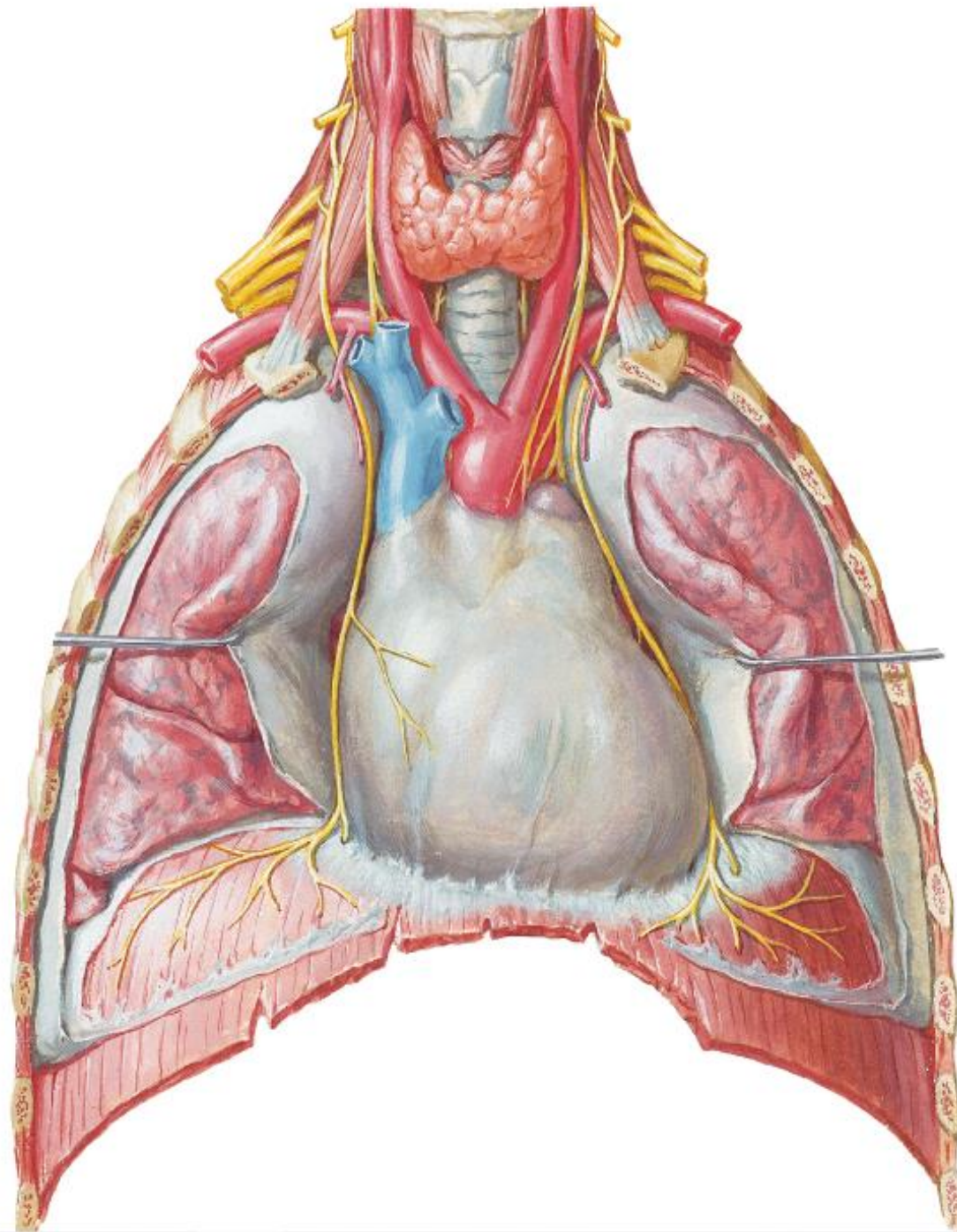

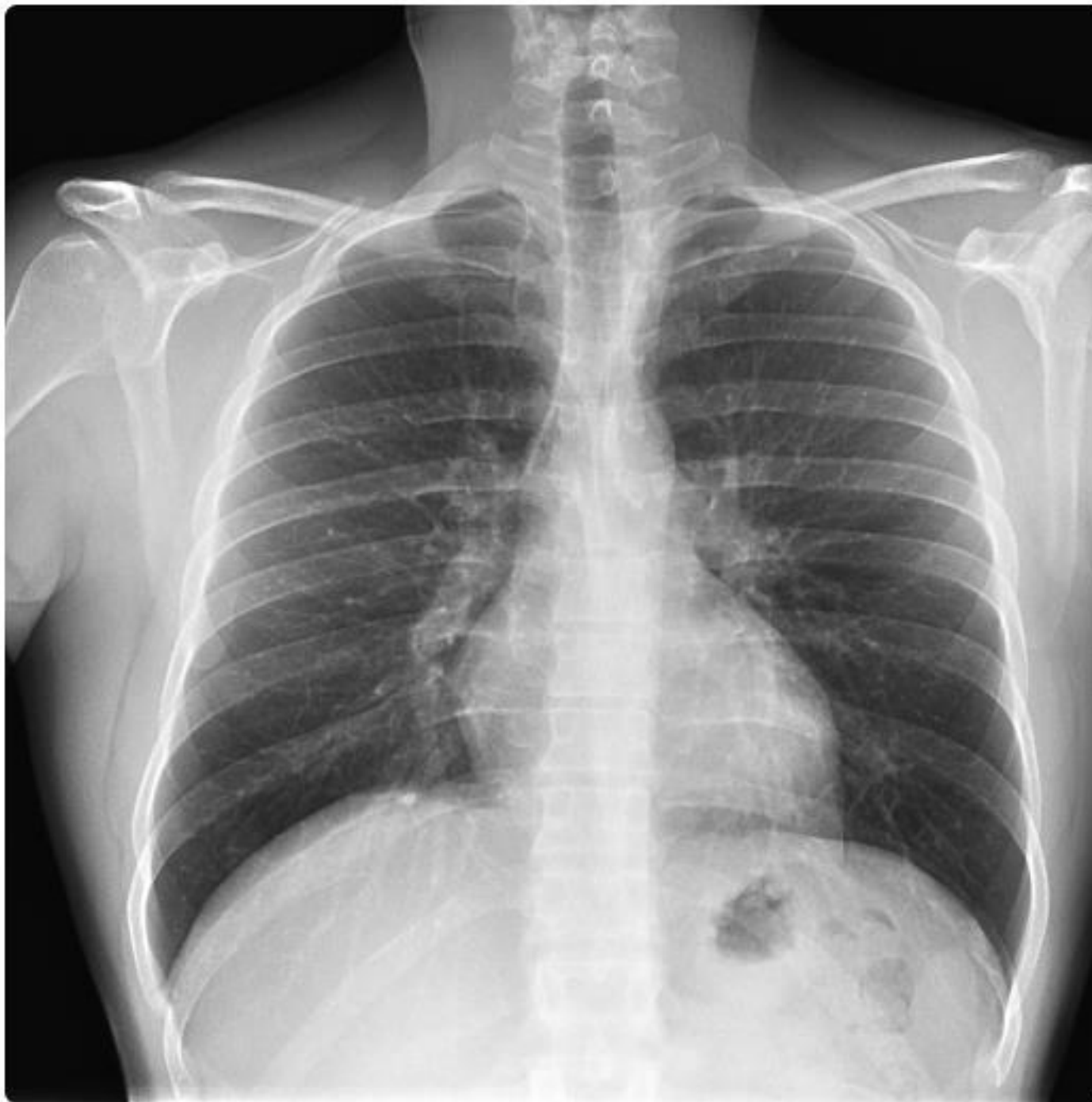

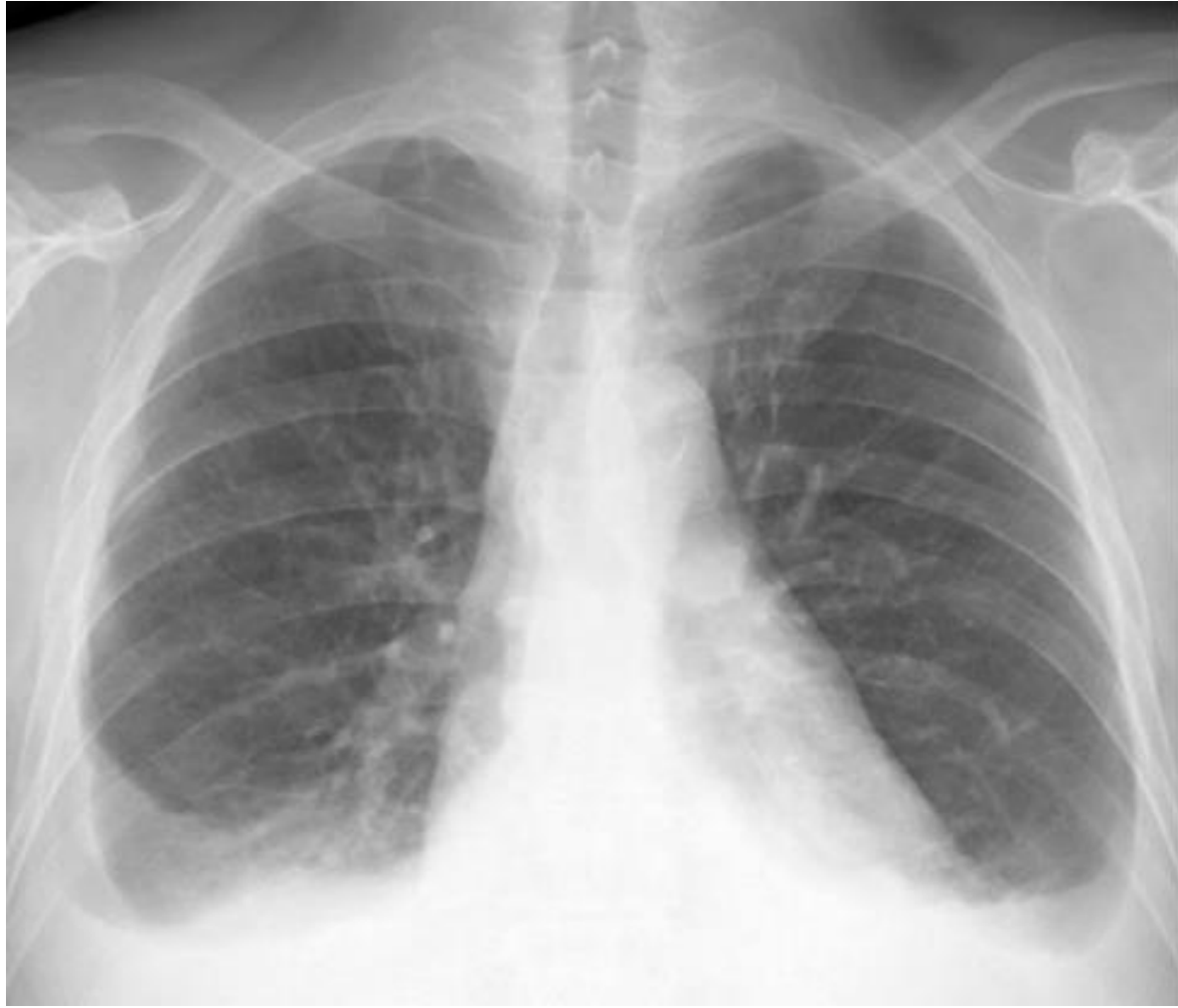

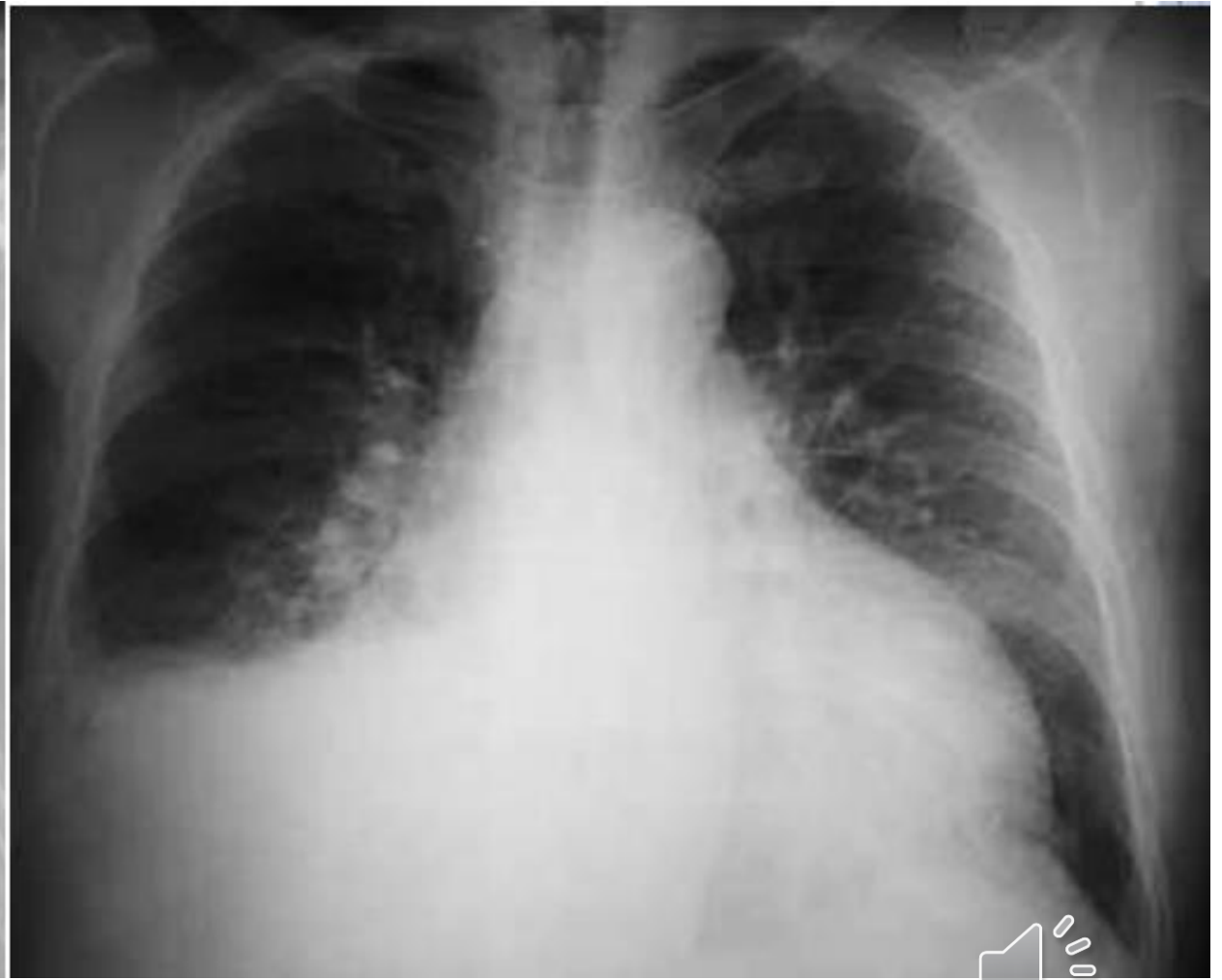

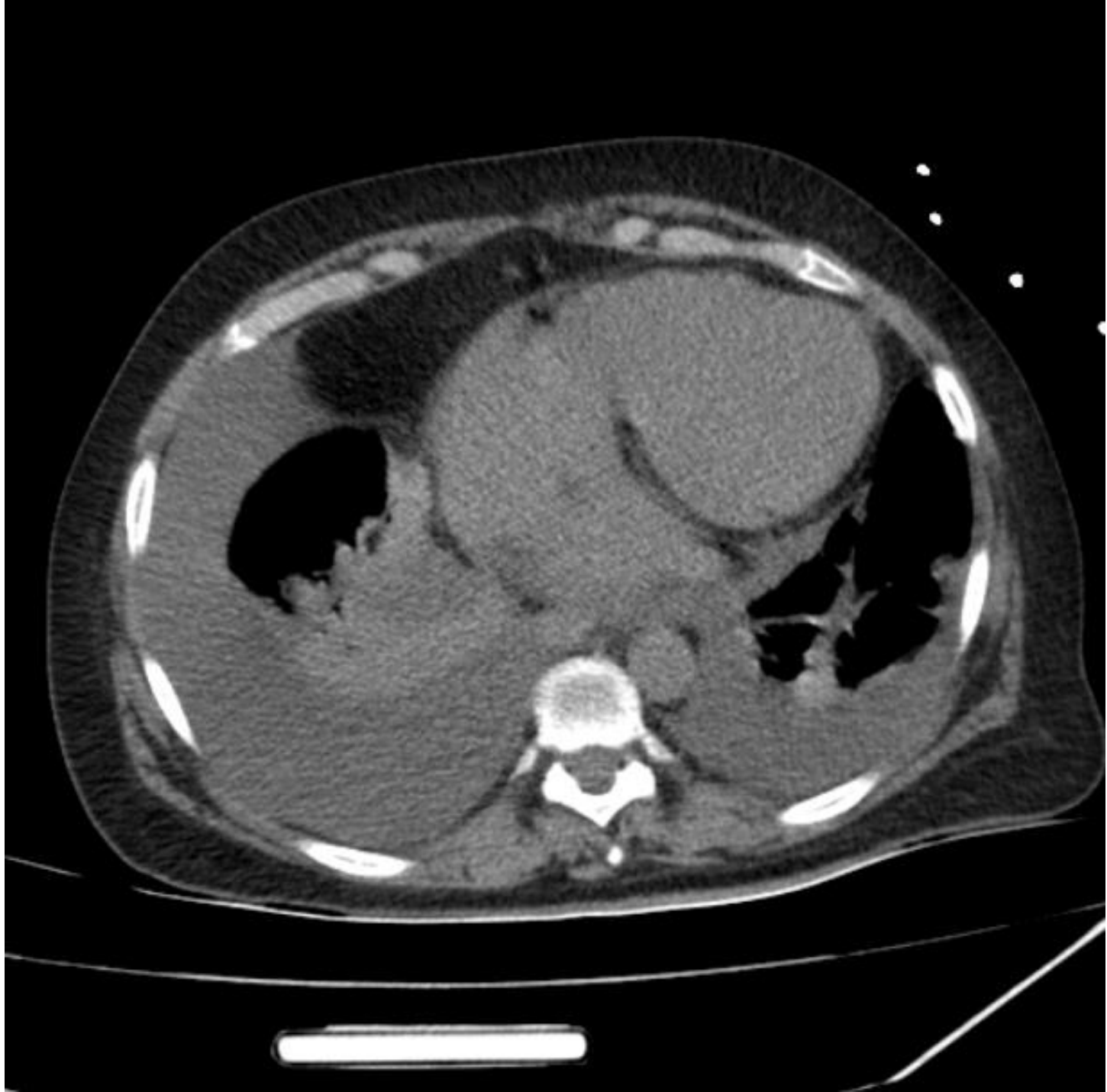

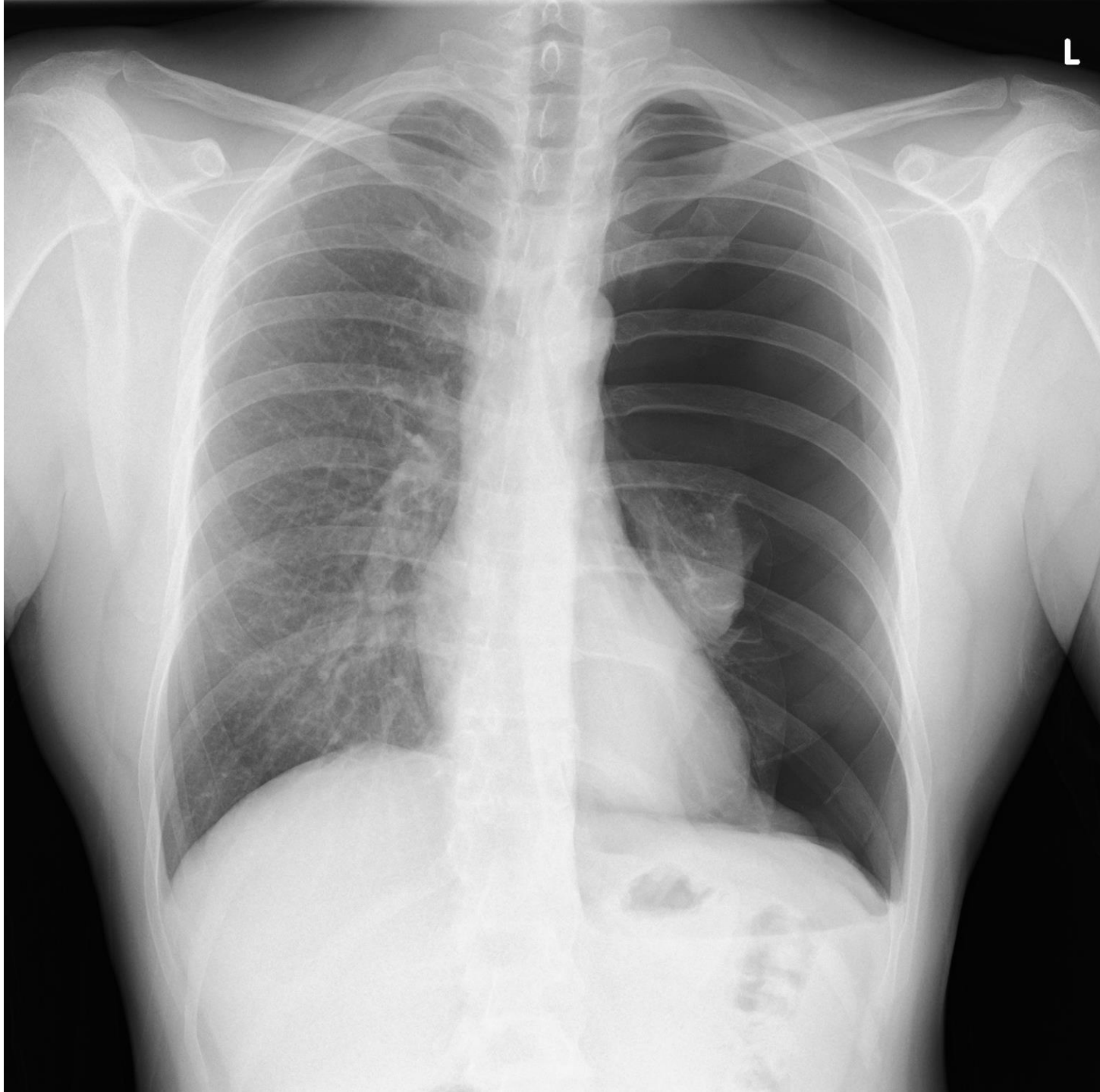

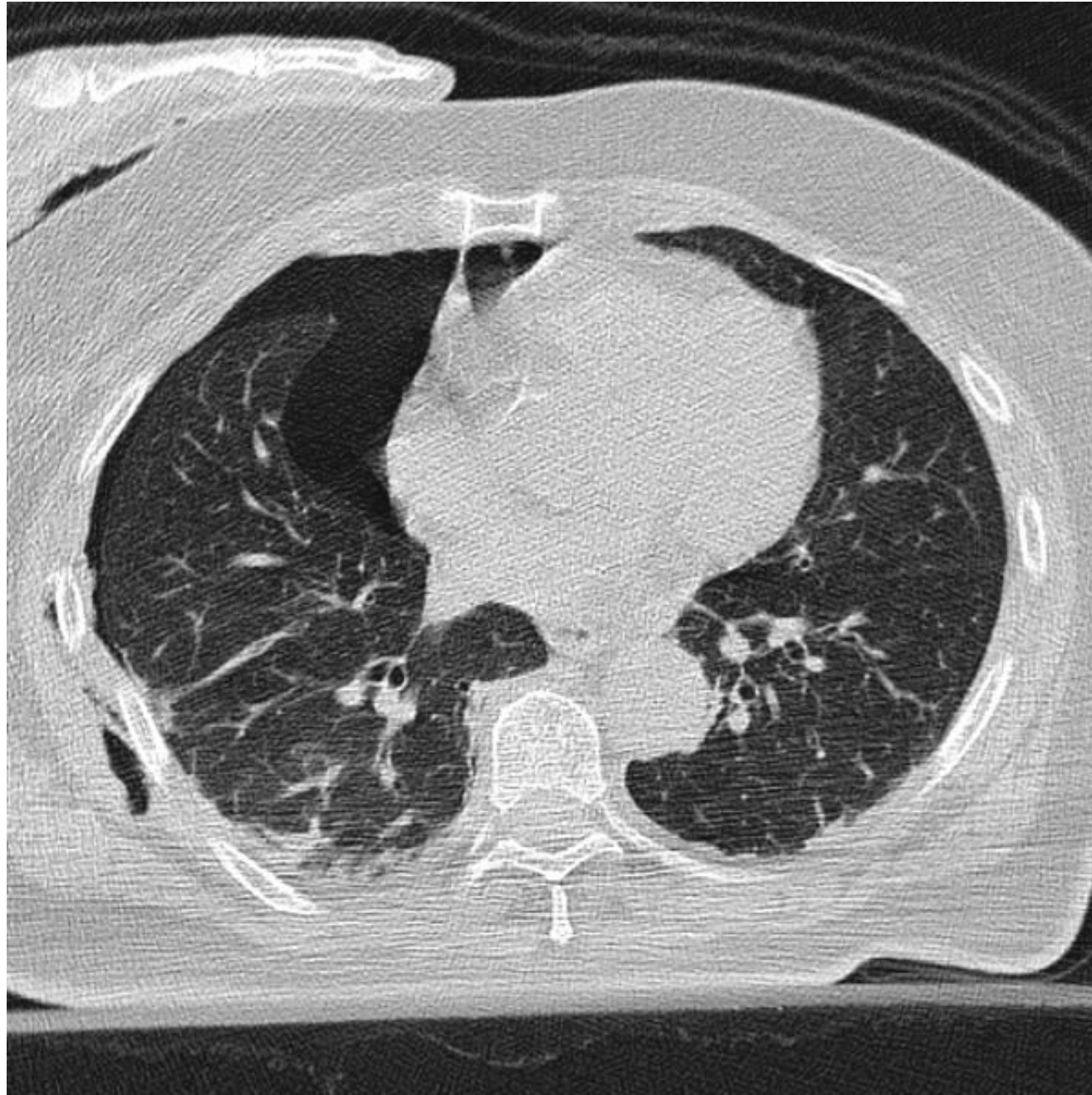

Gracias

