Pelvis y piso pélvico

Dr. Álvaro Heras G.



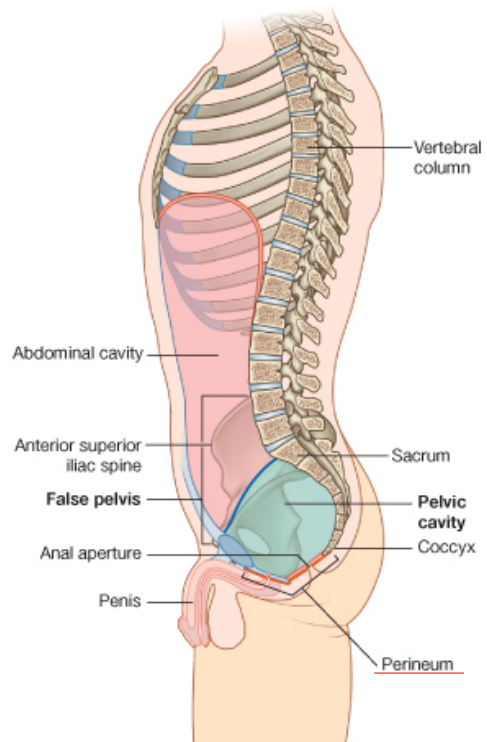

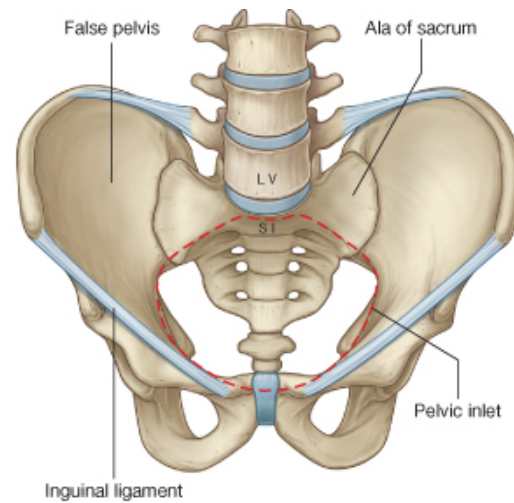

© Elsevier. Drake et al: Gray's Anatomy for Students - www.studentconsult.com

Generalidades

Pelvis ósea



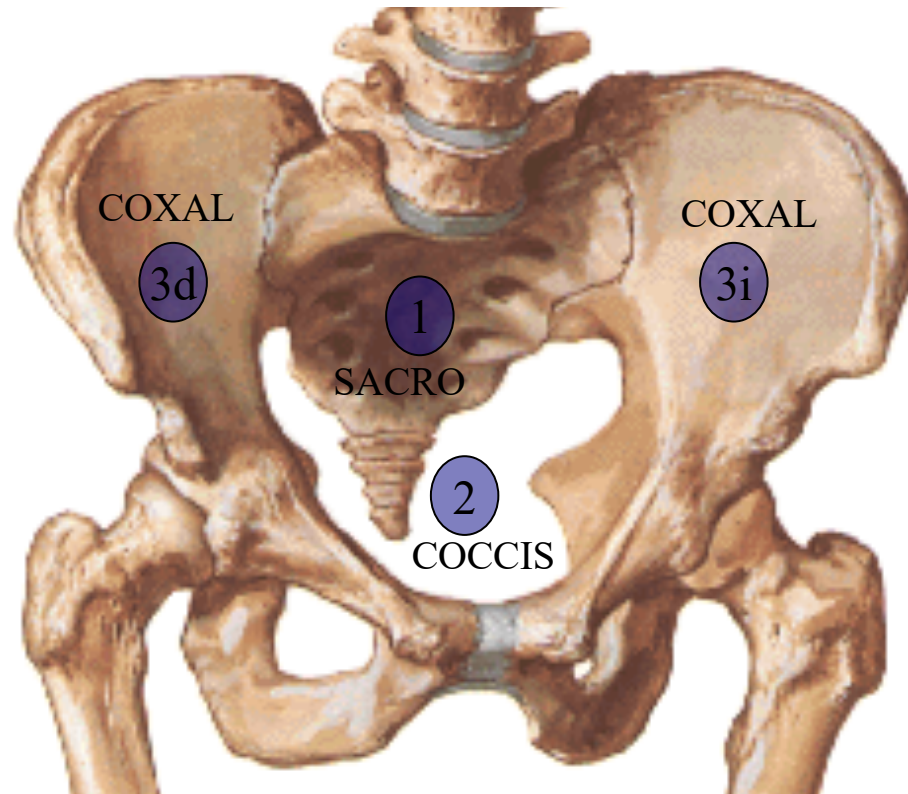

Os

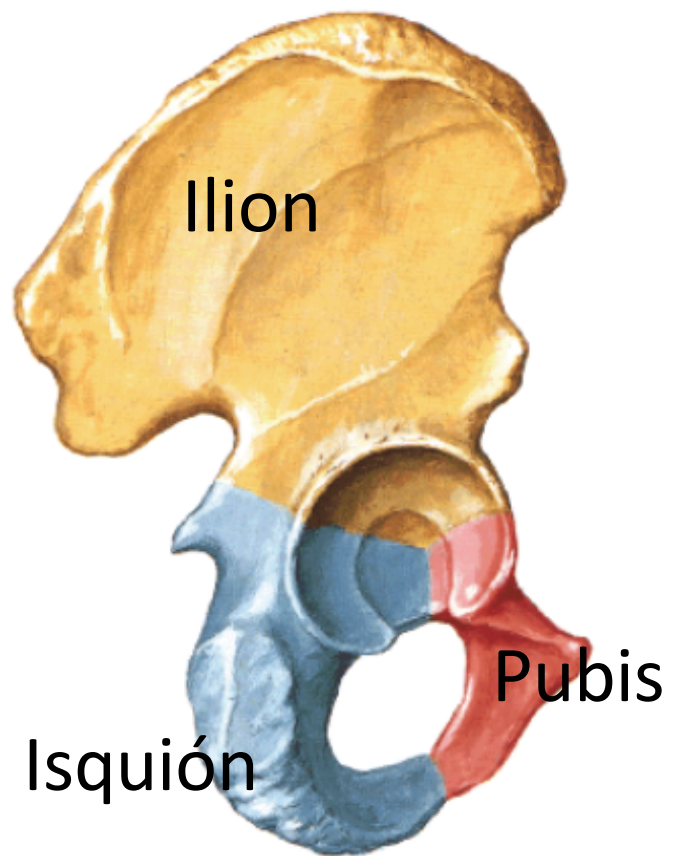

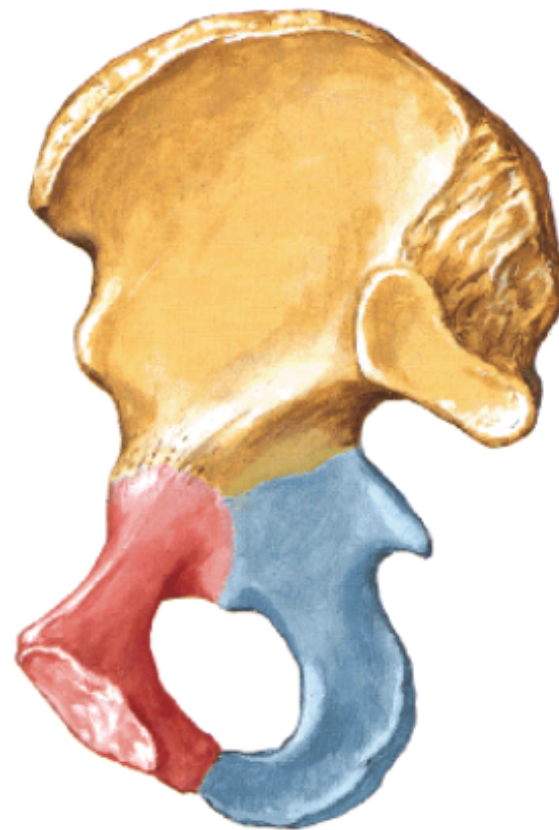

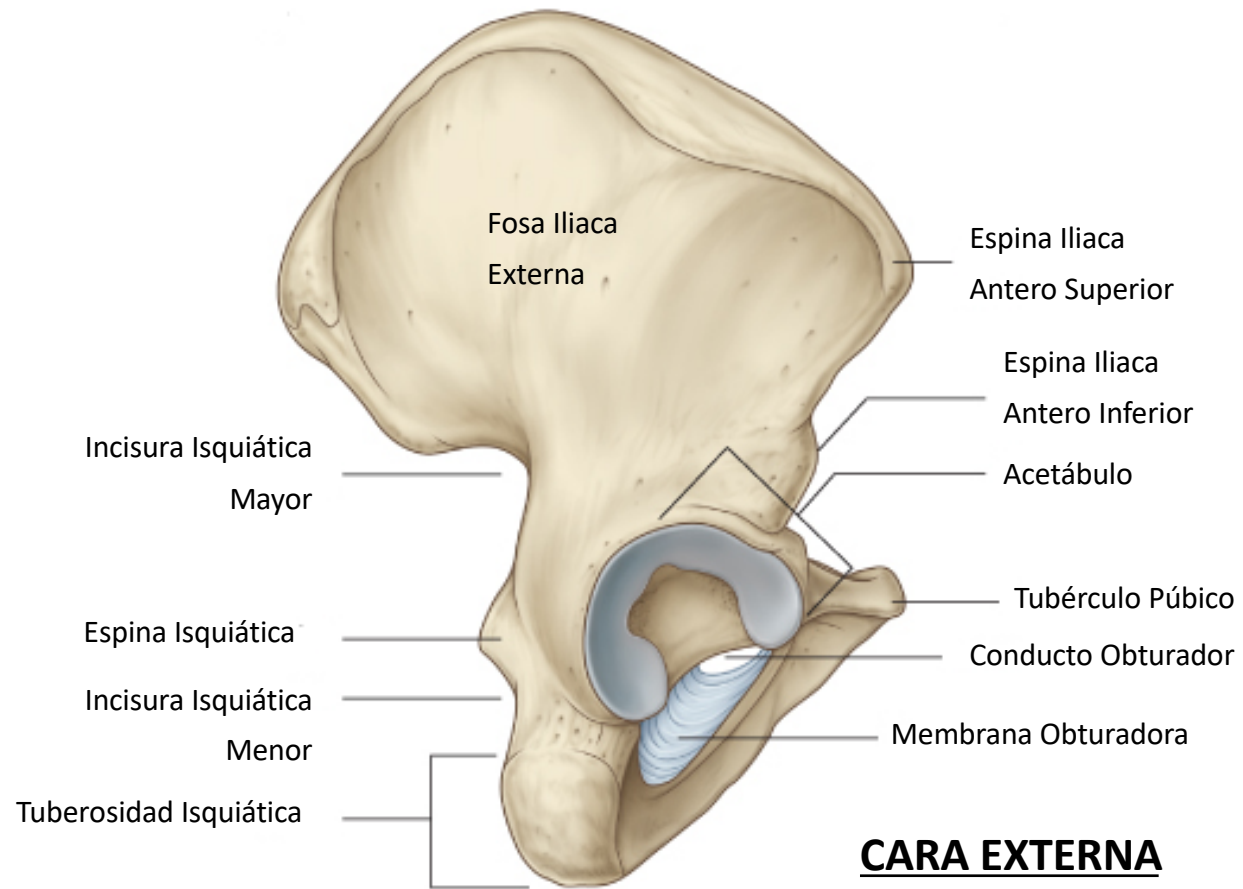

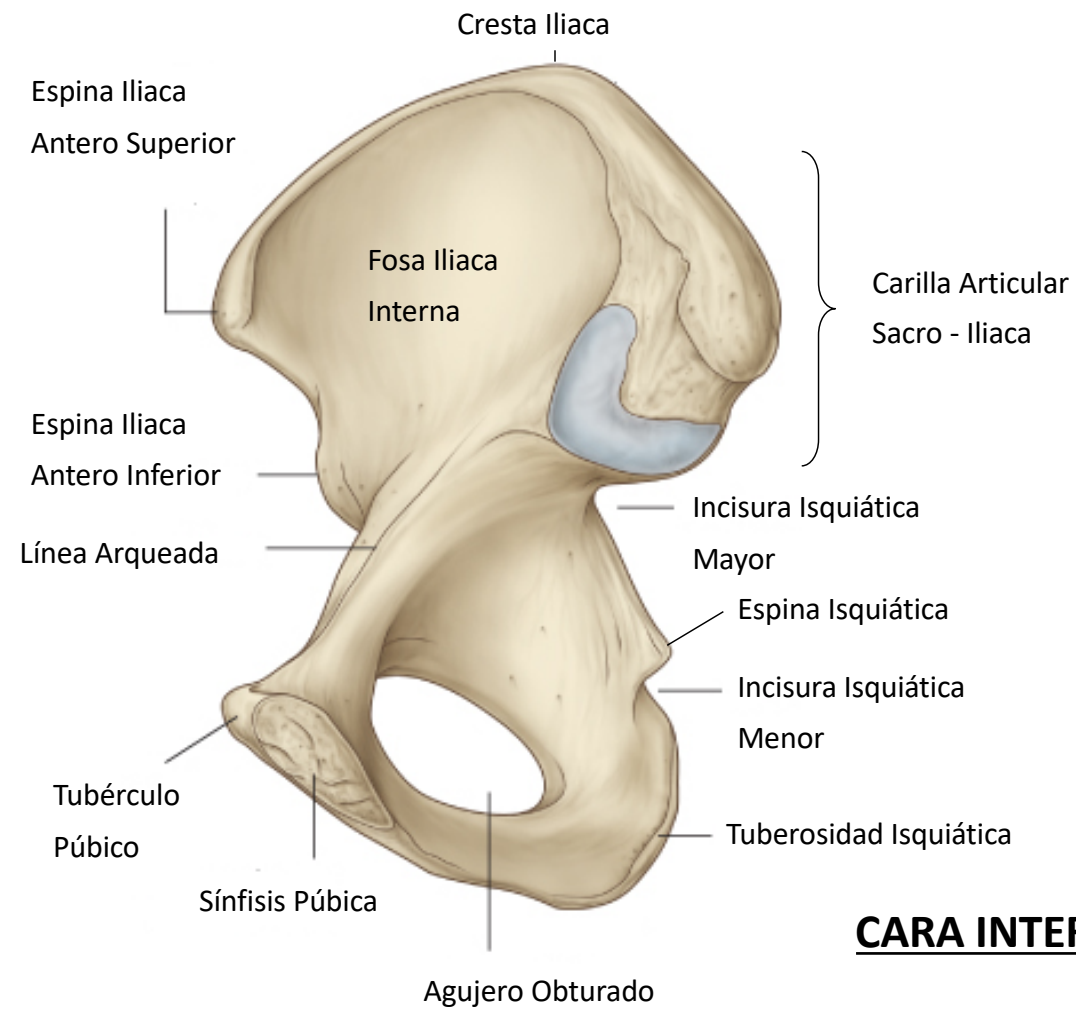

CARA INTERNA

Posición Anatómica Pélvica



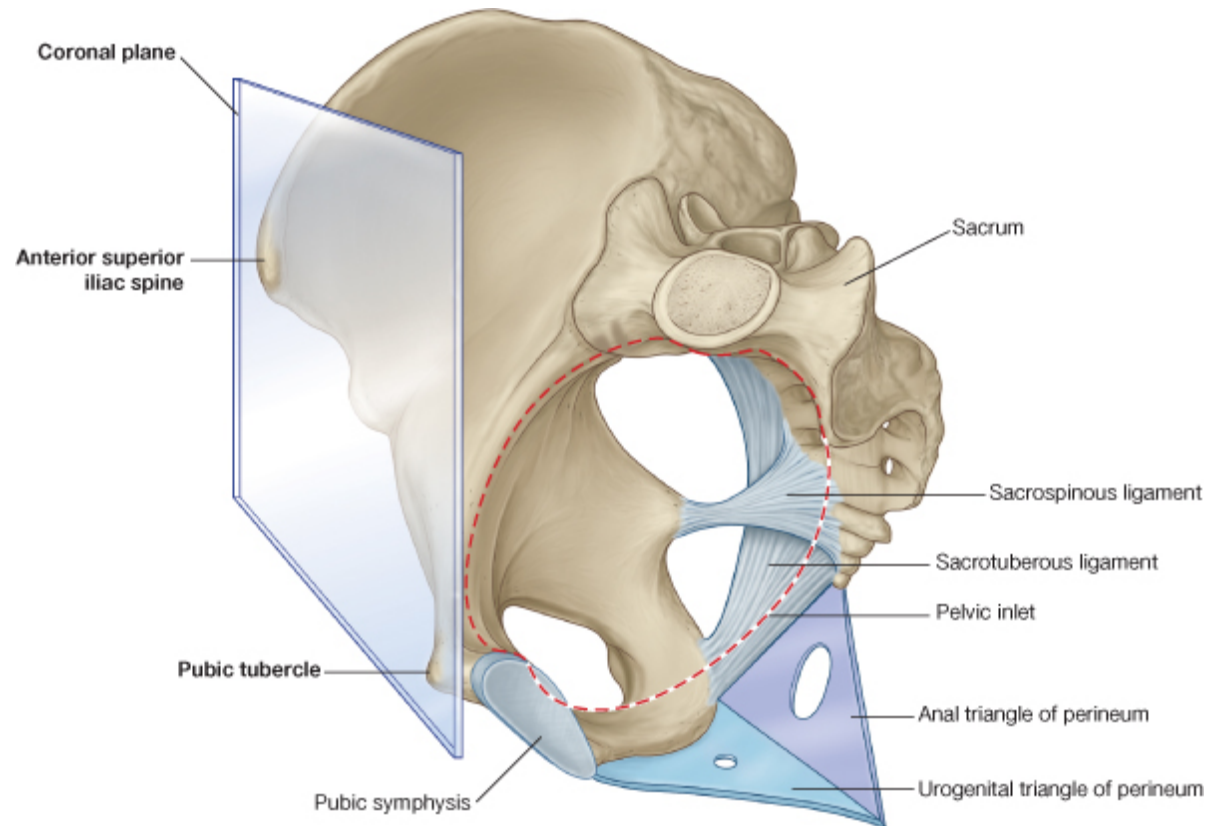

Aperturas Pélvicas

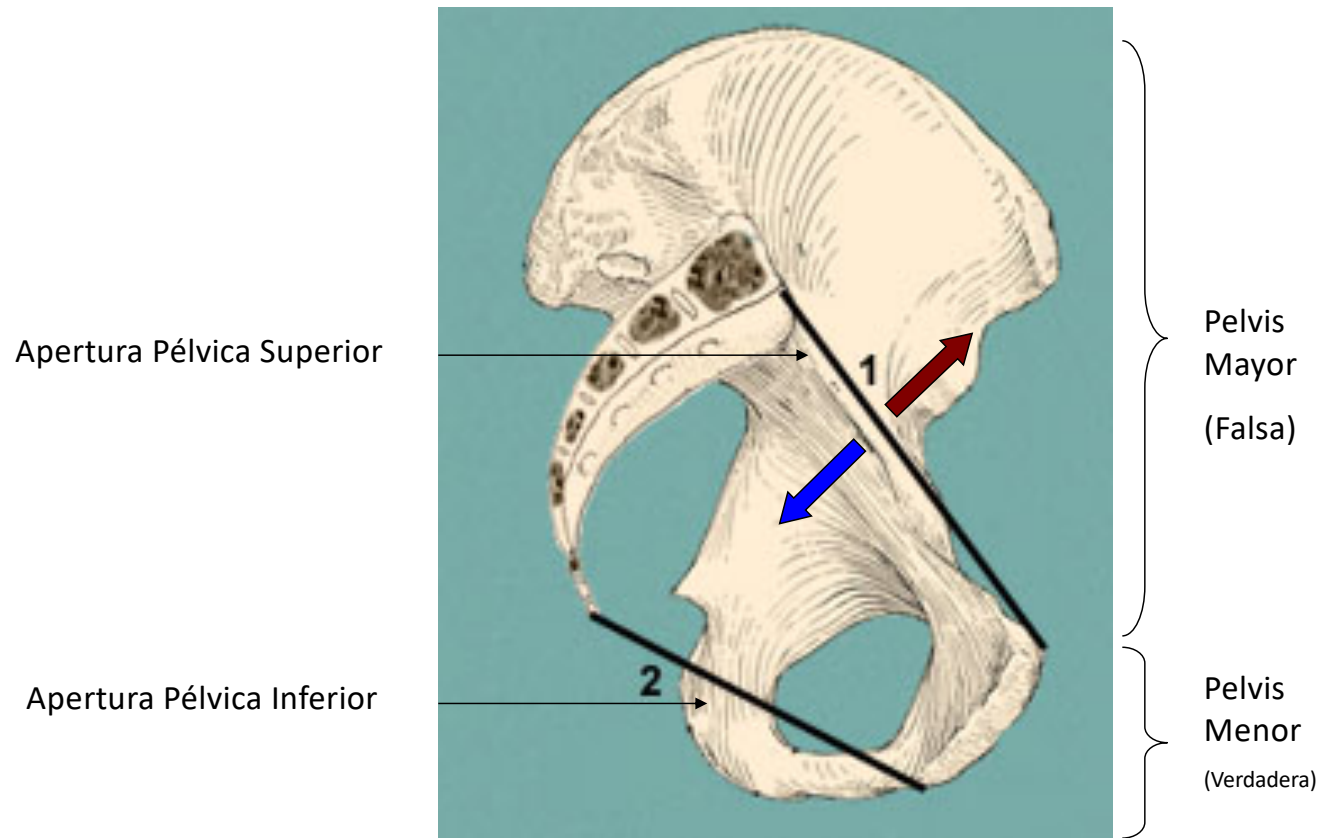

Apertura Pélvica Superior



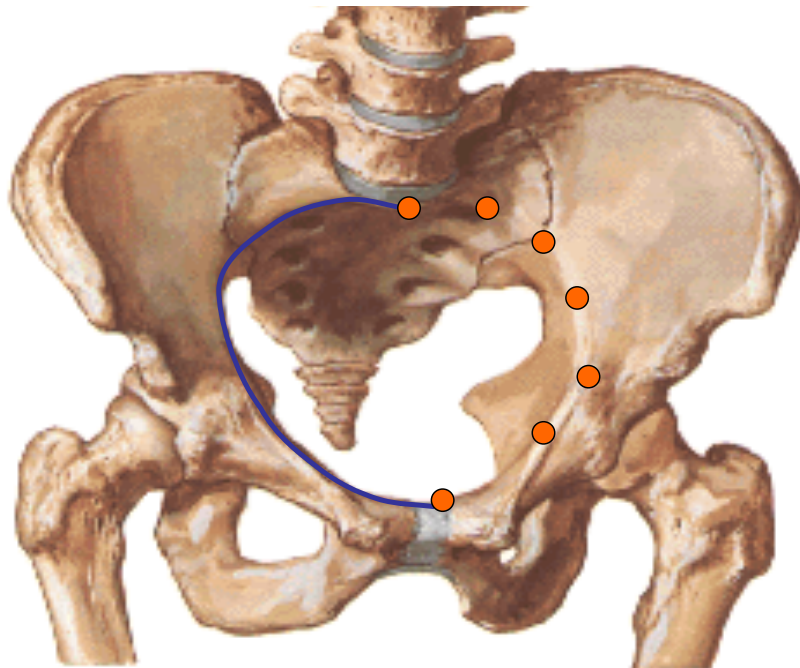

- Promontorio
- Borde anterior de las alas del Sacro
- Articulación Sacro Iliaca
- Línea Arqueada (innominada)
- Eminencia Iliopúbica
- Cresta Pectínea
- Sínfisis Púbrica

Apertura Pélvica Inferior



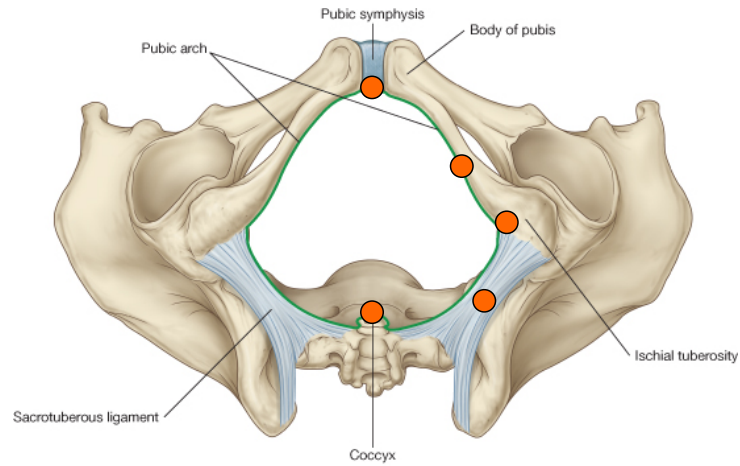

- Sínfisis Púbrica
- Rama Isquiopúbica
- Tuberosidad Isquiática
- Ligamento Sacrotuberoso
- Vértice del Coxis

Artrología



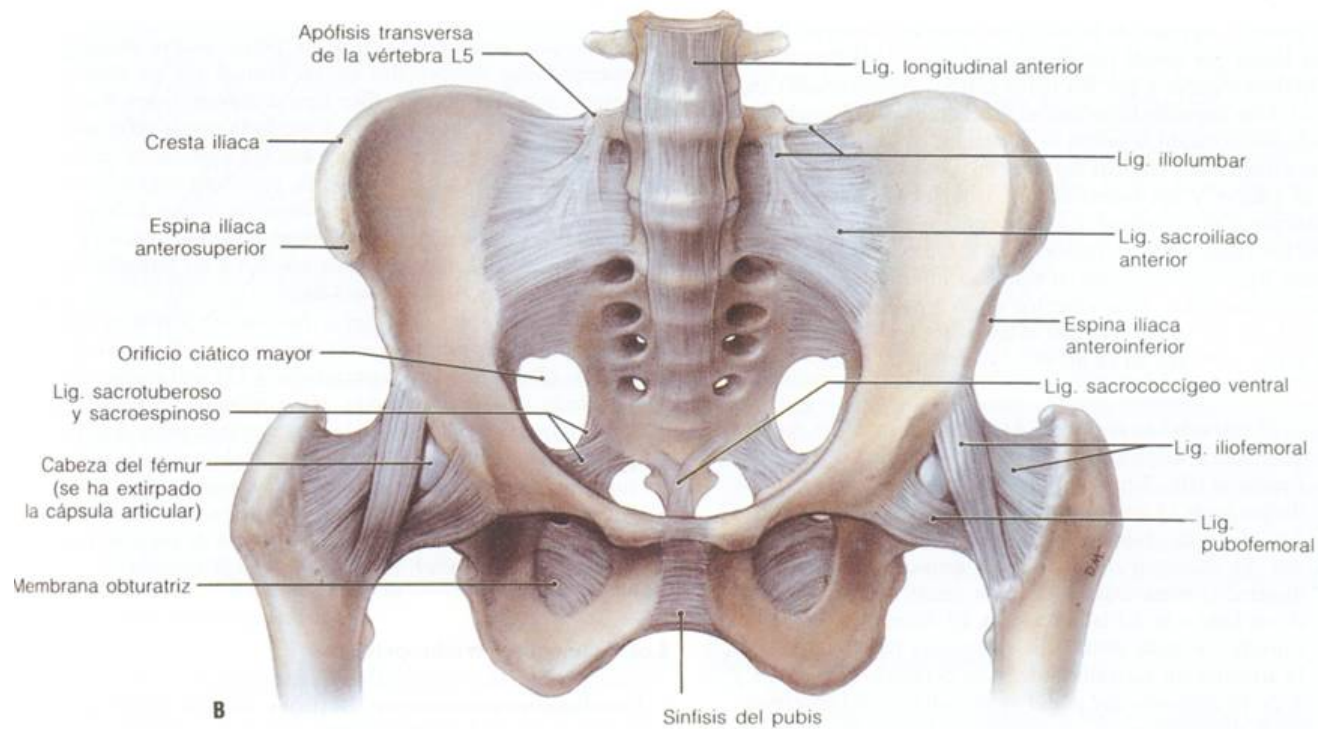

Artrología

Articulación
Sacroiliaca

Sínfisis Púbrica



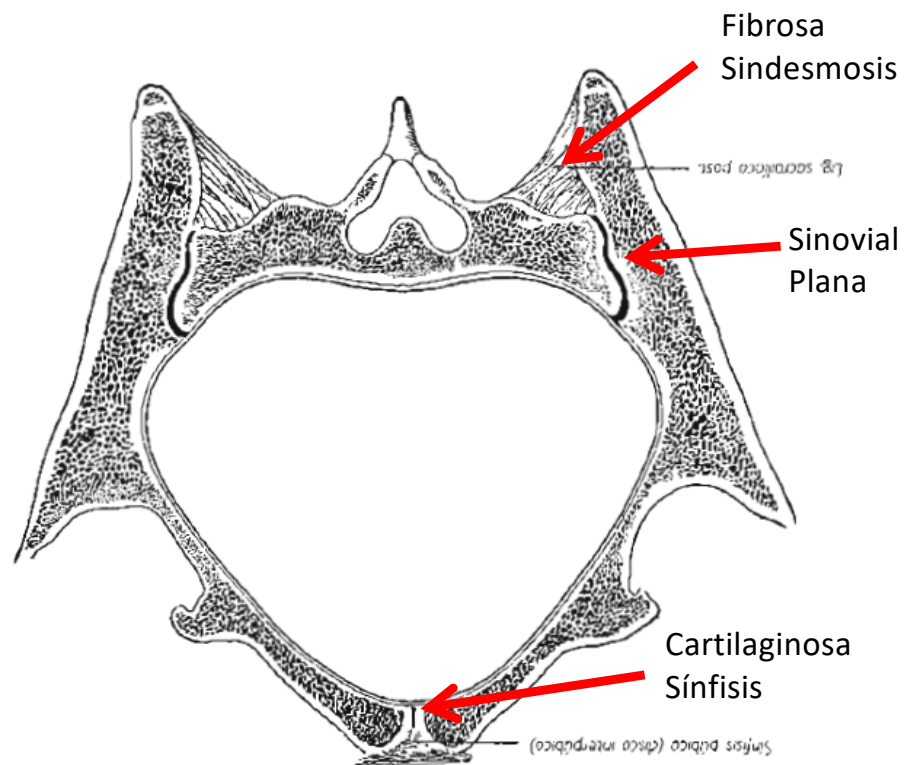

Ligamentos Pélvicos Posteriores



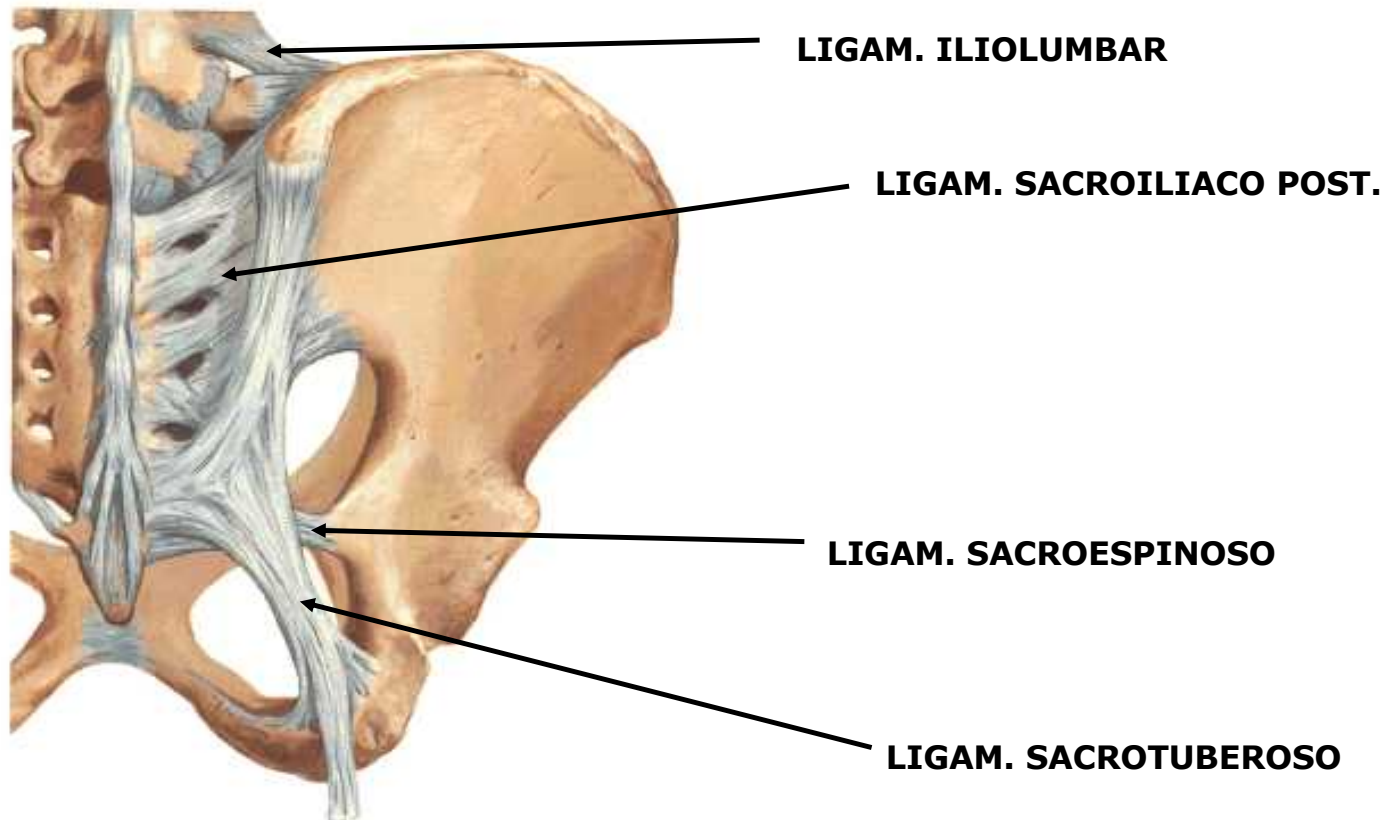

Ligamentos Pélvicos Anteriores

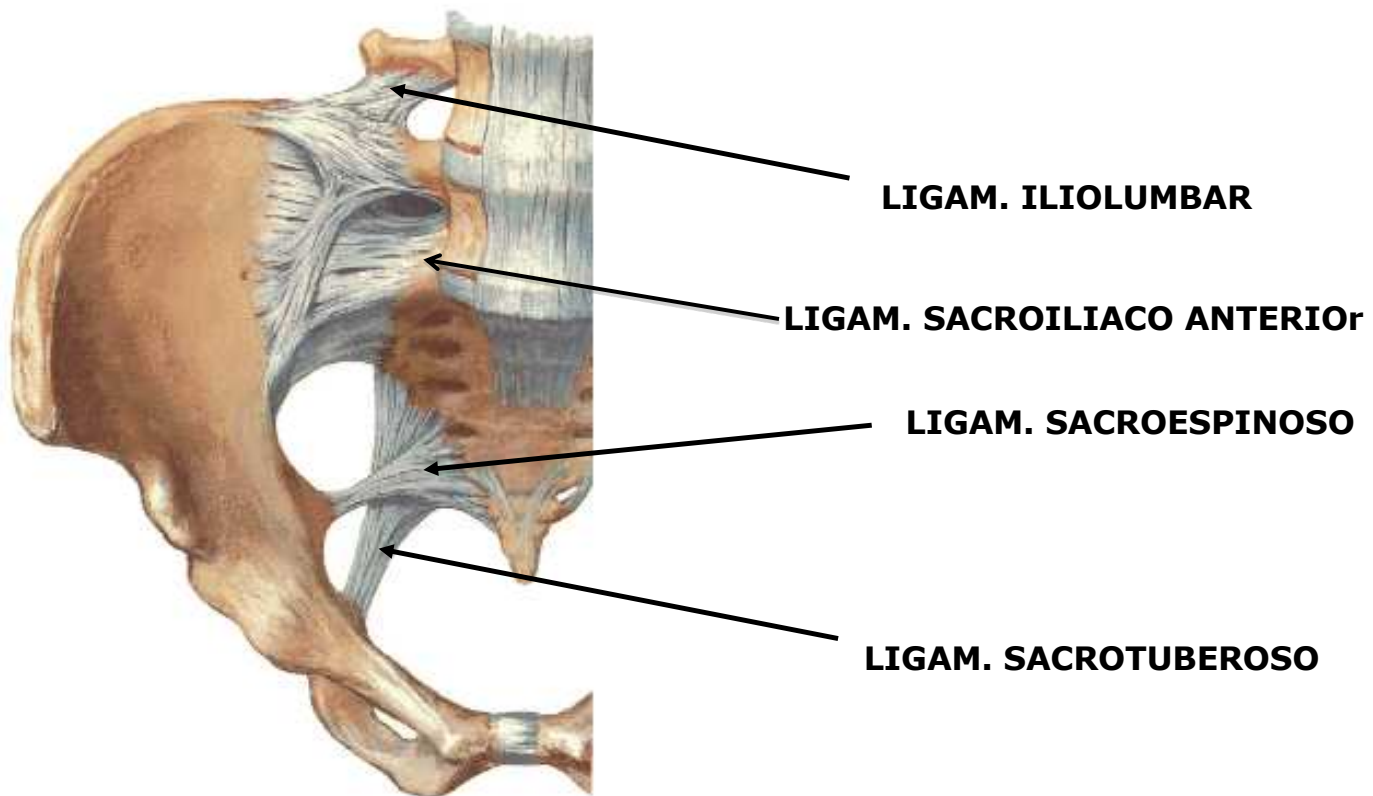

Pelvis Masculina v Femenina

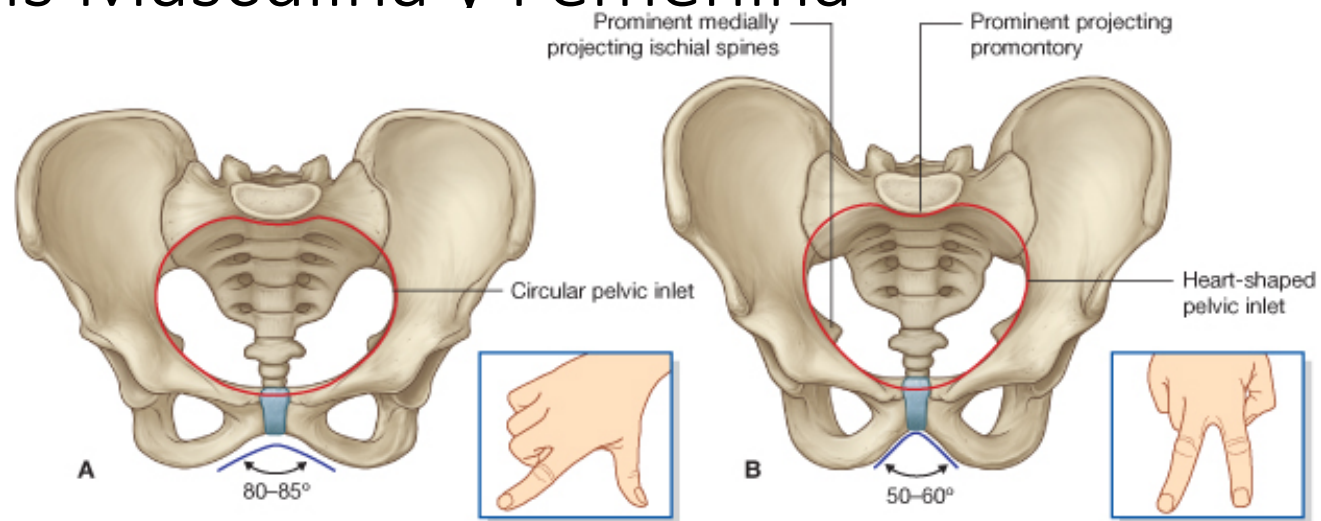

Piso Pélvico

- Músc



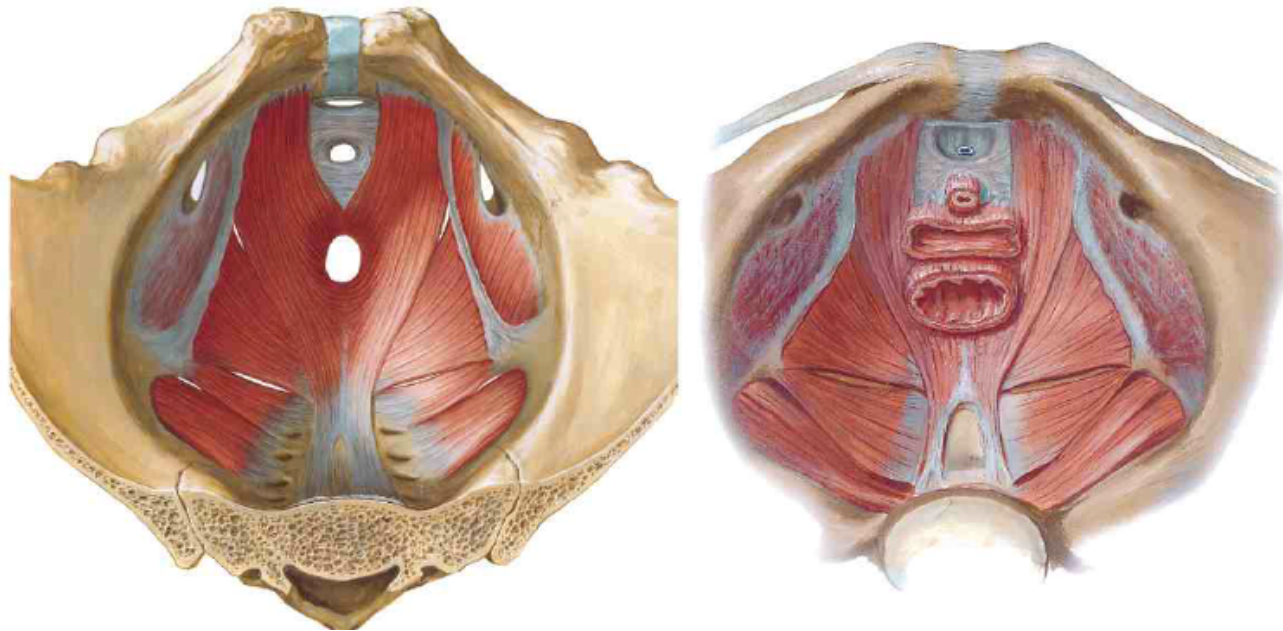

Límite Inferior Cavity Pélvica



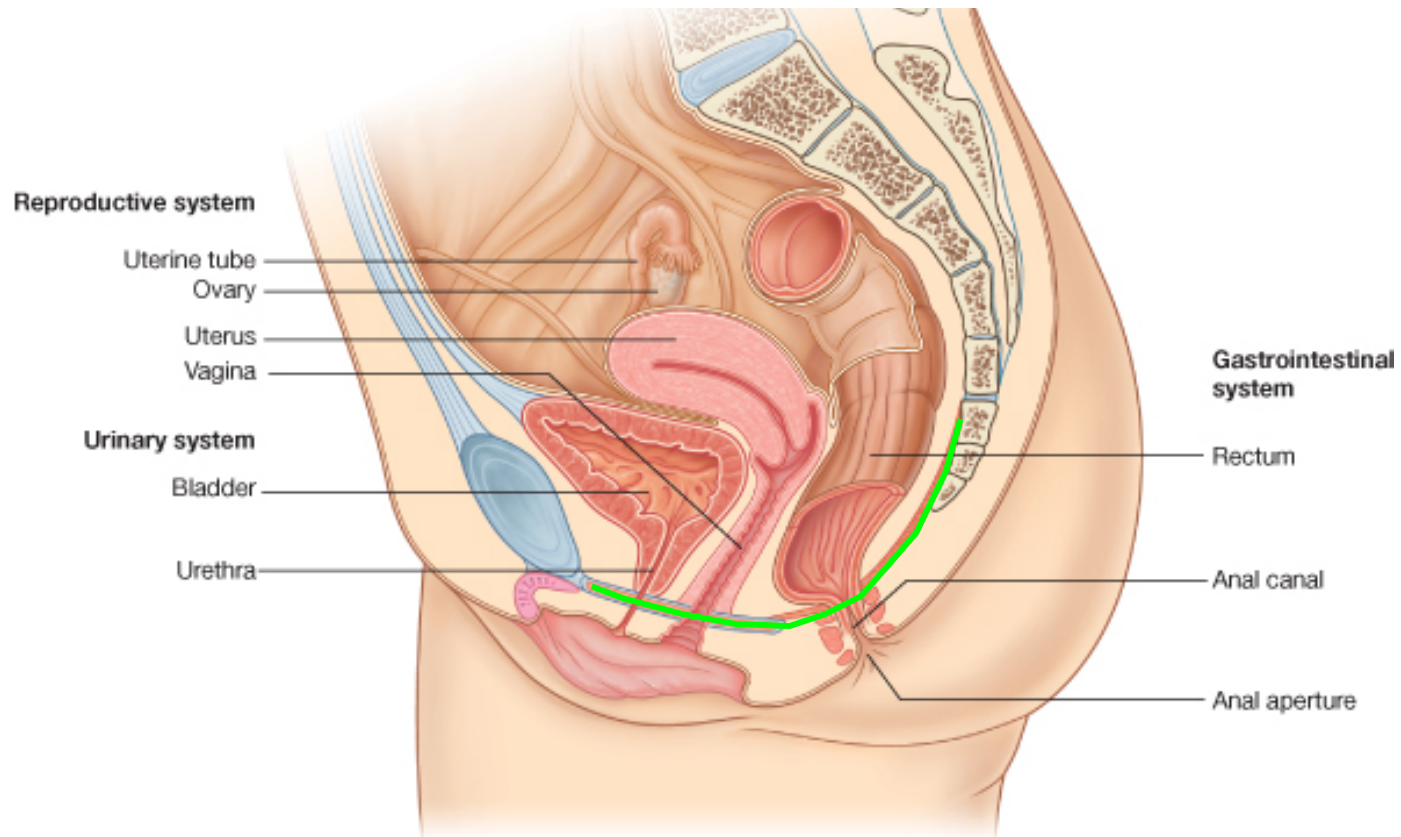

Pared Inferior Cavidad Pélvica

=

Piso Pélvico



M. Elevador del Ano

+

M. Coccígeo



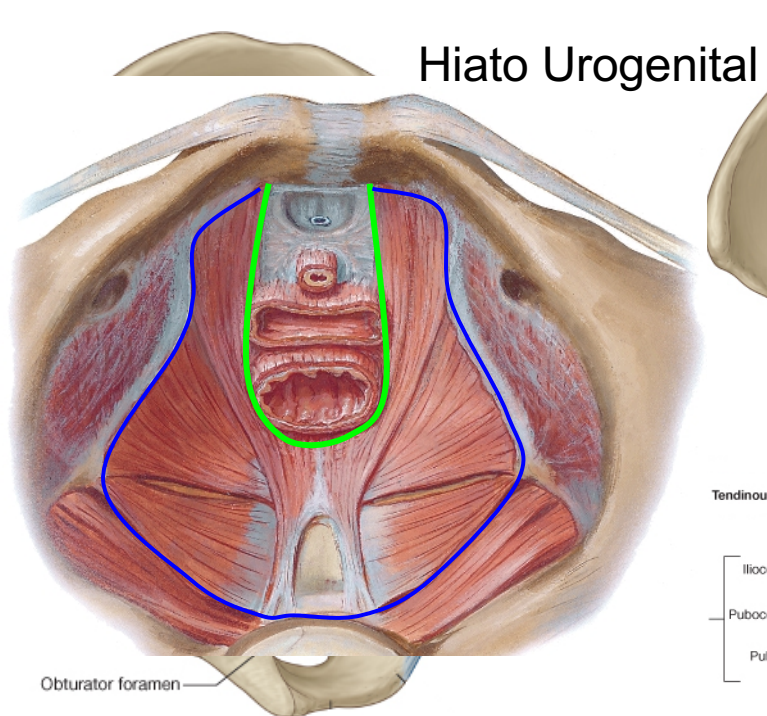

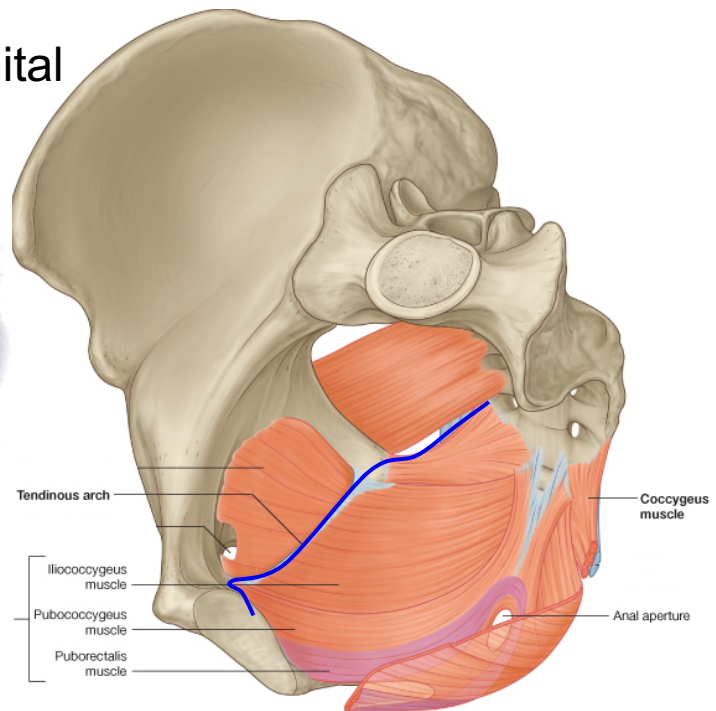

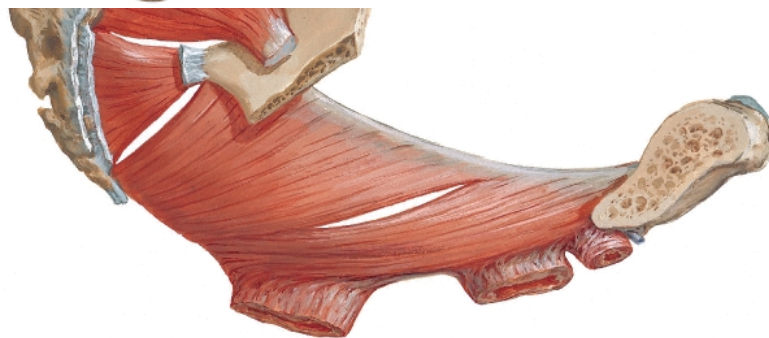

Inserción lateral
Piso Pélvico



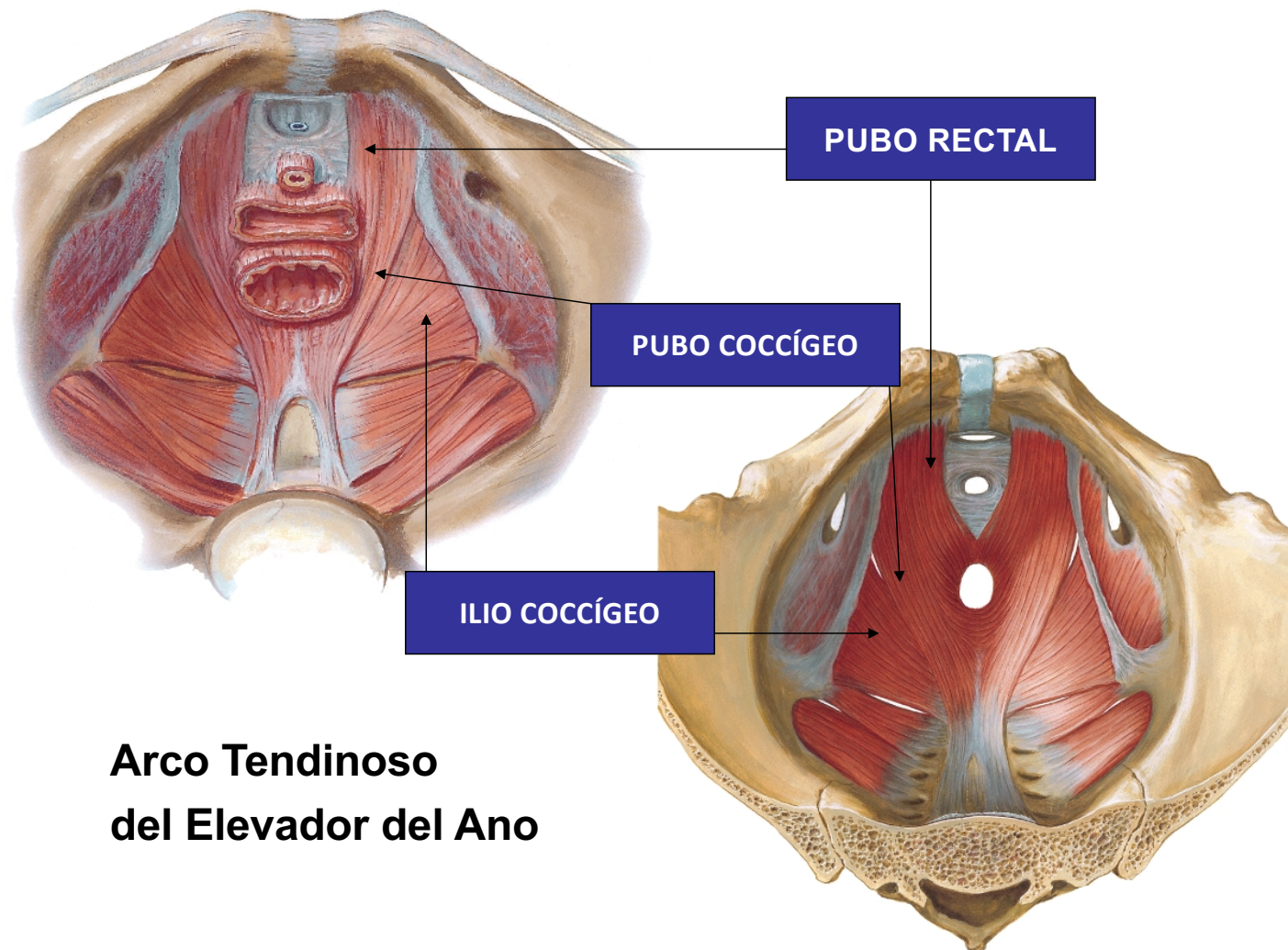

**Arco Tendinoso
del Elevador del Ano**

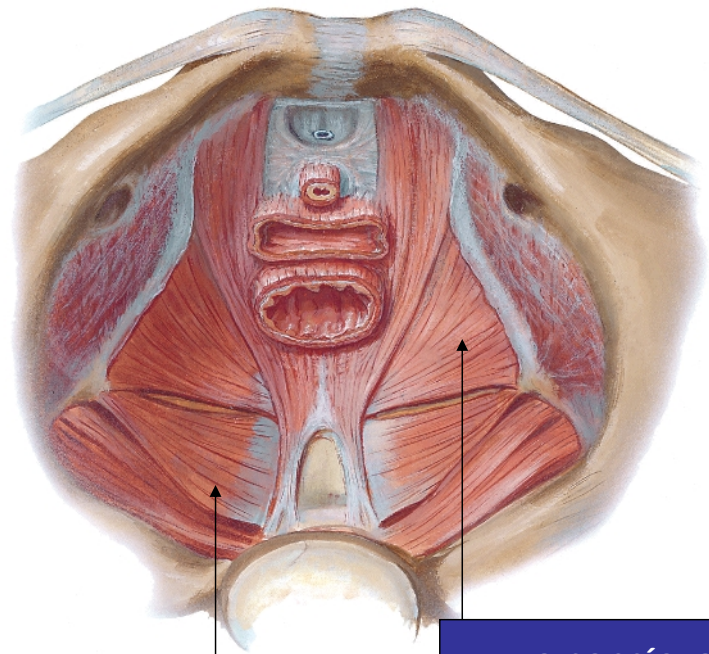

Arco Tendinoso del Elevador del Ano



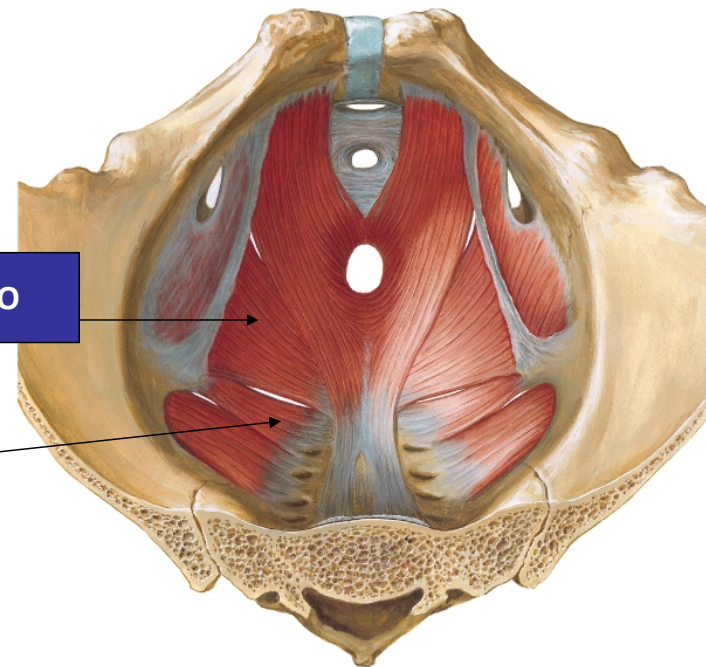

ILIO COCCÍGEO

COCCÍGEO





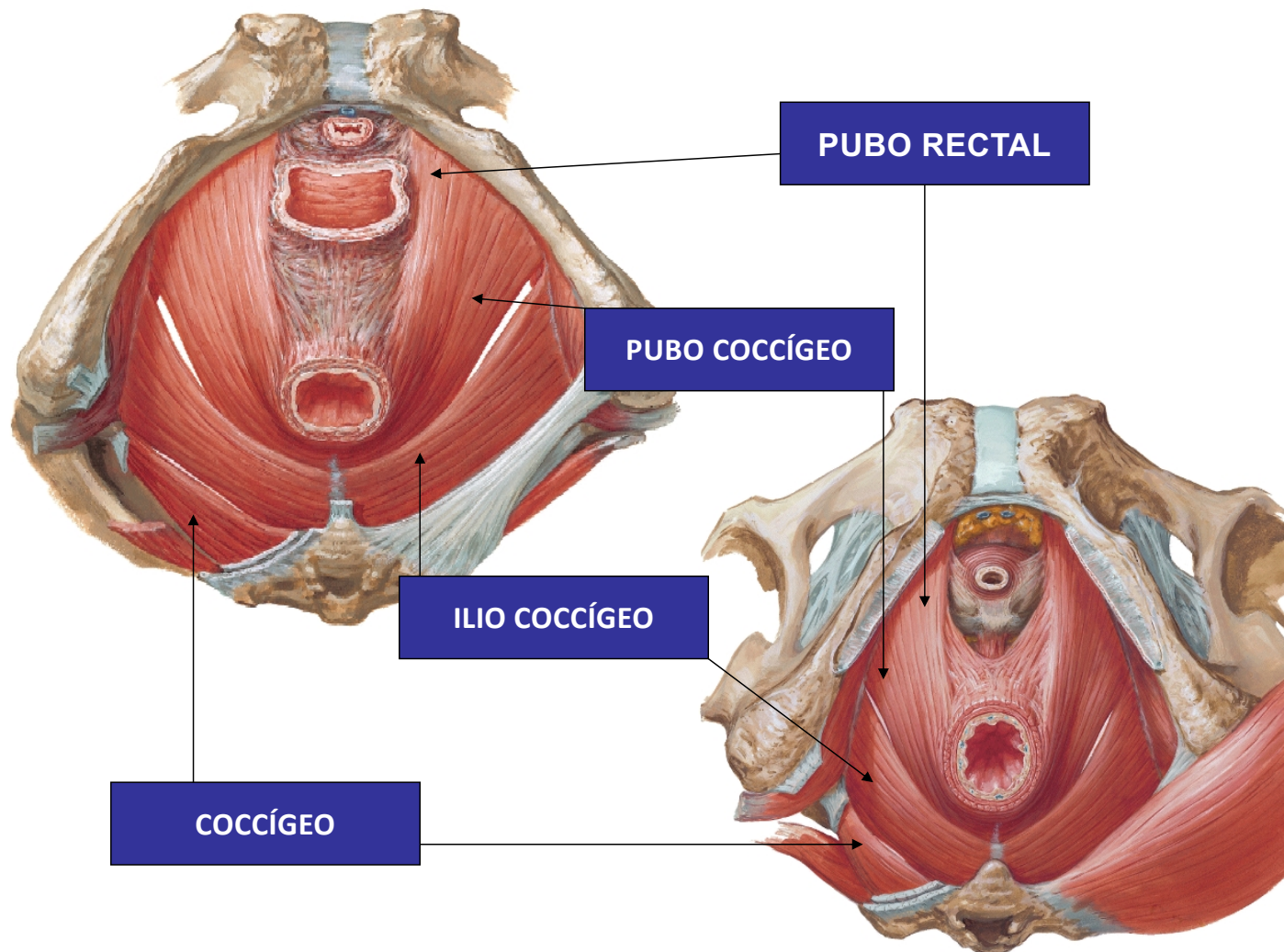

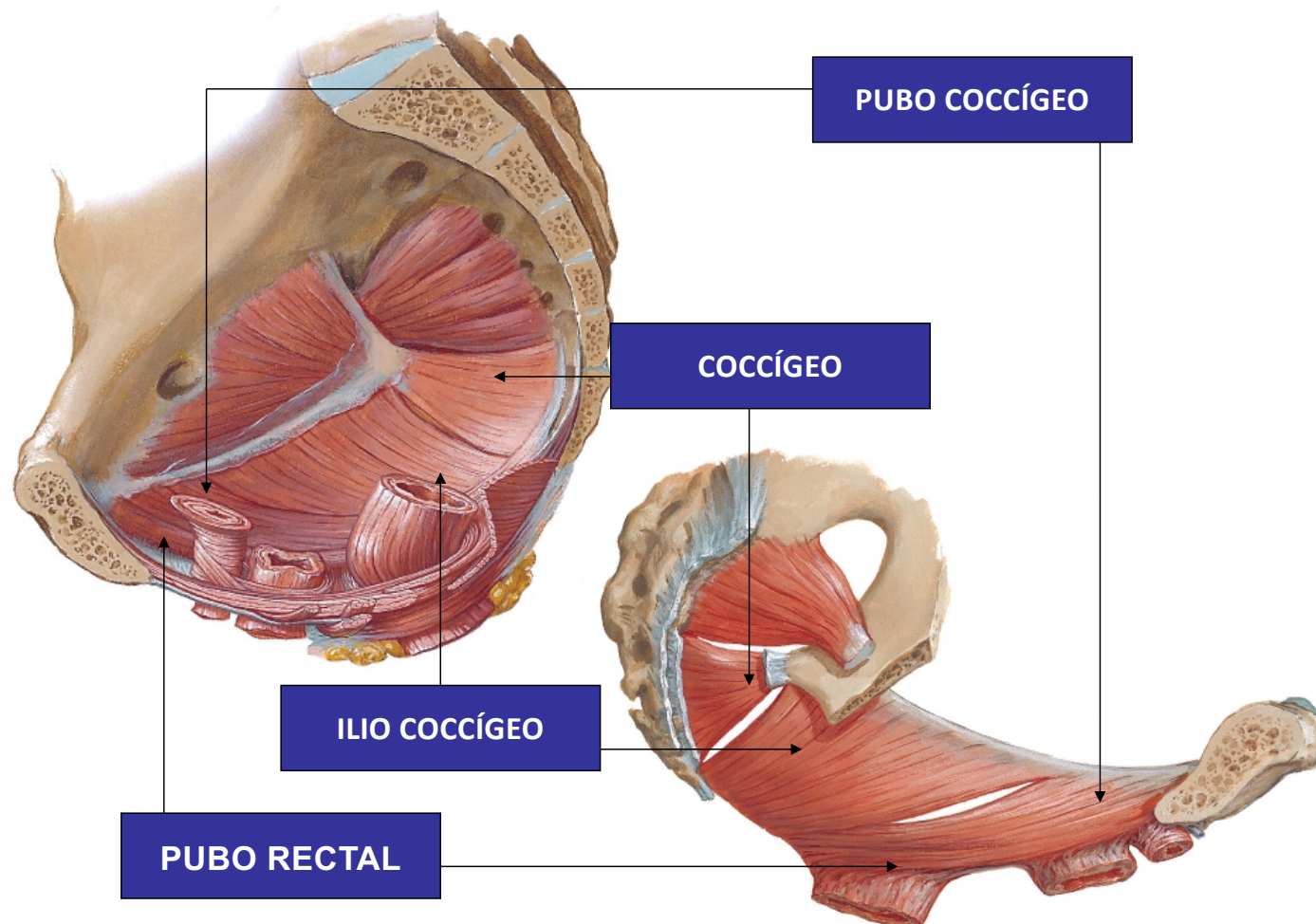

Visión Posterior del Piso Pélvico





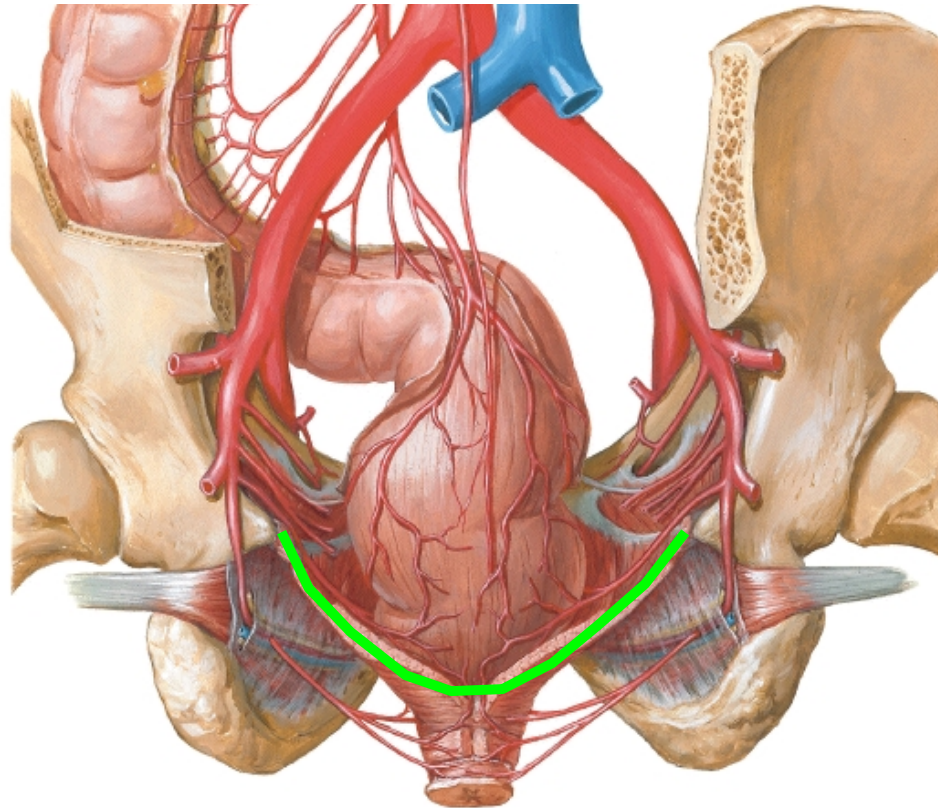

Pelvis y piso pélvico

Dr. Álvaro Heras G.