MÉDULA ESPINAL Y NERVIOS ESPINALES

Adriana Armijo Arévalo MSc, Kgl.

Programa de Anatomía y Biología del Desarrollo
ICBM, Facultad de Medicina
Universidad de Chile
Santiago, 15 de Marzo de 2011

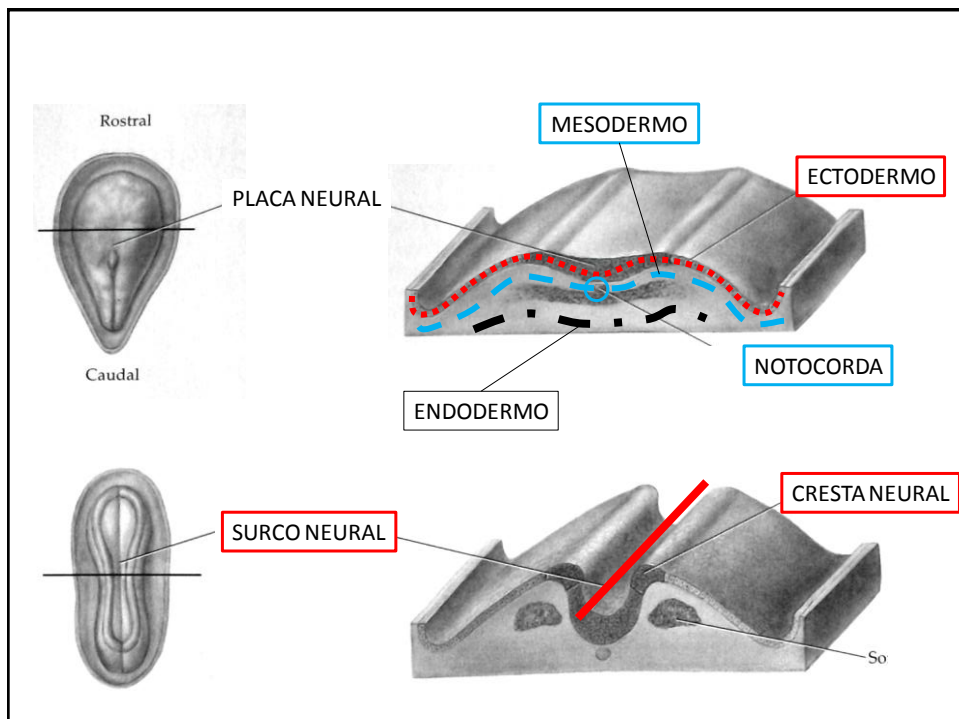

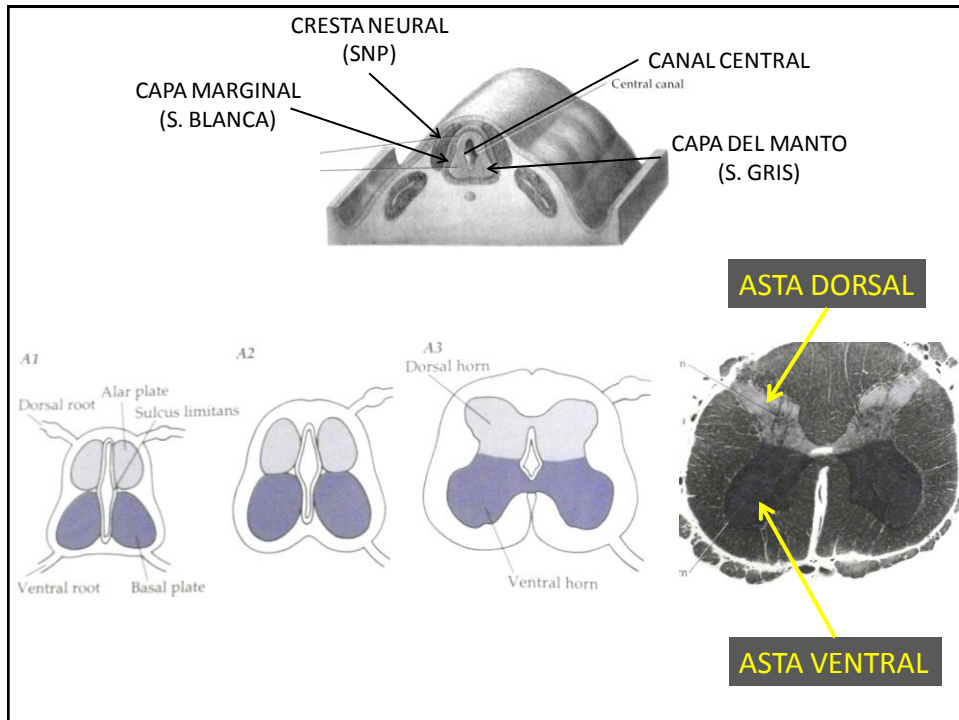

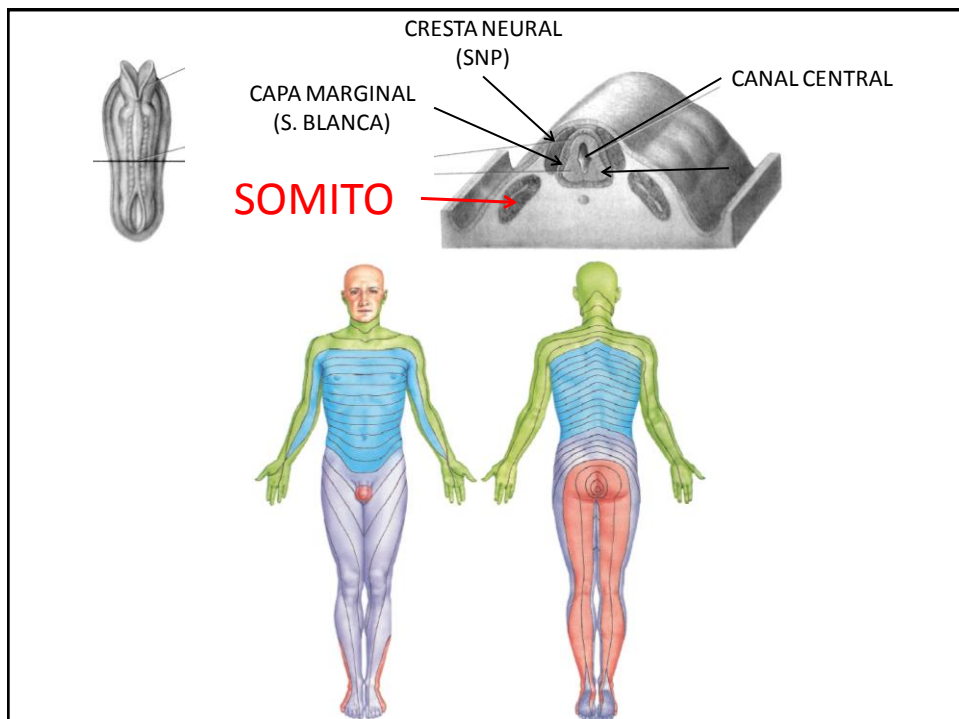

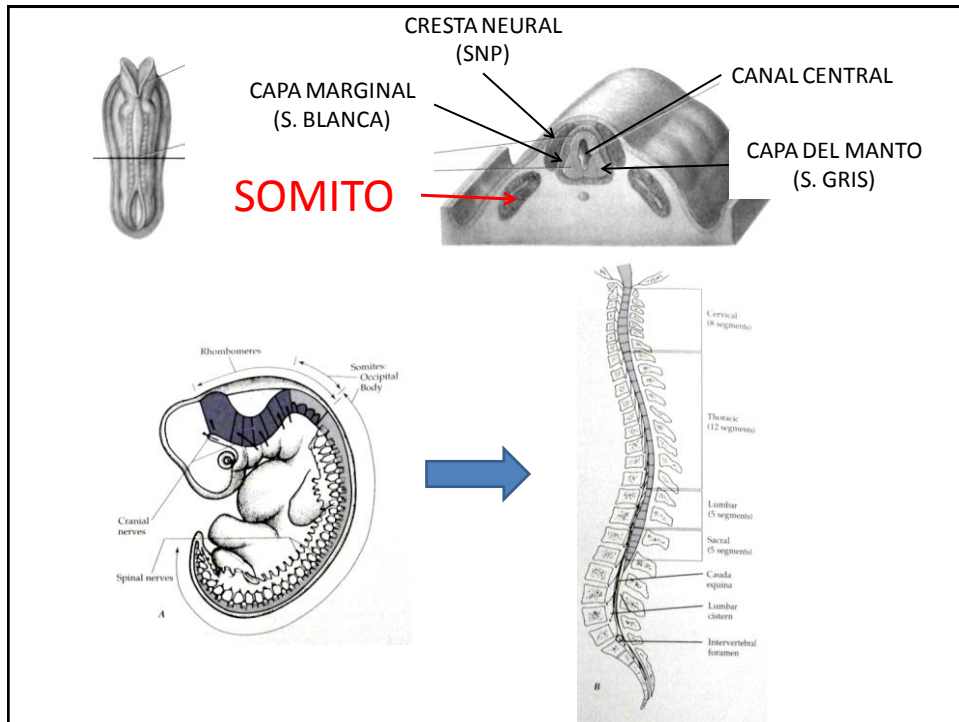

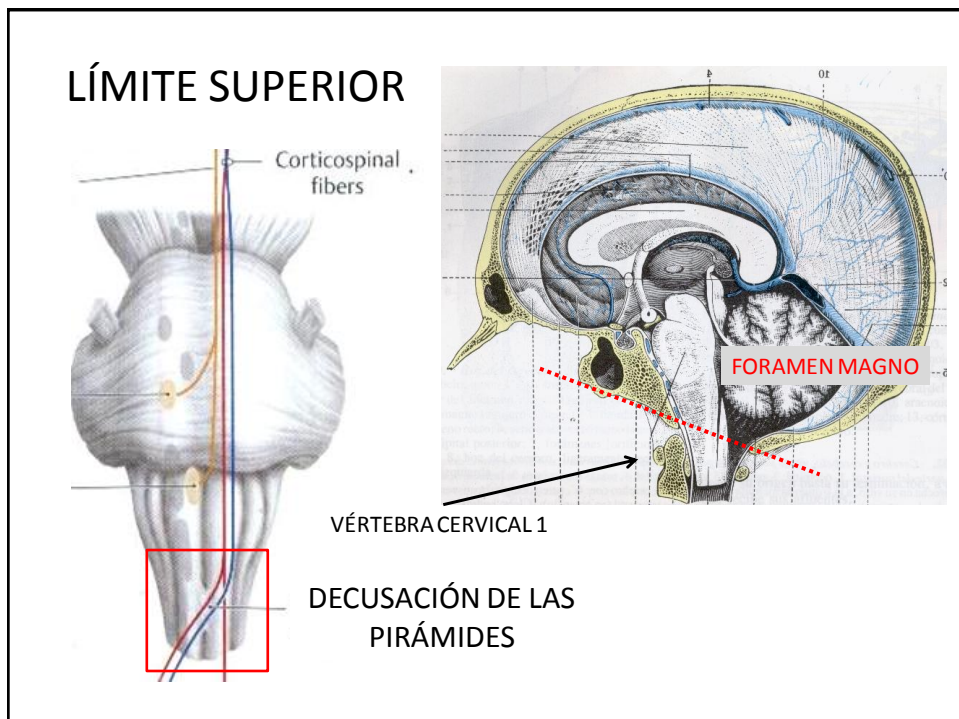

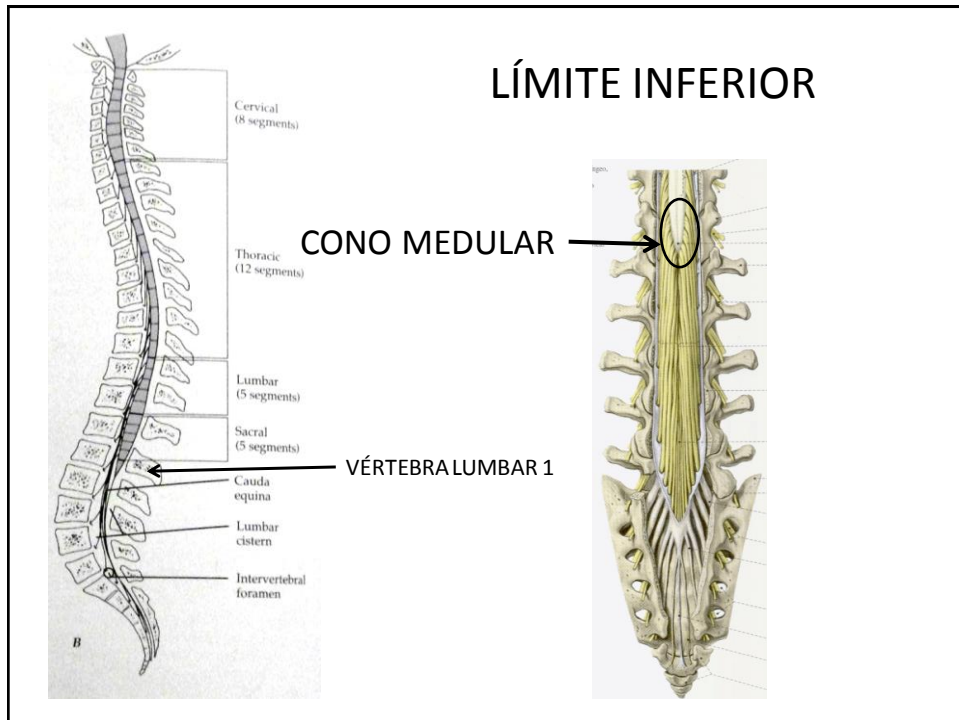

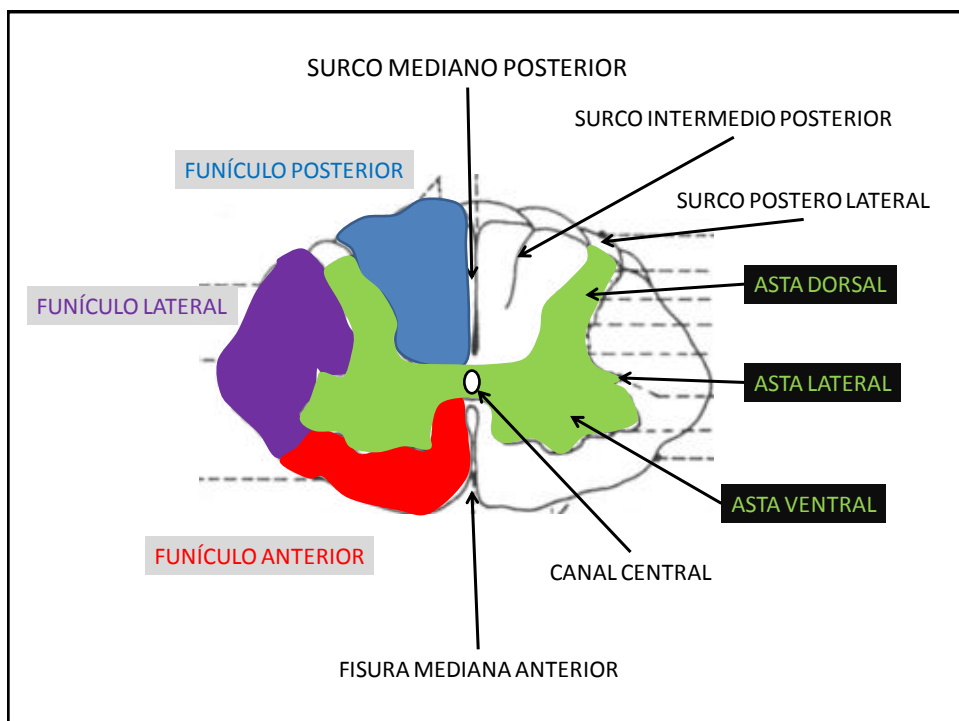

ORGANIZACIÓN DE LA SUSTANCIA BLANCA



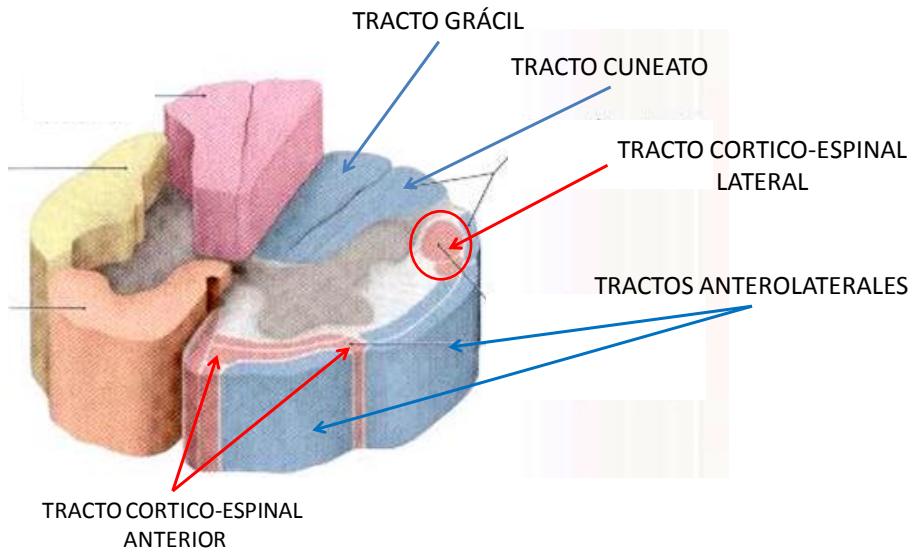

ORGANIZACIÓN DE LA SUSTANCIA GRIS



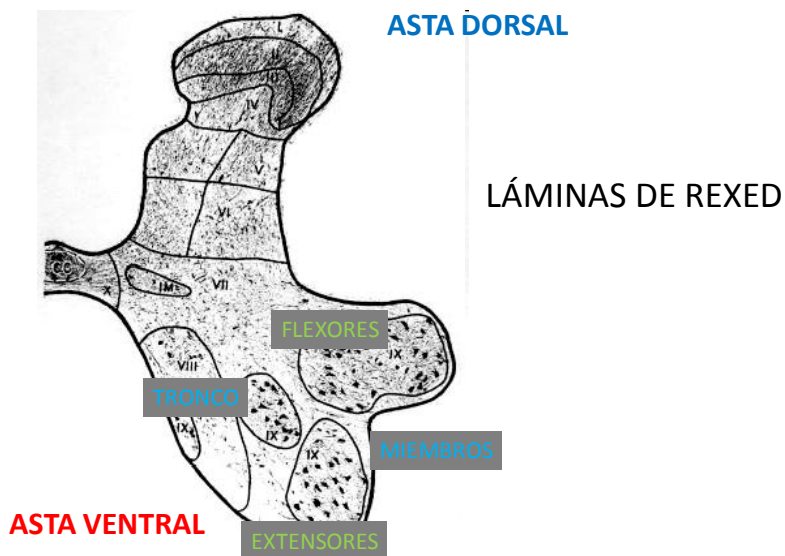

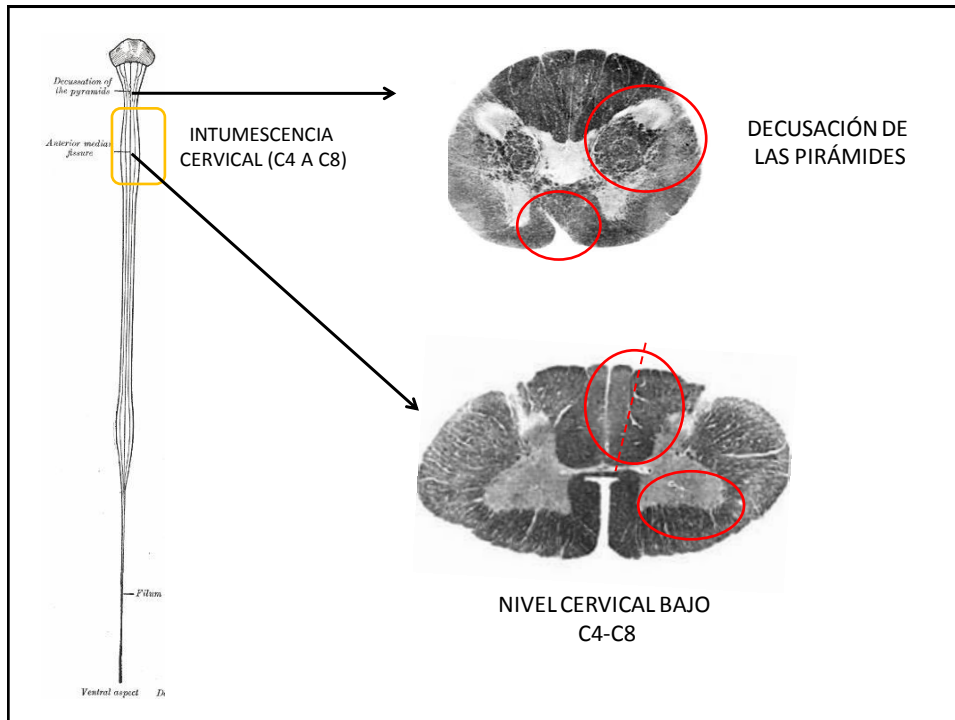

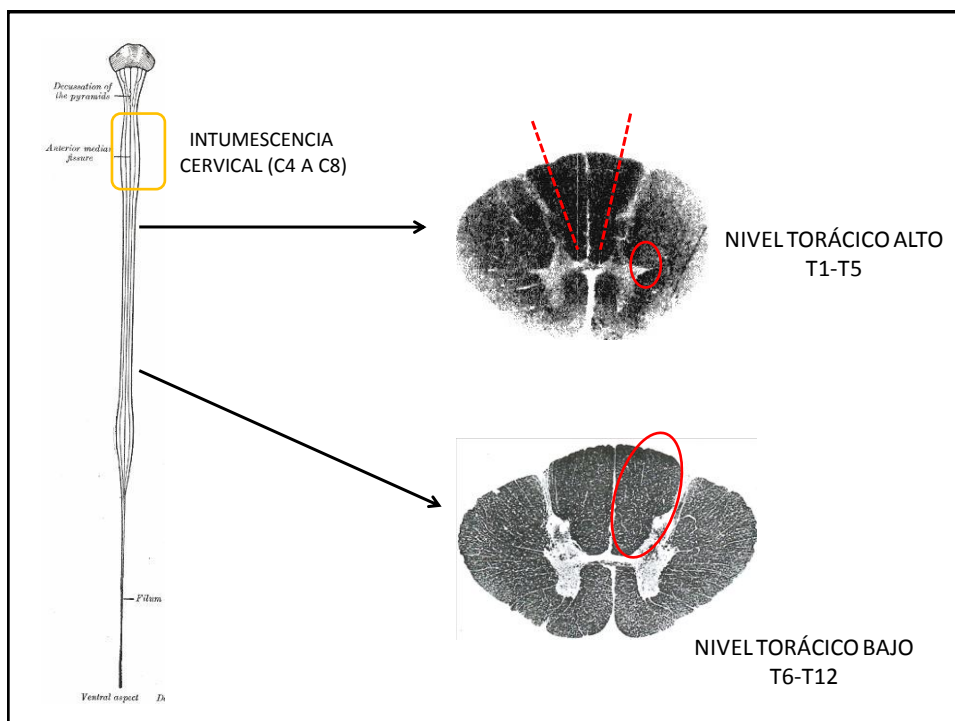

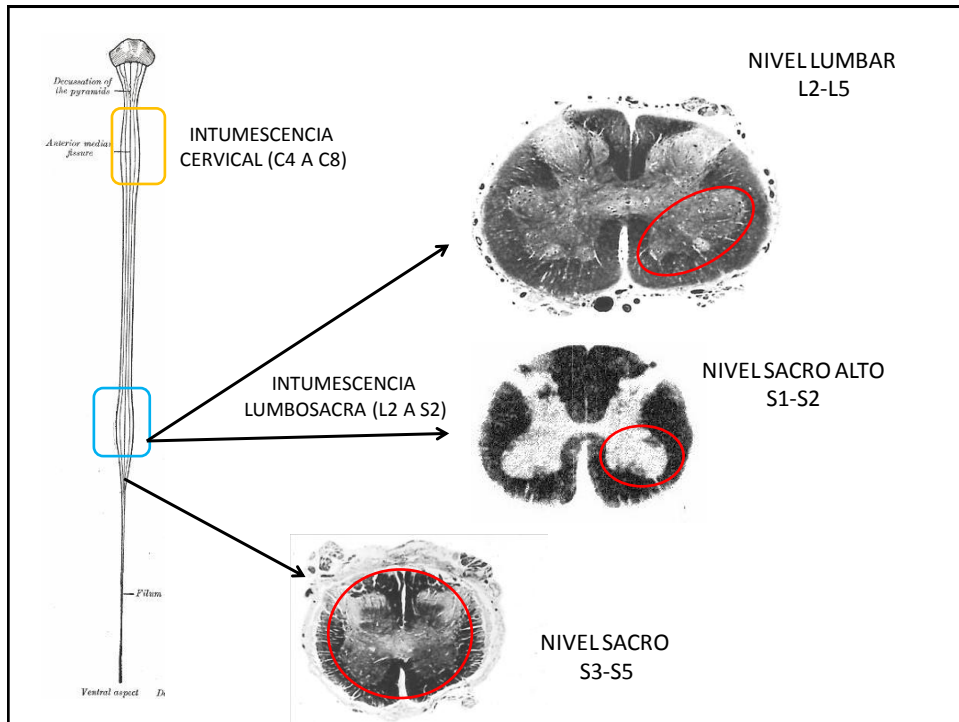

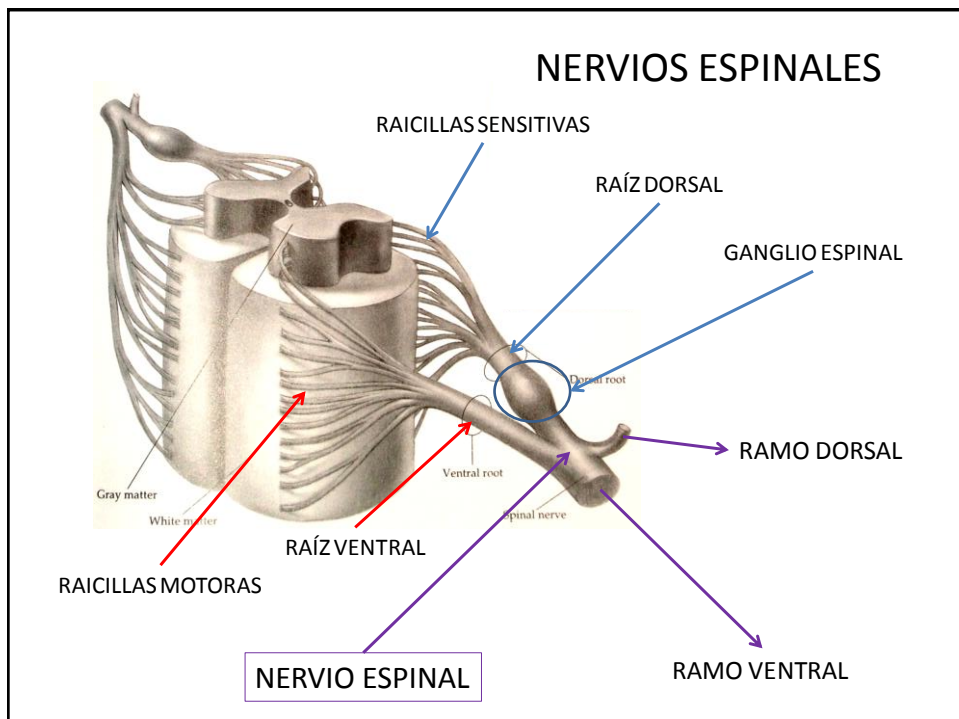

NERVIO INTERCOSTAL



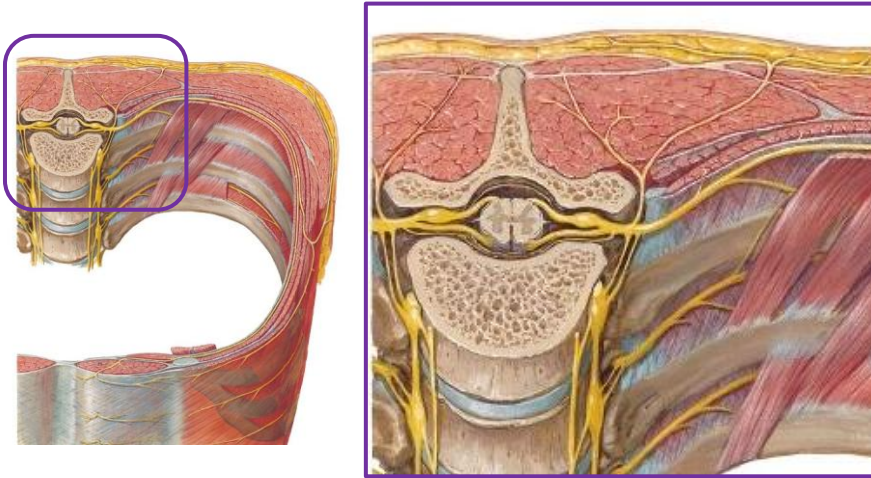

PLEXO



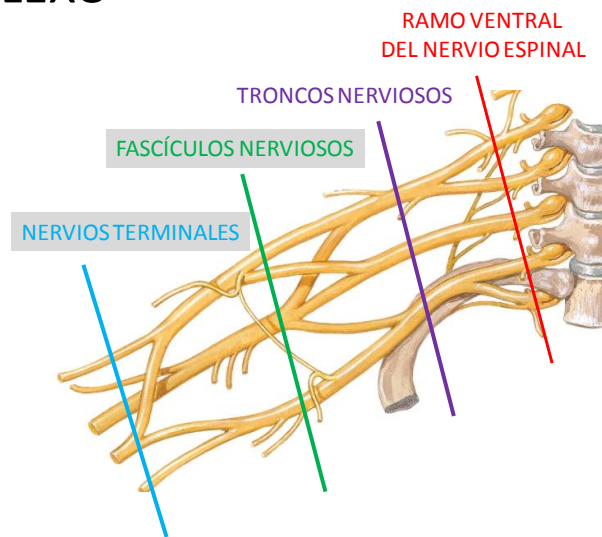

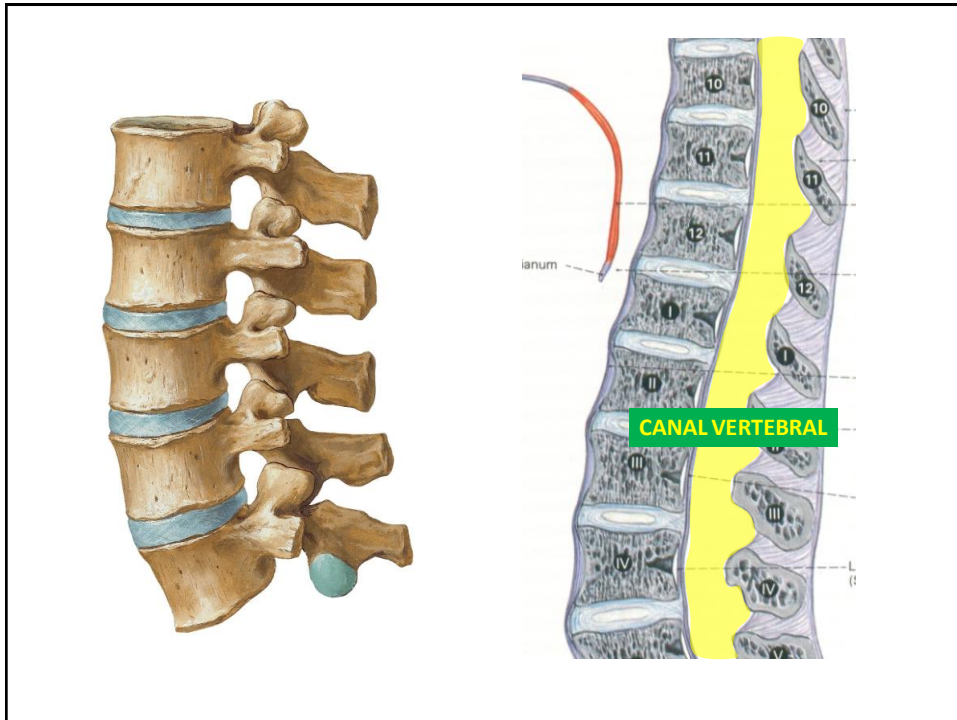

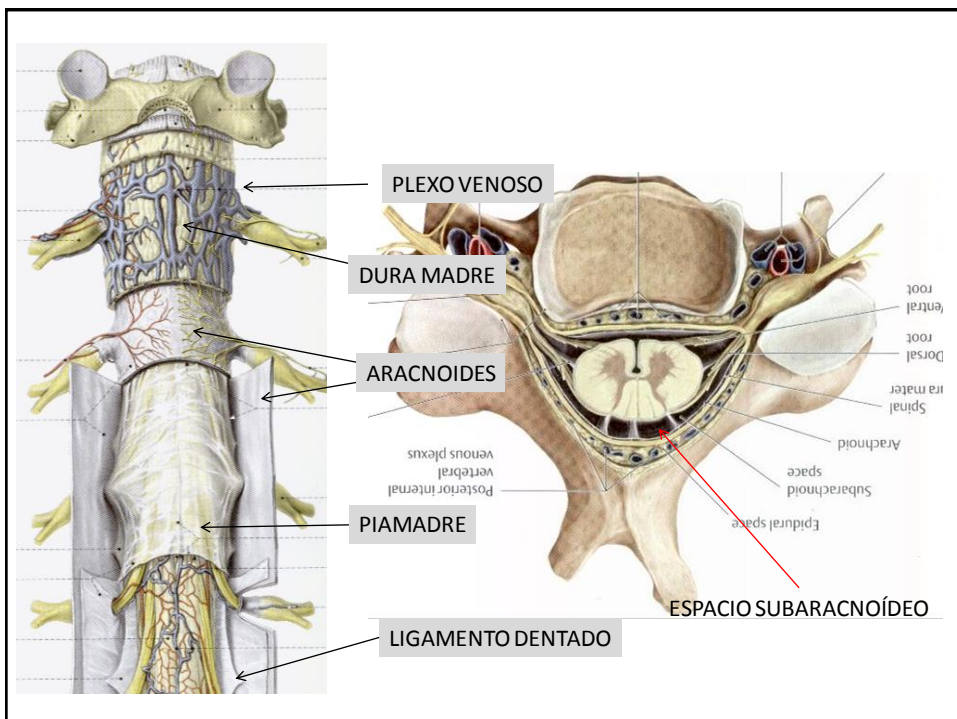

CISTERNA LUMBAR

L1



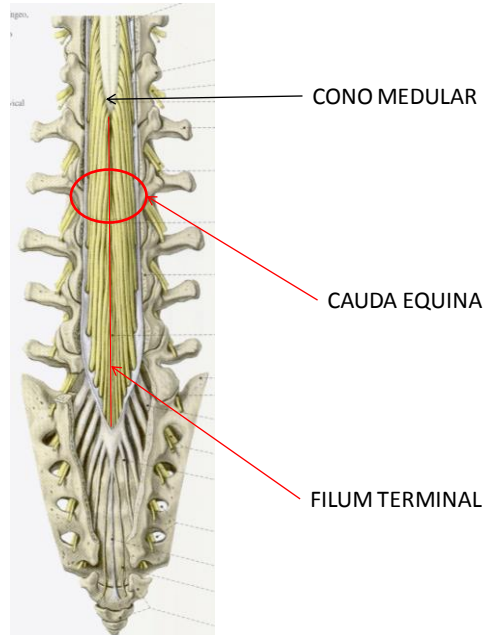

IRRIGACIÓN



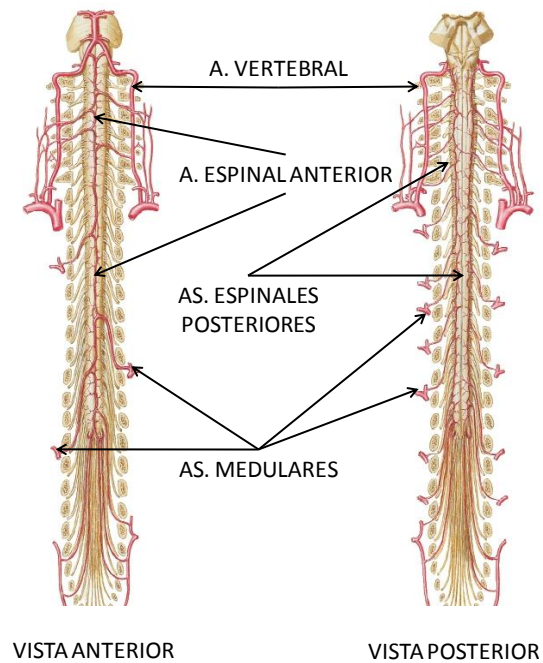

REFERENCIAS

1. **Terminologia Anatomica. International Anatomical Terminology 1998.**
2. **Atlas Anatomía Humana Frank Netter 1996.**
3. **Atlas de Anatomía. Wolf – Heidegger's. Ed. Marban.**
4. **Neuroanatomy Text and Antlas. John H. Martin. Second Edition 1996.Ed. Mc Graw Hill.**