Taller neoplasias TM y Fono 2010



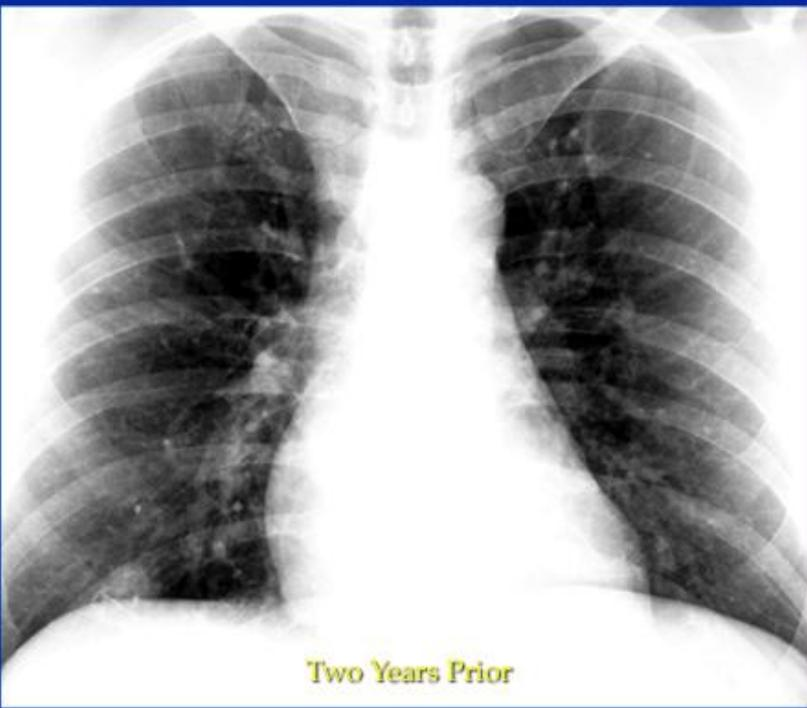

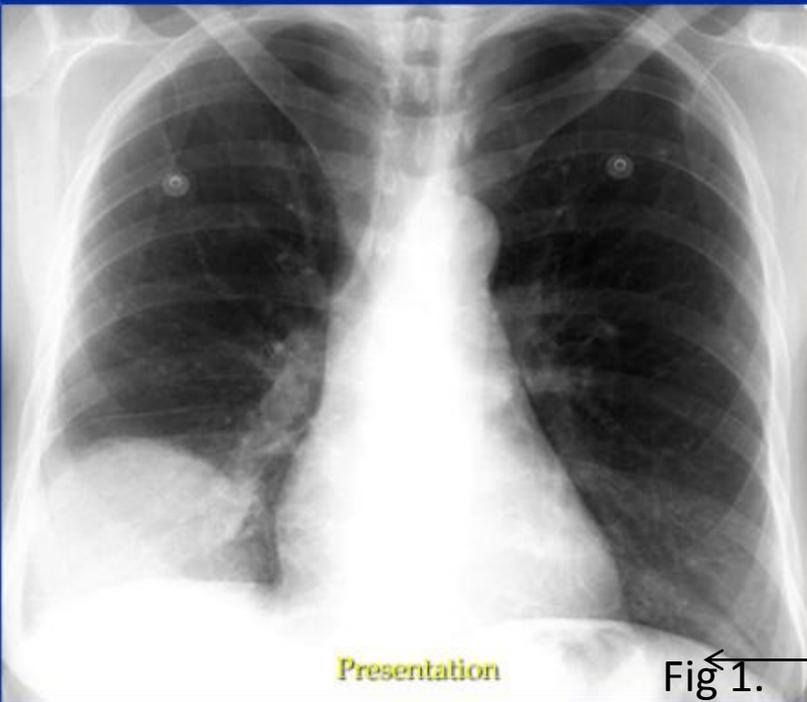

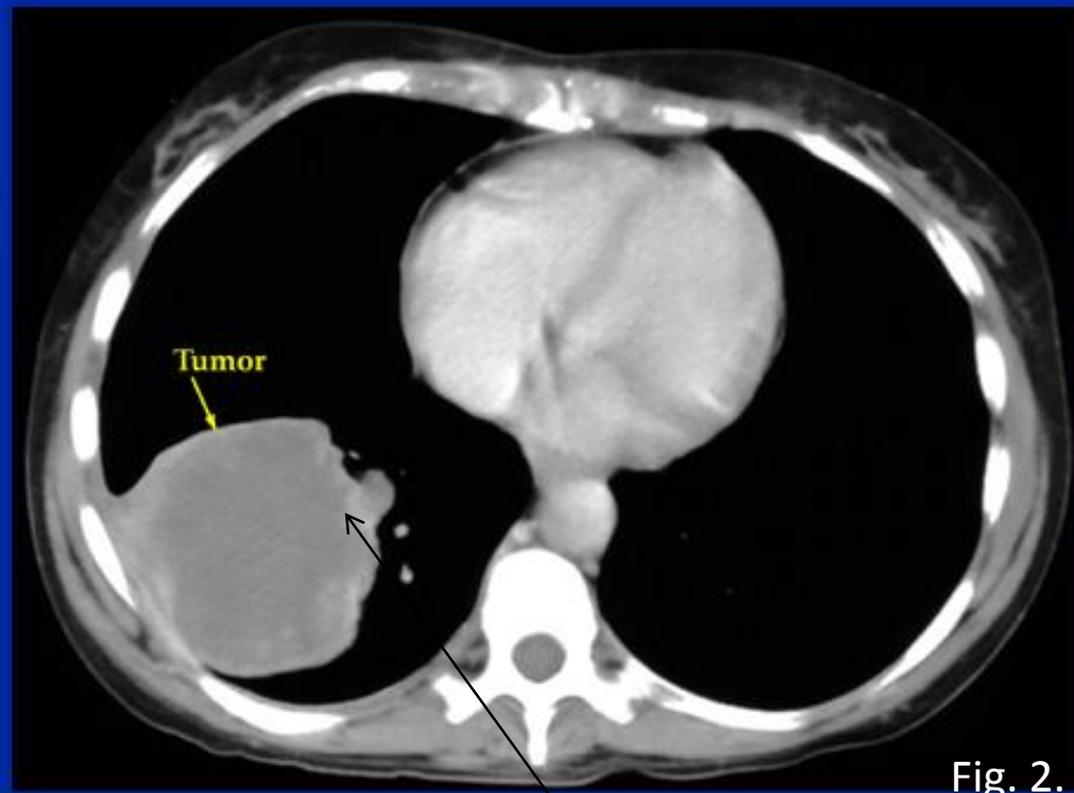

radiografía de tórax

Neoplasia en tomografía
computarizada de tórax

Metastasis en glándulas suprerenales



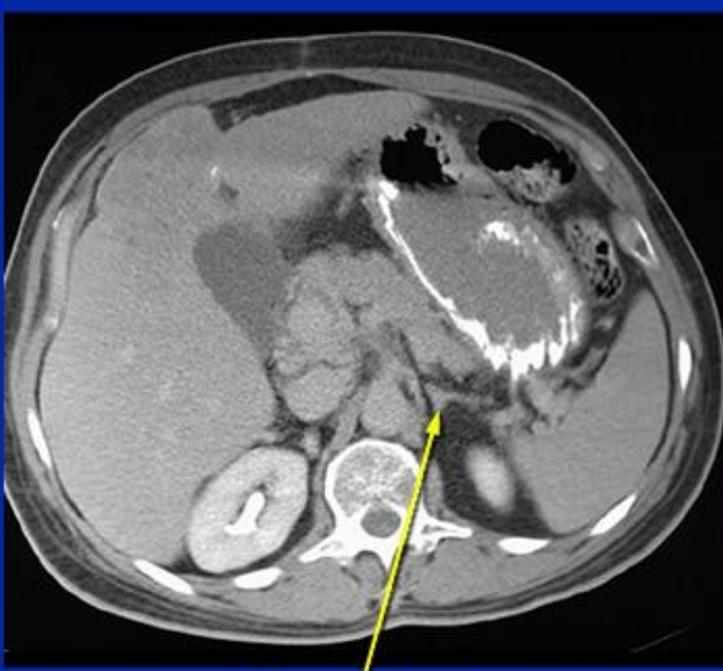

Normal Adrenal



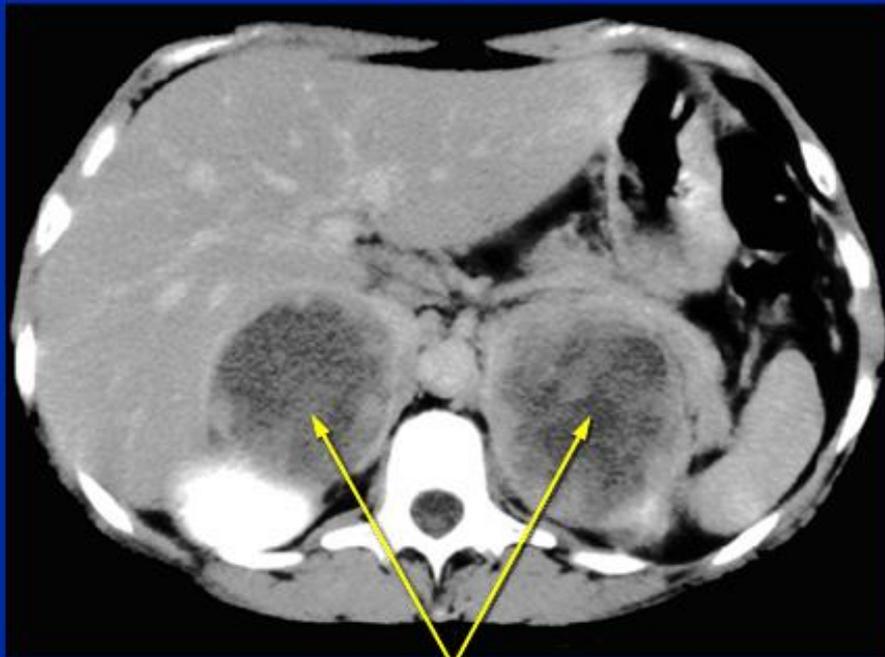

Metastatic Adrenals

Una biopsia muestra un adenocarcinoma poco diferenciado con serias tendencias a la a la anaplasia

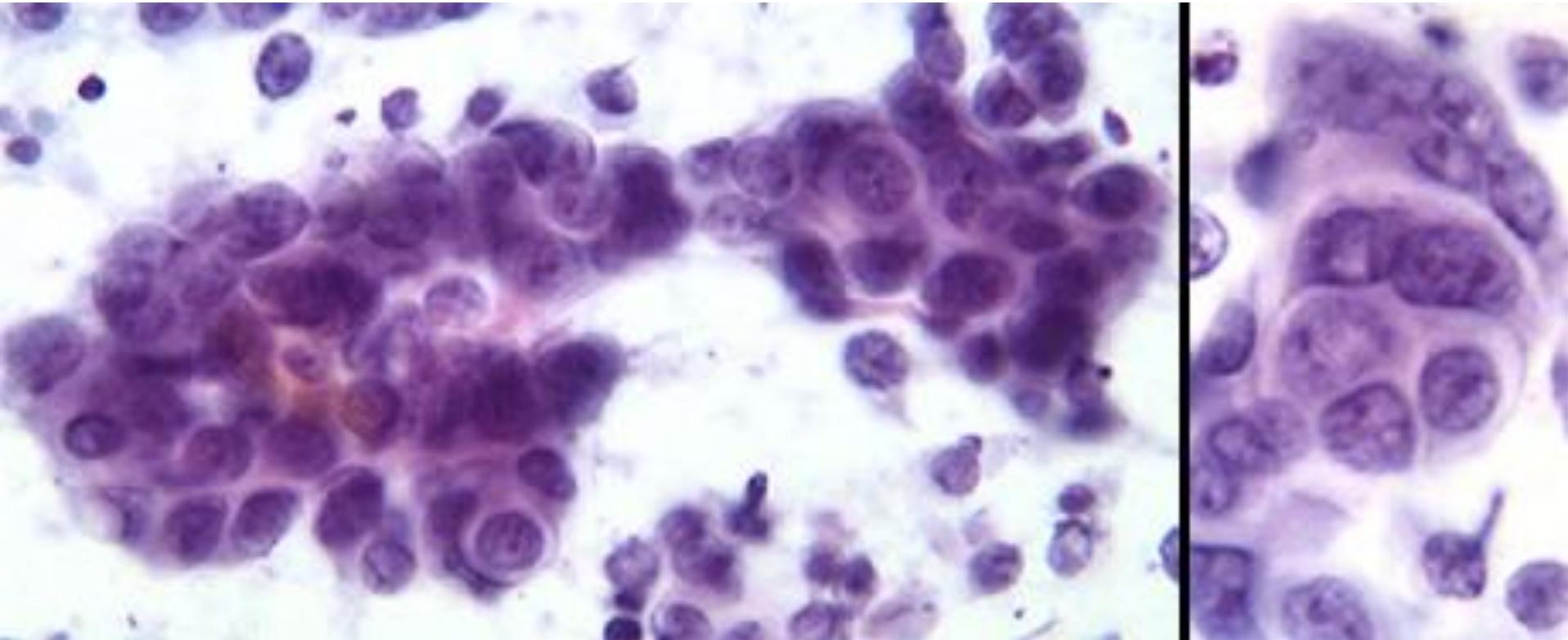

Figura 4

Fig. 5 Etapas en el desarrollo de un cancer



1. iniciación



2. hiperplasia



3. displasia



4. carcinoma "in situ"



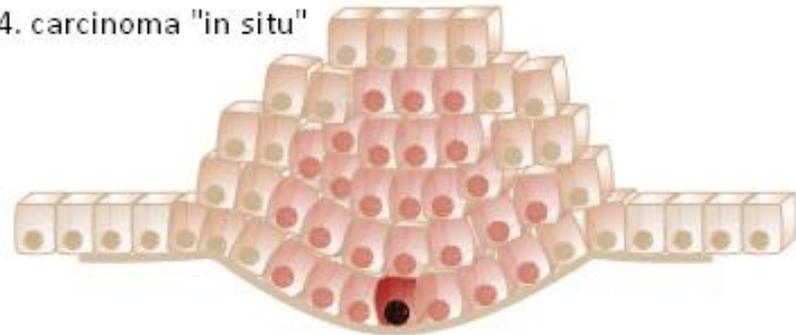

5. cancer micro-invasor

